CorpusCallosum



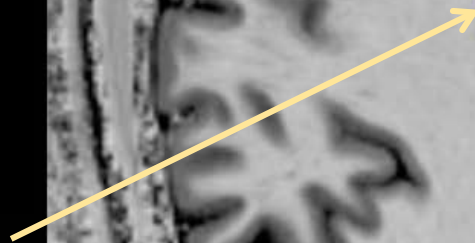

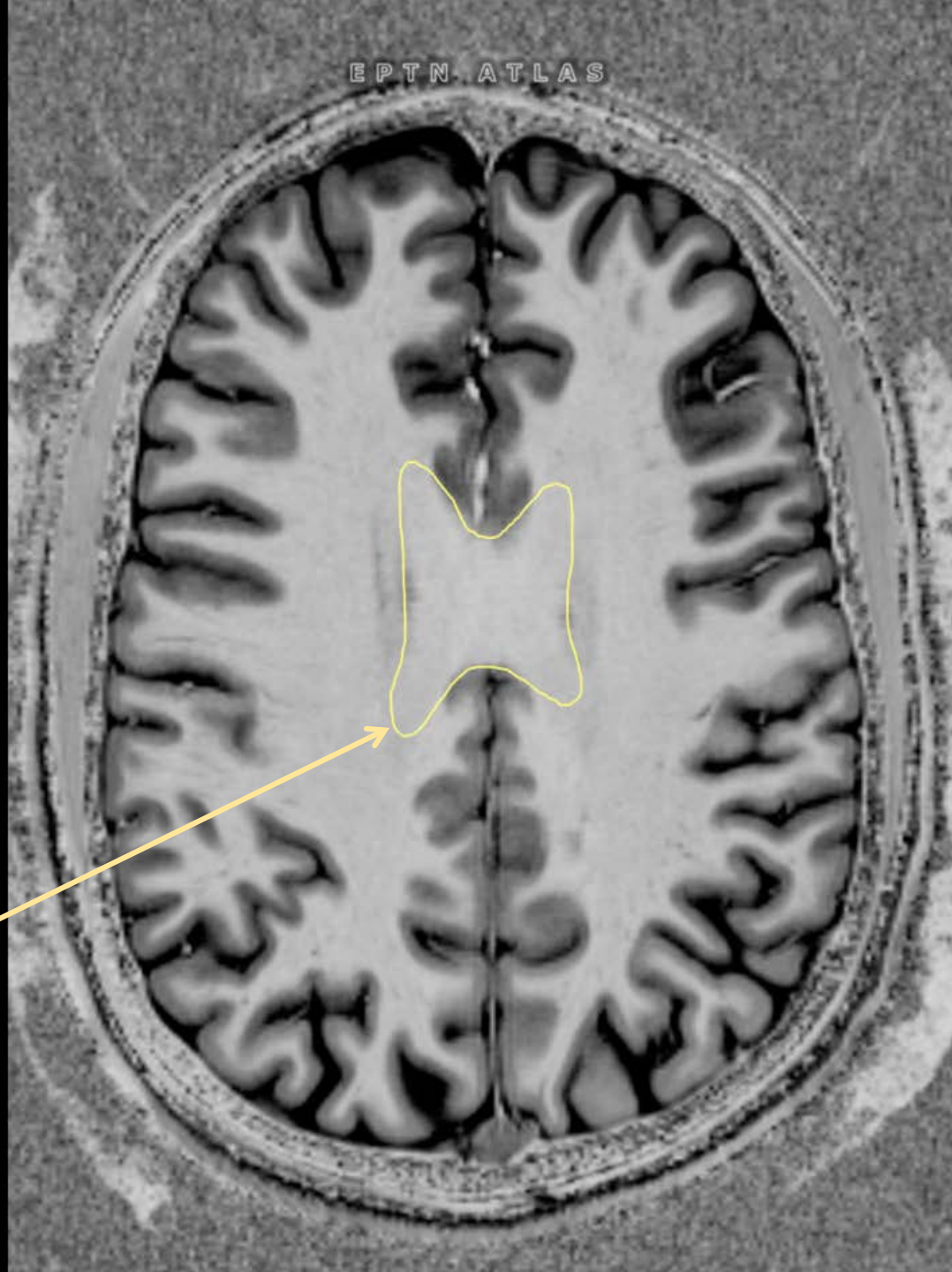

CaudateNucleus



CorpusCallosum



Ventricles



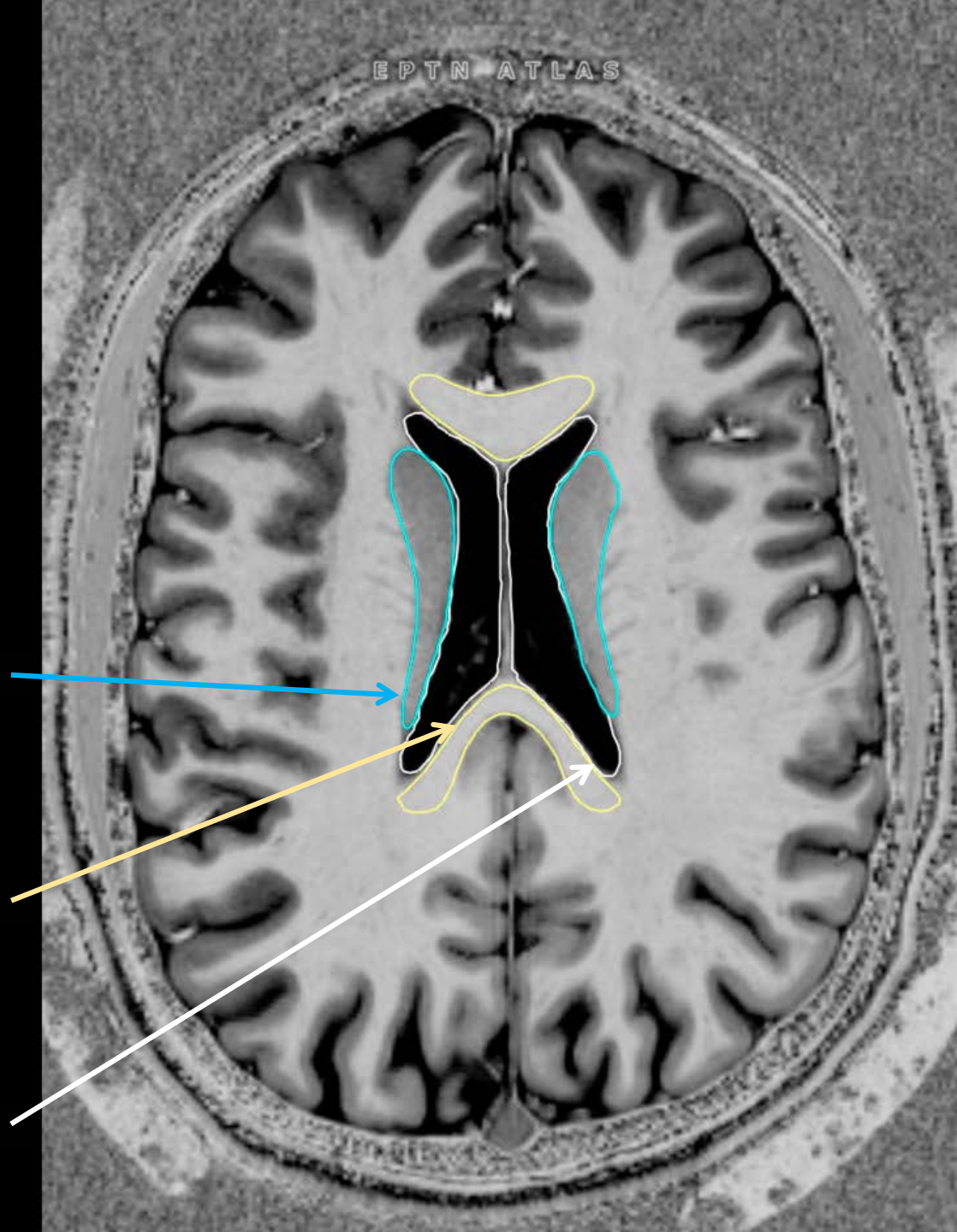

-   Fornix
-   Thalamus
-   CaudateNucleus
-   CorpusCallosum
-   Ventricles





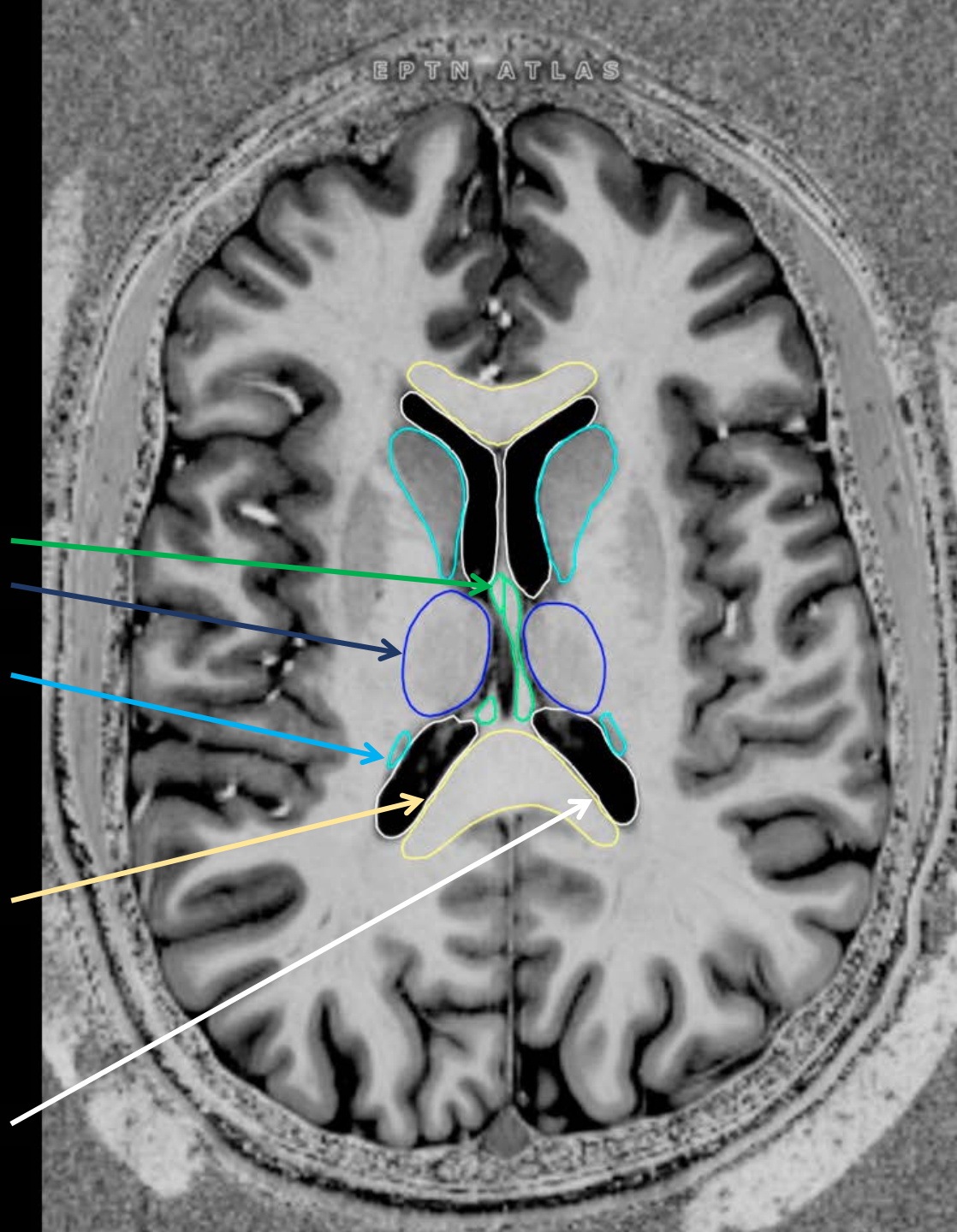

Orbitofrontal



Fornix



Thalamus



CaudateNucleus



CorpusCallosum



Ventricles



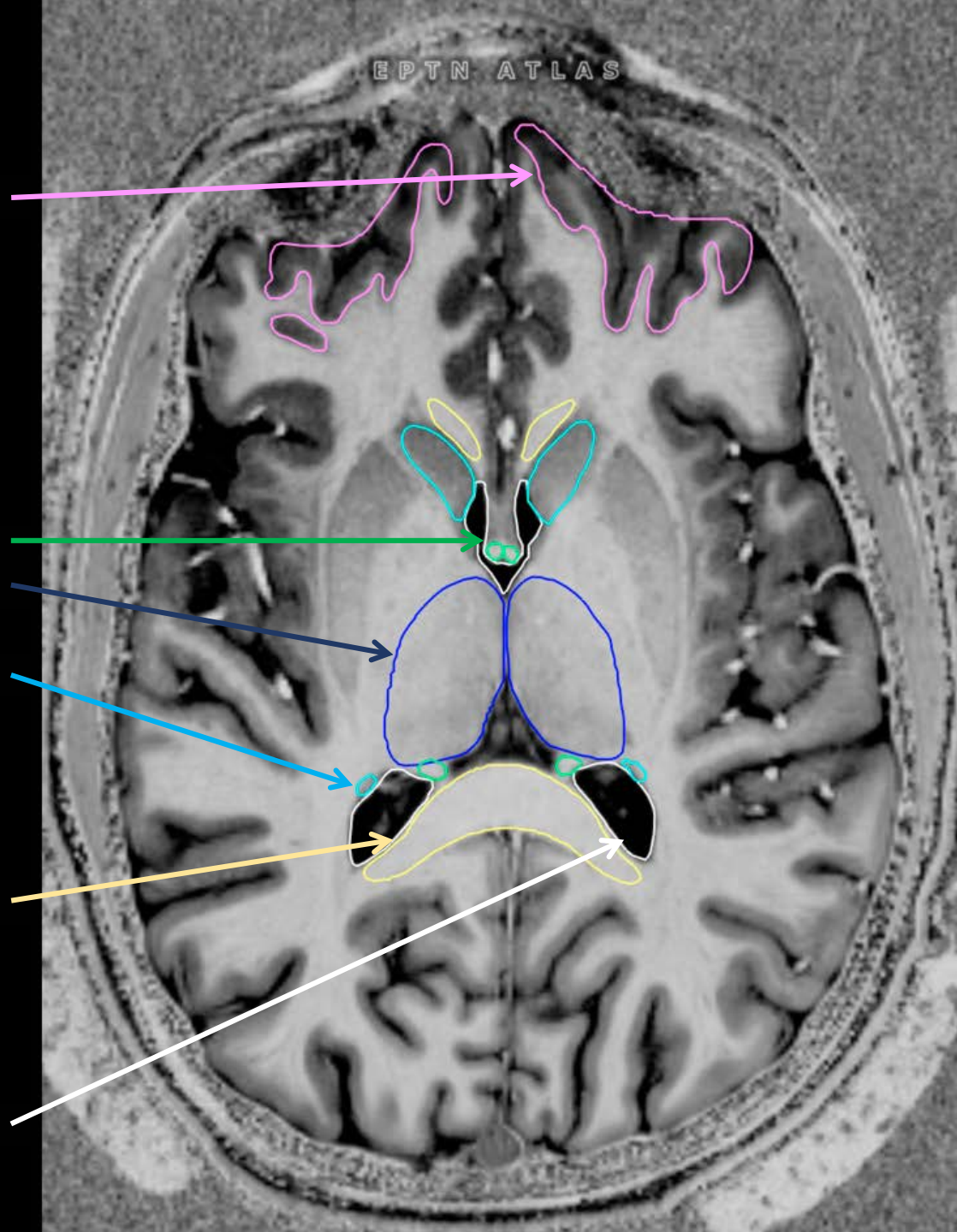

Orbitofrontal

Fornix

Thalamus

CaudateNucleus

CorpusCallosum

Ventricles

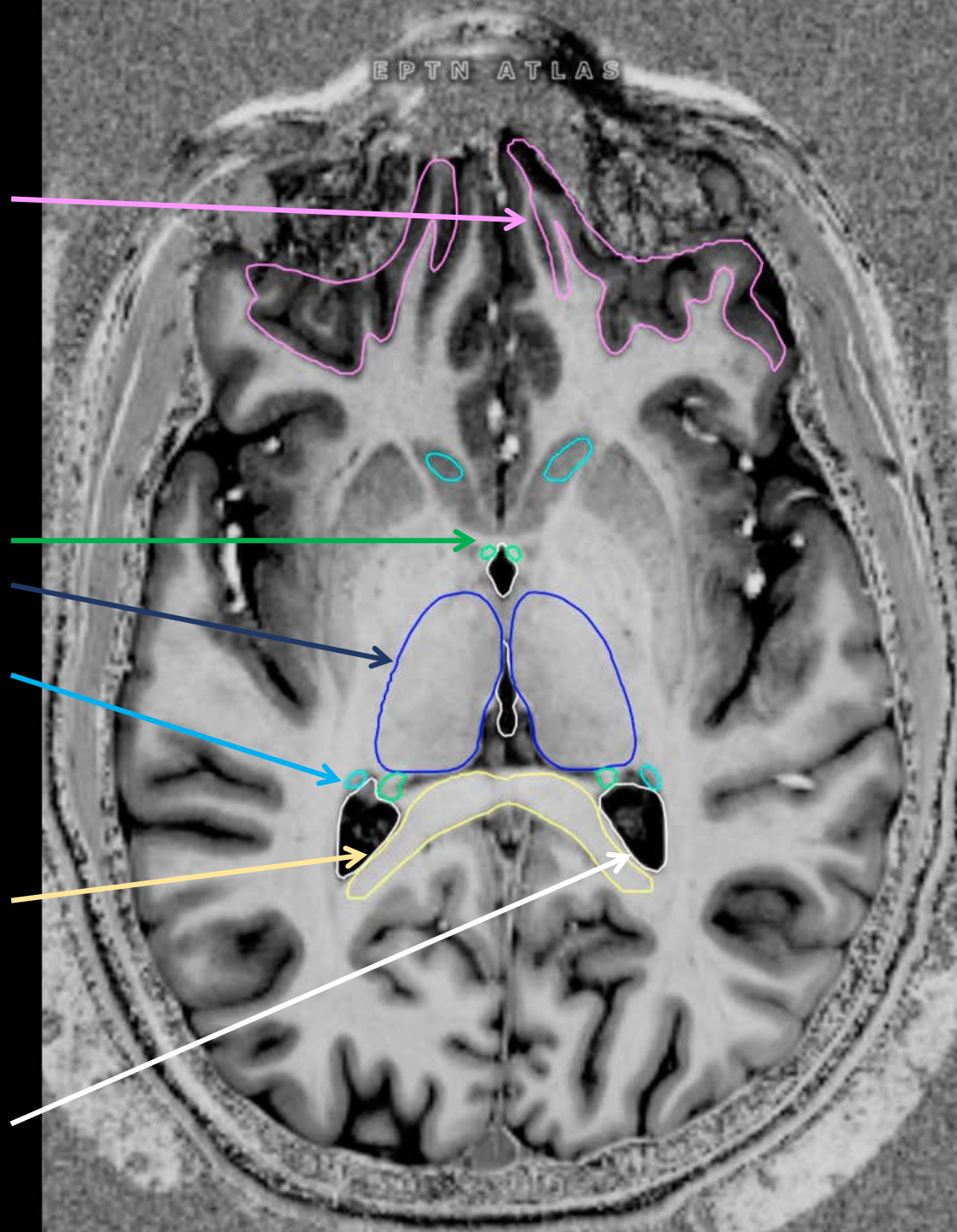

Retina
Orbitofrontal

Hypothalamus
Fornix
Thalamus
GInd_Pineal
CaudateNucleus

Hippocampus_P

Ventricles



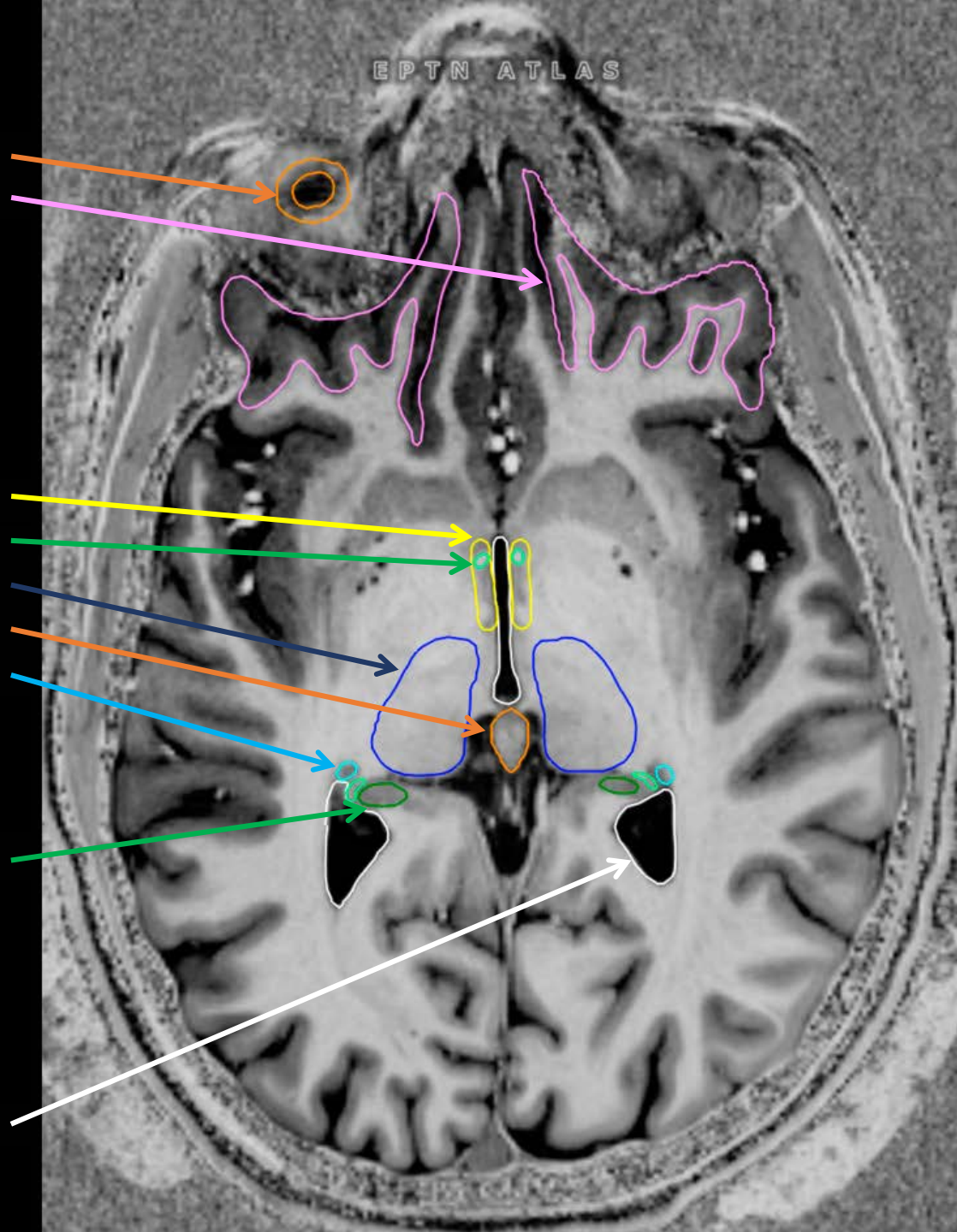

Retina
Orbitofrontal

Hypothalamus
Fornix
Thalamus

CaudateNucleus

Hippocampus_P

Midbrain

Ventricles



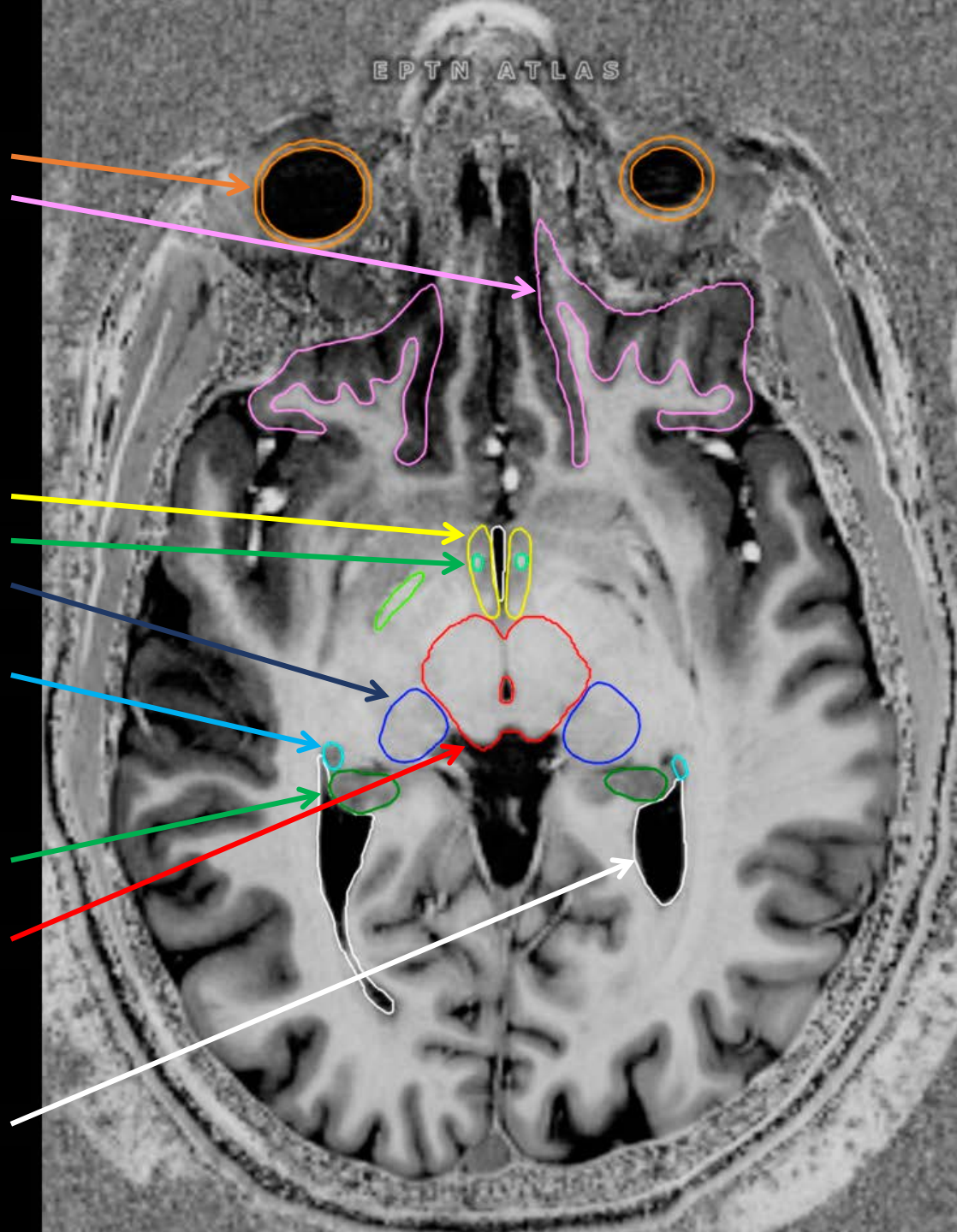

Cornea
Lens
Retina
Orbitofrontal

Optic_tract

Amygdala
Hypothalamus

CaudateNucleus

Hippocampus_P

Midbrain

Cerebellum_A
Ventricles



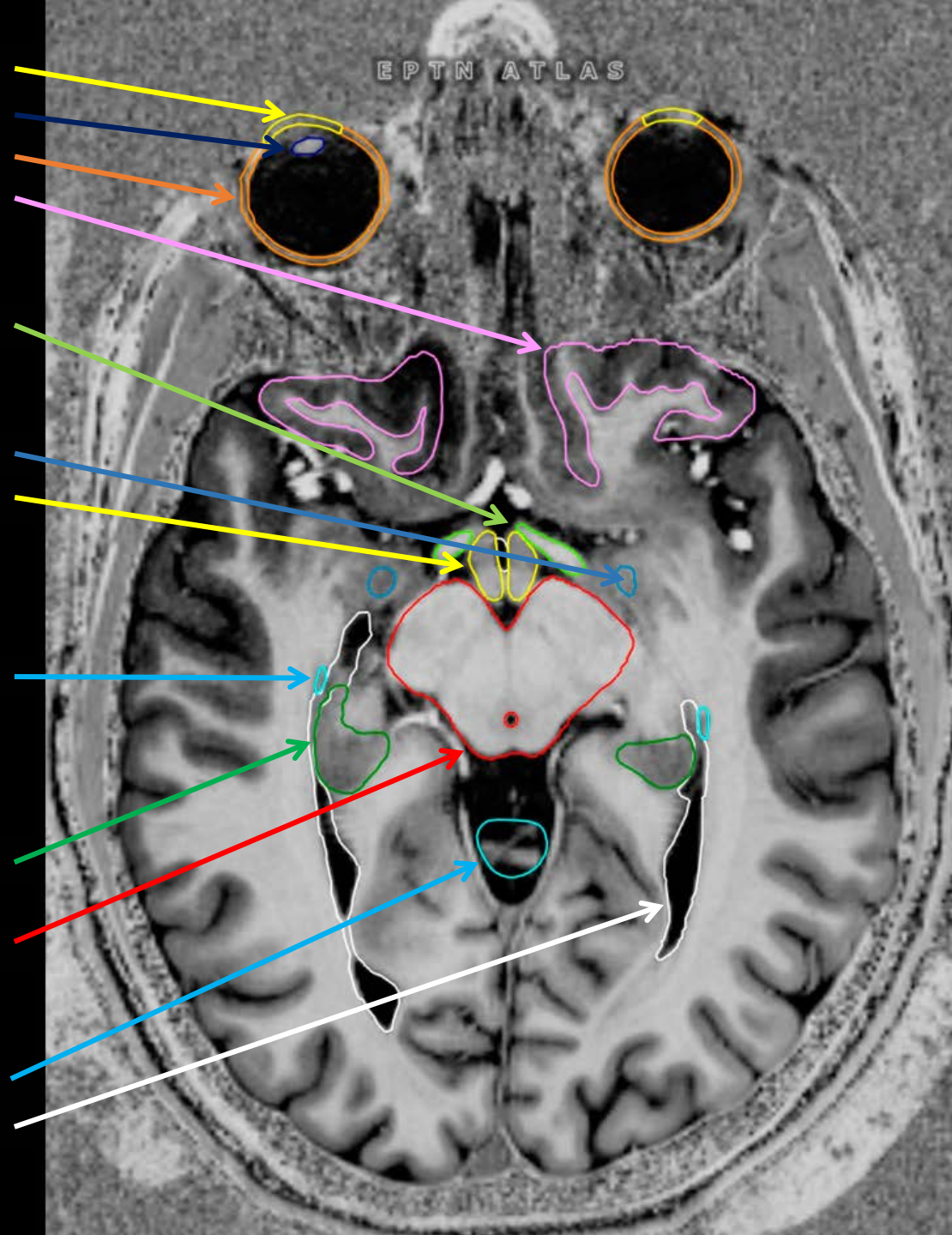

- Cornea
- Lens
- Retina
- Orbitofrontal
- Optic_nerve
- Chiasm

- Amygdala

- CaudateNucleus

- Hippocampus_A
- Hippocampus_P

- Midbrain

- Cerebellum_A
- Ventricles



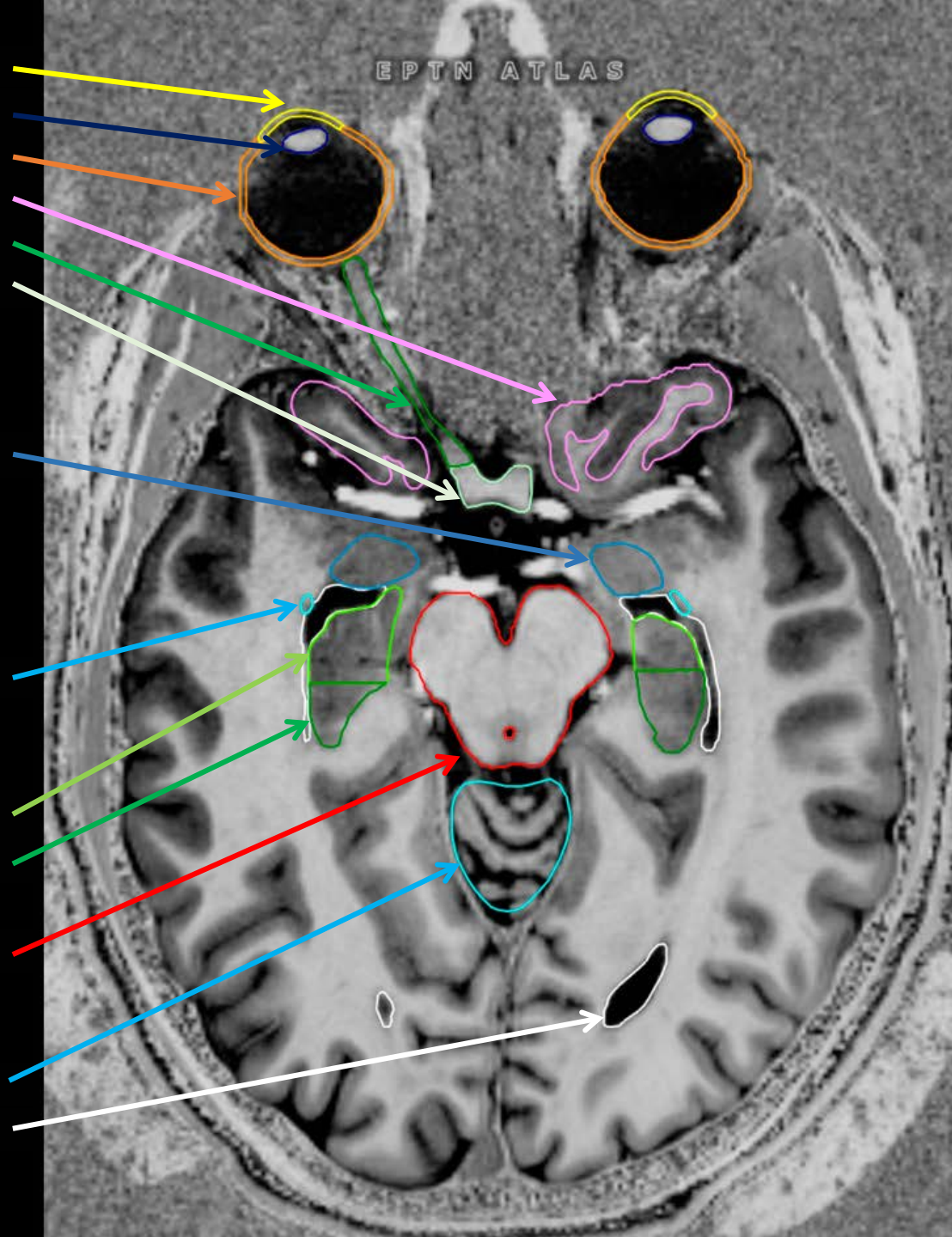

Retina
Orbitofrontal

Pituitary
Amygdala

Hippocampus_A

Pons

Cerebellum_A

Ventricles



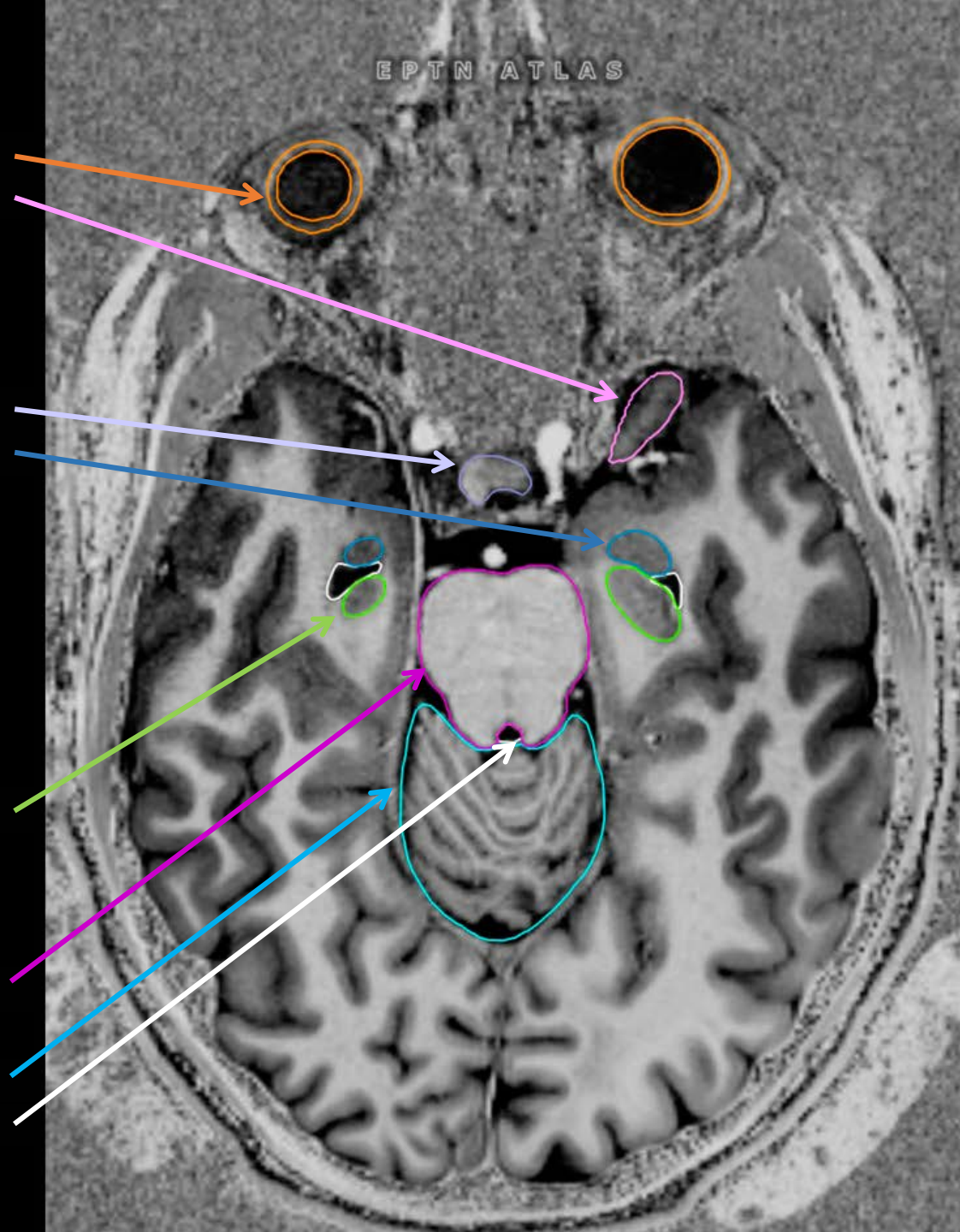

- Pons
- Cerebellum_A
- Ventricles
- Cerebellum_P



 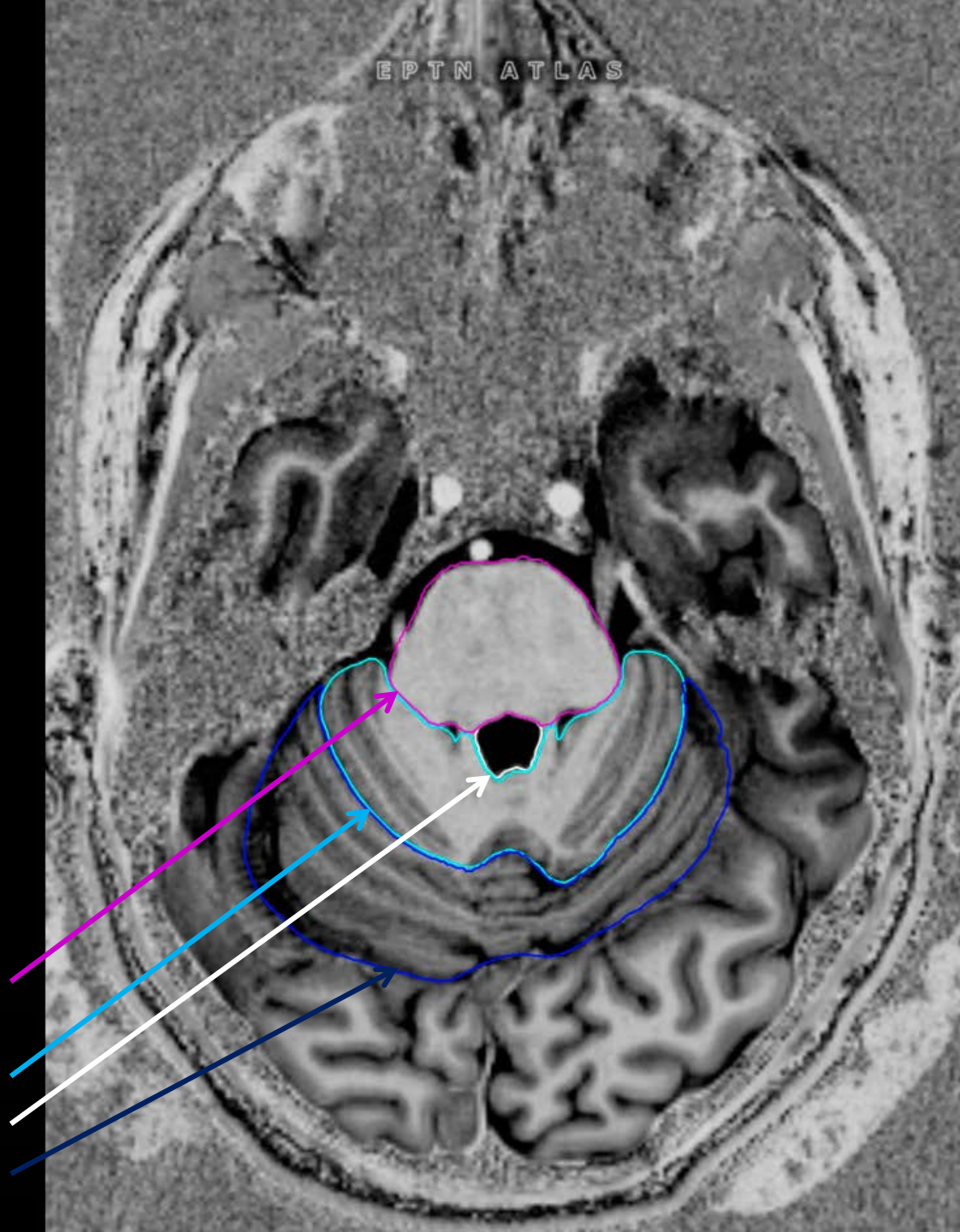  MedullaOblongata

  Ventricles

  Cerebellum_P

