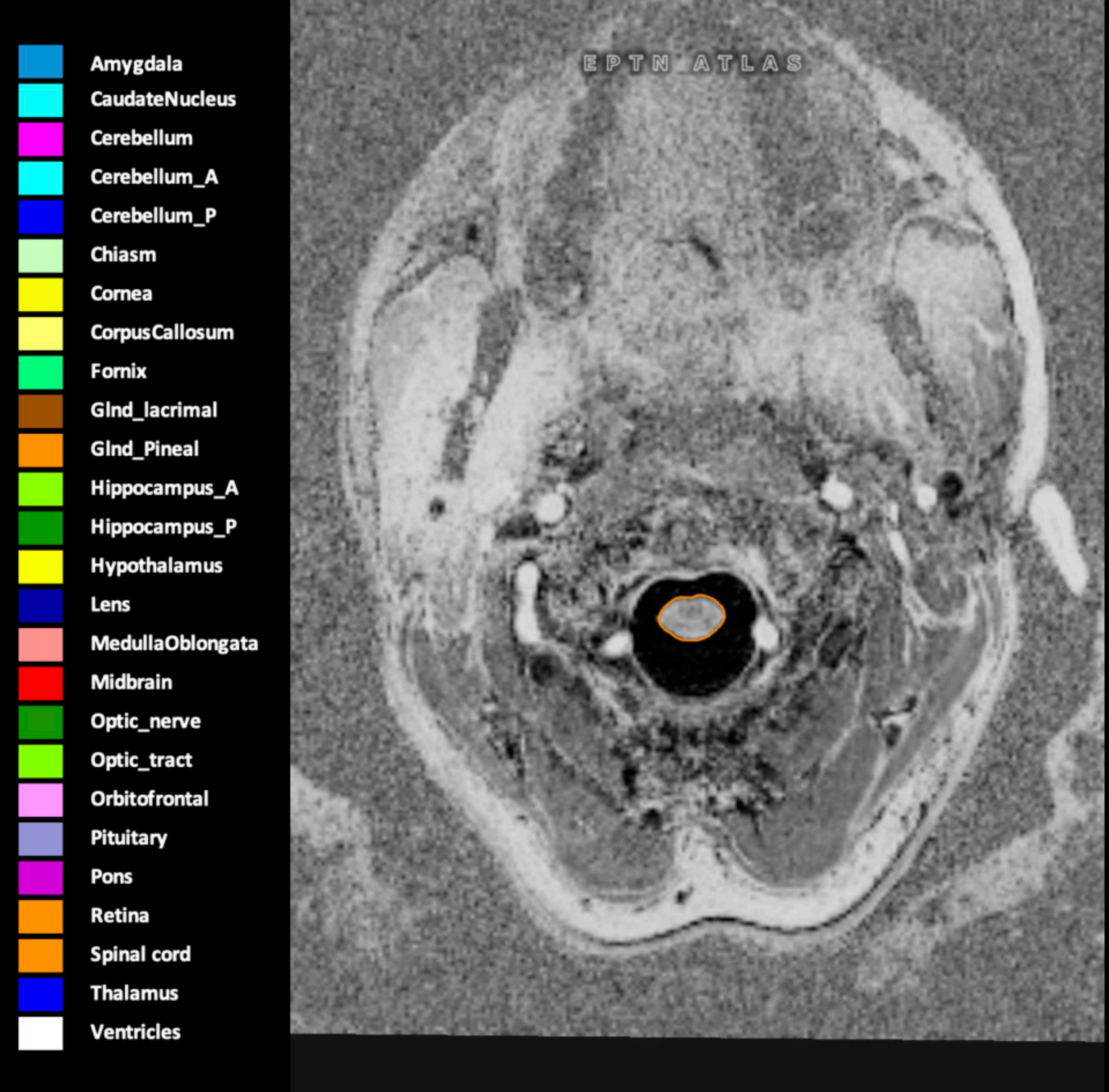
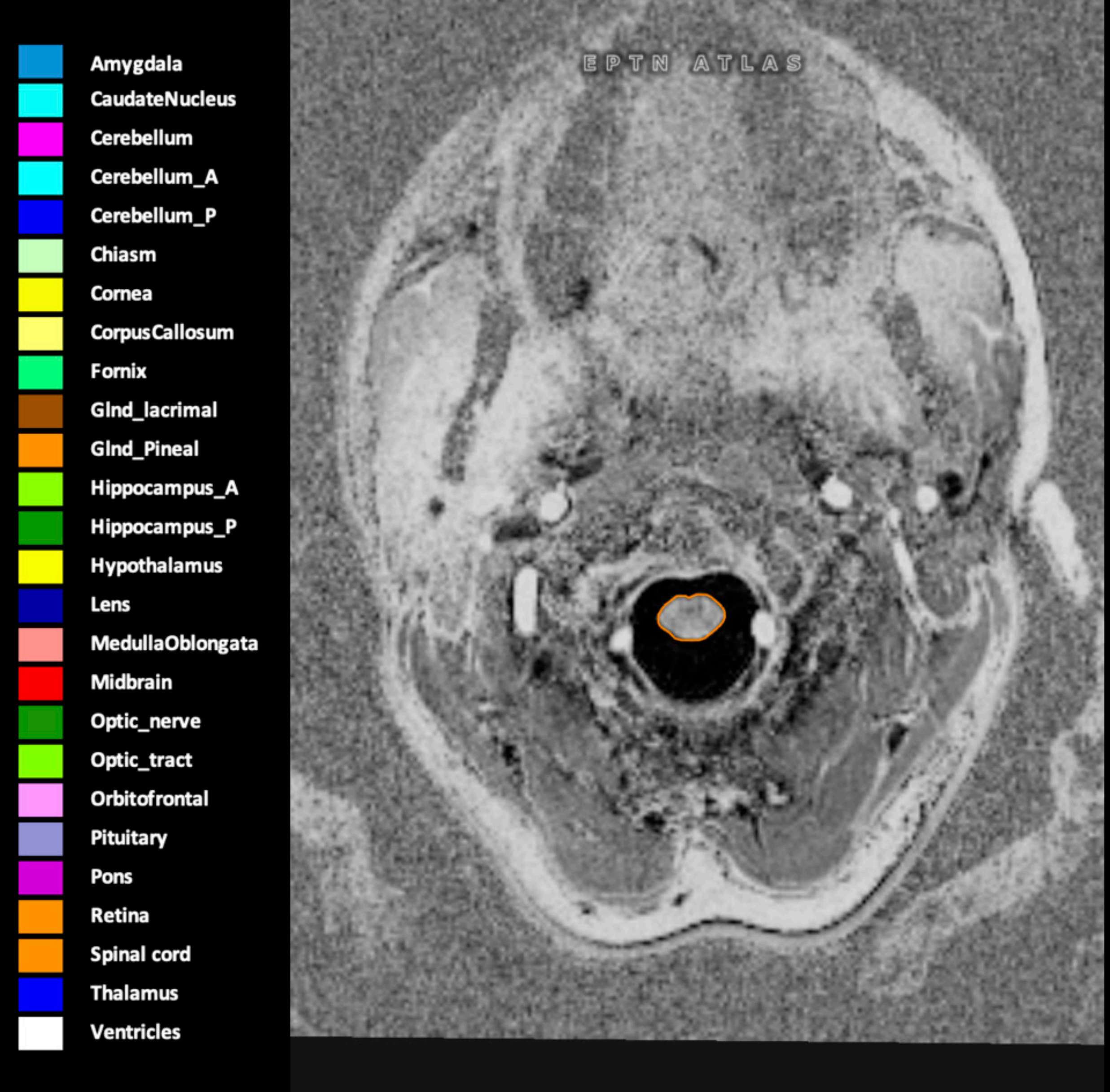
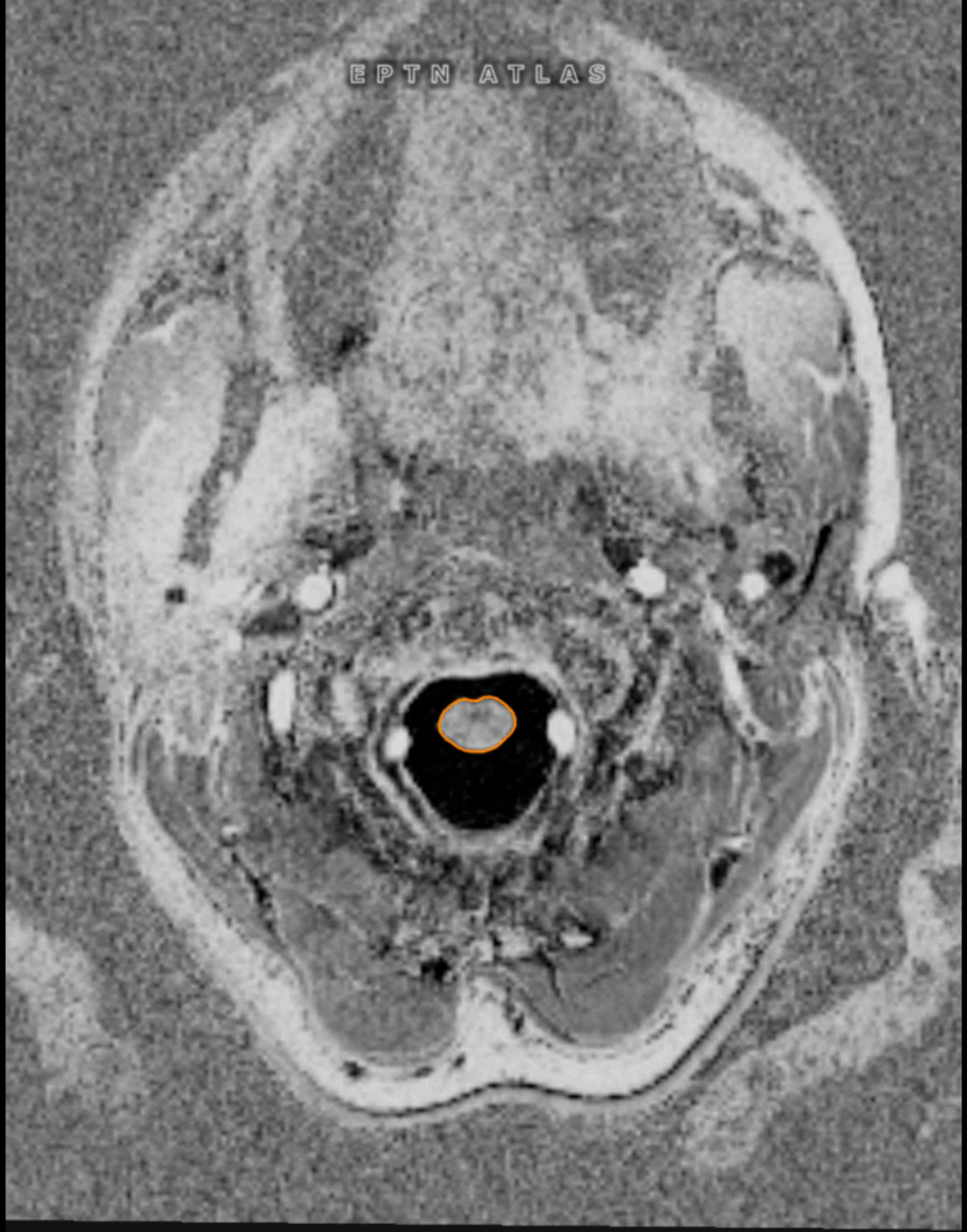
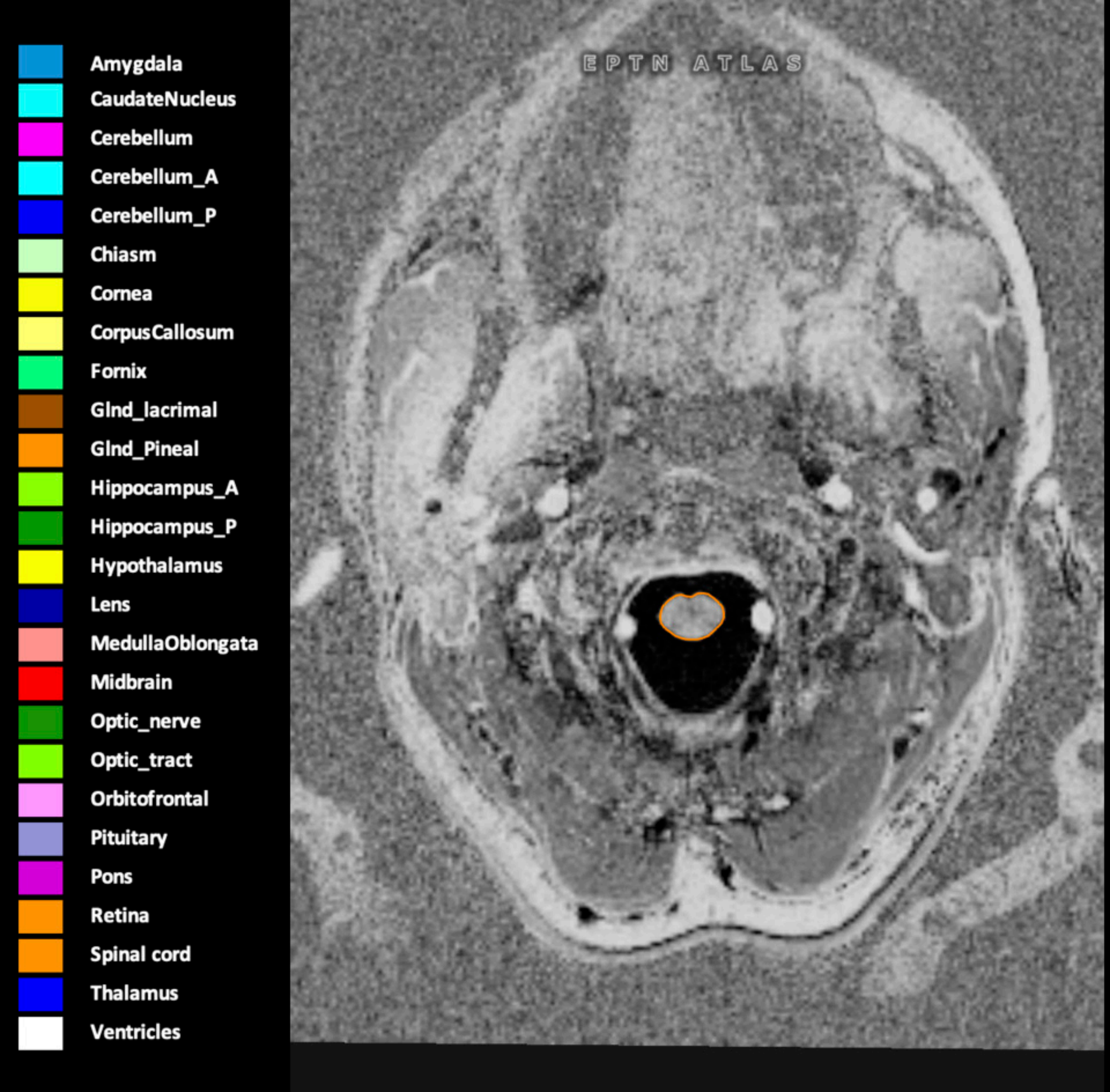
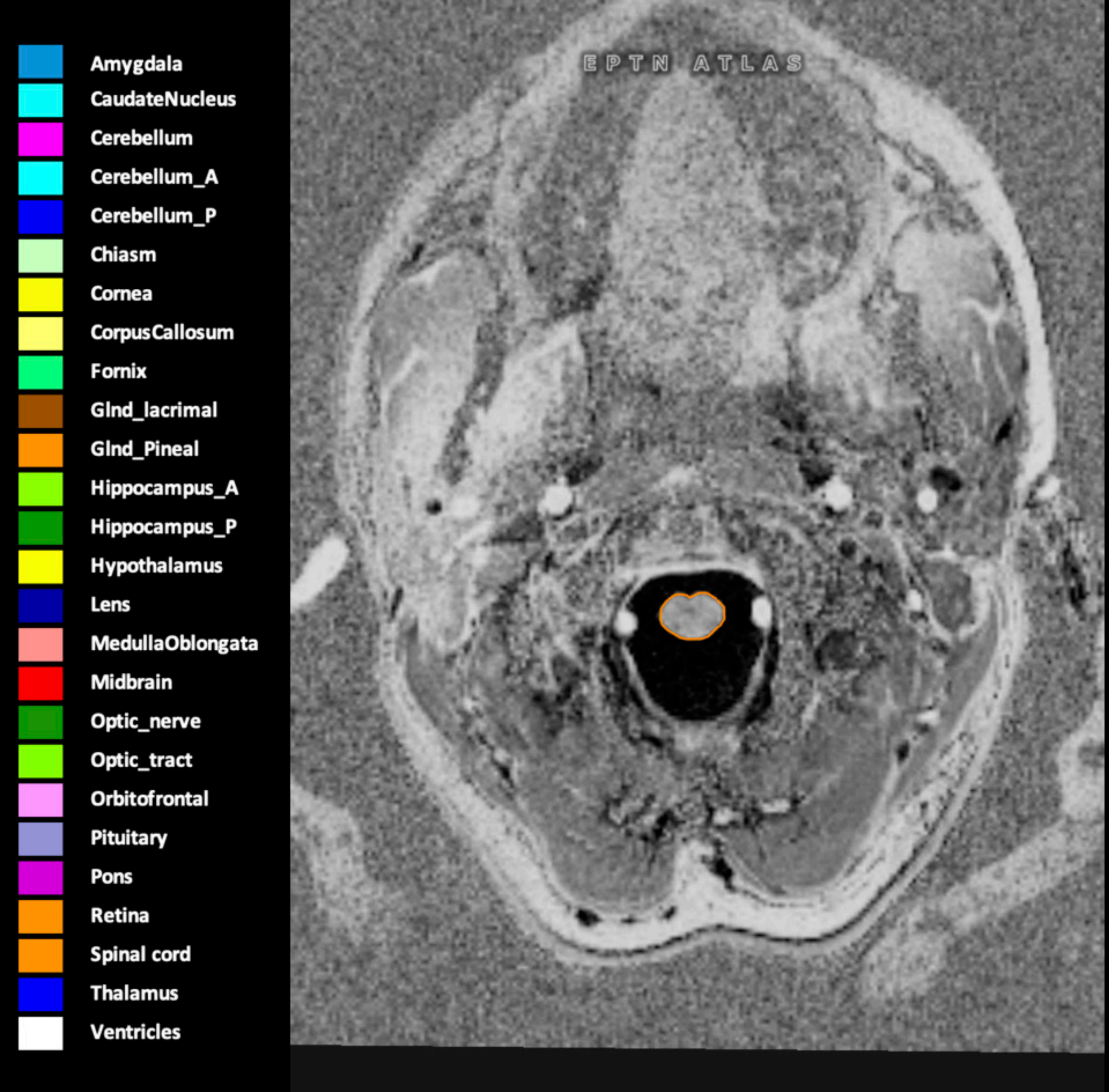

EPTN ATLAS
Amygdala
CaudateNucleus
Cerebellum
Cerebellum_A
Cerebellum_P
Chiasm
Cornea
CorpusCallosum
Fornix
Glnd_lacrimal
Glnd_Pineal
Hippocampus_A
Hippocampus_P
Hypothalamus
Lens
MedullaOblongata
Midbrain
Optic_nerve
Optic_tract
Orbitofrontal
Pituitary
Pons
Retina
Spinal cord
Thalamus
Ventricles


EPTN ATLAS
Amygdala
CaudateNucleus
Cerebellum
Cerebellum_A
Cerebellum_P
Chiasm
Cornea
CorpusCallosum
Fornix
Glnd_lacrimal
Glnd_Pineal
Hippocampus_A
Hippocampus_P
Hypothalamus
Lens
MedullaOblongata
Midbrain
Optic_nerve
Optic_tract
Orbitofrontal
Pituitary
Pons
Retina
Spinal cord
Thalamus
Ventricles

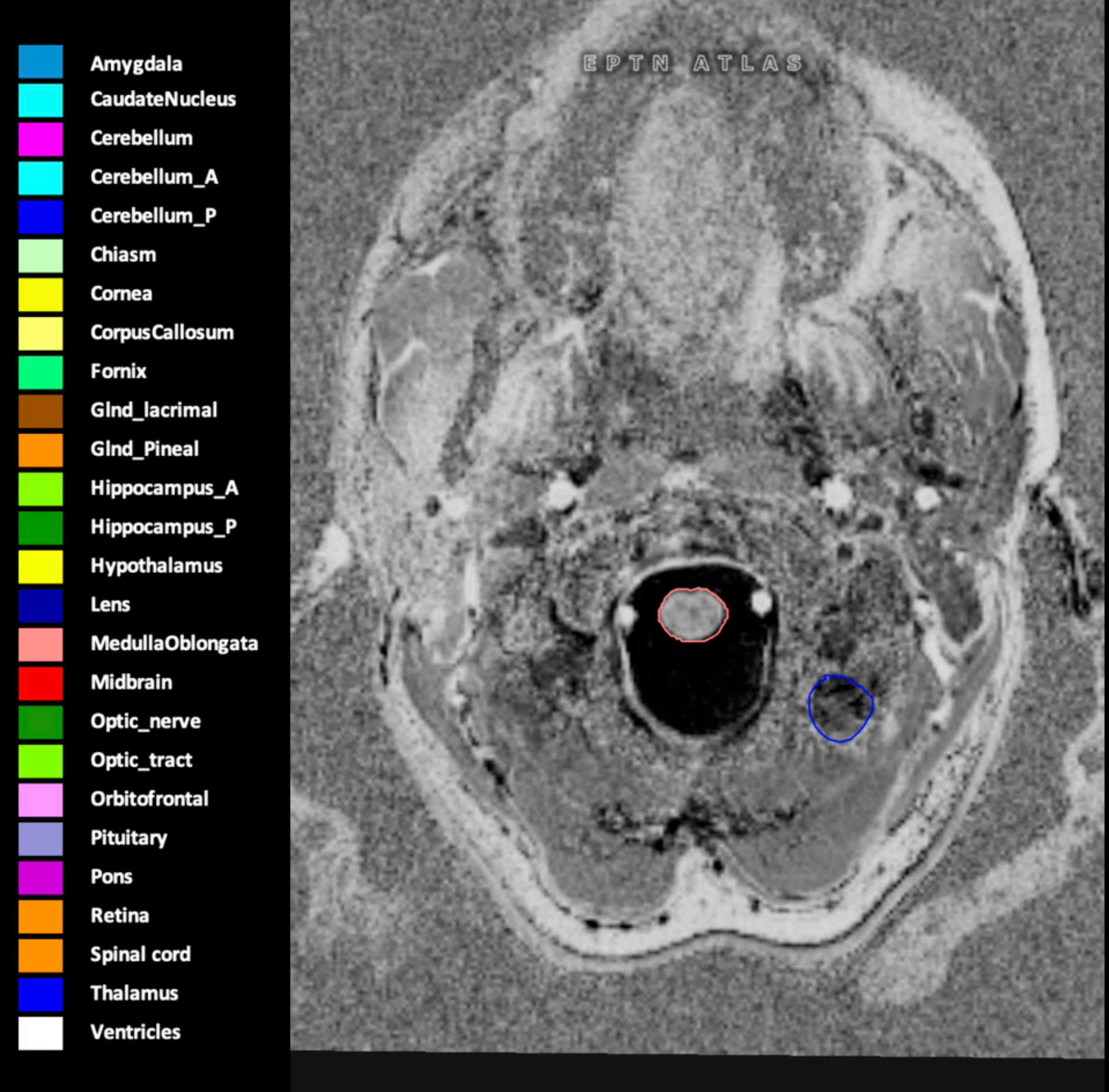
Amygdala
CaudateNucleus
Cerebellum
Cerebellum_A
Cerebellum_P
Chiasm
Cornea
CorpusCallosum
Fornix
Glnd_lacrimal
Glnd_Pineal
Hippocampus_A
Hippocampus_P
Hypothalamus
Lens
MedullaOblongata
Midbrain
Optic_nerve
Optic_tract
Orbitofrontal
Pituitary
Pons
Retina
Spinal cord
Thalamus
Ventricles

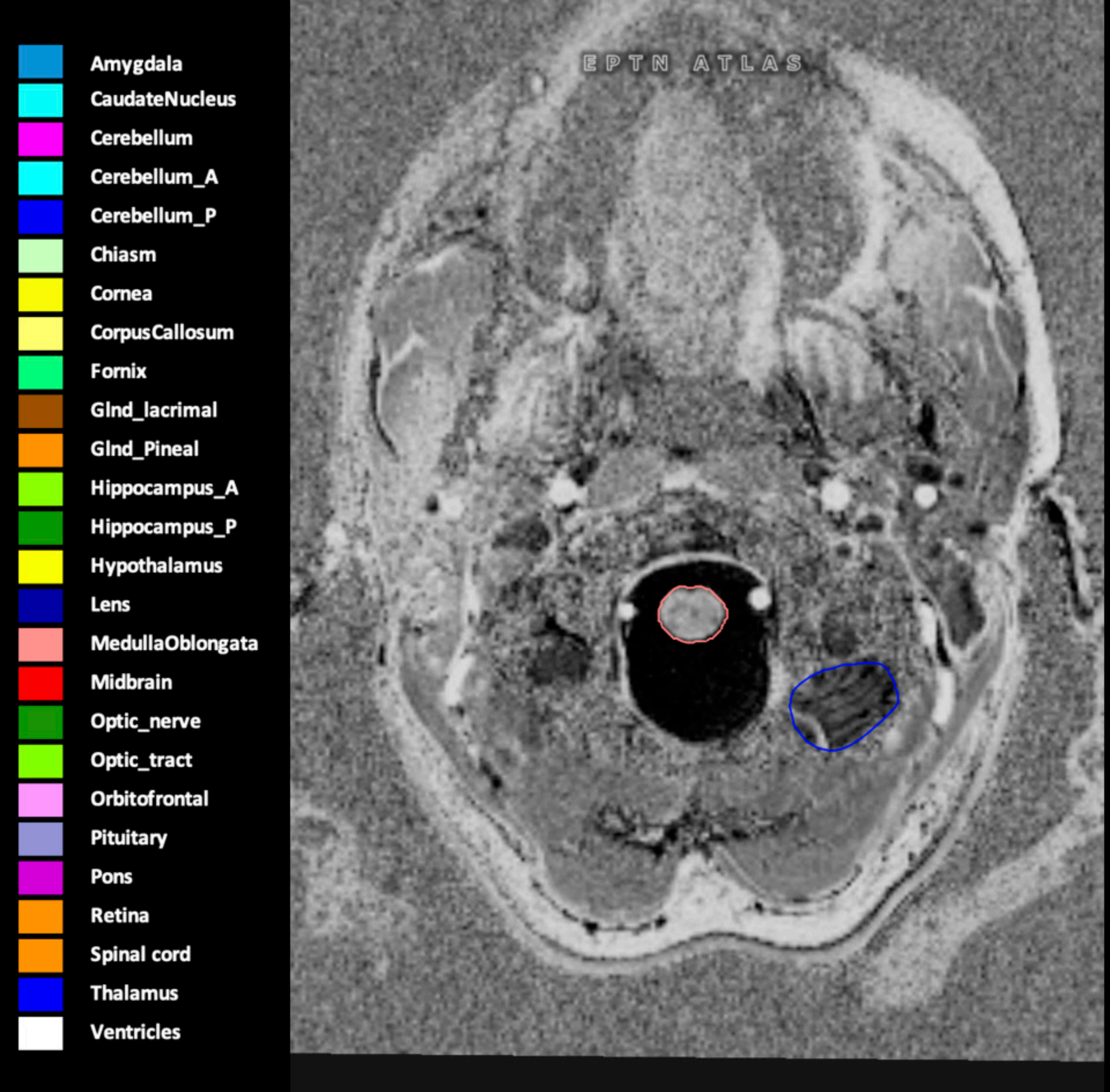


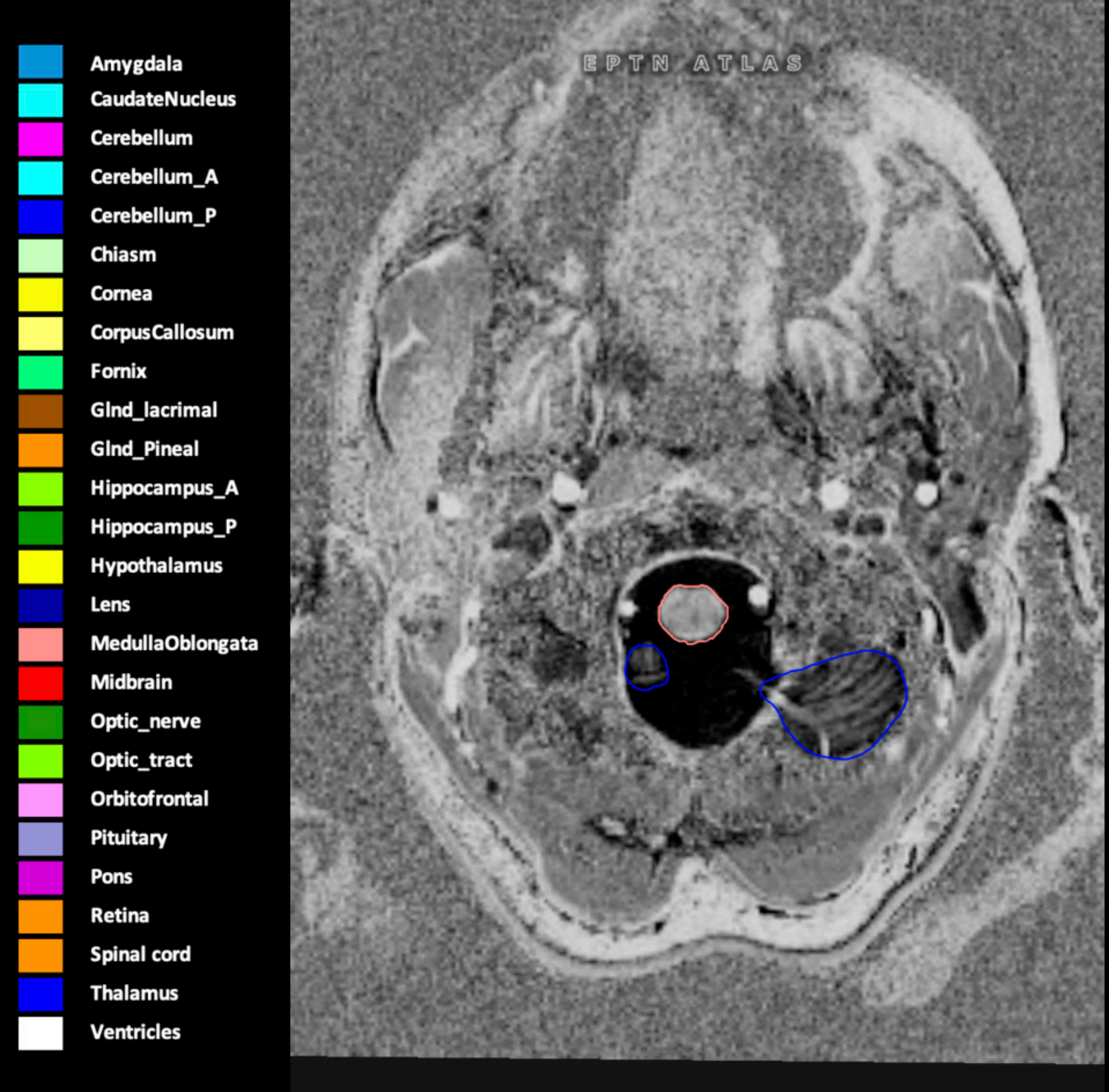

EPTN ATLAS
Amygdala
CaudateNucleus
Cerebellum
Cerebellum_A
Cerebellum_P
Chiasm
Cornea
CorpusCallosum
Fornix
Glnd_lacrimal
Glnd_Pineal
Hippocampus_A
Hippocampus_P
Hypothalamus
Lens
MedullaOblongata
Midbrain
Optic_nerve
Optic_tract
Orbitofrontal
Pituitary
Pons
Retina
Spinal cord
Thalamus
Ventricles

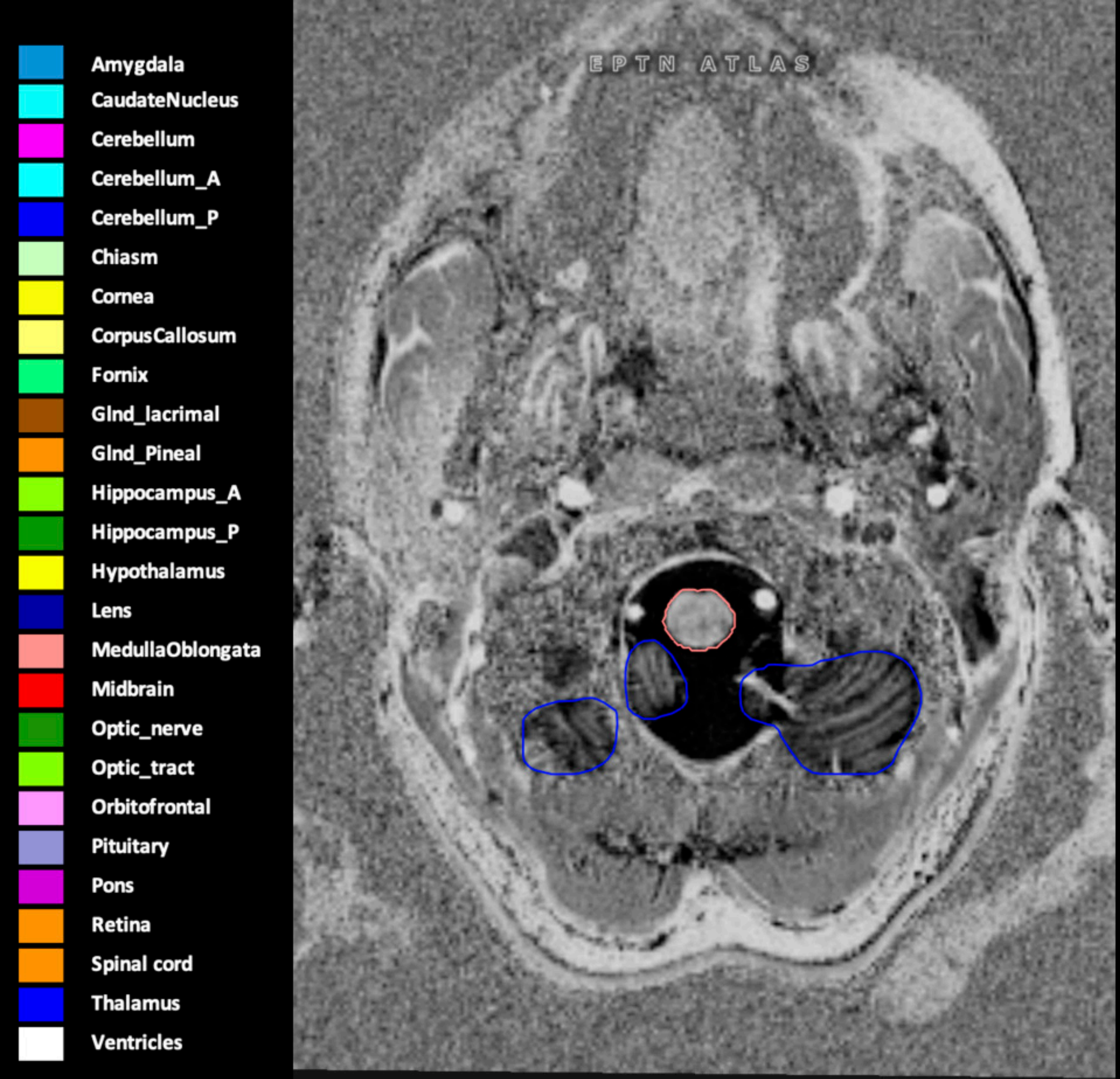

EPTN ATLAS
Amygdala
CaudateNucleus
Cerebellum
Cerebellum_A
Cerebellum_P
Chiasm
Cornea
CorpusCallosum
Fornix
Glnd_lacrimal
Glnd_Pineal
Hippocampus_A
Hippocampus_P
Hypothalamus
Lens
MedullaOblongata
Midbrain
Optic_nerve
Optic_tract
Orbitofrontal
Pituitary
Pons
Retina
Spinal cord
Thalamus
Ventricles

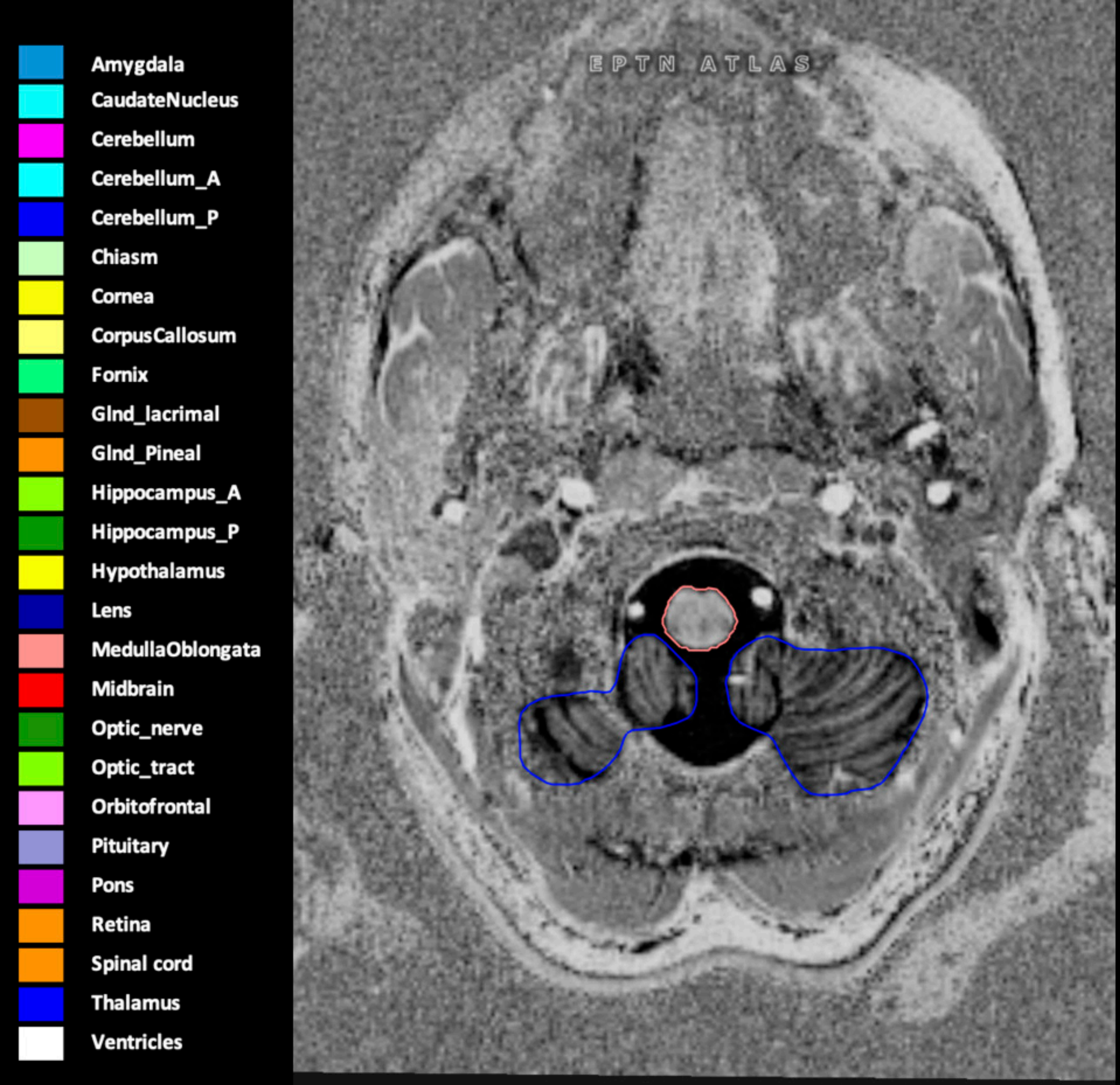

EPTN ATLAS
Amygdala
CaudateNucleus
Cerebellum
Cerebellum_A
Cerebellum_P
Chiasm
Cornea
CorpusCallosum
Fornix
Glnd_lacrimal
Glnd_Pineal
Hippocampus_A
Hippocampus_P
Hypothalamus
Lens
MedullaOblongata
Midbrain
Optic_nerve
Optic_tract
Orbitofrontal
Pituitary
Pons
Retina
Spinal cord
Thalamus
Ventricles

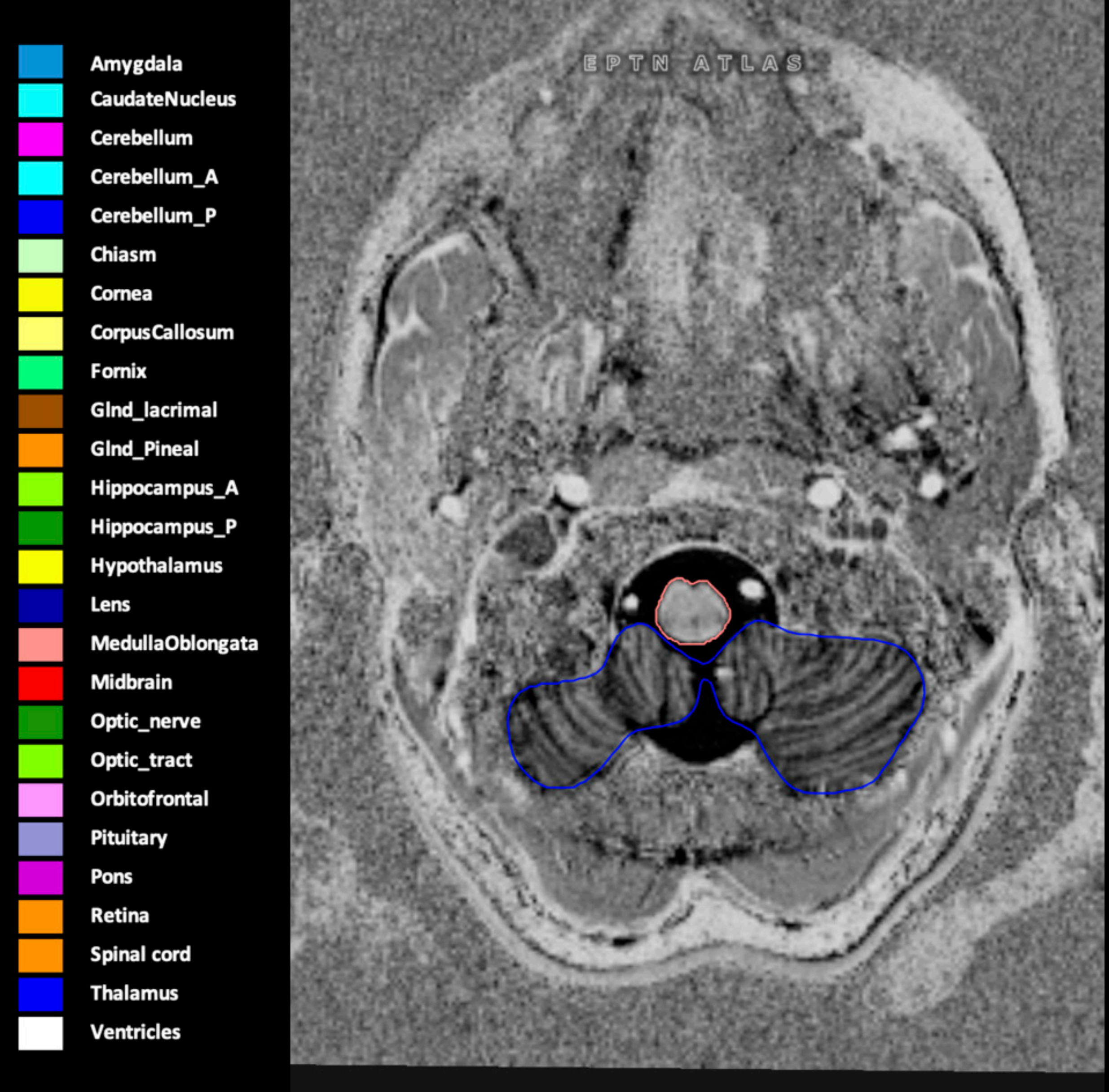

EPTN ATLAS
Amygdala
CaudateNucleus
Cerebellum
Cerebellum_A
Cerebellum_P
Chiasm
Cornea
CorpusCallosum
Fornix
Glnd_lacrimal
Glnd_Pineal
Hippocampus_A
Hippocampus_P
Hypothalamus
Lens
MedullaOblongata
Midbrain
Optic_nerve
Optic_tract
Orbitofrontal
Pituitary
Pons
Retina
Spinal cord
Thalamus
Ventricles

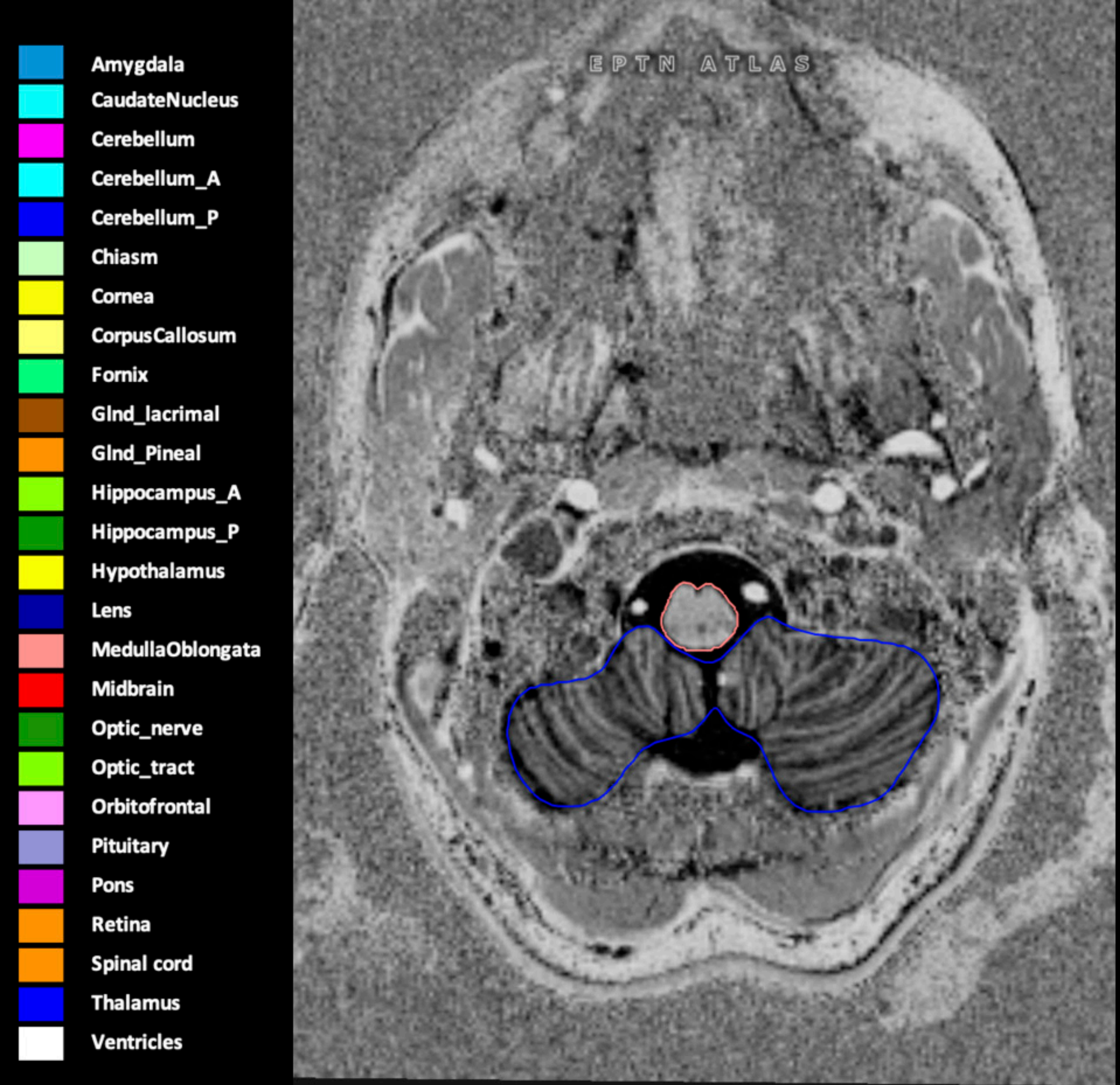

EPTN ATLAS
Amygdala
CaudateNucleus
Cerebellum
Cerebellum_A
Cerebellum_P
Chiasm
Cornea
CorpusCallosum
Fornix
Glnd_lacrimal
Glnd_Pineal
Hippocampus_A
Hippocampus_P
Hypothalamus
Lens
MedullaOblongata
Midbrain
Optic_nerve
Optic_tract
Orbitofrontal
Pituitary
Pons
Retina
Spinal cord
Thalamus
Ventricles


EPTN ATLAS
Amygdala
CaudateNucleus
Cerebellum
Cerebellum_A
Cerebellum_P
Chiasm
Cornea
CorpusCallosum
Fornix
Glnd_lacrimal
Glnd_Pineal
Hippocampus_A
Hippocampus_P
Hypothalamus
Lens
MedullaOblongata
Midbrain
Optic_nerve
Optic_tract
Orbitofrontal
Pituitary
Pons
Retina
Spinal cord
Thalamus
Ventricles

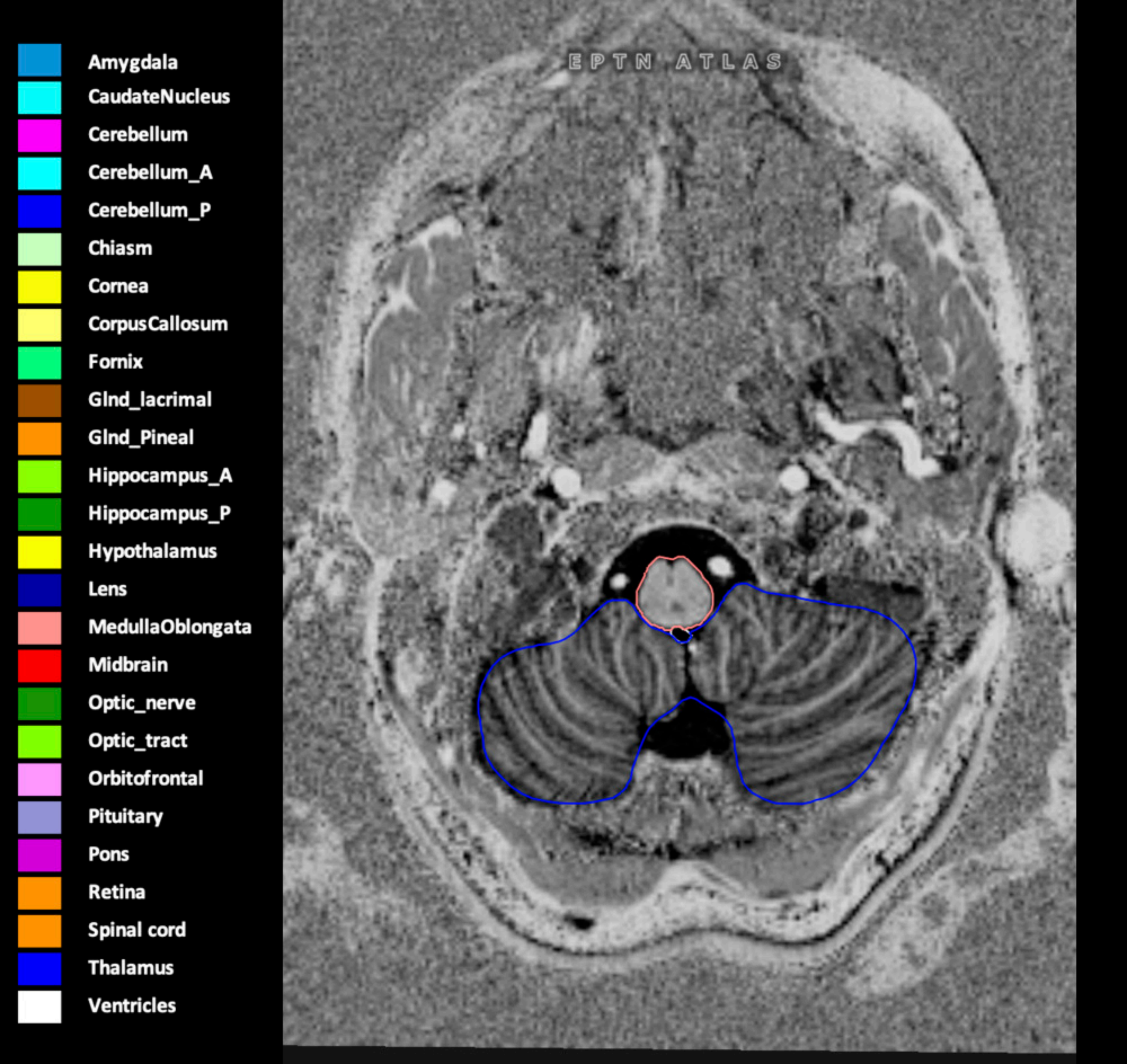

EPTN ATLAS
Amygdala
CaudateNucleus
Cerebellum
Cerebellum_A
Cerebellum_P
Chiasm
Cornea
CorpusCallosum
Fornix
Glnd_lacrimal
Glnd_Pineal
Hippocampus_A
Hippocampus_P
Hypothalamus
Lens
MedullaOblongata
Midbrain
Optic_nerve
Optic_tract
Orbitofrontal
Pituitary
Pons
Retina
Spinal cord
Thalamus
Ventricles

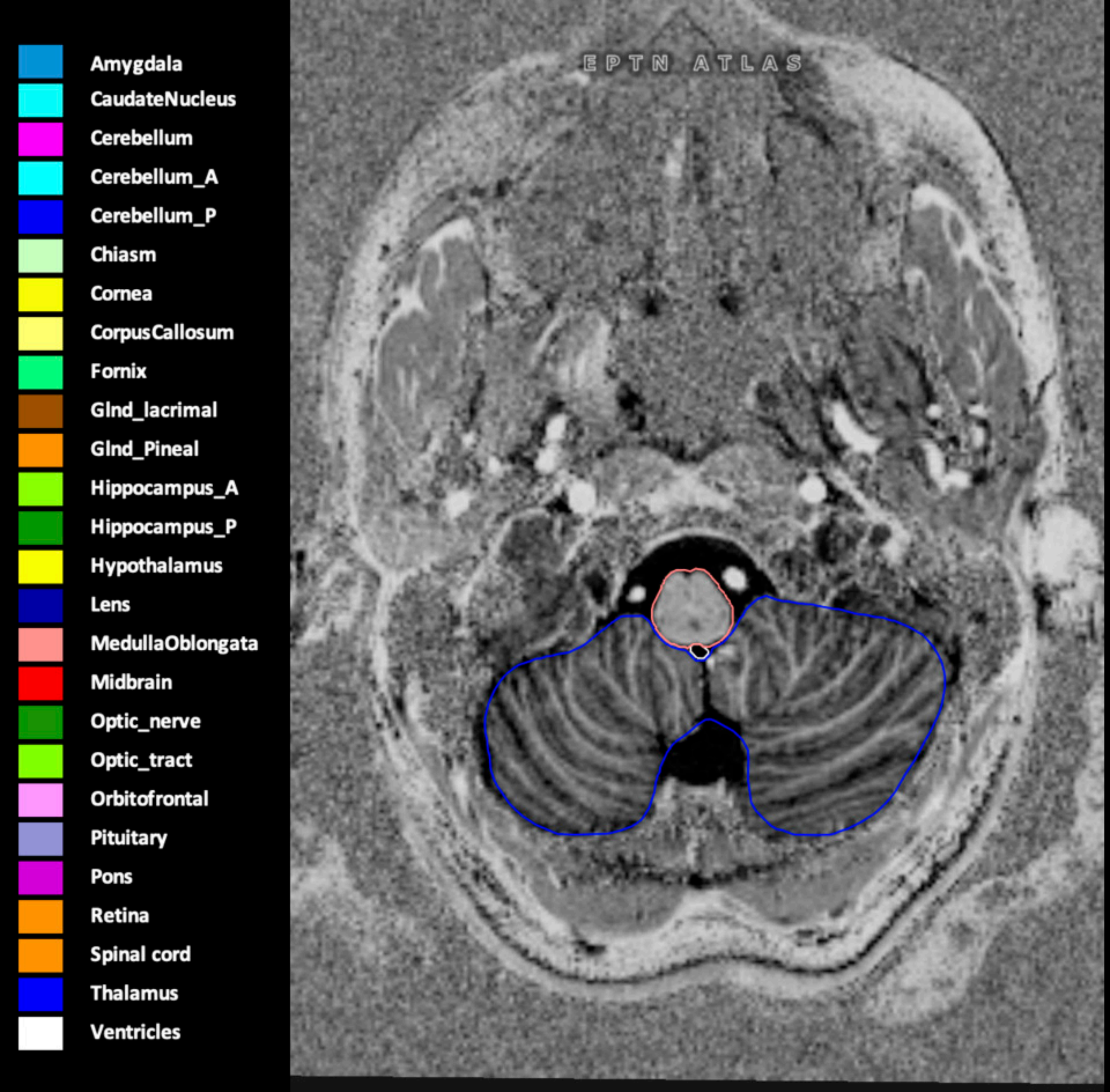

EPTN ATLAS
Amygdala
CaudateNucleus
Cerebellum
Cerebellum_A
Cerebellum_P
Chiasm
Cornea
CorpusCallosum
Fornix
Glnd_lacrimal
Glnd_Pineal
Hippocampus_A
Hippocampus_P
Hypothalamus
Lens
MedullaOblongata
Midbrain
Optic_nerve
Optic_tract
Orbitofrontal
Pituitary
Pons
Retina
Spinal cord
Thalamus
Ventricles

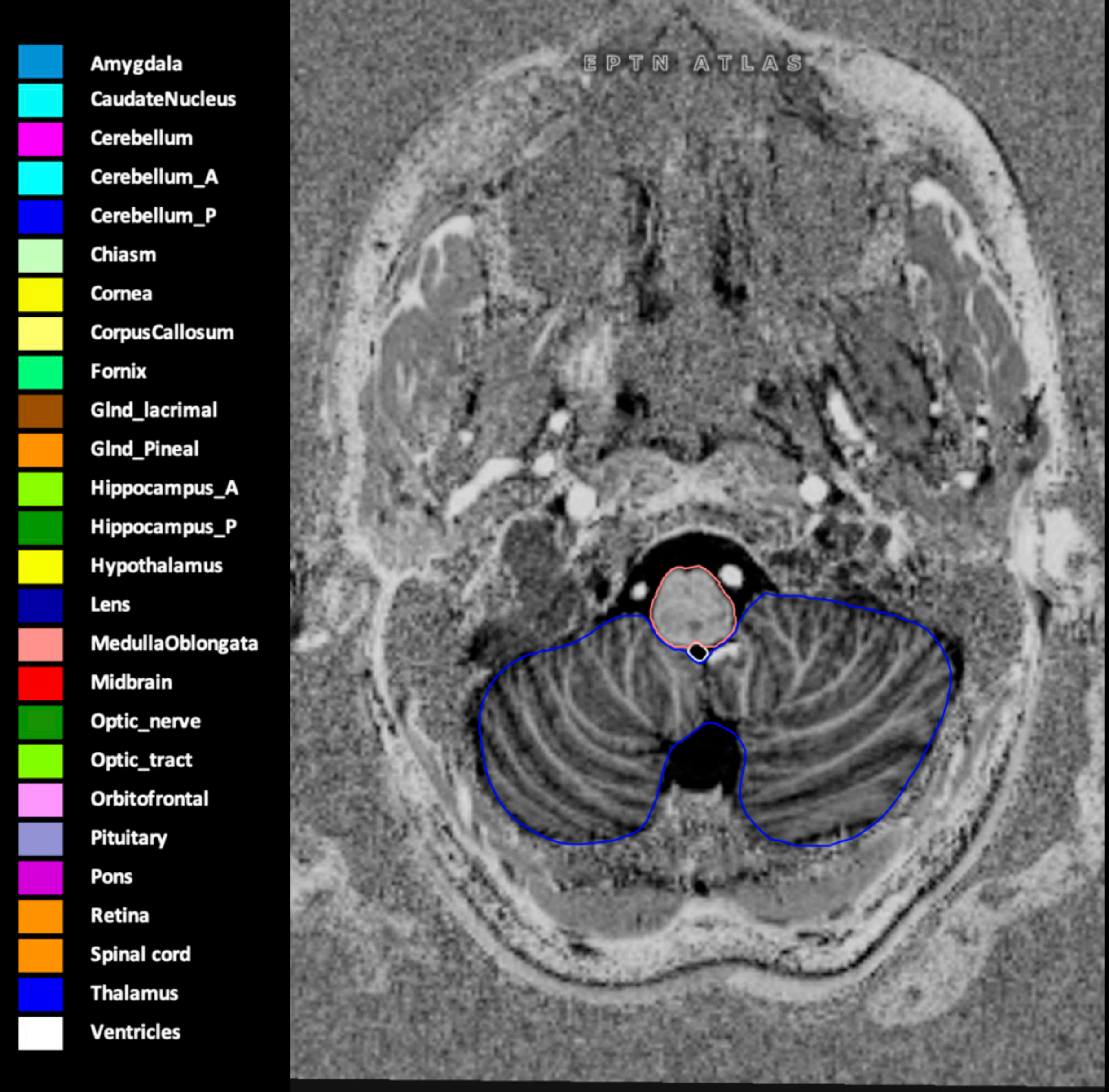

EPTN ATLAS
Amygdala
CaudateNucleus
Cerebellum
Cerebellum_A
Cerebellum_P
Chiasm
Cornea
CorpusCallosum
Fornix
Glnd_lacrimal
Glnd_Pineal
Hippocampus_A
Hippocampus_P
Hypothalamus
Lens
MedullaOblongata
Midbrain
Optic_nerve
Optic_tract
Orbitofrontal
Pituitary
Pons
Retina
Spinal cord
Thalamus
Ventricles

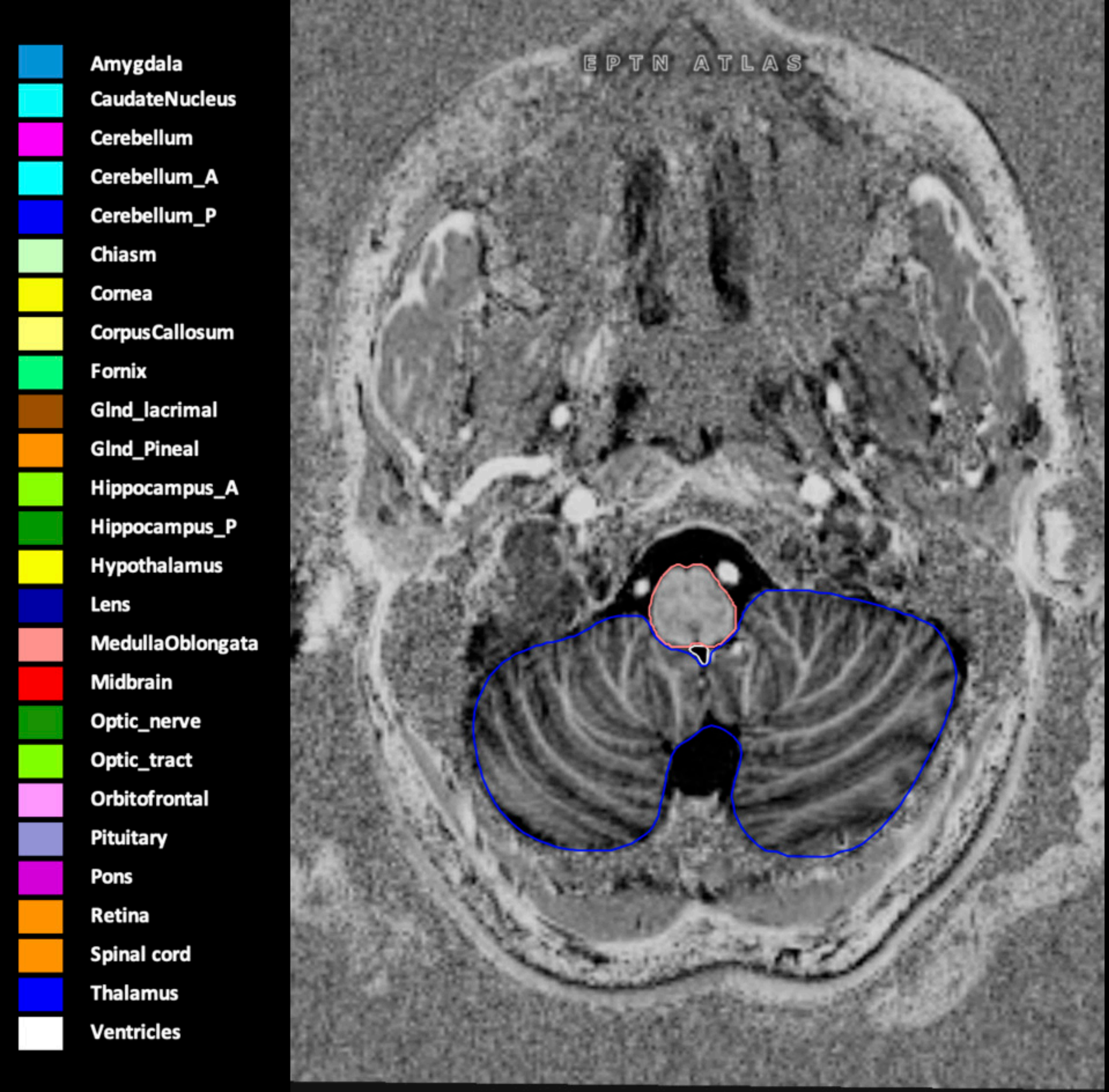

EPTN ATLAS
Amygdala
CaudateNucleus
Cerebellum
Cerebellum_A
Cerebellum_P
Chiasm
Cornea
CorpusCallosum
Fornix
Glnd_lacrimal
Glnd_Pineal
Hippocampus_A
Hippocampus_P
Hypothalamus
Lens
MedullaOblongata
Midbrain
Optic_nerve
Optic_tract
Orbitofrontal
Pituitary
Pons
Retina
Spinal cord
Thalamus
Ventricles

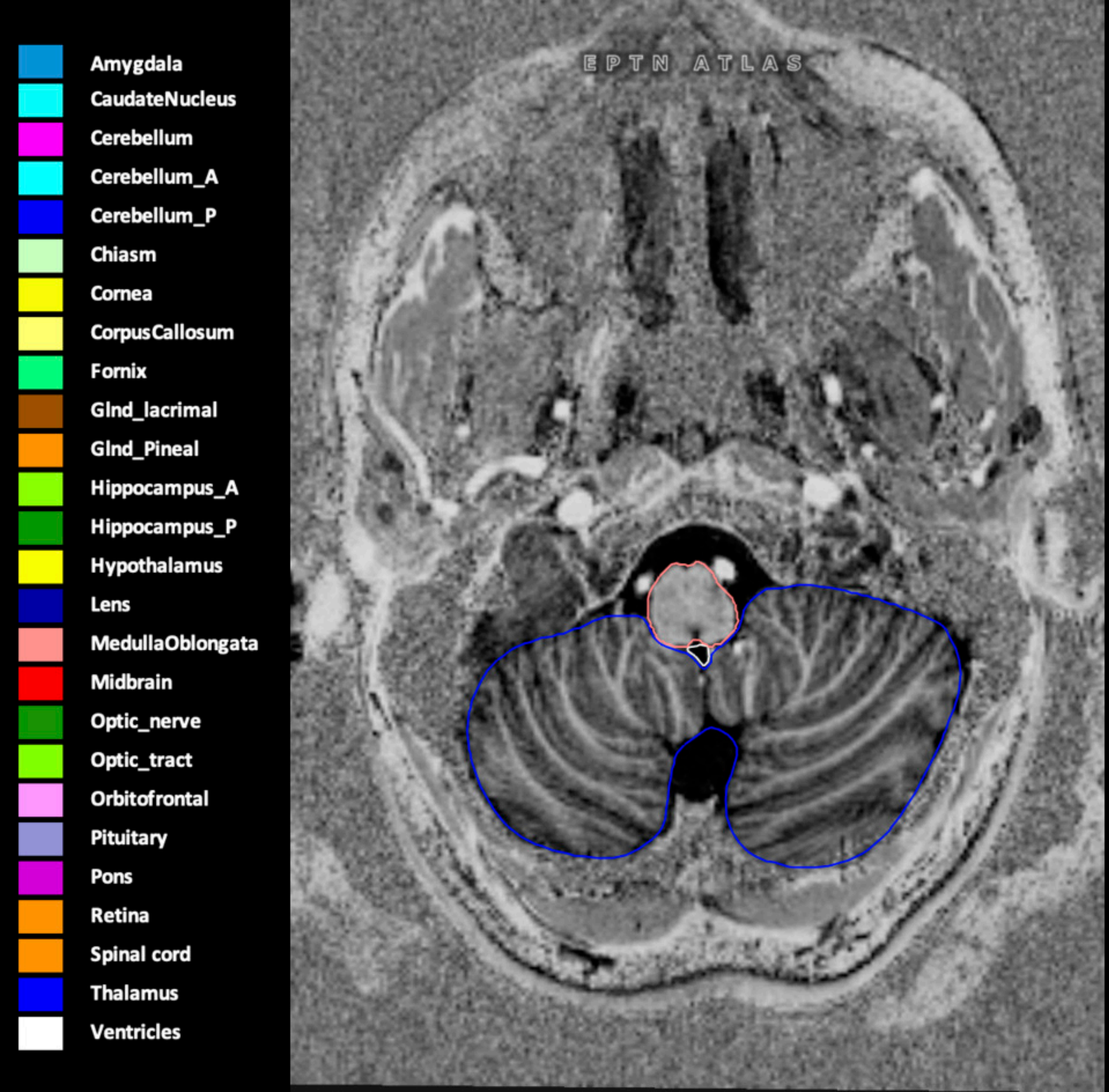

EPTN ATLAS
Amygdala
CaudateNucleus
Cerebellum
Cerebellum_A
Cerebellum_P
Chiasm
Cornea
CorpusCallosum
Fornix
Glnd_lacrimal
Glnd_Pineal
Hippocampus_A
Hippocampus_P
Hypothalamus
Lens
MedullaOblongata
Midbrain
Optic_nerve
Optic_tract
Orbitofrontal
Pituitary
Pons
Retina
Spinal cord
Thalamus
Ventricles

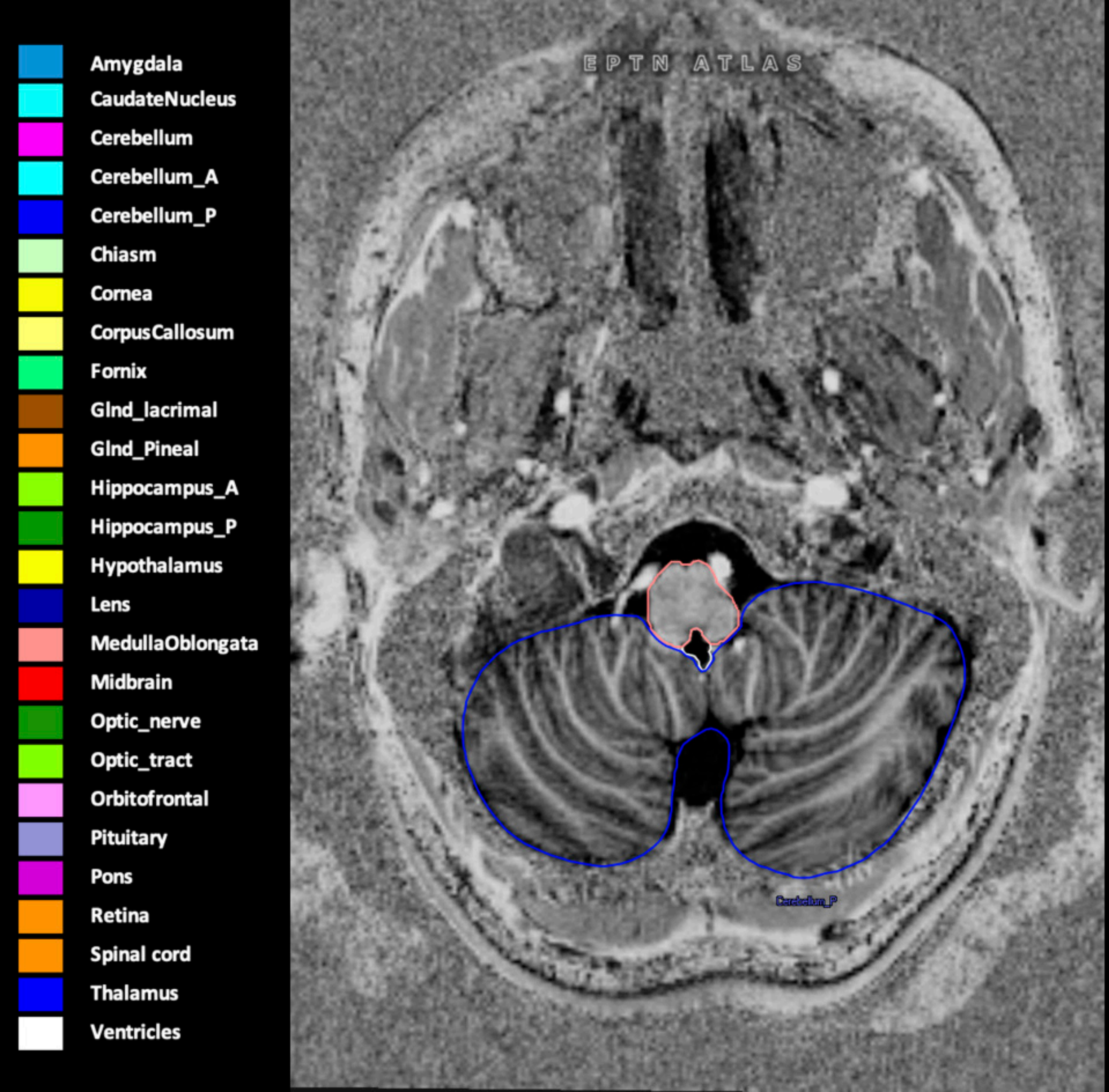

EPTN ATLAS
Amygdala
CaudateNucleus
Cerebellum
Cerebellum_A
Cerebellum_P
Chiasm
Cornea
CorpusCallosum
Fornix
Glnd_lacrimal
Glnd_Pineal
Hippocampus_A
Hippocampus_P
Hypothalamus
Lens
MedullaOblongata
Midbrain
Optic_nerve
Optic_tract
Orbitofrontal
Pituitary
Pons
Retina
Spinal cord
Thalamus
Ventricles

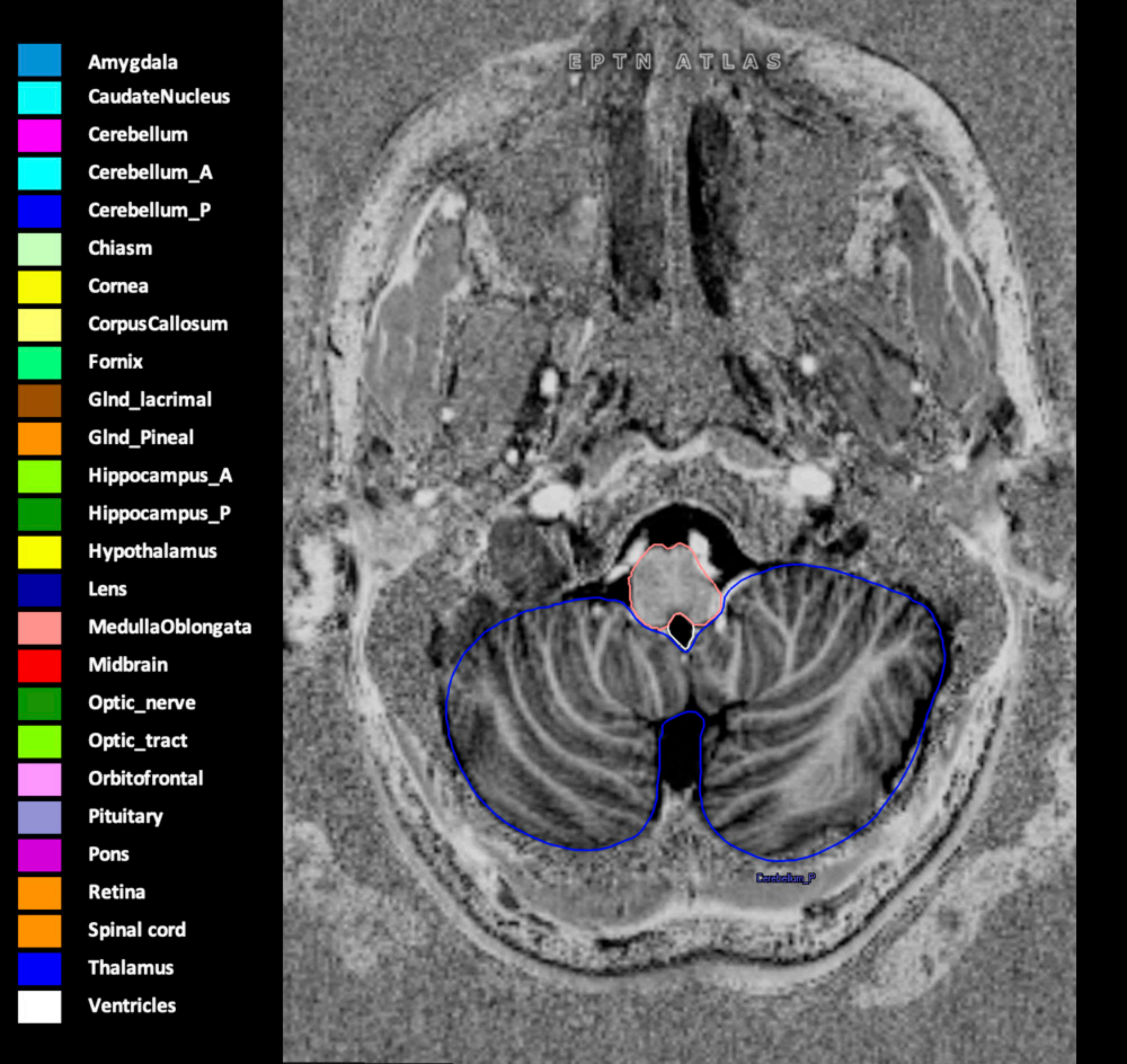

EPTN ATLAS
Amygdala
CaudateNucleus
Cerebellum
Cerebellum_A
Cerebellum_P
Chiasm
Cornea
CorpusCallosum
Fornix
Glnd_lacrimal
Glnd_Pineal
Hippocampus_A
Hippocampus_P
Hypothalamus
Lens
MedullaOblongata
Midbrain
Optic_nerve
Optic_tract
Orbitofrontal
Pituitary
Pons
Retina
Spinal cord
Thalamus
Ventricles


EPTN ATLAS
Amygdala
CaudateNucleus
Cerebellum
Cerebellum_A
Cerebellum_P
Chiasm
Cornea
CorpusCallosum
Fornix
Glnd_lacrimal
Glnd_Pineal
Hippocampus_A
Hippocampus_P
Hypothalamus
Lens
MedullaOblongata
Midbrain
Optic_nerve
Optic_tract
Orbitofrontal
Pituitary
Pons
Retina
Spinal cord
Thalamus
Ventricles

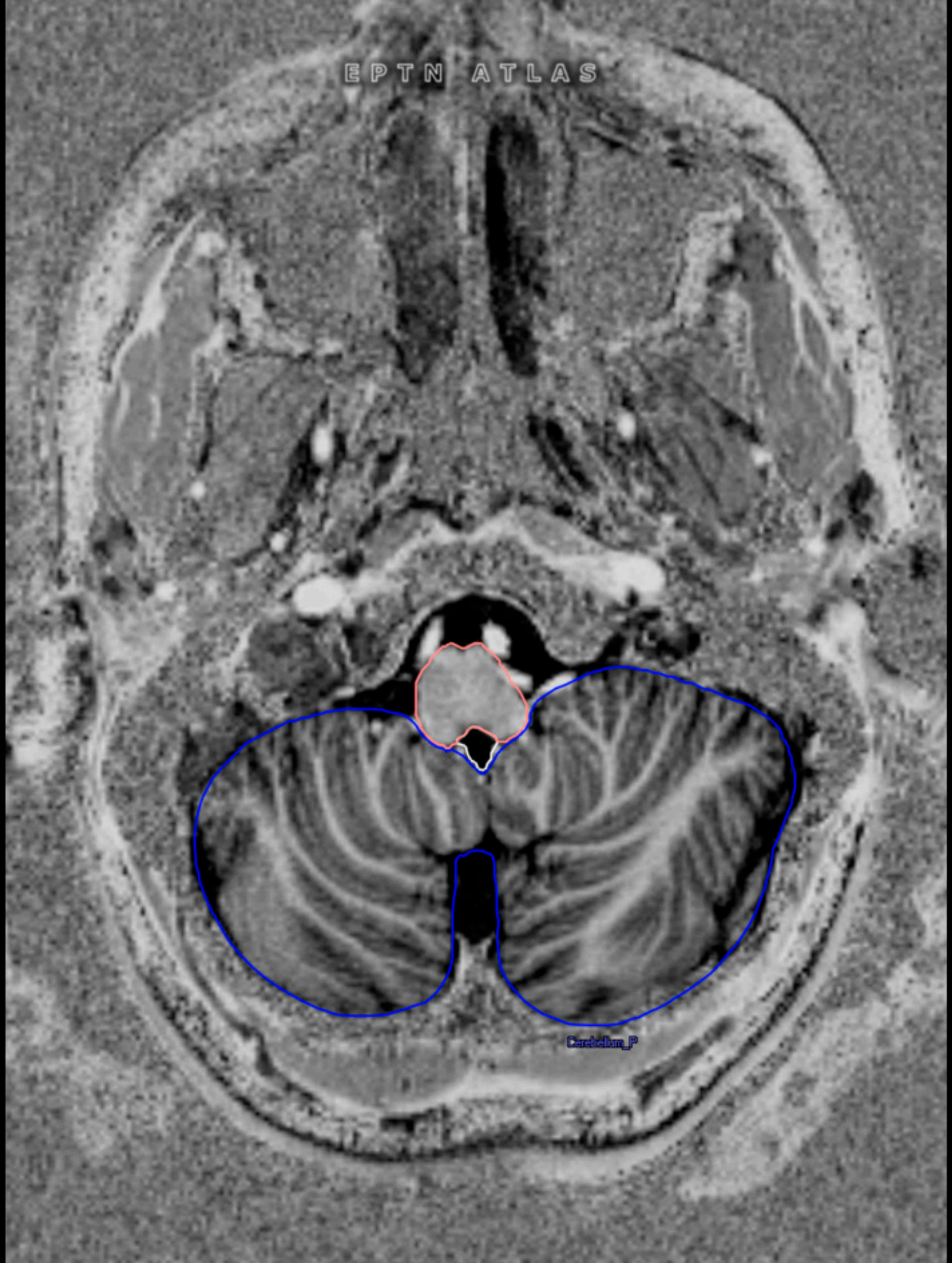

EPTN ATLAS
Amygdala
CaudateNucleus
Cerebellum
Cerebellum_A
Cerebellum_P
Chiasm
Cornea
CorpusCallosum
Fornix
Glnd_lacrimal
Glnd_Pineal
Hippocampus_A
Hippocampus_P
Hypothalamus
Lens
MedullaOblongata
Midbrain
Optic_nerve
Optic_tract
Orbitofrontal
Pituitary
Pons
Retina
Spinal cord
Thalamus
Ventricles

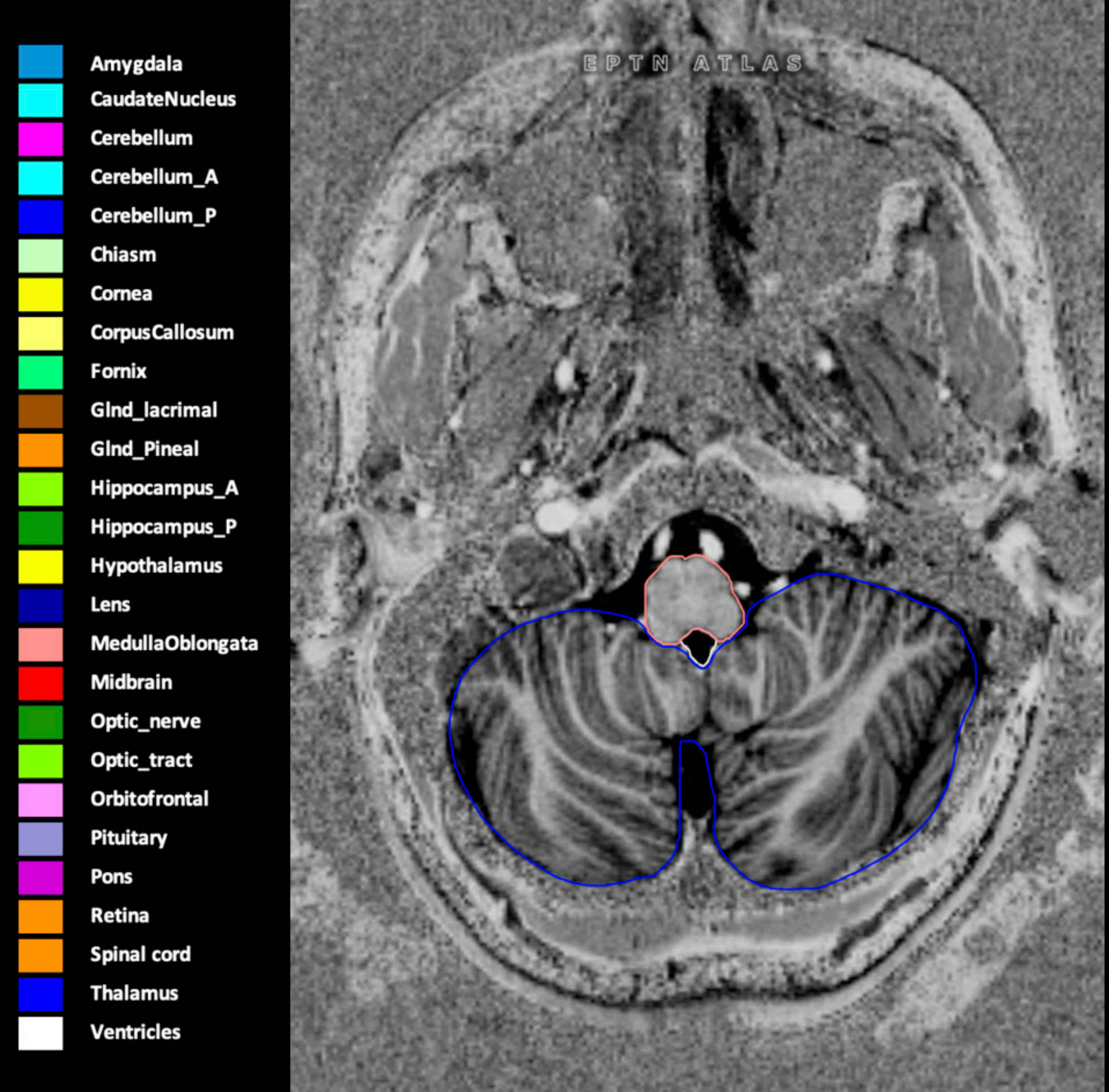

EPTN ATLAS
Amygdala
CaudateNucleus
Cerebellum
Cerebellum_A
Cerebellum_P
Chiasm
Cornea
CorpusCallosum
Fornix
Glnd_lacrimal
Glnd_Pineal
Hippocampus_A
Hippocampus_P
Hypothalamus
Lens
MedullaOblongata
Midbrain
Optic_nerve
Optic_tract
Orbitofrontal
Pituitary
Pons
Retina
Spinal cord
Thalamus
Ventricles

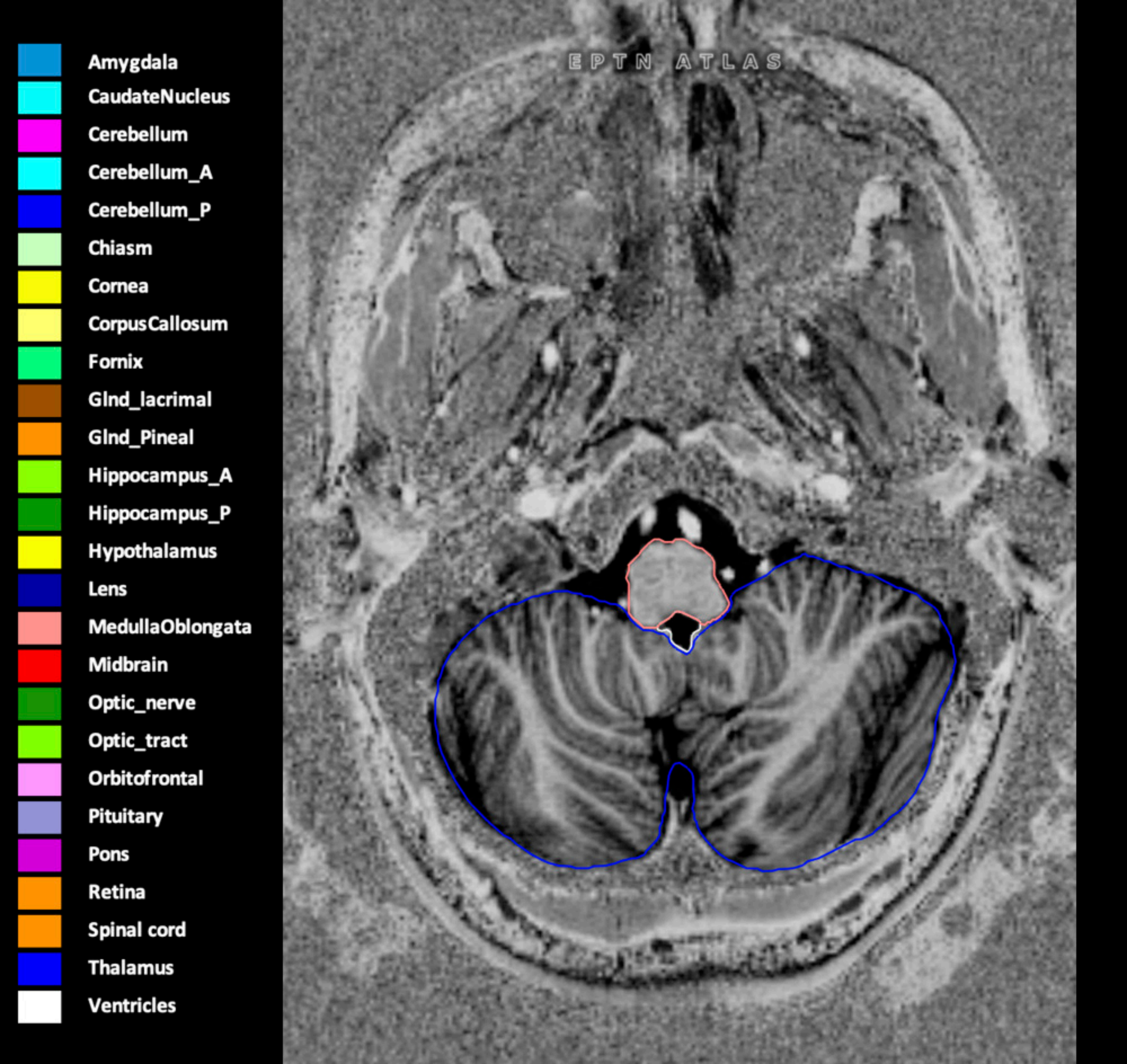

Amygdala
CaudateNucleus
Cerebellum
Cerebellum_A
Cerebellum_P
Chiasm
Cornea
CorpusCallosum
Fornix
Glnd_lacrimal
Glnd_Pineal
Hippocampus_A
Hippocampus_P
Hypothalamus
Lens
MedullaOblongata
Midbrain
Optic_nerve
Optic_tract
Orbitofrontal
Pituitary
Pons
Retina
Spinal cord
Thalamus
Ventricles
EPTN ATLAS
Cerebellum_P


Amygdala
CaudateNucleus
Cerebellum
Cerebellum_A
Cerebellum_P
Chiasm
Cornea
CorpusCallosum
Fornix
Glnd_lacrimal
Glnd_Pineal
Hippocampus_A
Hippocampus_P
Hypothalamus
Lens
MedullaOblongata
Midbrain
Optic_nerve
Optic_tract
Orbitofrontal
Pituitary
Pons
Retina
Spinal cord
Thalamus
Ventricles
EPTN ATLAS
Cerebellum_P

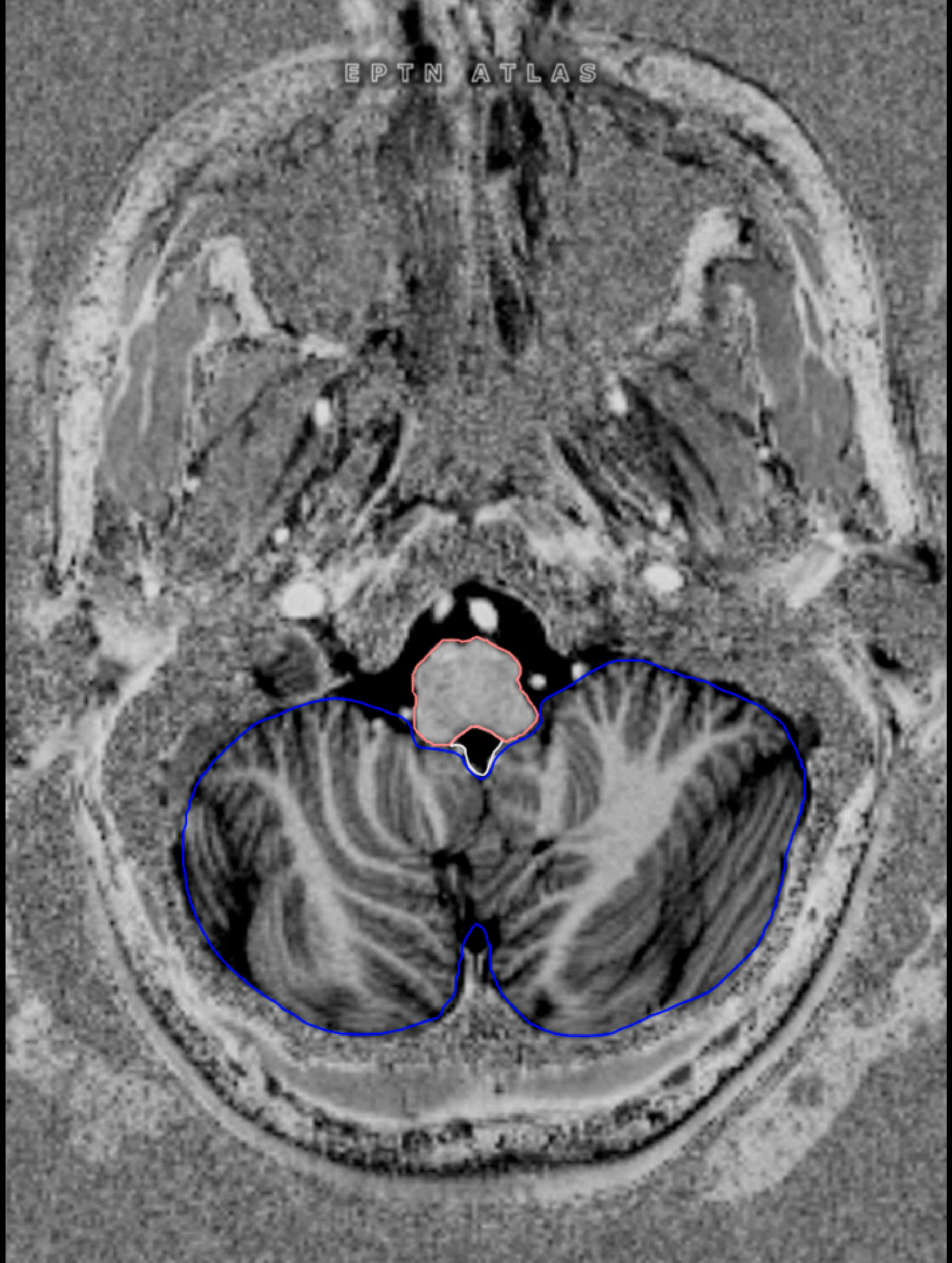
Amygdala
CaudateNucleus
Cerebellum
Cerebellum_A
Cerebellum_P
Chiasm
Cornea
CorpusCallosum
Fornix
Glnd_lacrimal
Glnd_Pineal
Hippocampus_A
Hippocampus_P
Hypothalamus
Lens
MedullaOblongata
Midbrain
Optic_nerve
Optic_tract
Orbitofrontal
Pituitary
Pons
Retina
Spinal cord
Thalamus
Ventricles

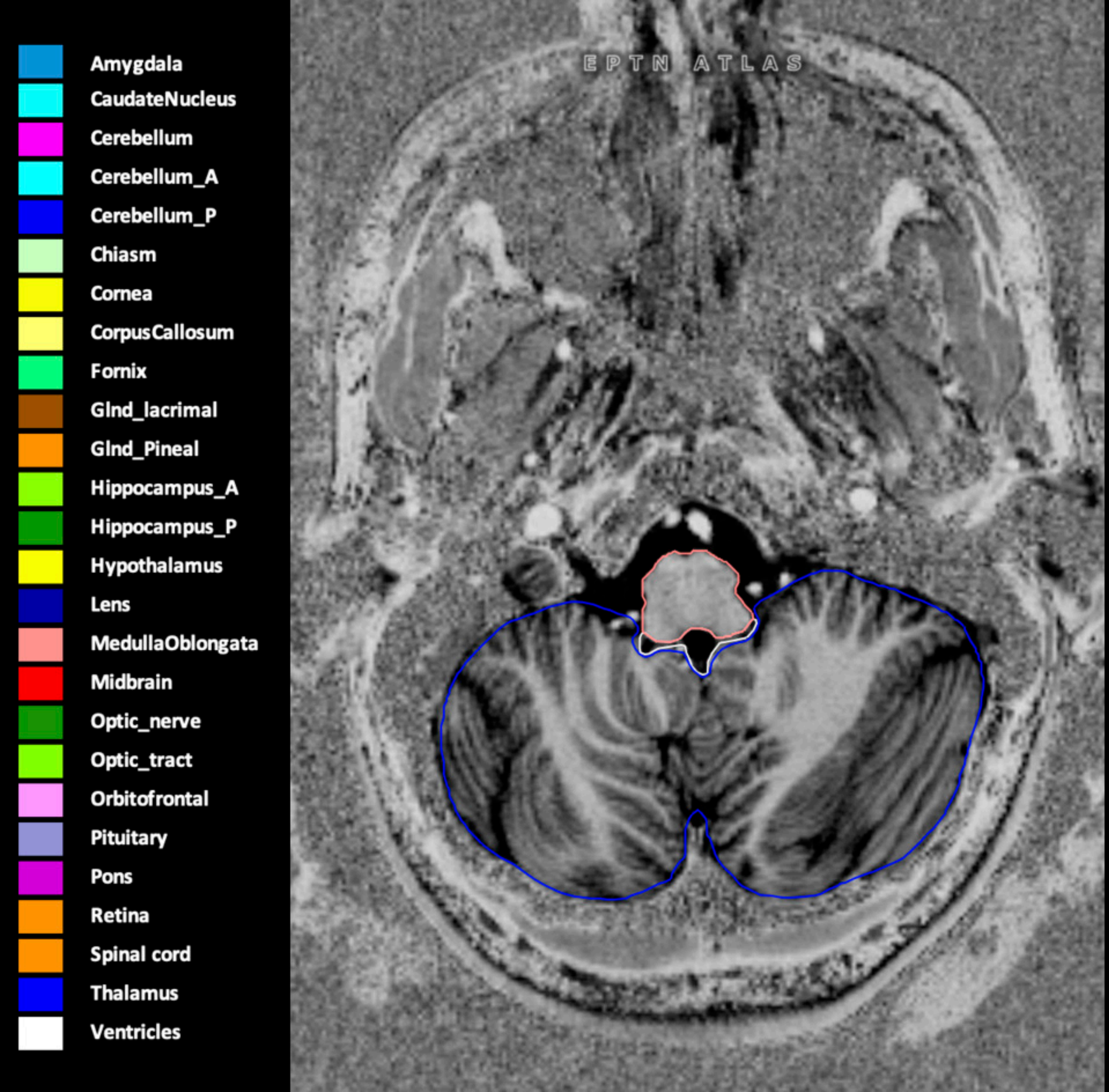


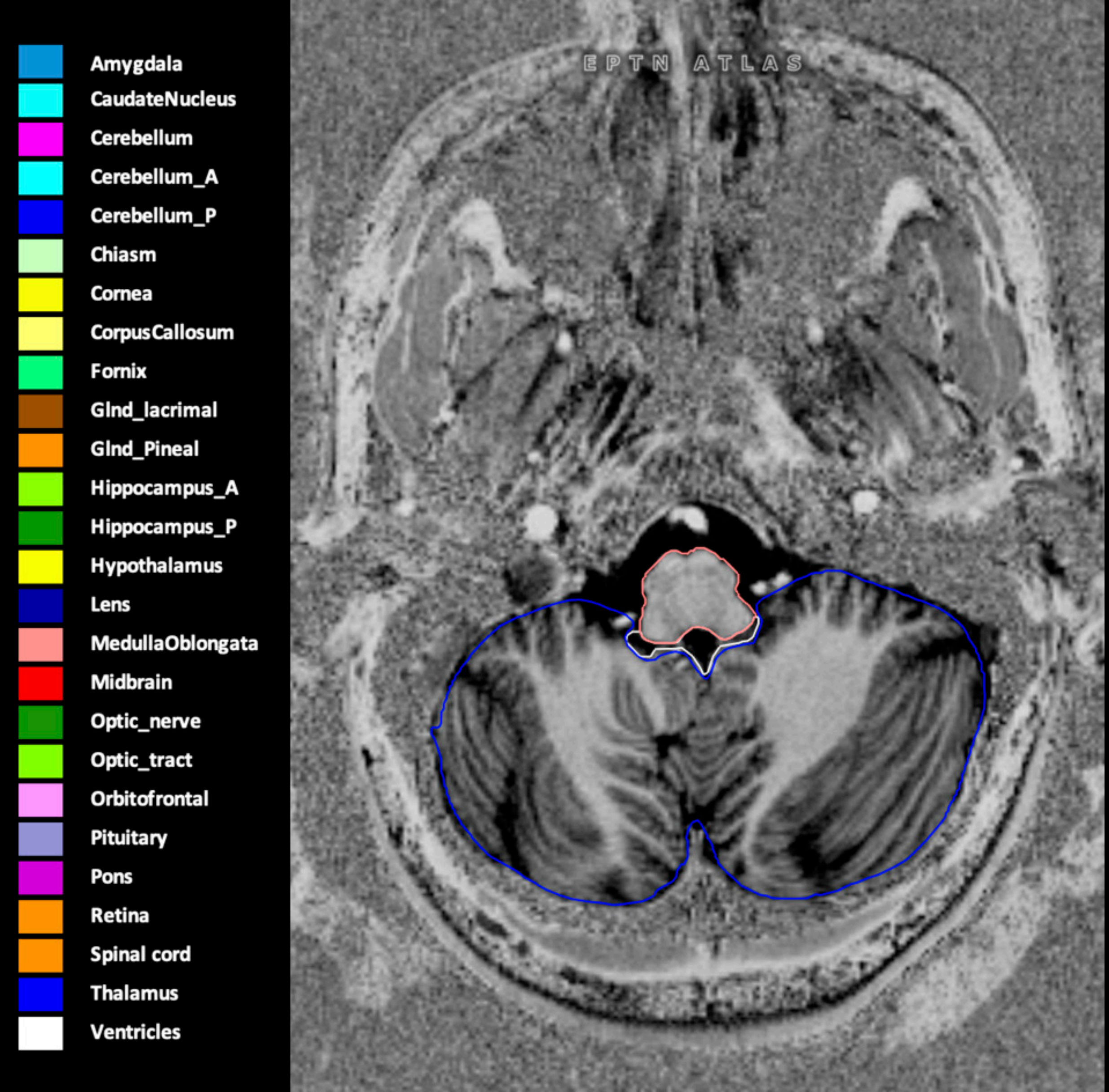

EPTN ATLAS
Amygdala
CaudateNucleus
Cerebellum
Cerebellum_A
Cerebellum_P
Chiasm
Cornea
CorpusCallosum
Fornix
Glnd_lacrimal
Glnd_Pineal
Hippocampus_A
Hippocampus_P
Hypothalamus
Lens
MedullaOblongata
Midbrain
Optic_nerve
Optic_tract
Orbitofrontal
Pituitary
Pons
Retina
Spinal cord
Thalamus
Ventricles

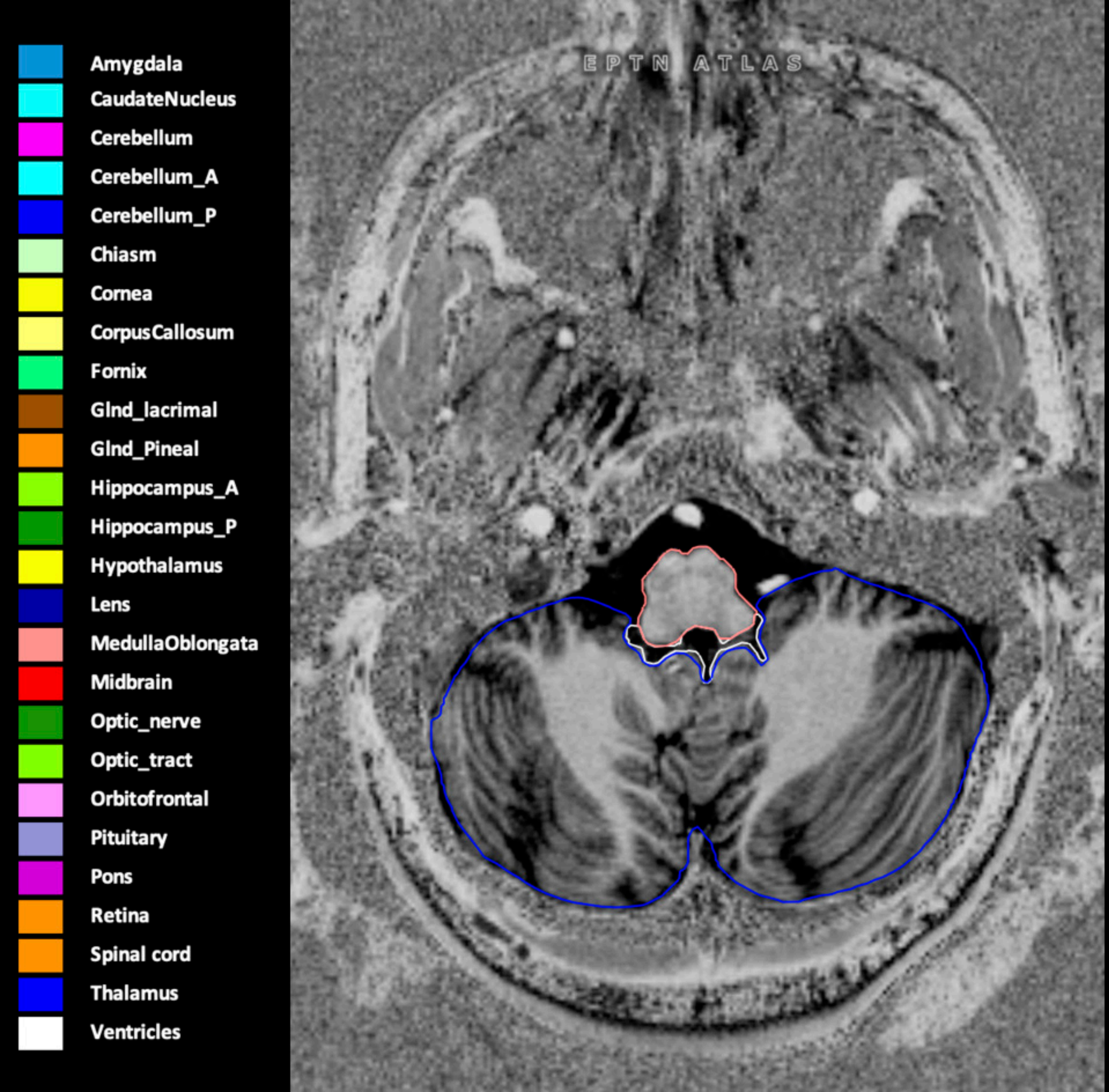

EPTN ATLAS
Amygdala
CaudateNucleus
Cerebellum
Cerebellum_A
Cerebellum_P
Chiasm
Cornea
CorpusCallosum
Fornix
Glnd_lacrimal
Glnd_Pineal
Hippocampus_A
Hippocampus_P
Hypothalamus
Lens
MedullaOblongata
Midbrain
Optic_nerve
Optic_tract
Orbitofrontal
Pituitary
Pons
Retina
Spinal cord
Thalamus
Ventricles

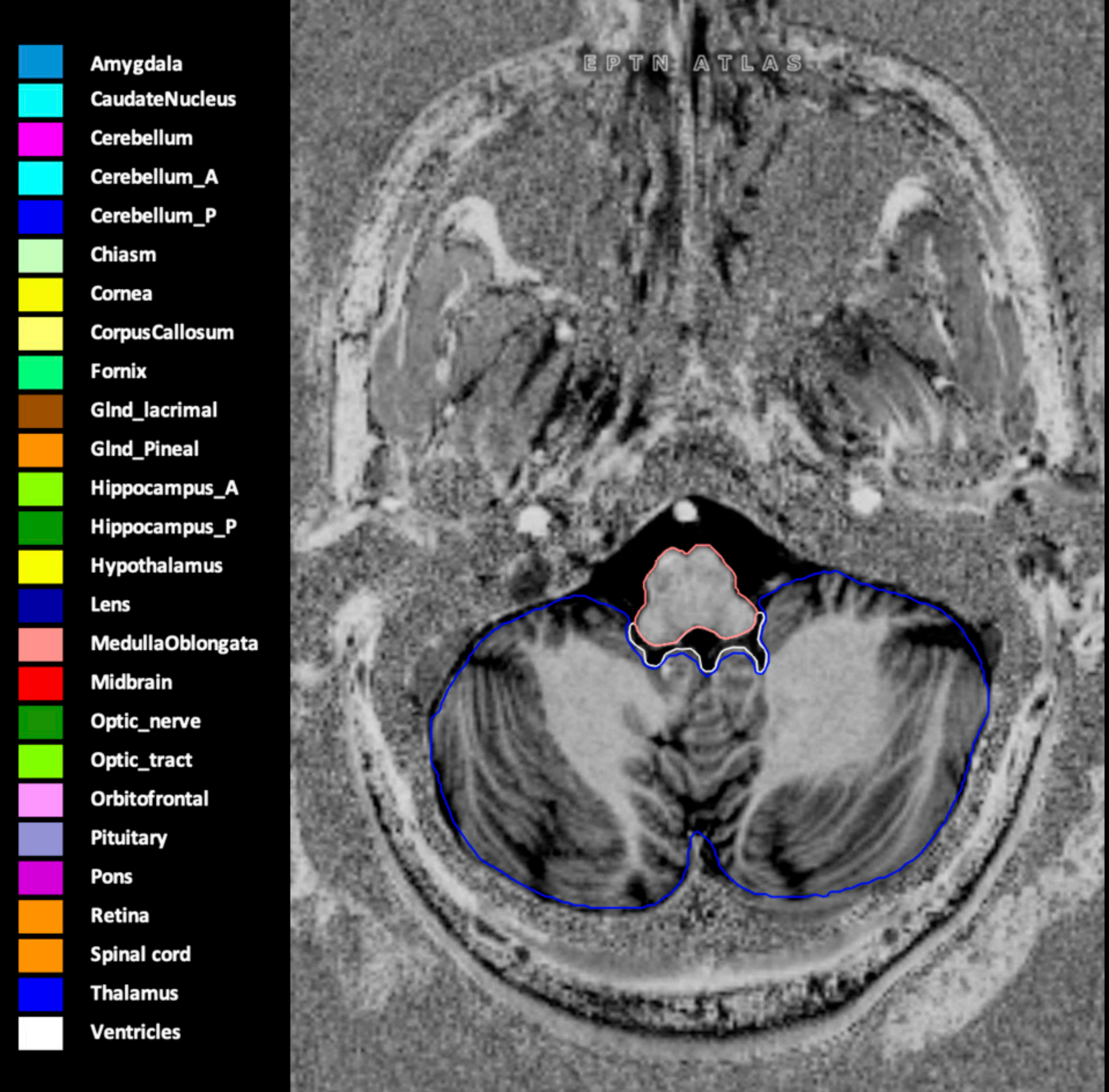
Amygdala
CaudateNucleus
Cerebellum
Cerebellum_A
Cerebellum_P
Chiasm
Cornea
CorpusCallosum
Fornix
Glnd_lacrimal
Glnd_Pineal
Hippocampus_A
Hippocampus_P
Hypothalamus
Lens
MedullaOblongata
Midbrain
Optic_nerve
Optic_tract
Orbitofrontal
Pituitary
Pons
Retina
Spinal cord
Thalamus
Ventricles

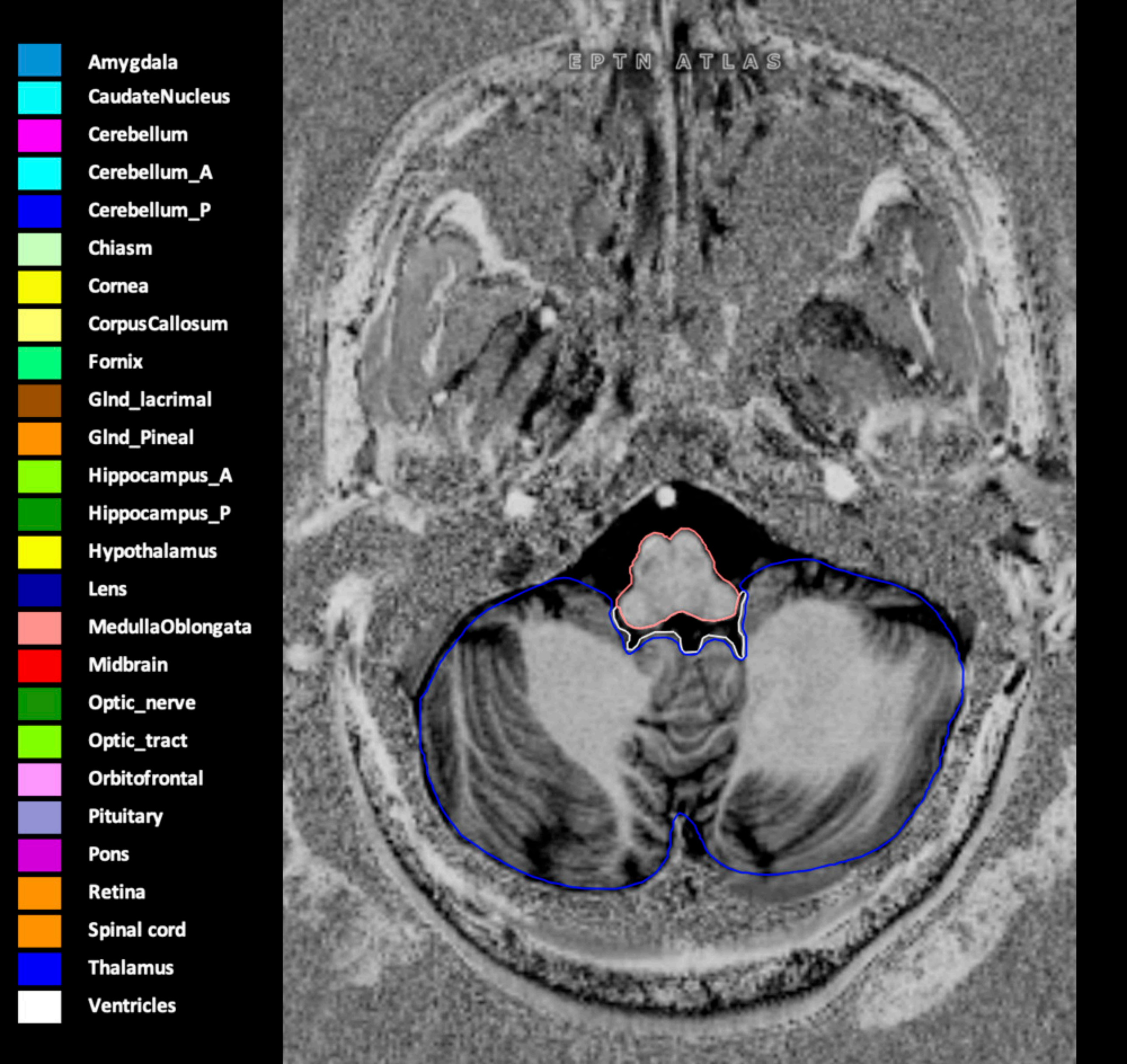


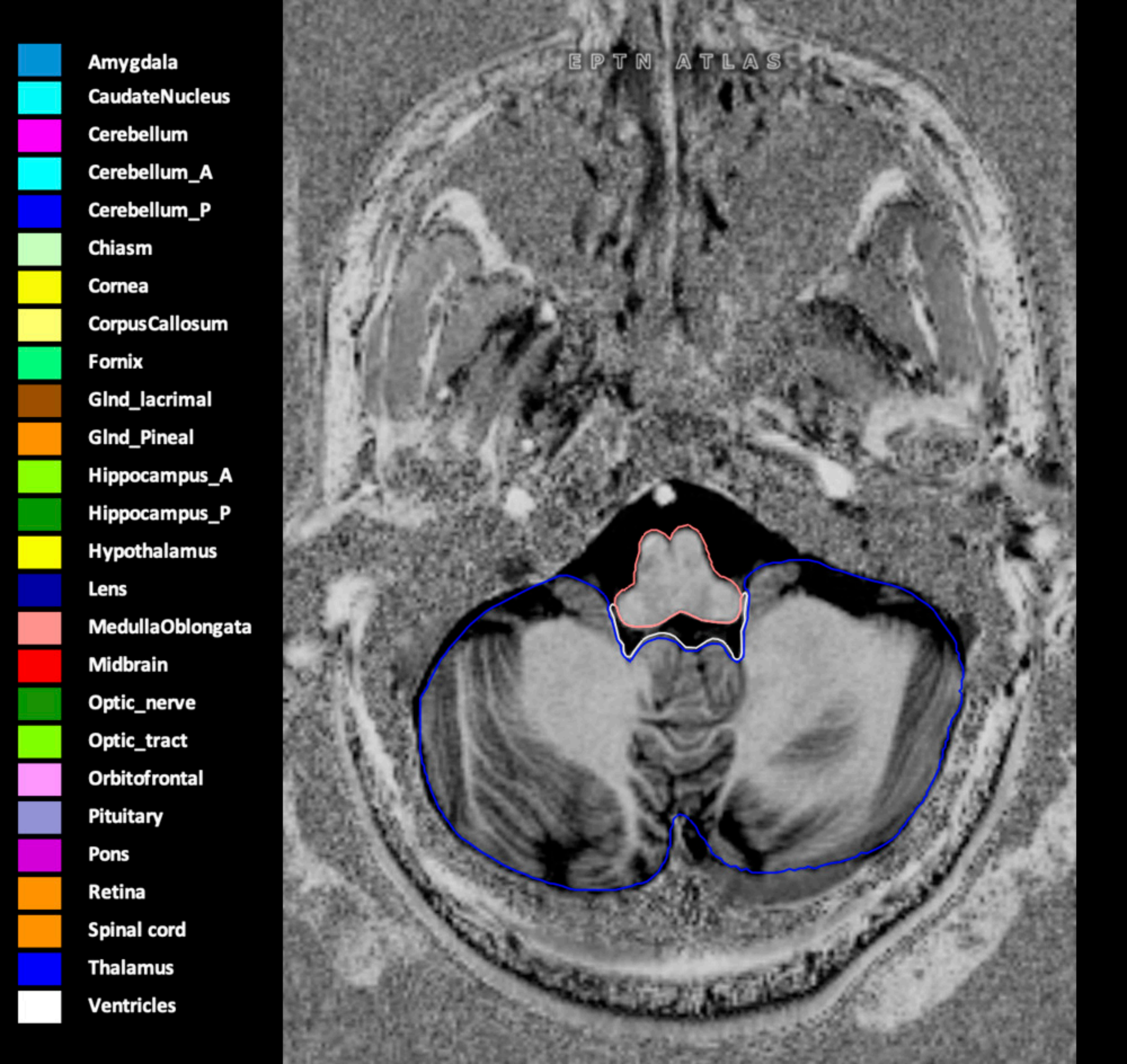

EPTN ATLAS
Amygdala
CaudateNucleus
Cerebellum
Cerebellum_A
Cerebellum_P
Chiasm
Cornea
CorpusCallosum
Fornix
Glnd_lacrimal
Glnd_Pineal
Hippocampus_A
Hippocampus_P
Hypothalamus
Lens
MedullaOblongata
Midbrain
Optic_nerve
Optic_tract
Orbitofrontal
Pituitary
Pons
Retina
Spinal cord
Thalamus
Ventricles

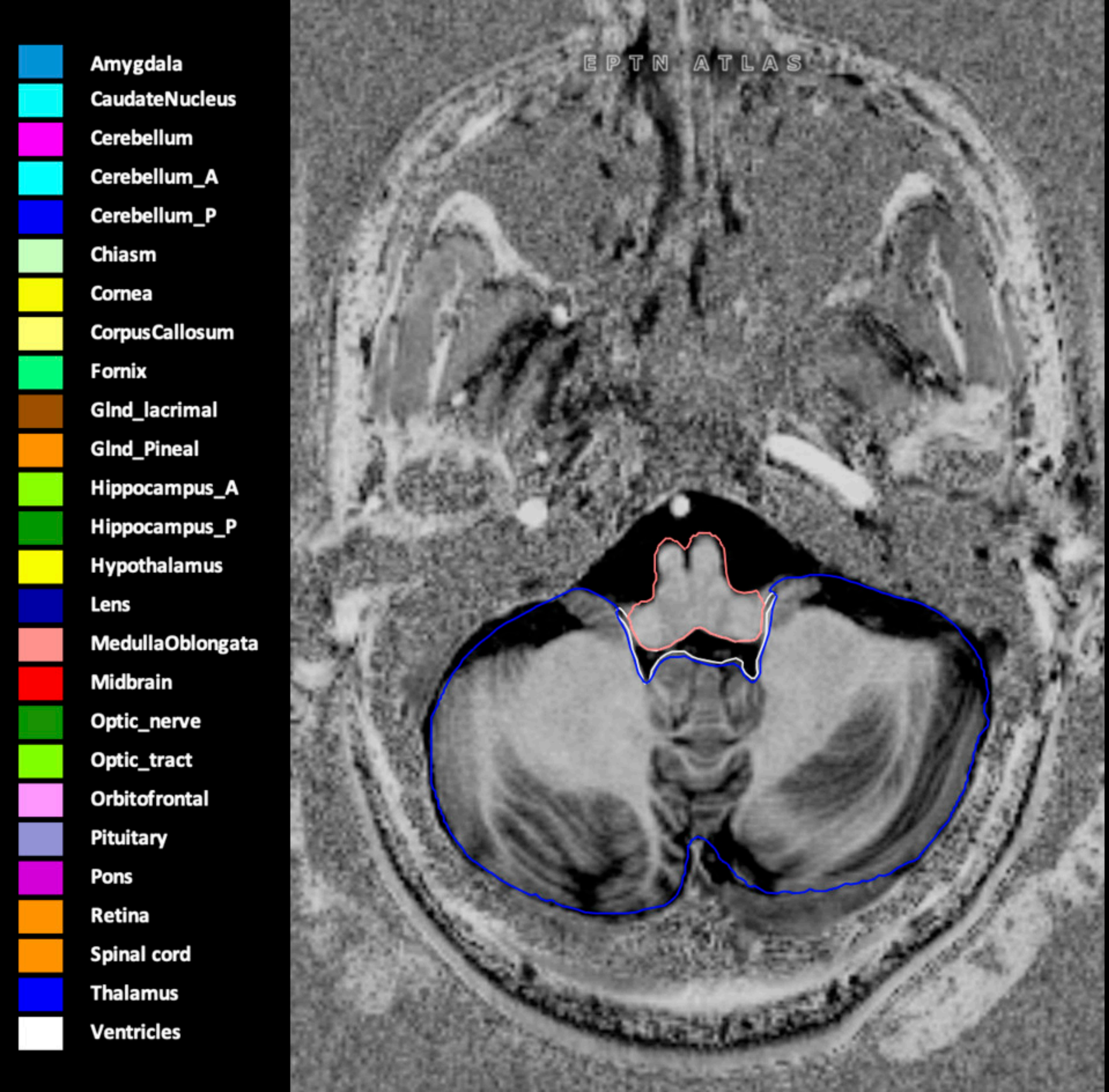

EPTN ATLAS
Amygdala
CaudateNucleus
Cerebellum
Cerebellum_A
Cerebellum_P
Chiasm
Cornea
CorpusCallosum
Fornix
Glnd_lacrimal
Glnd_Pineal
Hippocampus_A
Hippocampus_P
Hypothalamus
Lens
MedullaOblongata
Midbrain
Optic_nerve
Optic_tract
Orbitofrontal
Pituitary
Pons
Retina
Spinal cord
Thalamus
Ventricles

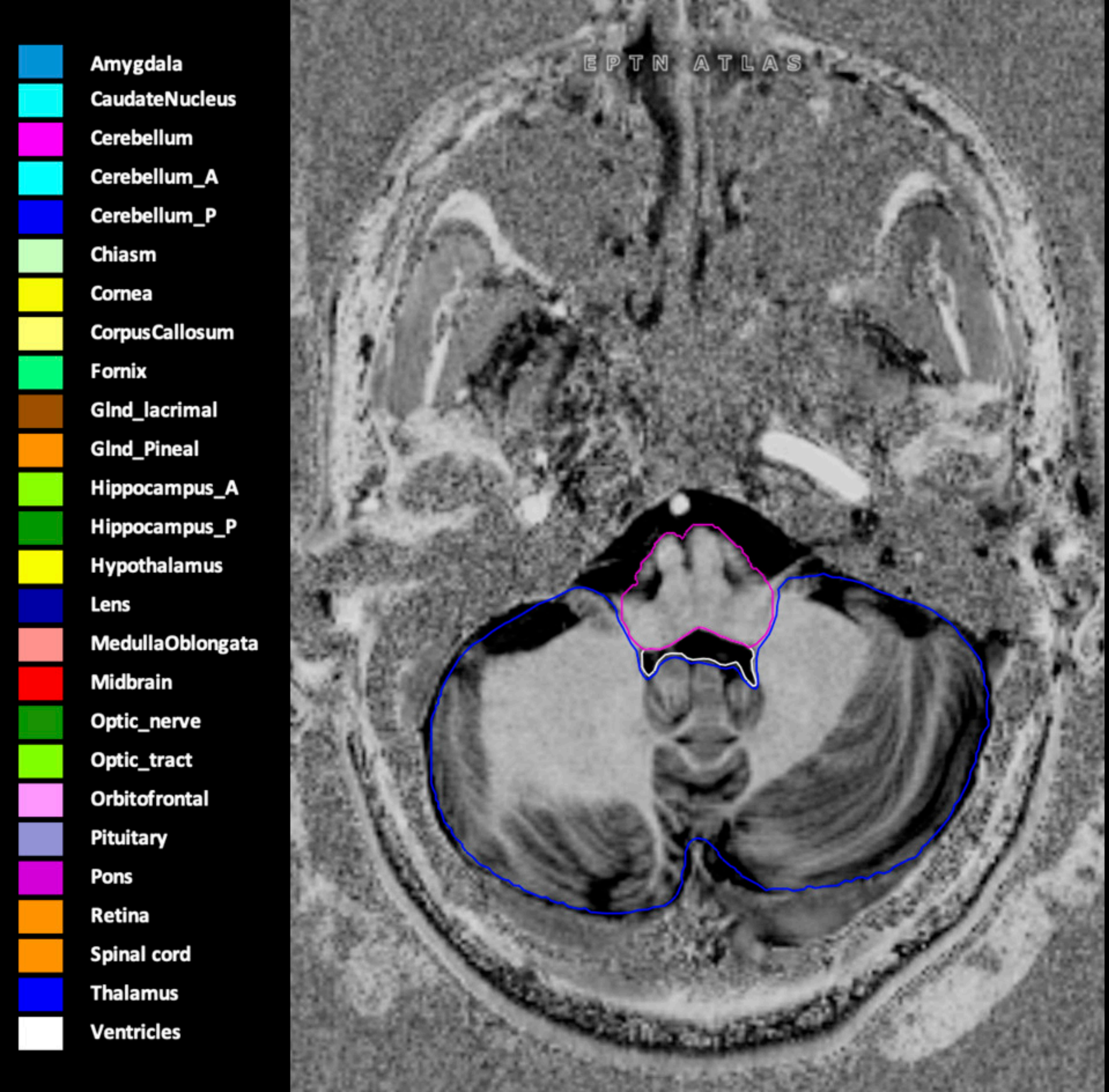

EPTN ATLAS
Amygdala
CaudateNucleus
Cerebellum
Cerebellum_A
Cerebellum_P
Chiasm
Cornea
CorpusCallosum
Fornix
Glnd_lacrimal
Glnd_Pineal
Hippocampus_A
Hippocampus_P
Hypothalamus
Lens
MedullaOblongata
Midbrain
Optic_nerve
Optic_tract
Orbitofrontal
Pituitary
Pons
Retina
Spinal cord
Thalamus
Ventricles

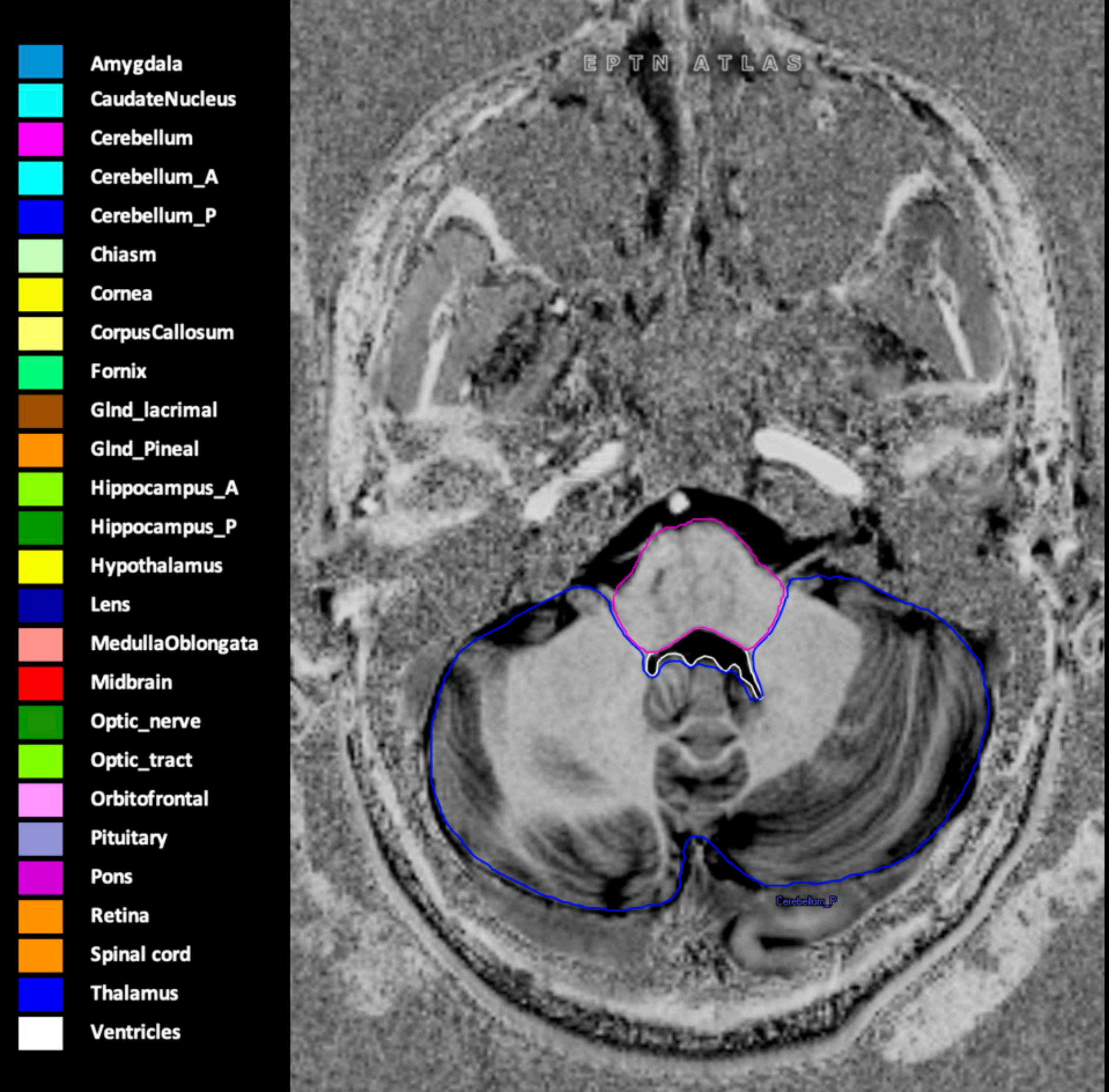

EPTN ATLAS
Amygdala
CaudateNucleus
Cerebellum
Cerebellum_A
Cerebellum_P
Chiasm
Cornea
CorpusCallosum
Fornix
Glnd_lacrimal
Glnd_Pineal
Hippocampus_A
Hippocampus_P
Hypothalamus
Lens
MedullaOblongata
Midbrain
Optic_nerve
Optic_tract
Orbitofrontal
Pituitary
Pons
Retina
Spinal cord
Thalamus
Ventricles


EPTN ATLAS
Amygdala
CaudateNucleus
Cerebellum
Cerebellum_A
Cerebellum_P
Chiasm
Cornea
CorpusCallosum
Fornix
Glnd_lacrimal
Glnd_Pineal
Hippocampus_A
Hippocampus_P
Hypothalamus
Lens
MedullaOblongata
Midbrain
Optic_nerve
Optic_tract
Orbitofrontal
Pituitary
Pons
Retina
Spinal cord
Thalamus
Ventricles

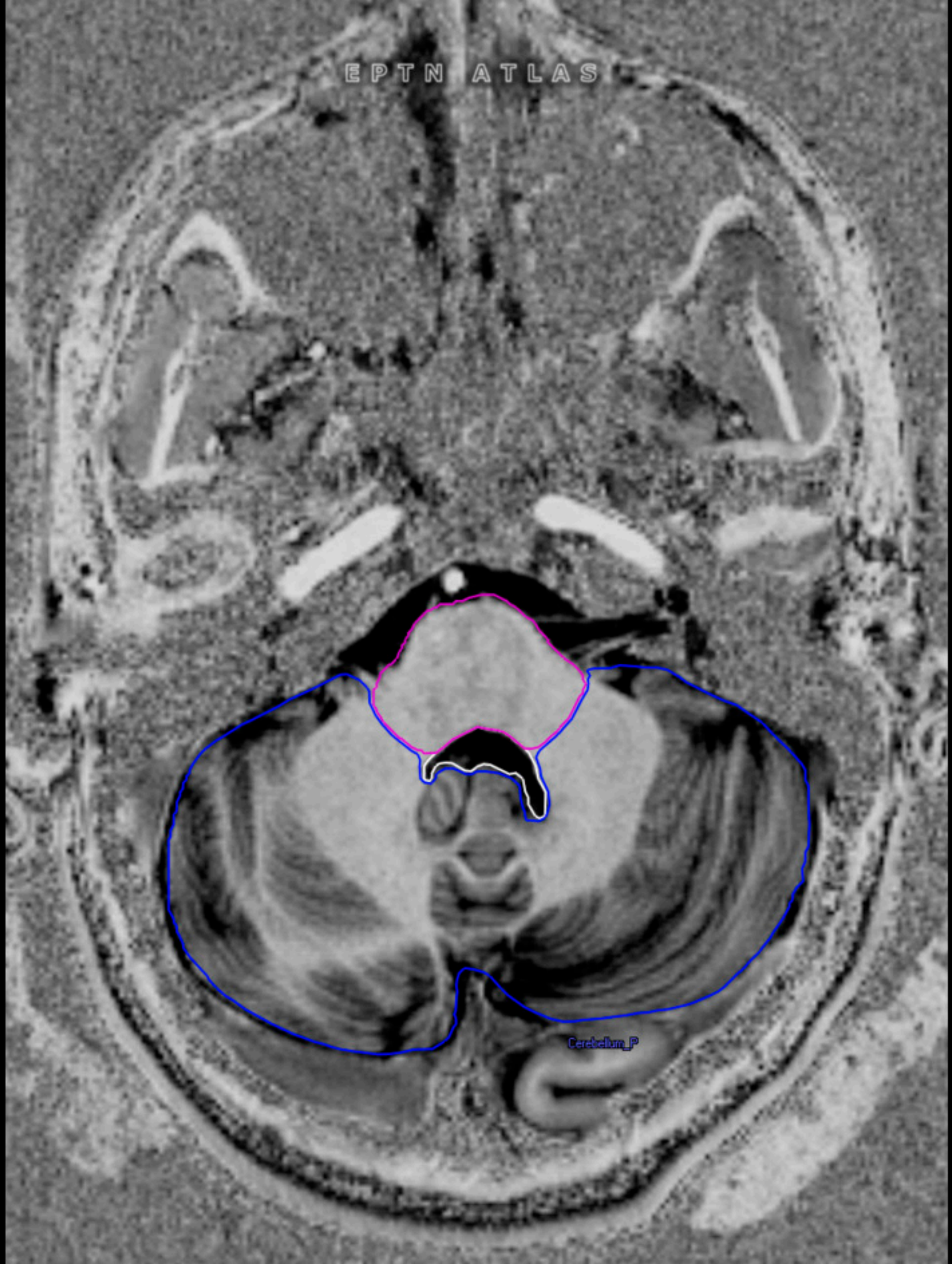

EPTN ATLAS
Amygdala
CaudateNucleus
Cerebellum
Cerebellum_A
Cerebellum_P
Chiasm
Cornea
CorpusCallosum
Fornix
Glnd_lacrimal
Glnd_Pineal
Hippocampus_A
Hippocampus_P
Hypothalamus
Lens
MedullaOblongata
Midbrain
Optic_nerve
Optic_tract
Orbitofrontal
Pituitary
Pons
Retina
Spinal cord
Thalamus
Ventricles

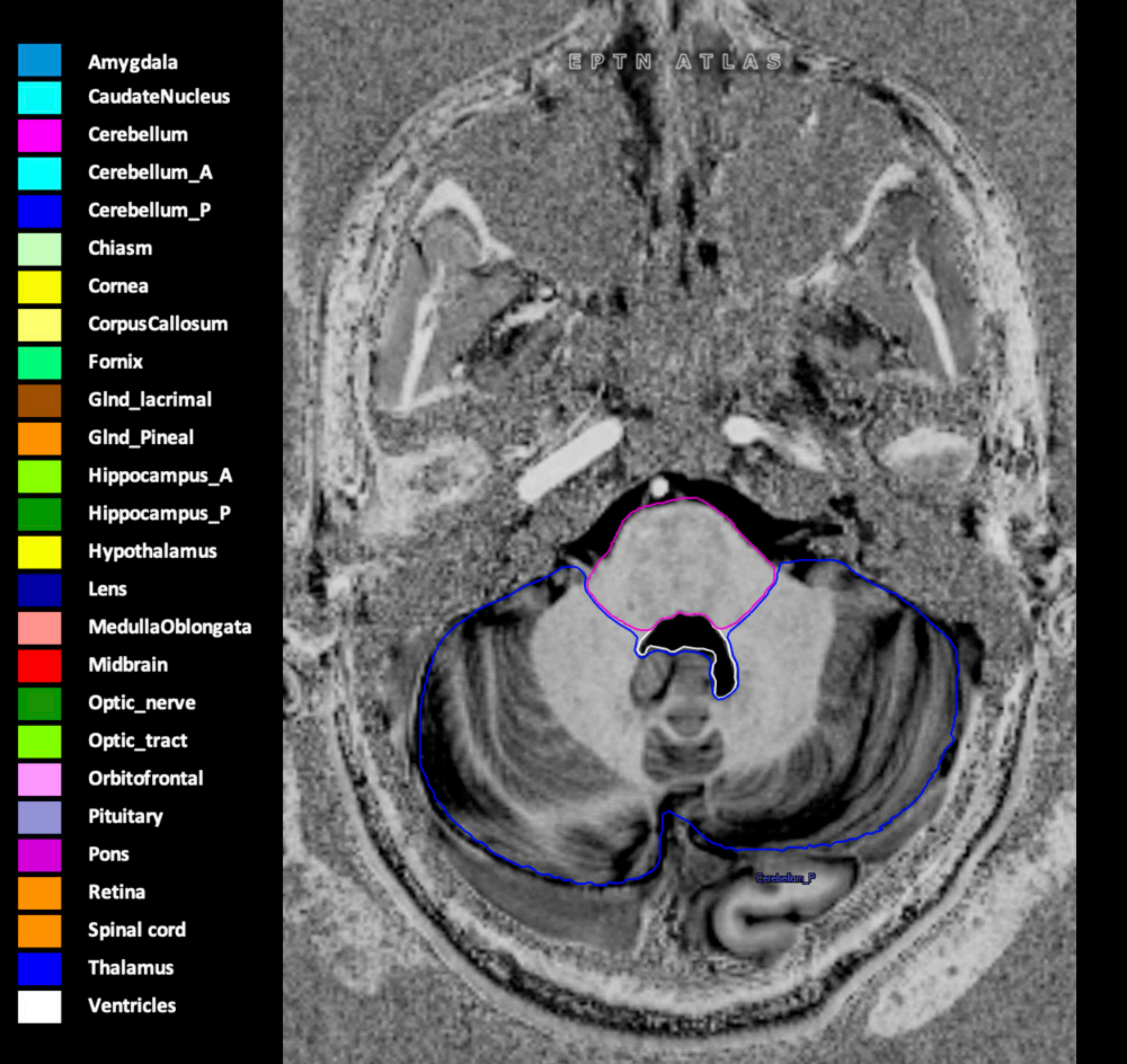

EPTN ATLAS
Amygdala
CaudateNucleus
Cerebellum
Cerebellum_A
Cerebellum_P
Chiasm
Cornea
CorpusCallosum
Fornix
Glnd_lacrimal
Glnd_Pineal
Hippocampus_A
Hippocampus_P
Hypothalamus
Lens
MedullaOblongata
Midbrain
Optic_nerve
Optic_tract
Orbitofrontal
Pituitary
Pons
Retina
Spinal cord
Thalamus
Ventricles

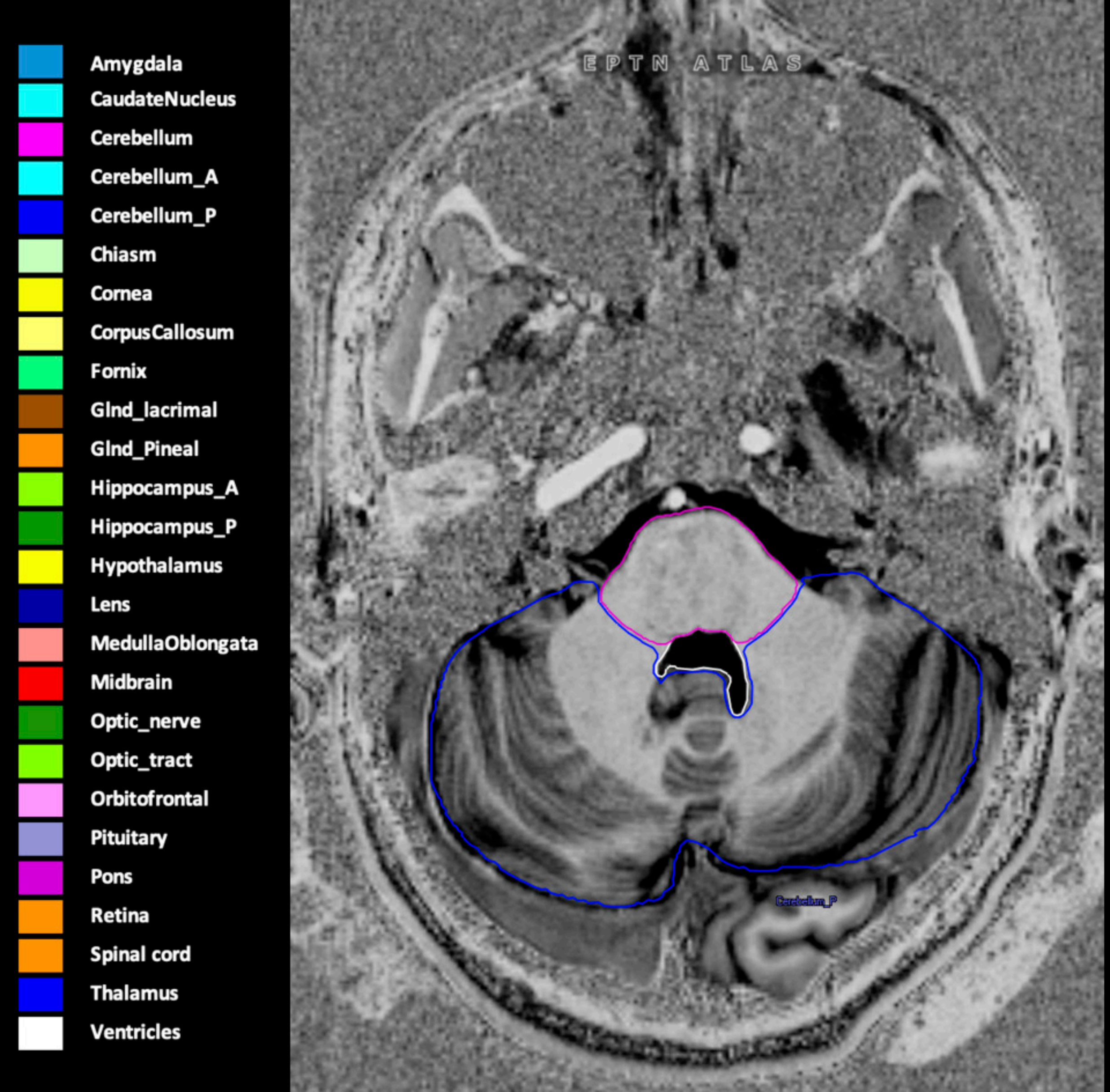

EPTN ATLAS
Amygdala
CaudateNucleus
Cerebellum
Cerebellum_A
Cerebellum_P
Chiasm
Cornea
CorpusCallosum
Fornix
Glnd_lacrimal
Glnd_Pineal
Hippocampus_A
Hippocampus_P
Hypothalamus
Lens
MedullaOblongata
Midbrain
Optic_nerve
Optic_tract
Orbitofrontal
Pituitary
Pons
Retina
Spinal cord
Thalamus
Ventricles

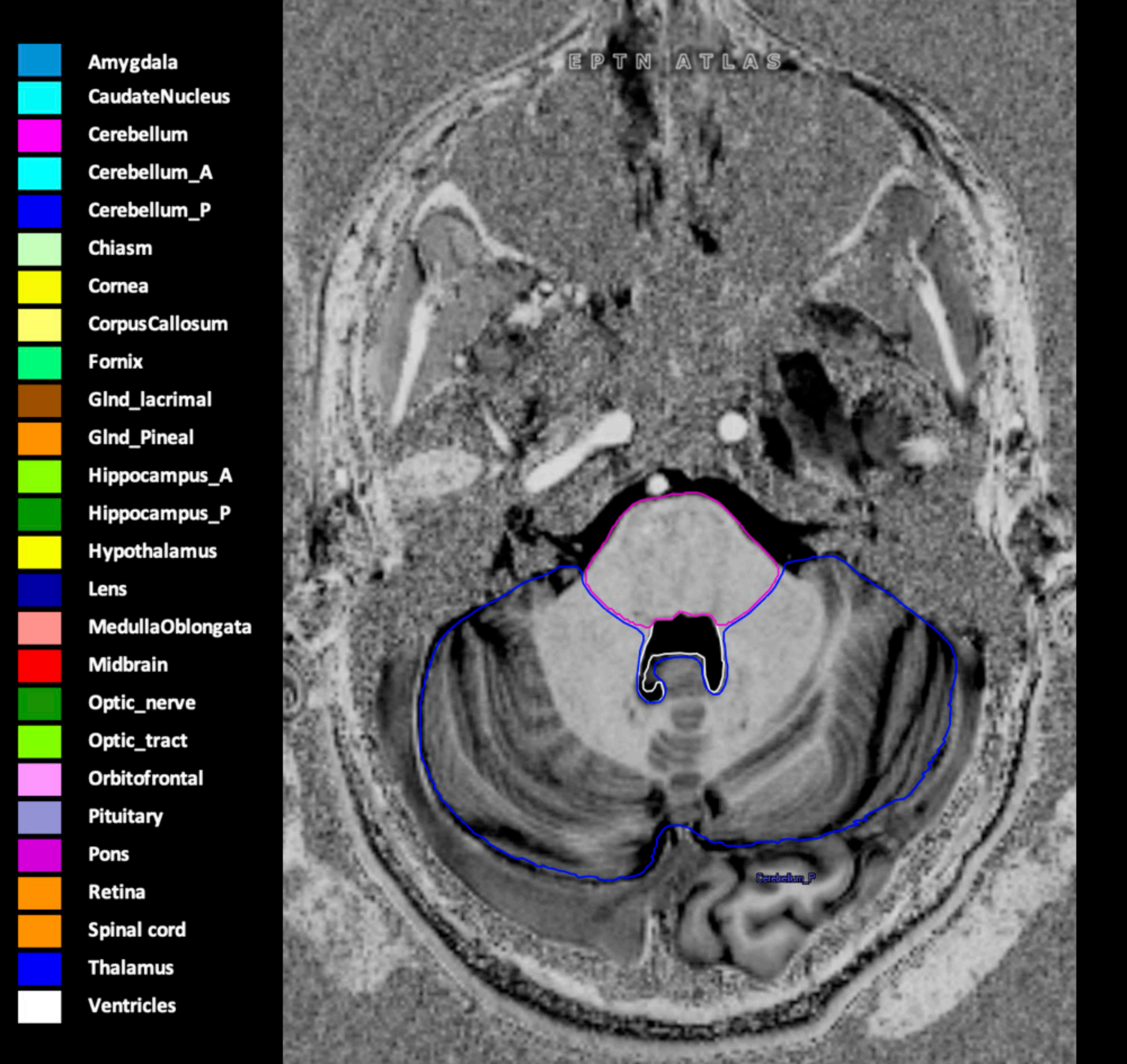

Amygdala
CaudateNucleus
Cerebellum
Cerebellum_A
Cerebellum_P
Chiasm
Cornea
CorpusCallosum
Fornix
Glnd_lacrimal
Glnd_Pineal
Hippocampus_A
Hippocampus_P
Hypothalamus
Lens
MedullaOblongata
Midbrain
Optic_nerve
Optic_tract
Orbitofrontal
Pituitary
Pons
Retina
Spinal cord
Thalamus
Ventricles
EPTN ATLAS
Cerebellum_P

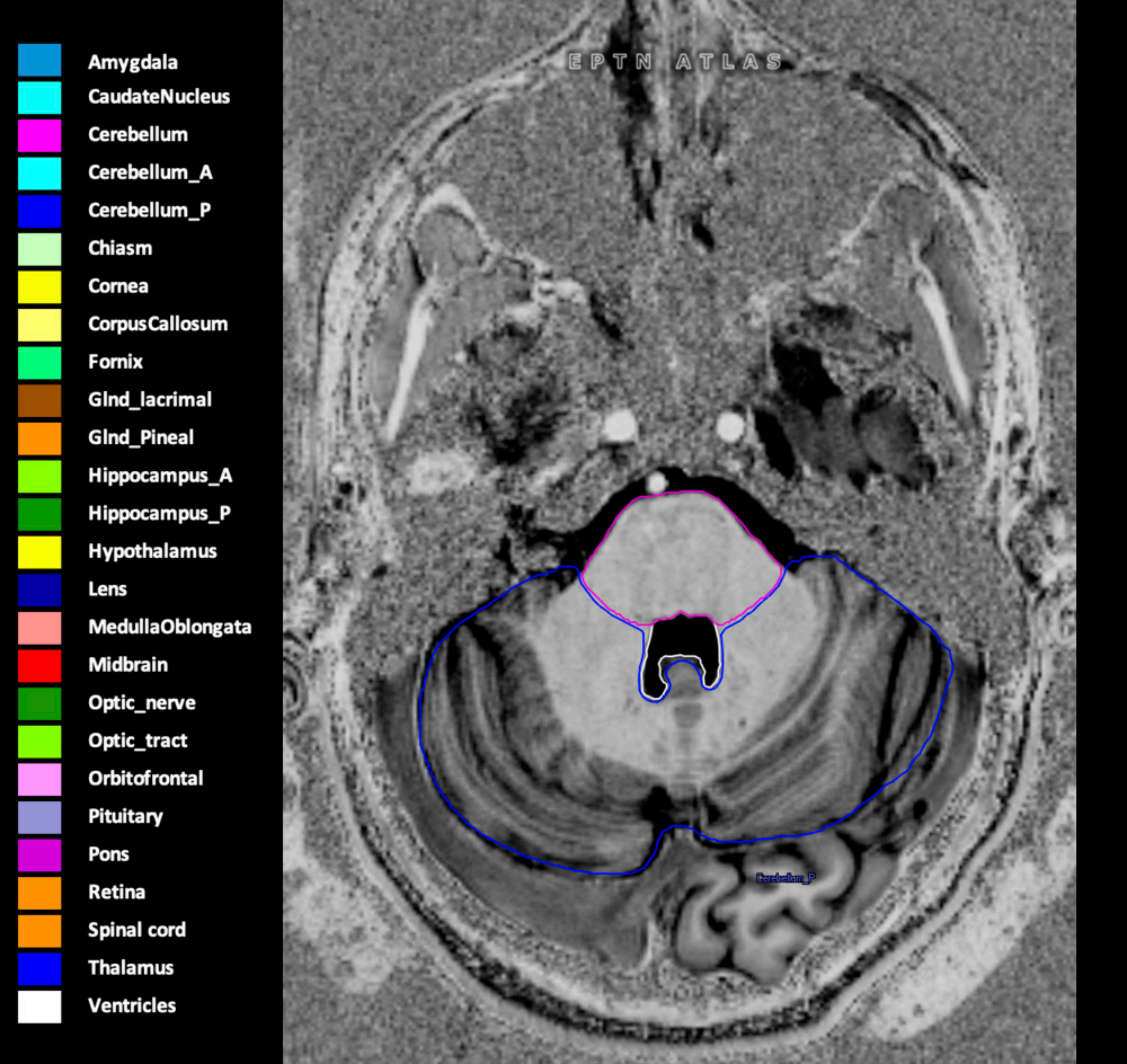
Amygdala
CaudateNucleus
Cerebellum
Cerebellum_A
Cerebellum_P
Chiasm
Cornea
CorpusCallosum
Fornix
Glnd_lacrimal
Glnd_Pineal
Hippocampus_A
Hippocampus_P
Hypothalamus
Lens
MedullaOblongata
Midbrain
Optic_nerve
Optic_tract
Orbitofrontal
Pituitary
Pons
Retina
Spinal cord
Thalamus
Ventricles

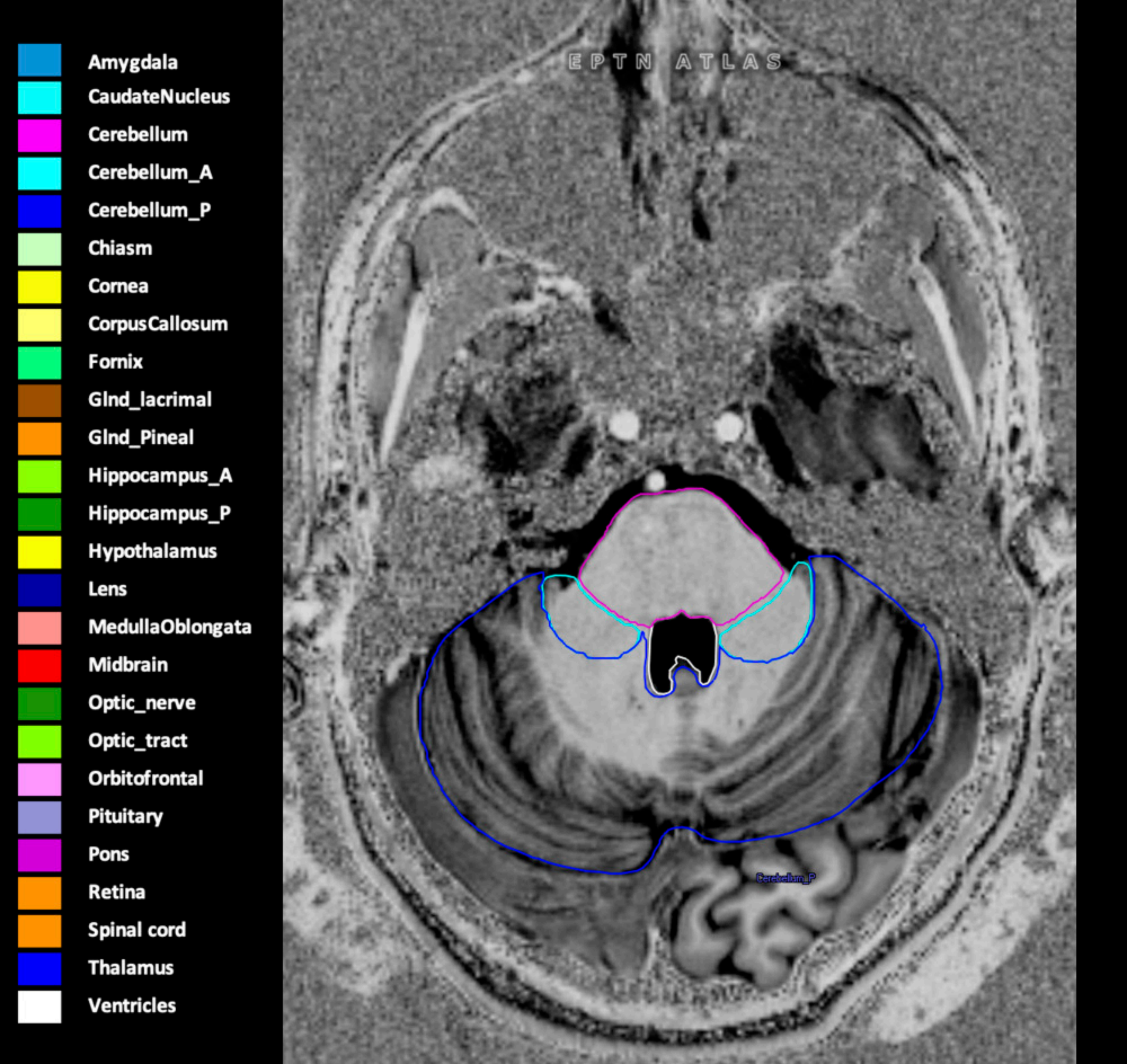


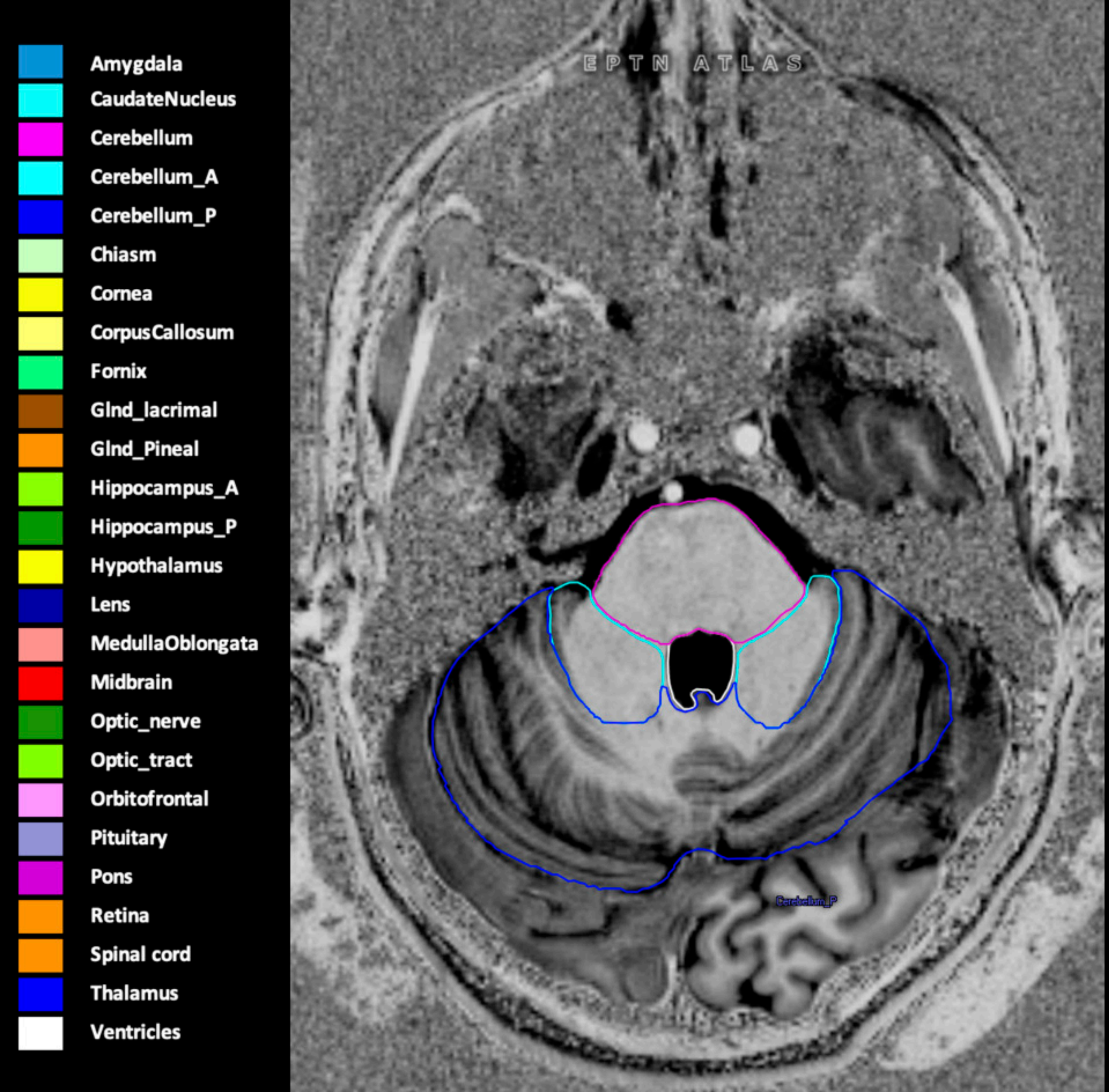

Amygdala
CaudateNucleus
Cerebellum
Cerebellum_A
Cerebellum_P
Chiasm
Cornea
CorpusCallosum
Fornix
Glnd_lacrimal
Glnd_Pineal
Hippocampus_A
Hippocampus_P
Hypothalamus
Lens
MedullaOblongata
Midbrain
Optic_nerve
Optic_tract
Orbitofrontal
Pituitary
Pons
Retina
Spinal cord
Thalamus
Ventricles
EPTN ATLAS
Cerebellum_P

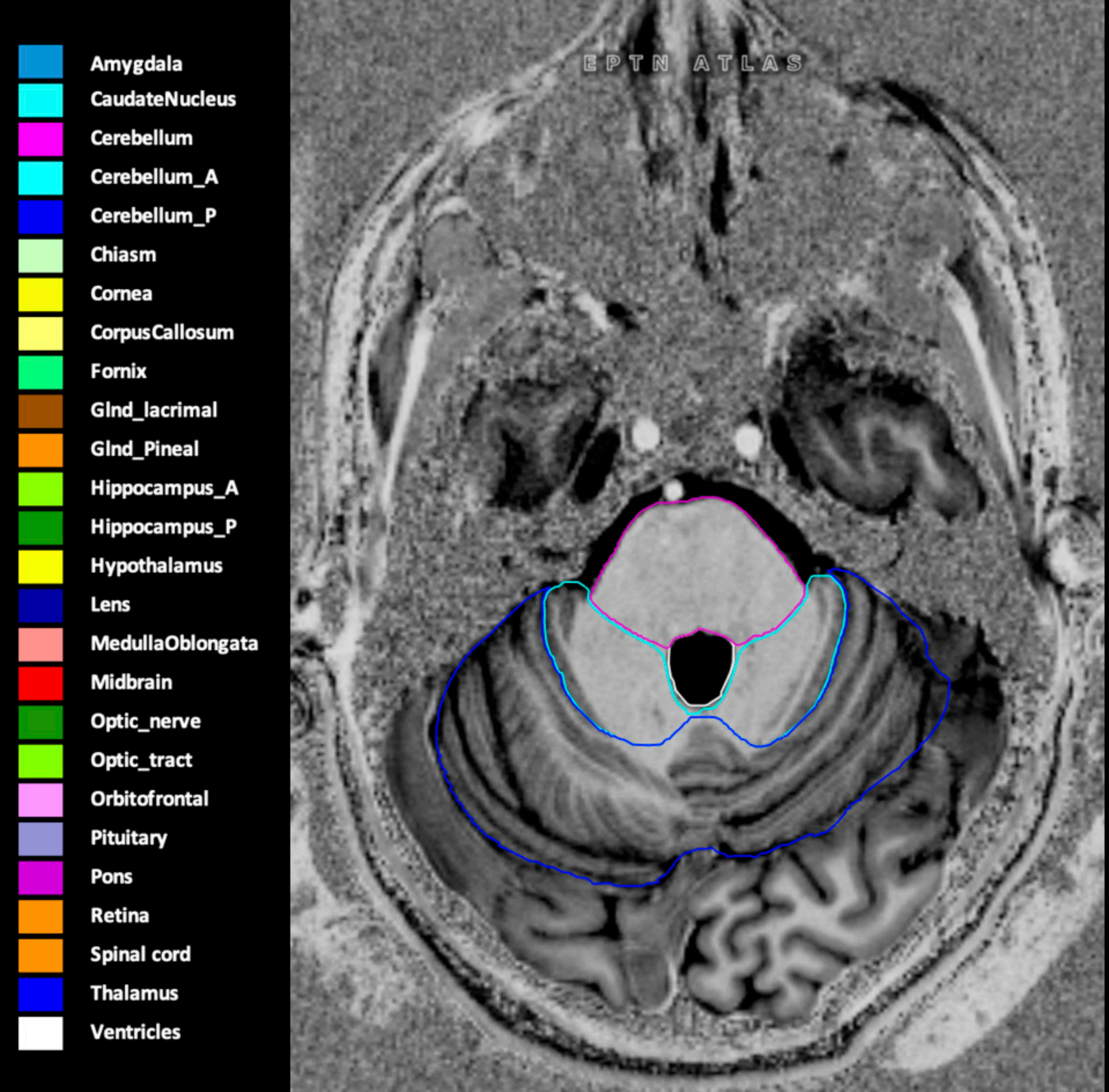

Amygdala
CaudateNucleus
Cerebellum
Cerebellum_A
Cerebellum_P
Chiasm
Cornea
CorpusCallosum
Fornix
Glnd_lacrimal
Glnd_Pineal
Hippocampus_A
Hippocampus_P
Hypothalamus
Lens
MedullaOblongata
Midbrain
Optic_nerve
Optic_tract
Orbitofrontal
Pituitary
Pons
Retina
Spinal cord
Thalamus
Ventricles
EPTN ATLAS
Cerebellum_P

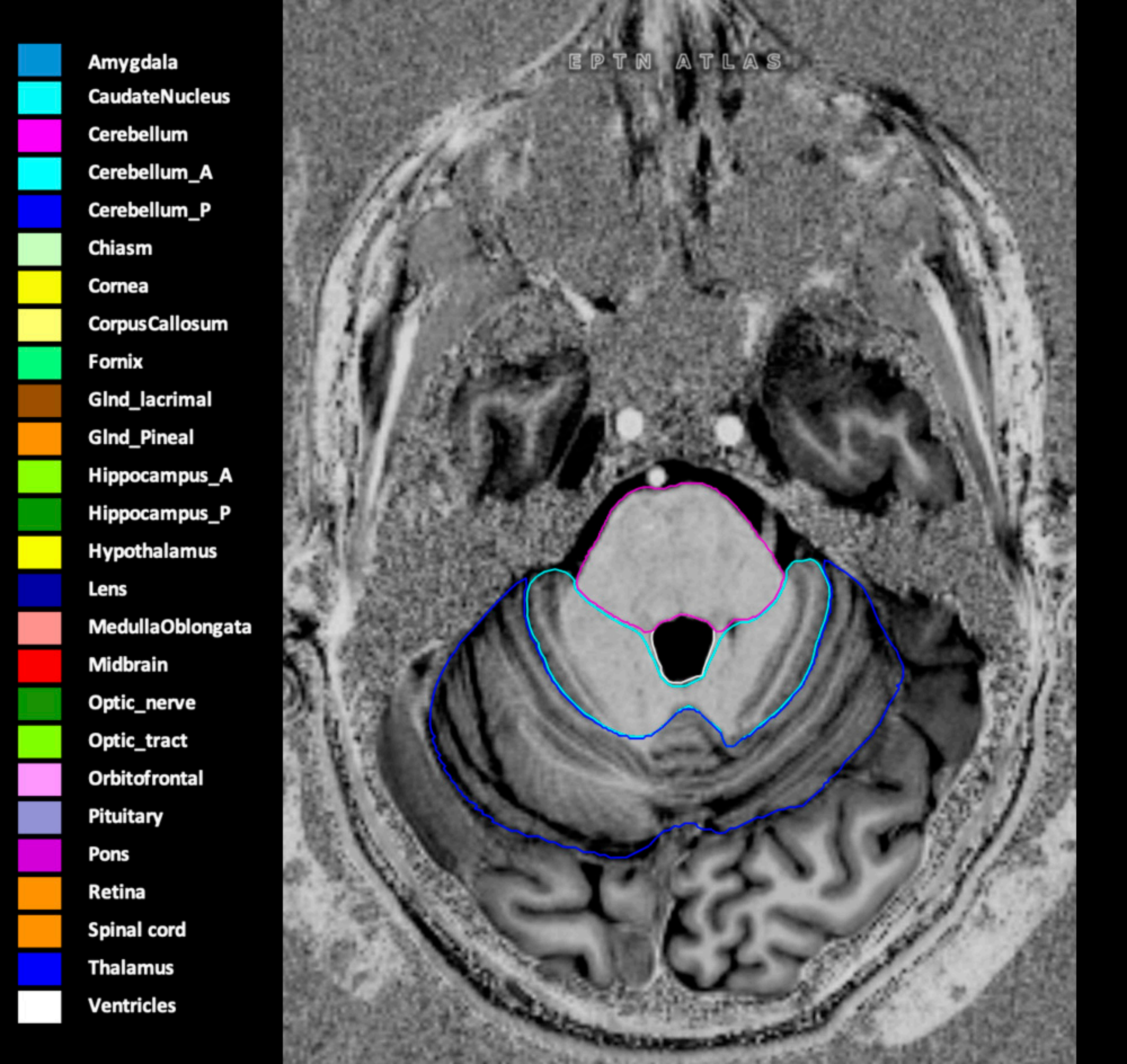

Amygdala
CaudateNucleus
Cerebellum
Cerebellum_A
Cerebellum_P
Chiasm
Cornea
CorpusCallosum
Fornix
Glnd_lacrimal
Glnd_Pineal
Hippocampus_A
Hippocampus_P
Hypothalamus
Lens
MedullaOblongata
Midbrain
Optic_nerve
Optic_tract
Orbitofrontal
Pituitary
Pons
Retina
Spinal cord
Thalamus
Ventricles
EPTN ATLAS
Cerebellum_P

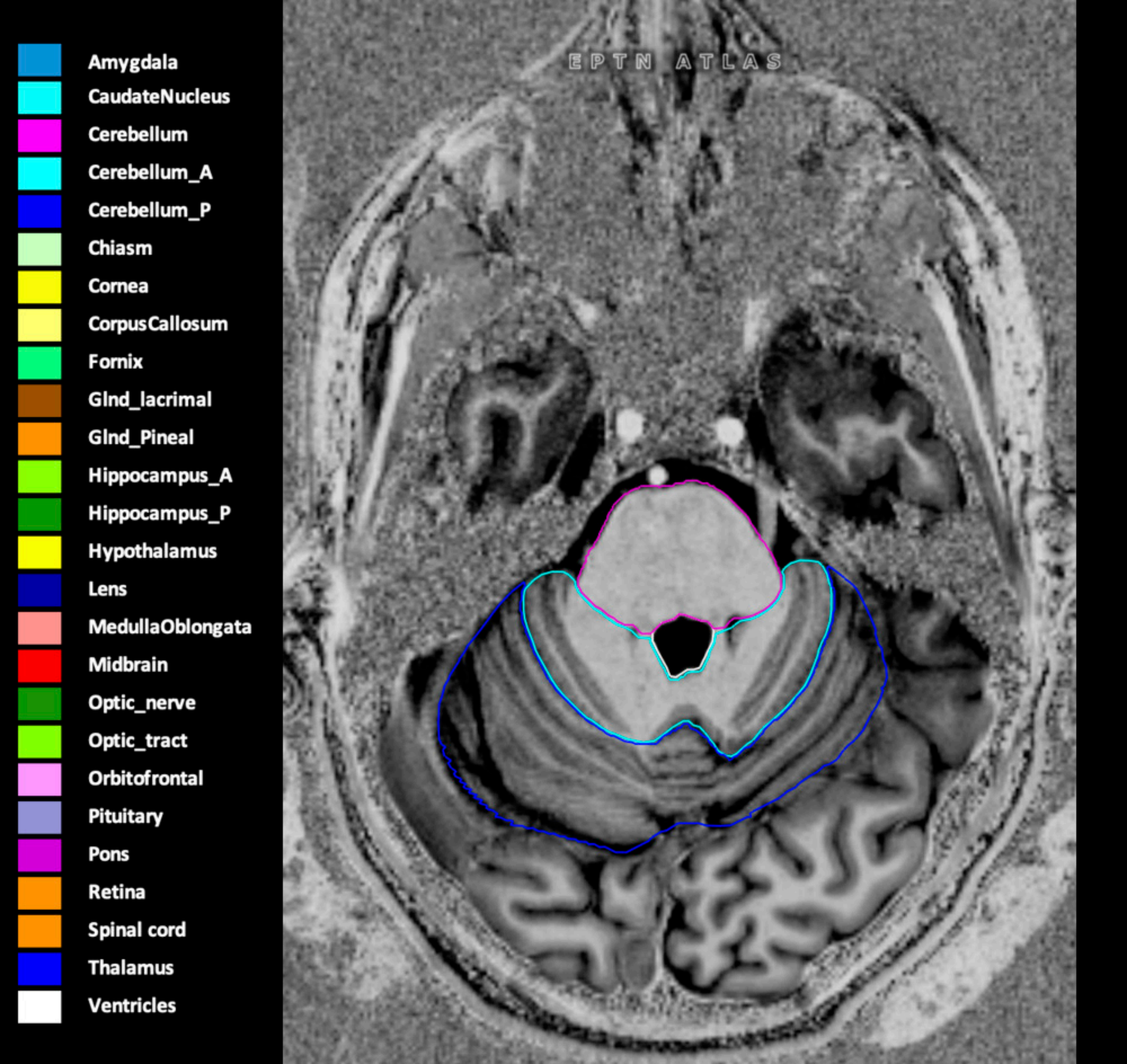

Amygdala
CaudateNucleus
Cerebellum
Cerebellum_A
Cerebellum_P
Chiasm
Cornea
CorpusCallosum
Fornix
Glnd_lacrimal
Glnd_Pineal
Hippocampus_A
Hippocampus_P
Hypothalamus
Lens
MedullaOblongata
Midbrain
Optic_nerve
Optic_tract
Orbitofrontal
Pituitary
Pons
Retina
Spinal cord
Thalamus
Ventricles
EPTN ATLAS
Cerebellum_P

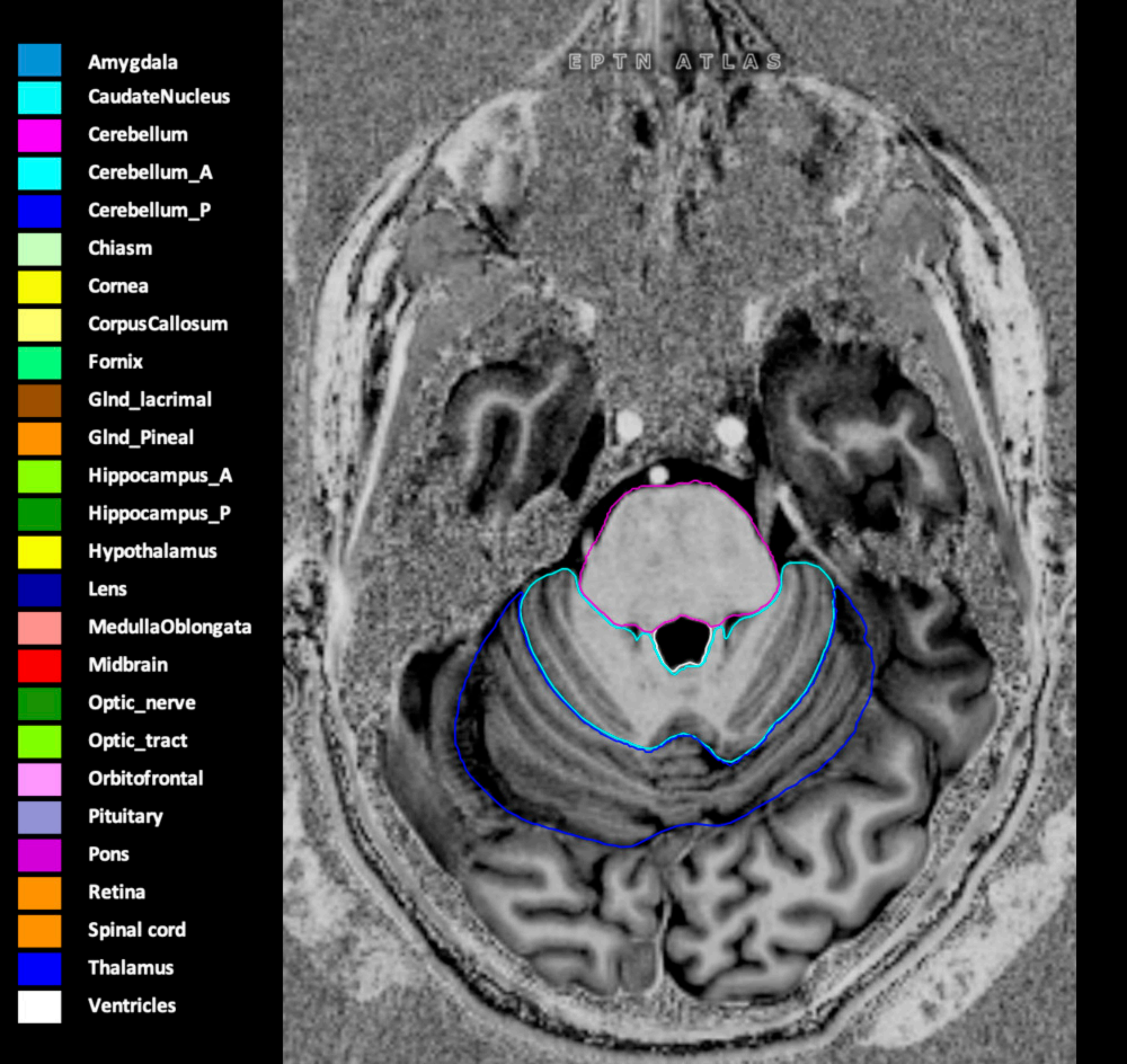

Amygdala
CaudateNucleus
Cerebellum
Cerebellum_A
Cerebellum_P
Chiasm
Cornea
CorpusCallosum
Fornix
Glnd_lacrimal
Glnd_Pineal
Hippocampus_A
Hippocampus_P
Hypothalamus
Lens
MedullaOblongata
Midbrain
Optic_nerve
Optic_tract
Orbitofrontal
Pituitary
Pons
Retina
Spinal cord
Thalamus
Ventricles
EPTN ATLAS
Cerebellum_P

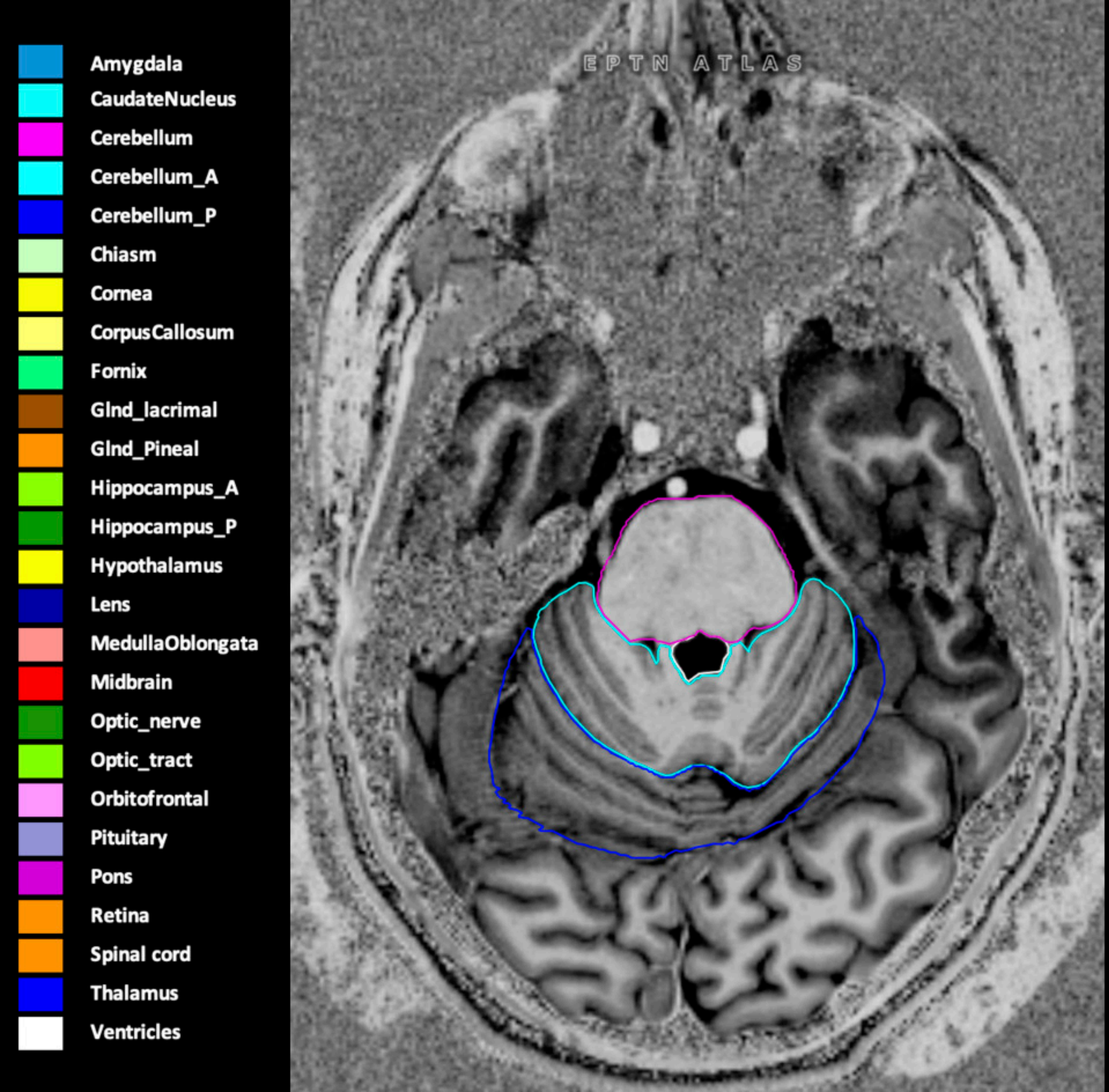

Amygdala
CaudateNucleus
Cerebellum
Cerebellum_A
Cerebellum_P
Chiasm
Cornea
CorpusCallosum
Fornix
Glnd_lacrimal
Glnd_Pineal
Hippocampus_A
Hippocampus_P
Hypothalamus
Lens
MedullaOblongata
Midbrain
Optic_nerve
Optic_tract
Orbitofrontal
Pituitary
Pons
Retina
Spinal cord
Thalamus
Ventricles
EPTN ATLAS
Cerebellum_P

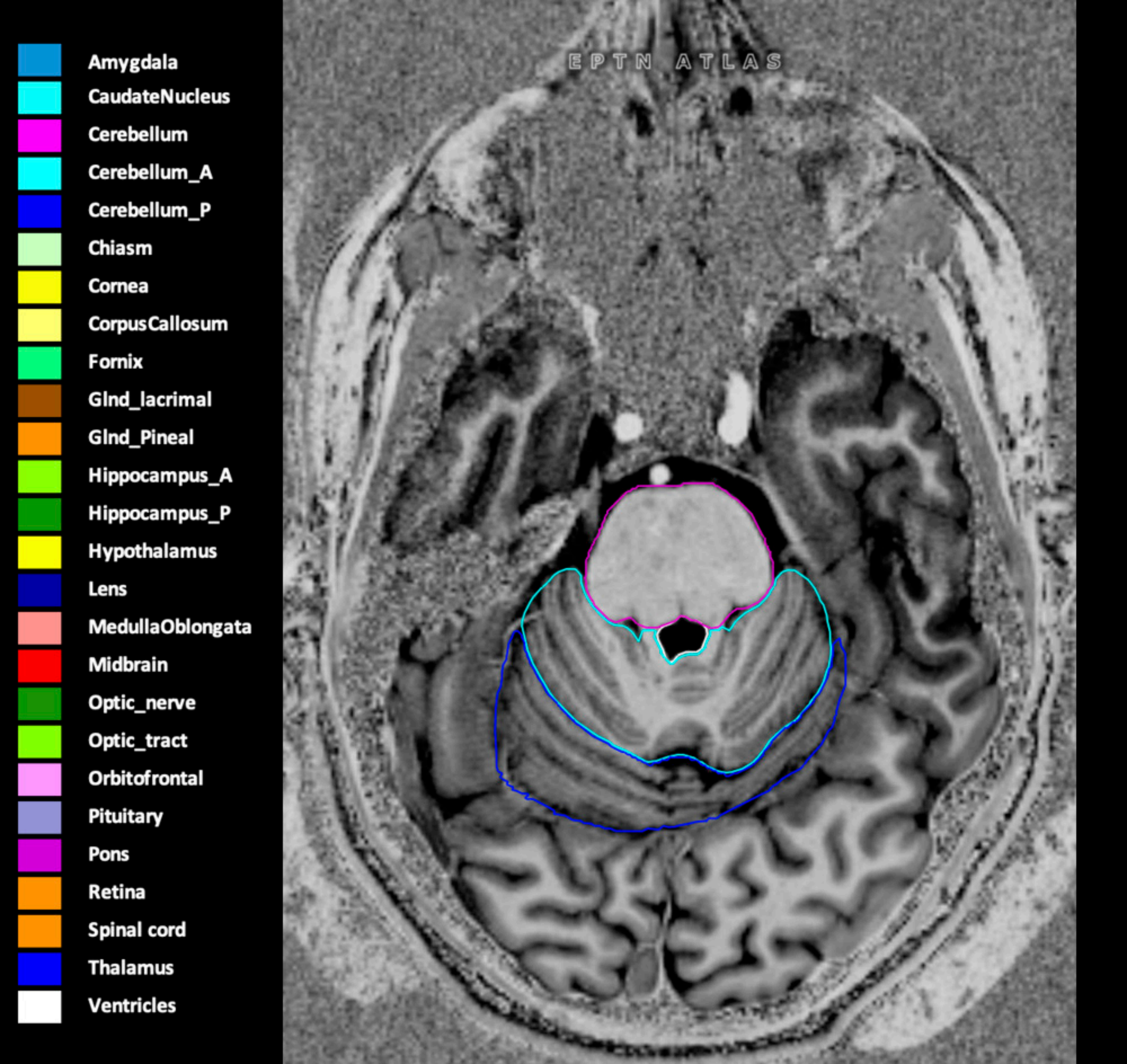

EPTN ATLAS
Amygdala
CaudateNucleus
Cerebellum
Cerebellum_A
Cerebellum_P
Chiasm
Cornea
CorpusCallosum
Fornix
Glnd_lacrimal
Glnd_Pineal
Hippocampus_A
Hippocampus_P
Hypothalamus
Lens
MedullaOblongata
Midbrain
Optic_nerve
Optic_tract
Orbitofrontal
Pituitary
Pons
Retina
Spinal cord
Thalamus
Ventricles

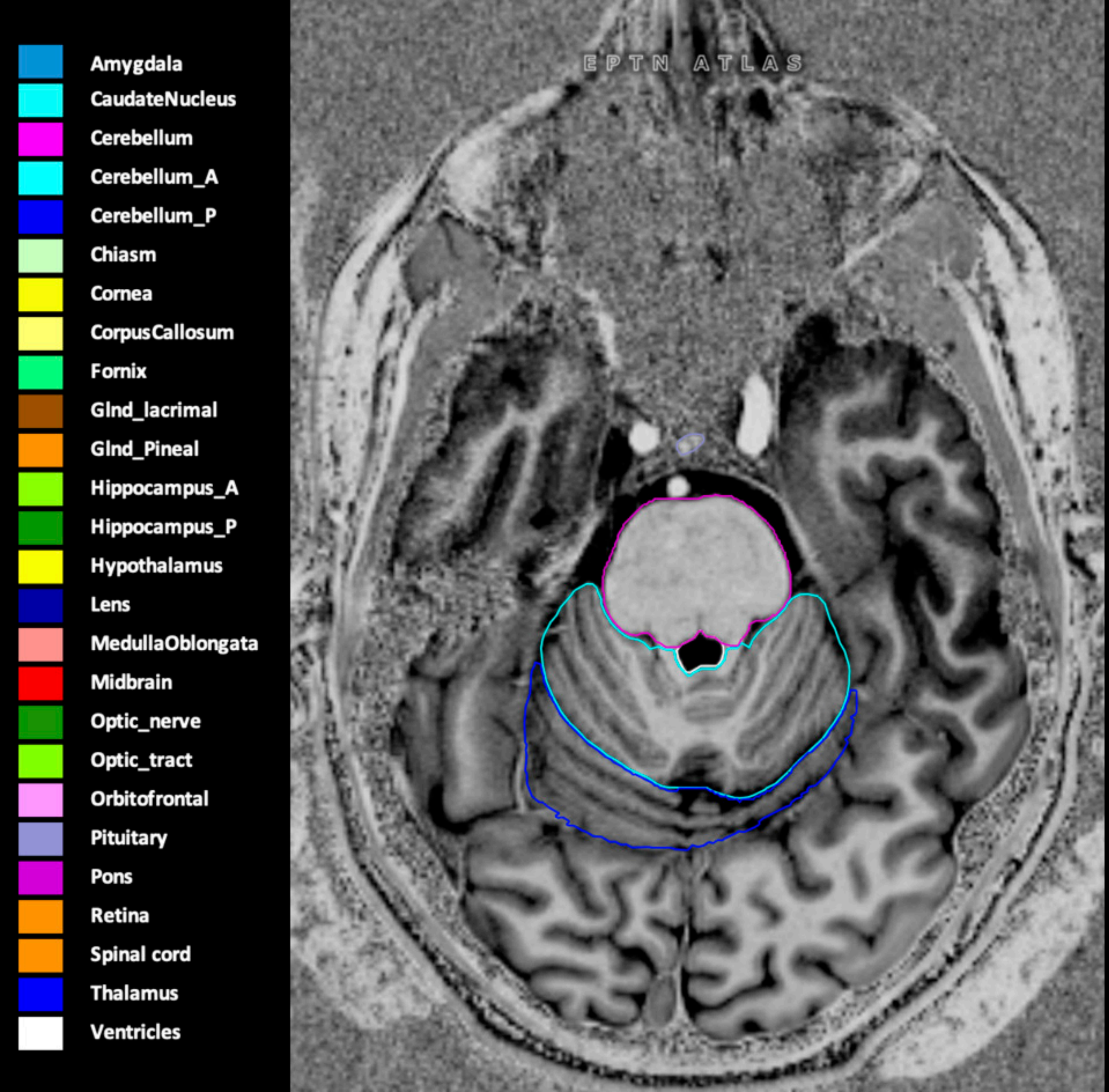

EPTN ATLAS
Amygdala
CaudateNucleus
Cerebellum
Cerebellum_A
Cerebellum_P
Chiasm
Cornea
CorpusCallosum
Fornix
Glnd_lacrimal
Glnd_Pineal
Hippocampus_A
Hippocampus_P
Hypothalamus
Lens
MedullaOblongata
Midbrain
Optic_nerve
Optic_tract
Orbitofrontal
Pituitary
Pons
Retina
Spinal cord
Thalamus
Ventricles

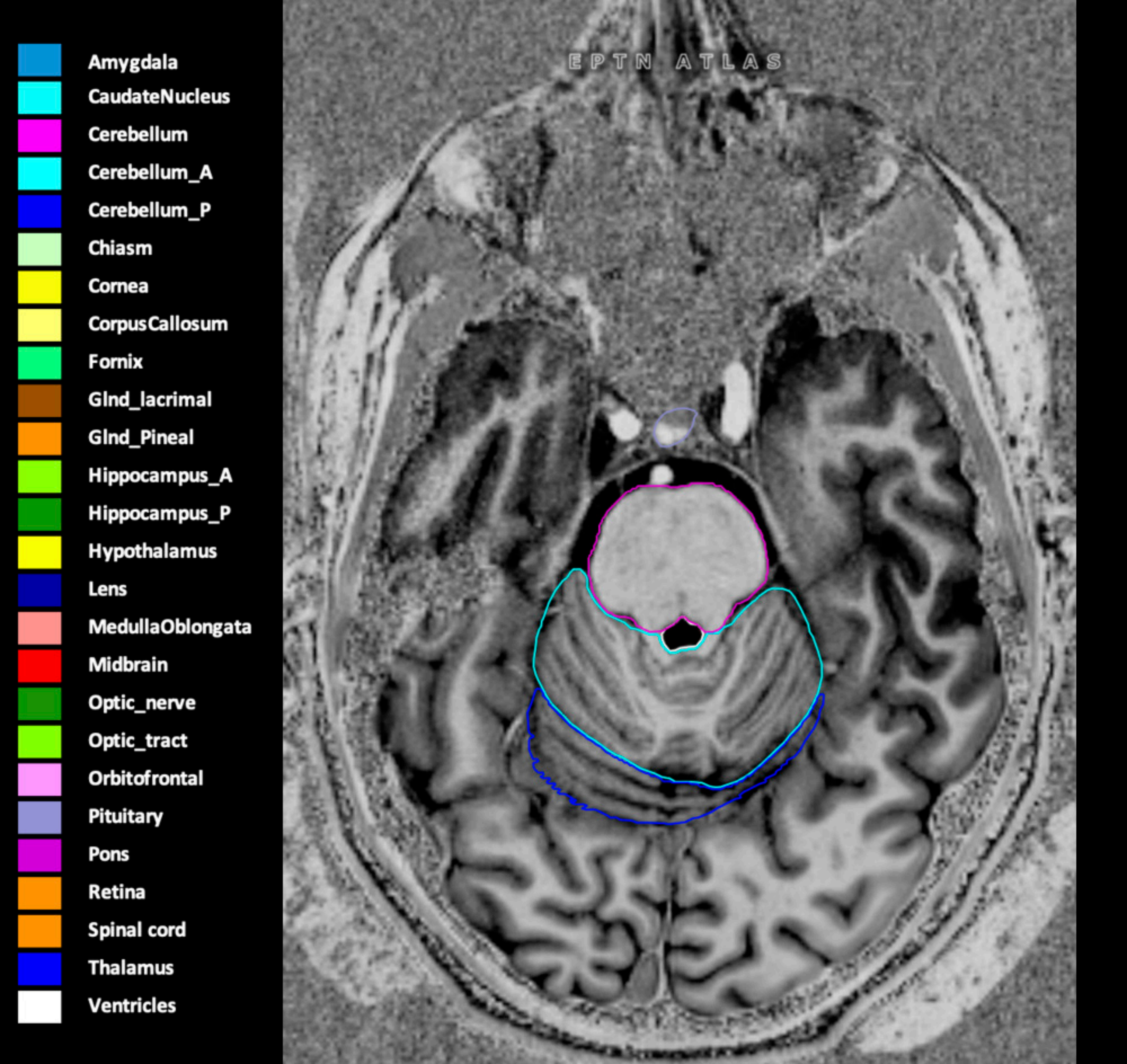

EPTN ATLAS
Amygdala
CaudateNucleus
Cerebellum
Cerebellum_A
Cerebellum_P
Chiasm
Cornea
CorpusCallosum
Fornix
Glnd_lacrimal
Glnd_Pineal
Hippocampus_A
Hippocampus_P
Hypothalamus
Lens
MedullaOblongata
Midbrain
Optic_nerve
Optic_tract
Orbitofrontal
Pituitary
Pons
Retina
Spinal cord
Thalamus
Ventricles

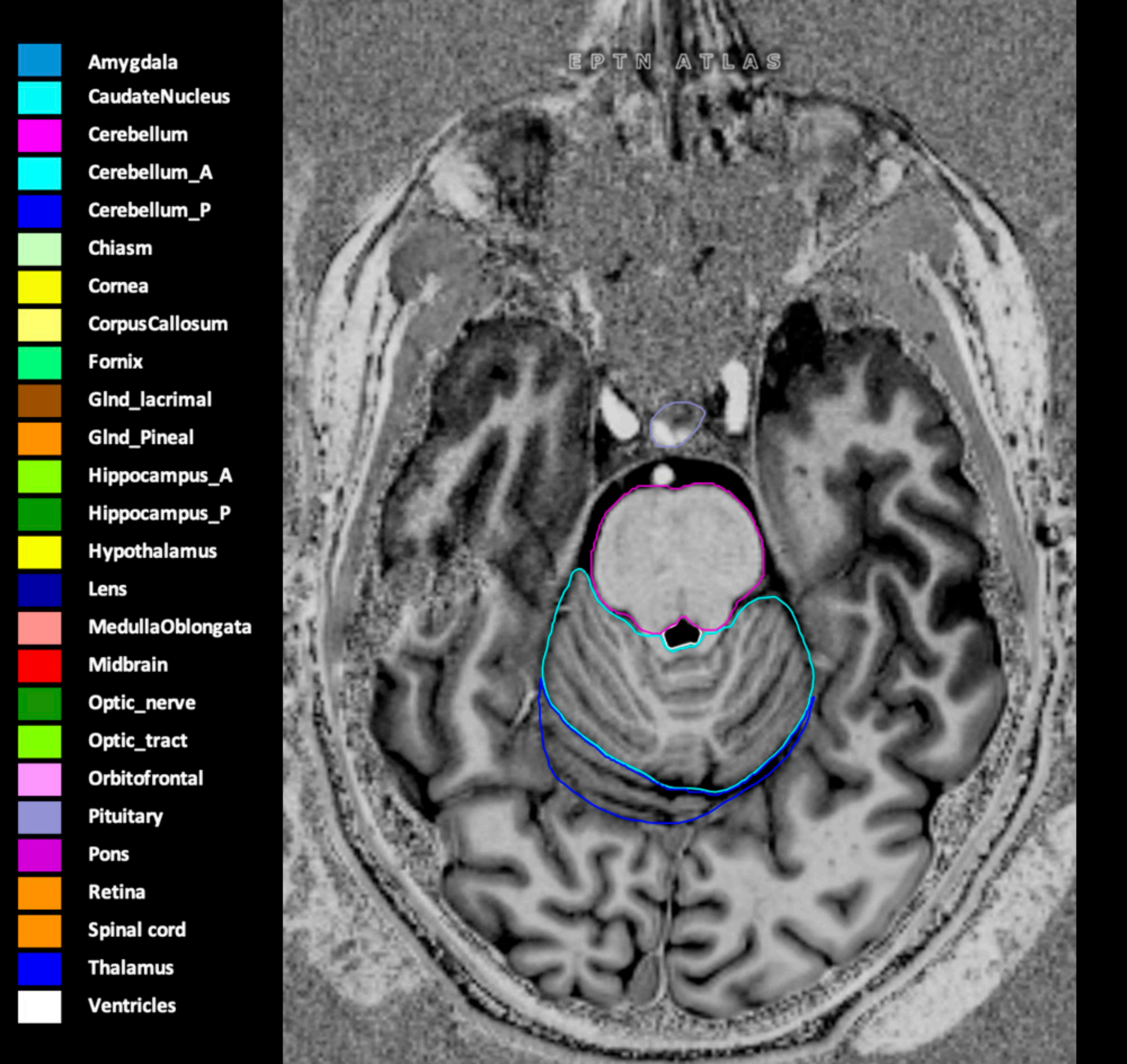

EPTN ATLAS
Amygdala
CaudateNucleus
Cerebellum
Cerebellum_A
Cerebellum_P
Chiasm
Cornea
CorpusCallosum
Fornix
Glnd_lacrimal
Glnd_Pineal
Hippocampus_A
Hippocampus_P
Hypothalamus
Lens
MedullaOblongata
Midbrain
Optic_nerve
Optic_tract
Orbitofrontal
Pituitary
Pons
Retina
Spinal cord
Thalamus
Ventricles

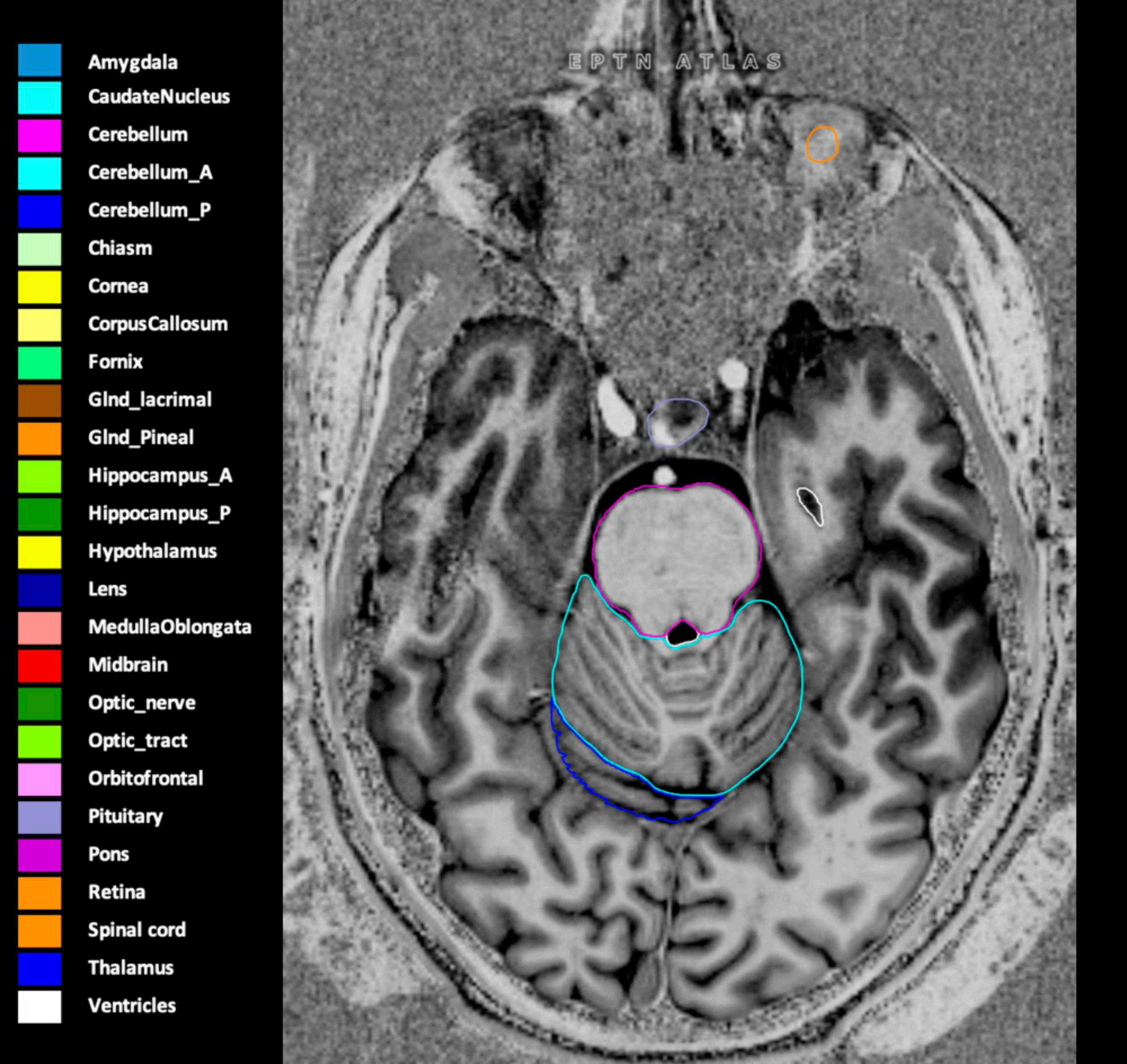

EPTN ATLAS
Amygdala
CaudateNucleus
Cerebellum
Cerebellum_A
Cerebellum_P
Chiasm
Cornea
CorpusCallosum
Fornix
Glnd_lacrimal
Glnd_Pineal
Hippocampus_A
Hippocampus_P
Hypothalamus
Lens
MedullaOblongata
Midbrain
Optic_nerve
Optic_tract
Orbitofrontal
Pituitary
Pons
Retina
Spinal cord
Thalamus
Ventricles

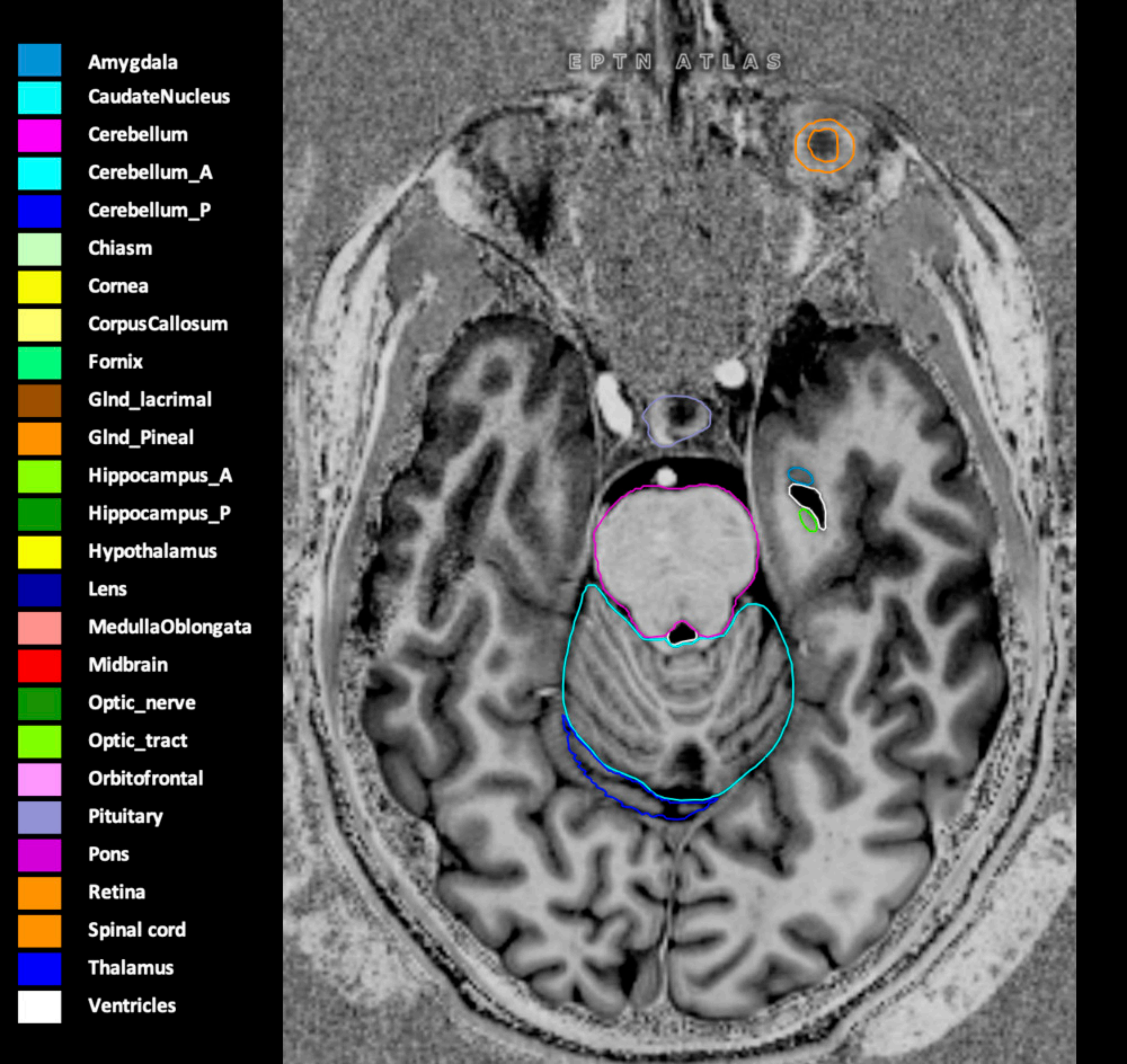

EPTN ATLAS
Amygdala
CaudateNucleus
Cerebellum
Cerebellum_A
Cerebellum_P
Chiasm
Cornea
CorpusCallosum
Fornix
Glnd_lacrimal
Glnd_Pineal
Hippocampus_A
Hippocampus_P
Hypothalamus
Lens
MedullaOblongata
Midbrain
Optic_nerve
Optic_tract
Orbitofrontal
Pituitary
Pons
Retina
Spinal cord
Thalamus
Ventricles

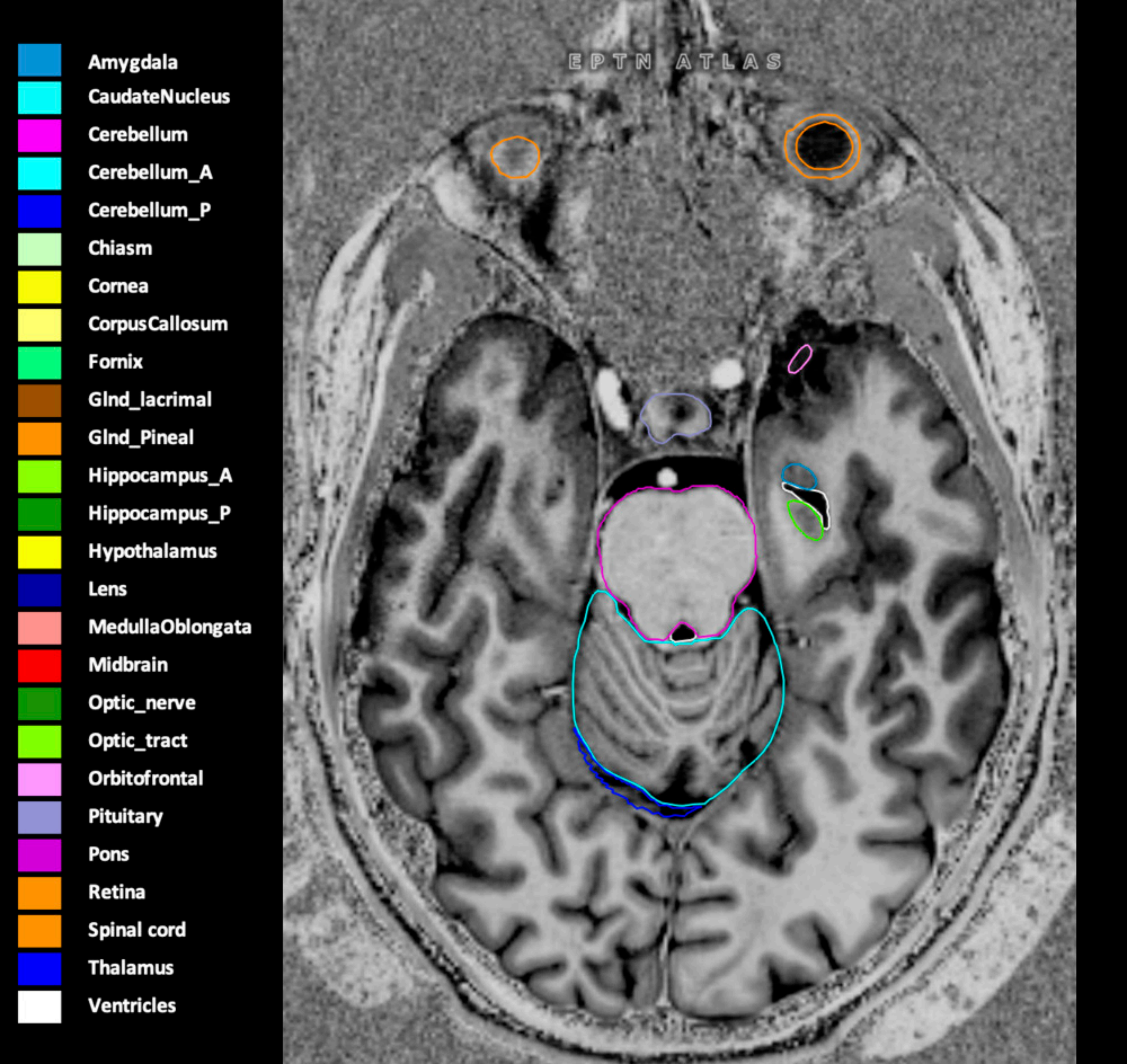

EPTN ATLAS
Amygdala
CaudateNucleus
Cerebellum
Cerebellum_A
Cerebellum_P
Chiasm
Cornea
CorpusCallosum
Fornix
Glnd_lacrimal
Glnd_Pineal
Hippocampus_A
Hippocampus_P
Hypothalamus
Lens
MedullaOblongata
Midbrain
Optic_nerve
Optic_tract
Orbitofrontal
Pituitary
Pons
Retina
Spinal cord
Thalamus
Ventricles

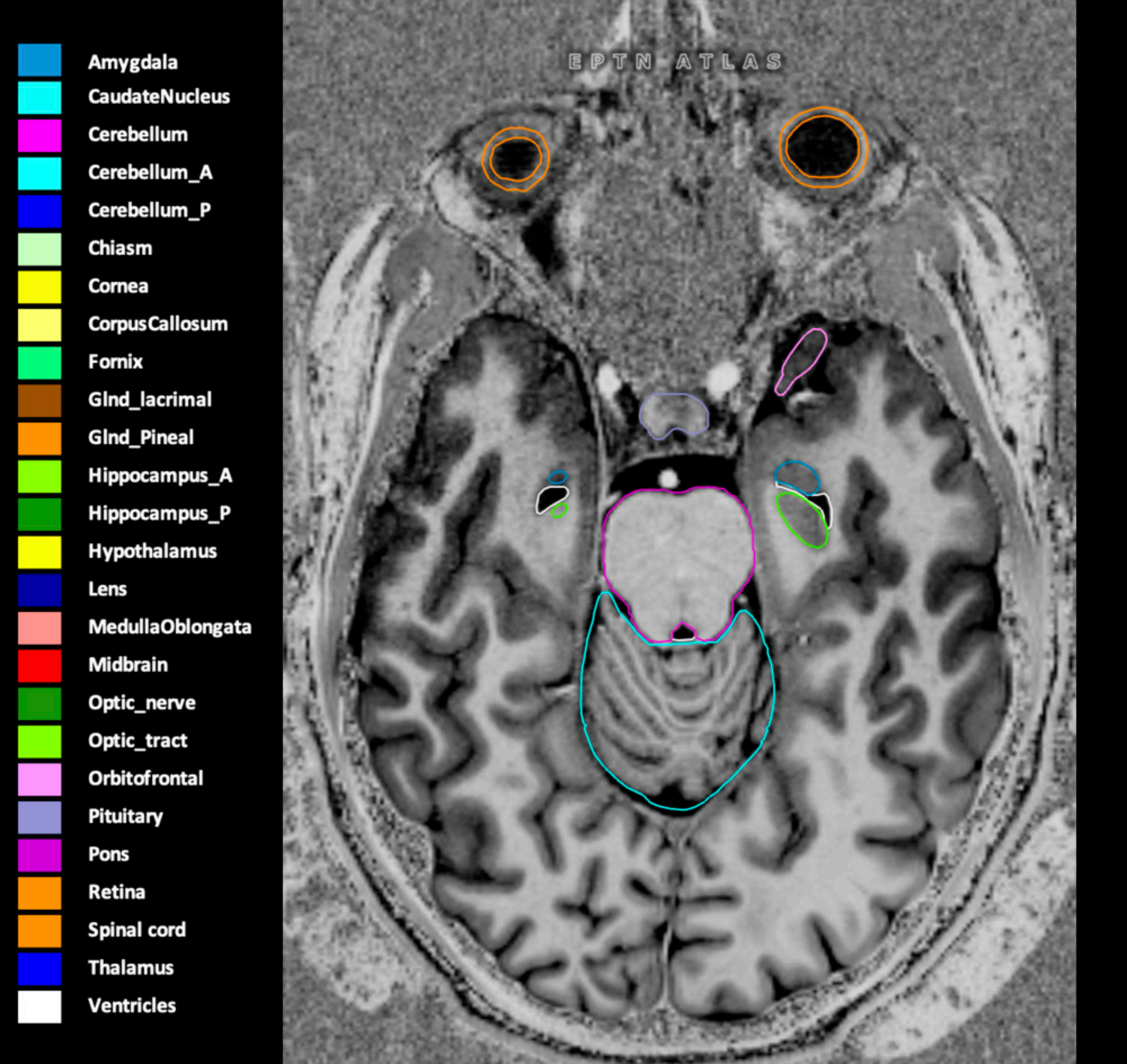

EPTN ATLAS
Amygdala
CaudateNucleus
Cerebellum
Cerebellum_A
Cerebellum_P
Chiasm
Cornea
CorpusCallosum
Fornix
Glnd_lacrimal
Glnd_Pineal
Hippocampus_A
Hippocampus_P
Hypothalamus
Lens
MedullaOblongata
Midbrain
Optic_nerve
Optic_tract
Orbitofrontal
Pituitary
Pons
Retina
Spinal cord
Thalamus
Ventricles

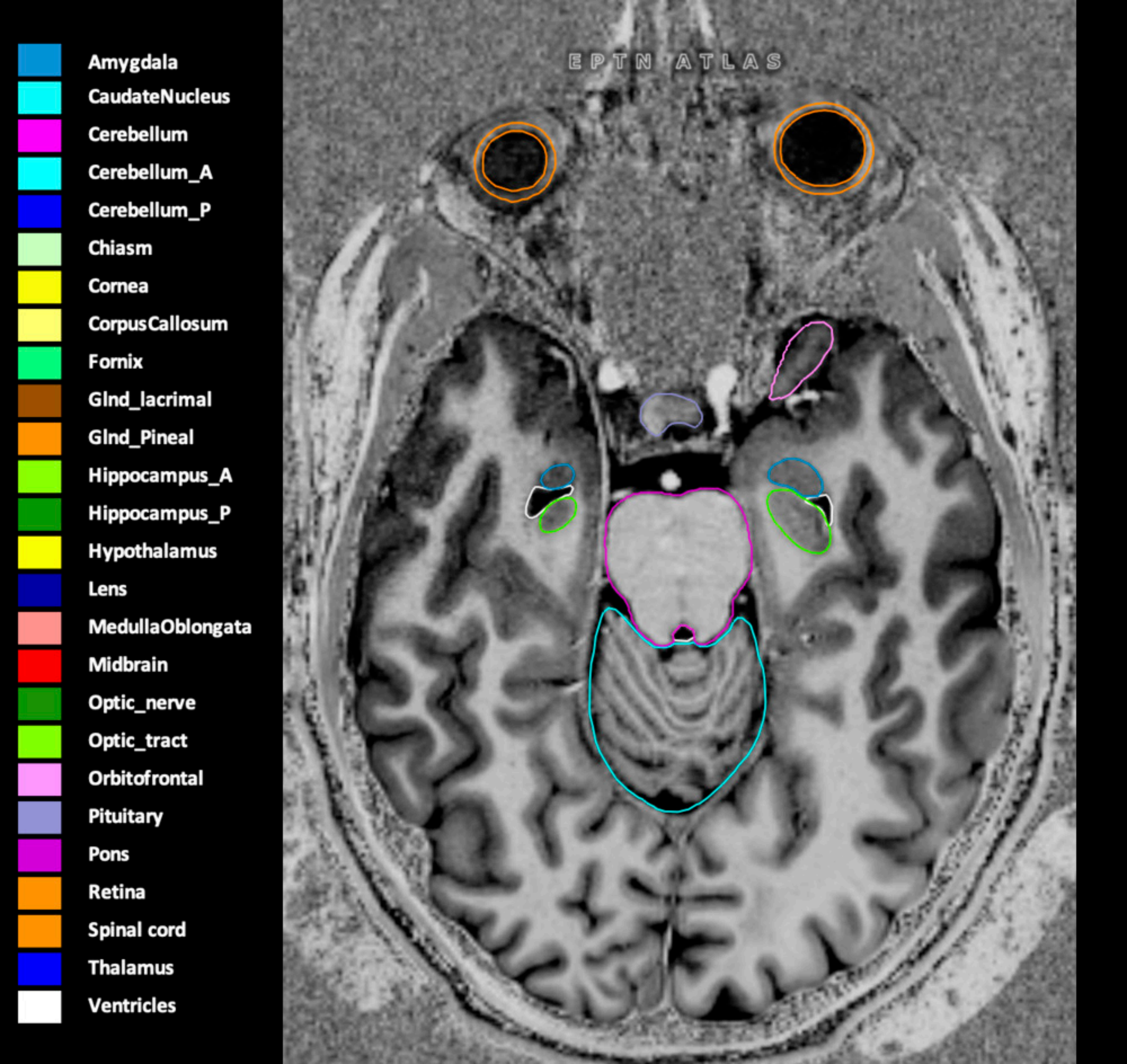

EPTN ATLAS
Amygdala
CaudateNucleus
Cerebellum
Cerebellum_A
Cerebellum_P
Chiasm
Cornea
CorpusCallosum
Fornix
Glnd_lacrimal
Glnd_Pineal
Hippocampus_A
Hippocampus_P
Hypothalamus
Lens
MedullaOblongata
Midbrain
Optic_nerve
Optic_tract
Orbitofrontal
Pituitary
Pons
Retina
Spinal cord
Thalamus
Ventricles

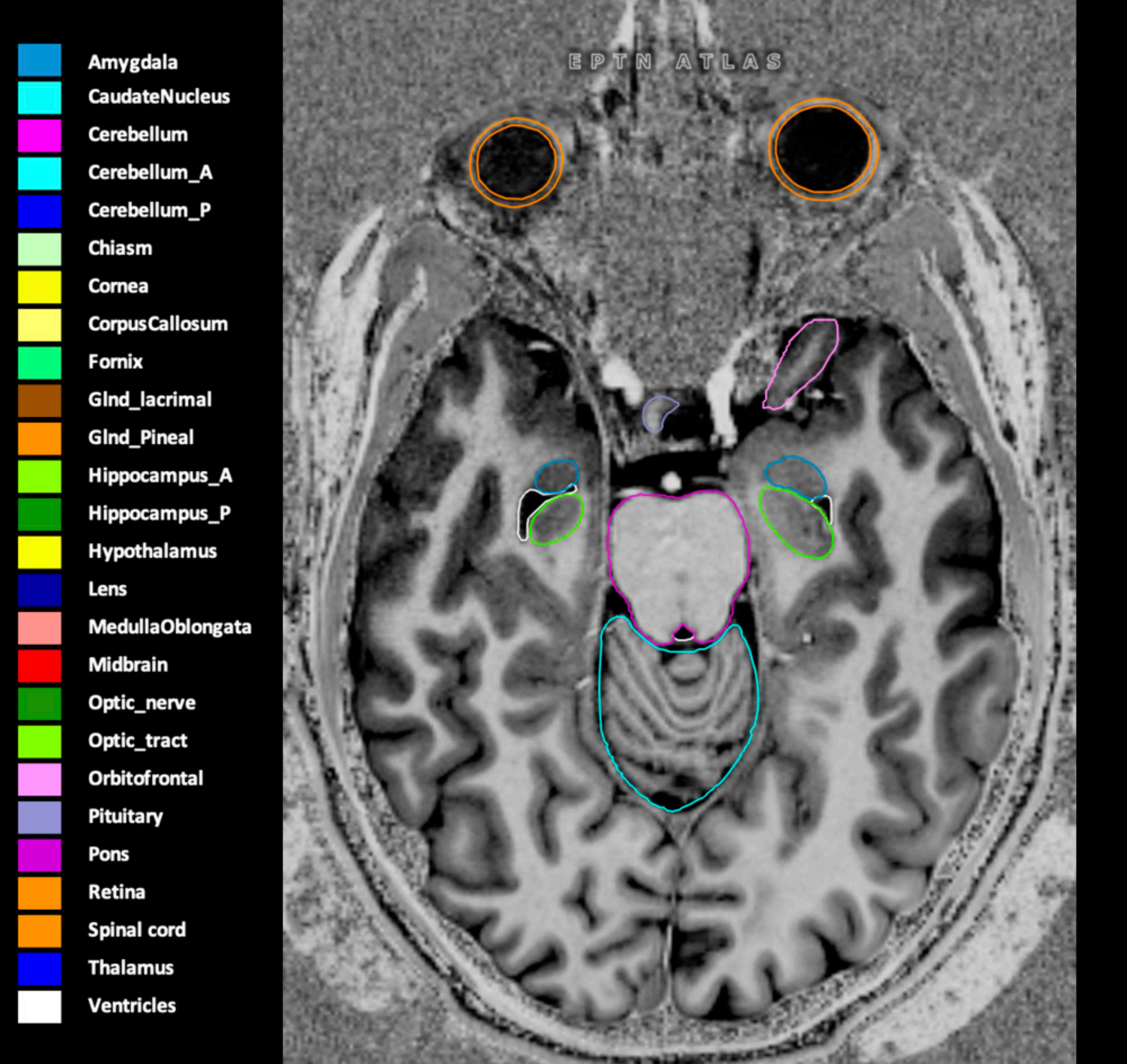

EPTN ATLAS
Amygdala
CaudateNucleus
Cerebellum
Cerebellum_A
Cerebellum_P
Chiasm
Cornea
CorpusCallosum
Fornix
Glnd_lacrimal
Glnd_Pineal
Hippocampus_A
Hippocampus_P
Hypothalamus
Lens
MedullaOblongata
Midbrain
Optic_nerve
Optic_tract
Orbitofrontal
Pituitary
Pons
Retina
Spinal cord
Thalamus
Ventricles

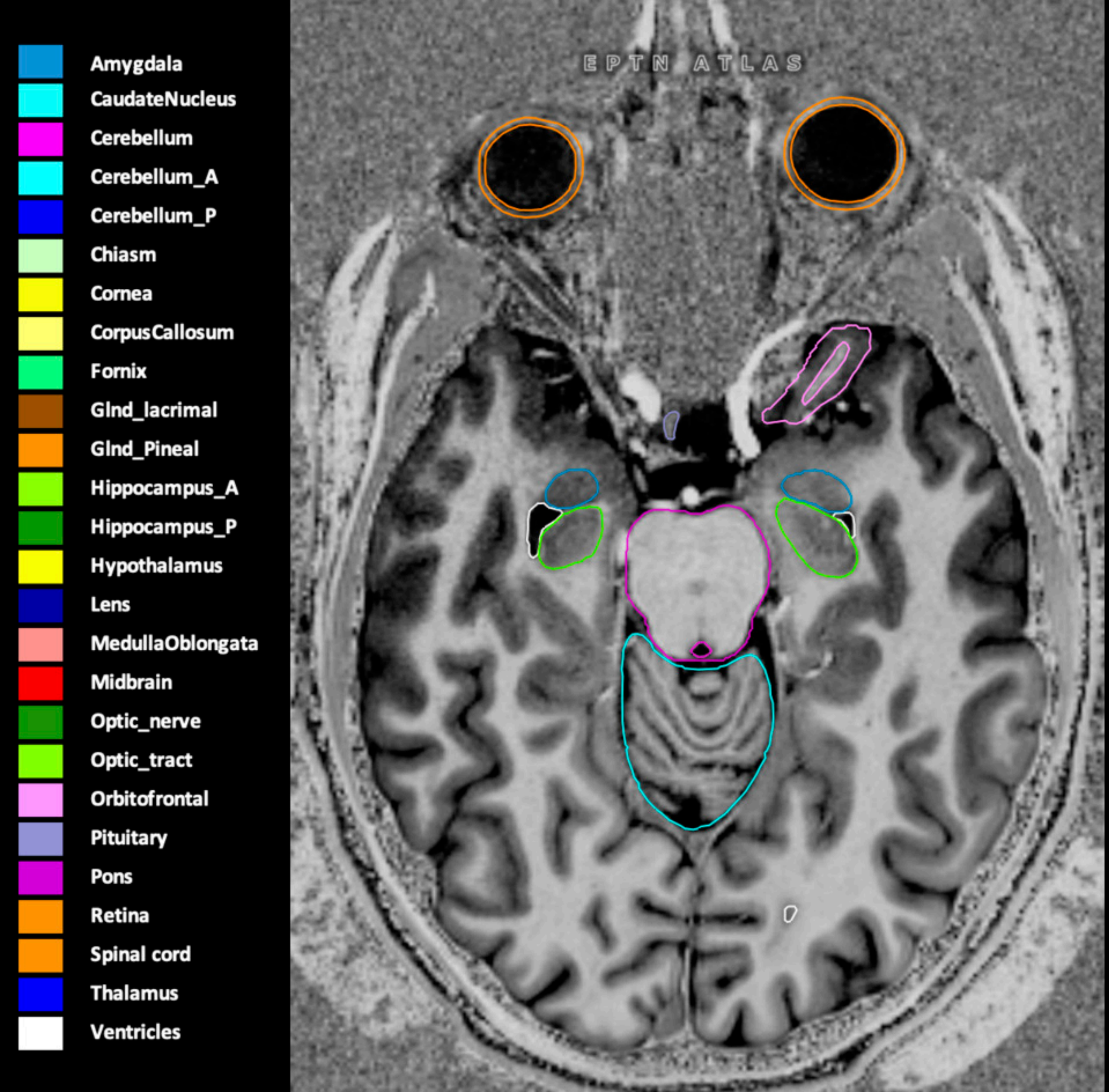

EPTN ATLAS
Amygdala
CaudateNucleus
Cerebellum
Cerebellum_A
Cerebellum_P
Chiasm
Cornea
CorpusCallosum
Fornix
Glnd_lacrimal
Glnd_Pineal
Hippocampus_A
Hippocampus_P
Hypothalamus
Lens
MedullaOblongata
Midbrain
Optic_nerve
Optic_tract
Orbitofrontal
Pituitary
Pons
Retina
Spinal cord
Thalamus
Ventricles

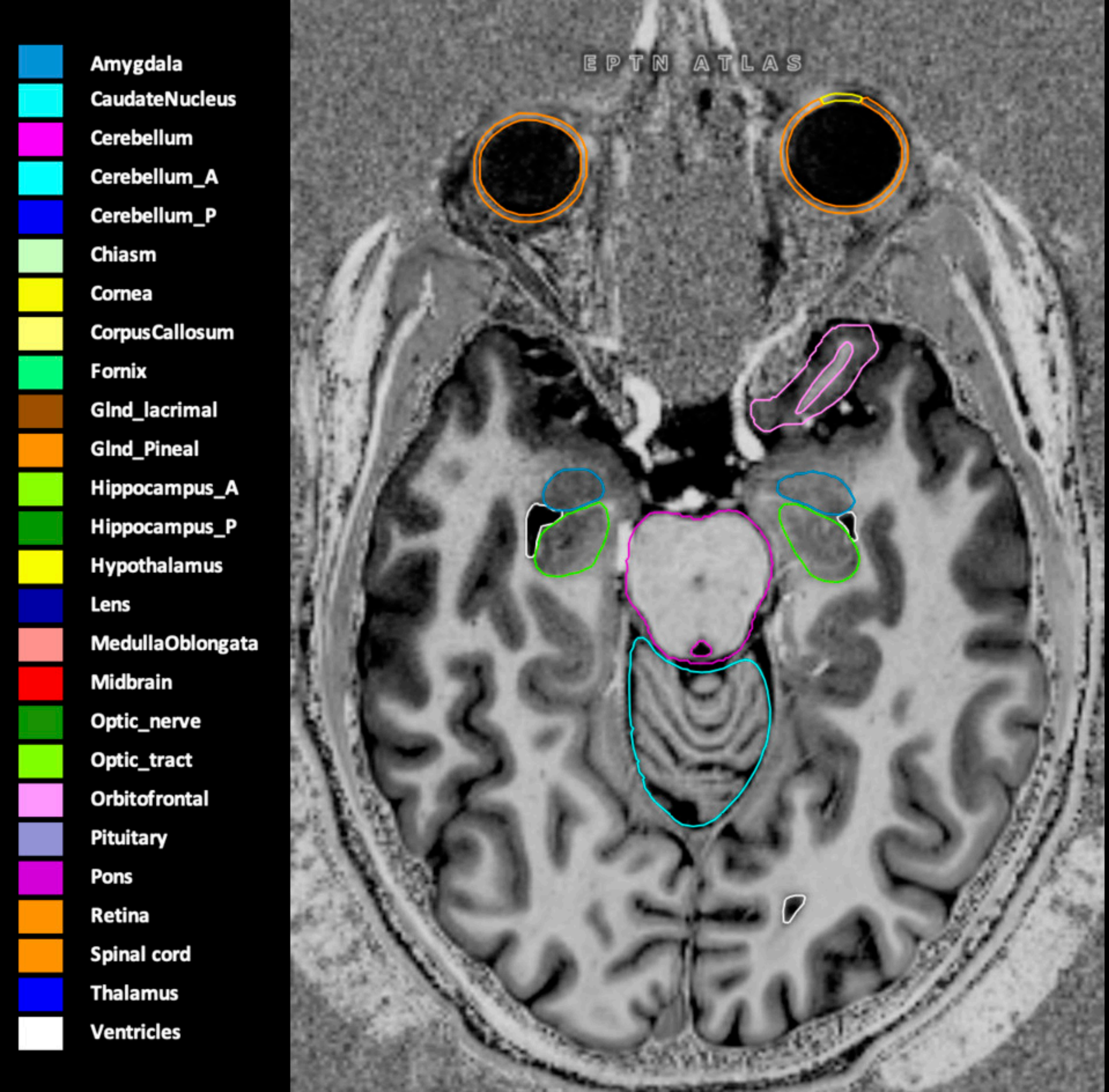

EPTN ATLAS
Amygdala
CaudateNucleus
Cerebellum
Cerebellum_A
Cerebellum_P
Chiasm
Cornea
CorpusCallosum
Fornix
Glnd_lacrimal
Glnd_Pineal
Hippocampus_A
Hippocampus_P
Hypothalamus
Lens
MedullaOblongata
Midbrain
Optic_nerve
Optic_tract
Orbitofrontal
Pituitary
Pons
Retina
Spinal cord
Thalamus
Ventricles

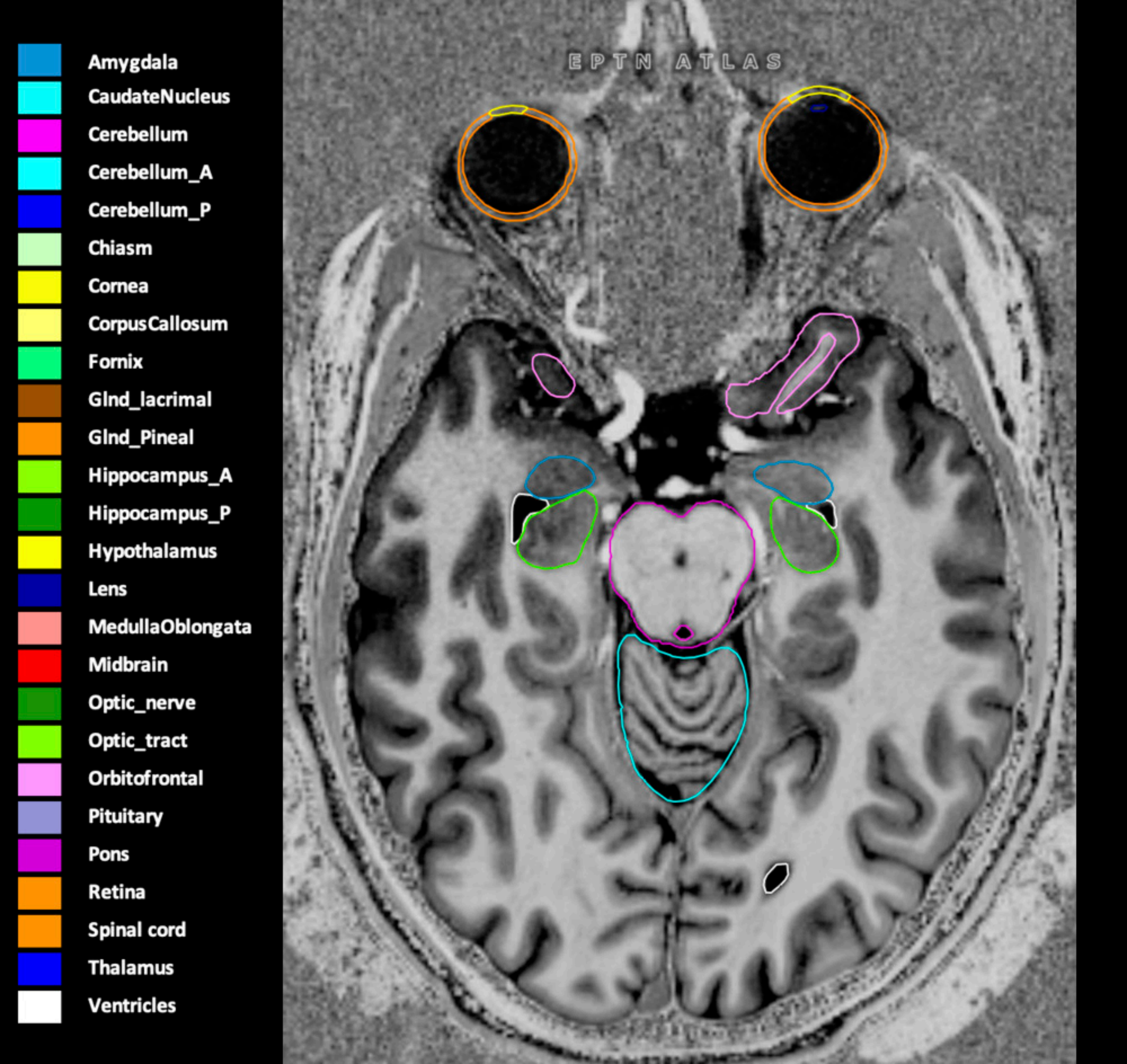

EPTN ATLAS
Amygdala
CaudateNucleus
Cerebellum
Cerebellum_A
Cerebellum_P
Chiasm
Cornea
CorpusCallosum
Fornix
Glnd_lacrimal
Glnd_Pineal
Hippocampus_A
Hippocampus_P
Hypothalamus
Lens
MedullaOblongata
Midbrain
Optic_nerve
Optic_tract
Orbitofrontal
Pituitary
Pons
Retina
Spinal cord
Thalamus
Ventricles

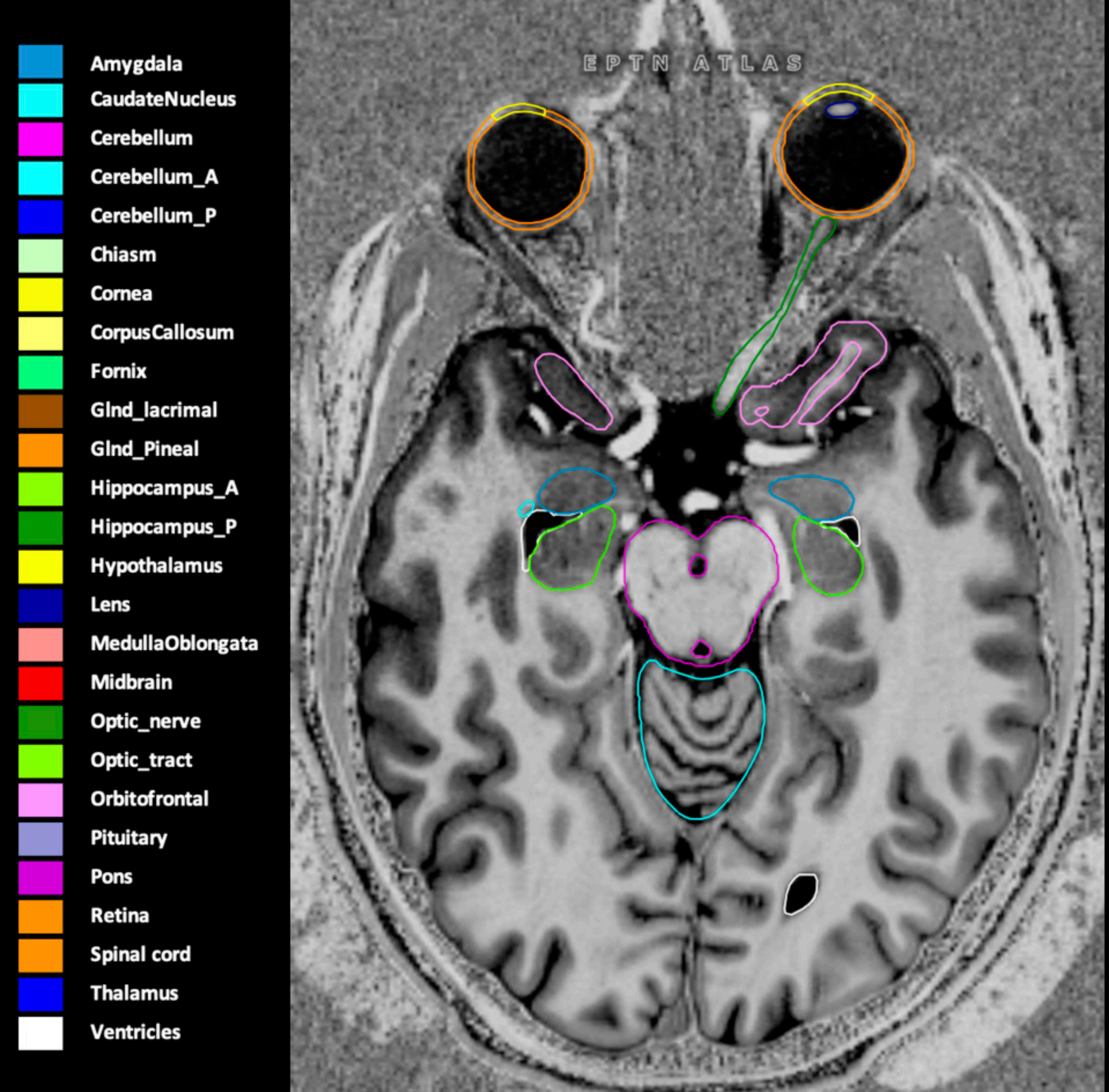

EPTN ATLAS
Amygdala
CaudateNucleus
Cerebellum
Cerebellum_A
Cerebellum_P
Chiasm
Cornea
CorpusCallosum
Fornix
Glnd_lacrimal
Glnd_Pineal
Hippocampus_A
Hippocampus_P
Hypothalamus
Lens
MedullaOblongata
Midbrain
Optic_nerve
Optic_tract
Orbitofrontal
Pituitary
Pons
Retina
Spinal cord
Thalamus
Ventricles

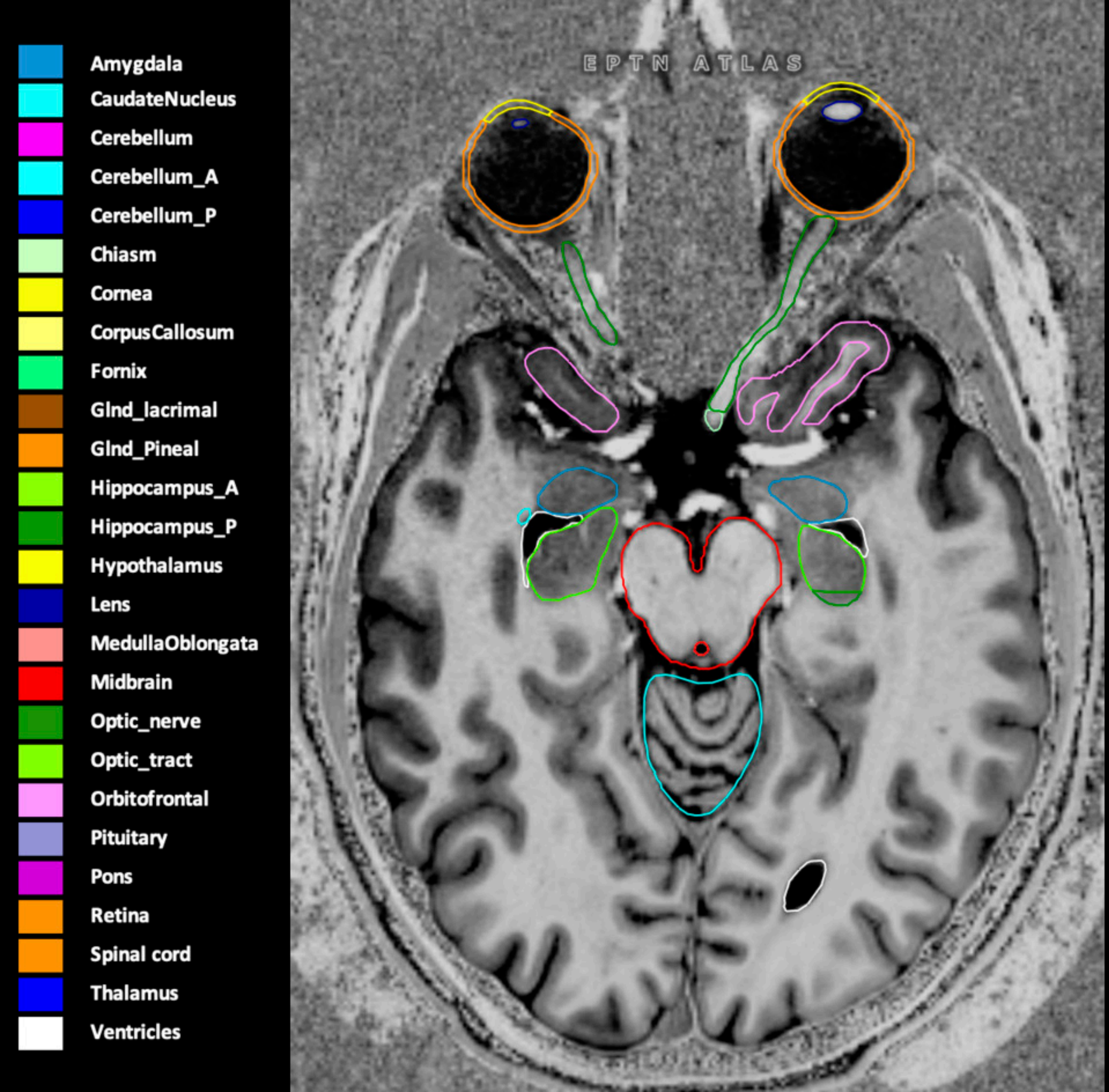

EPTN ATLAS
Amygdala
CaudateNucleus
Cerebellum
Cerebellum_A
Cerebellum_P
Chiasm
Cornea
CorpusCallosum
Fornix
Glnd_lacrimal
Glnd_Pineal
Hippocampus_A
Hippocampus_P
Hypothalamus
Lens
MedullaOblongata
Midbrain
Optic_nerve
Optic_tract
Orbitofrontal
Pituitary
Pons
Retina
Spinal cord
Thalamus
Ventricles

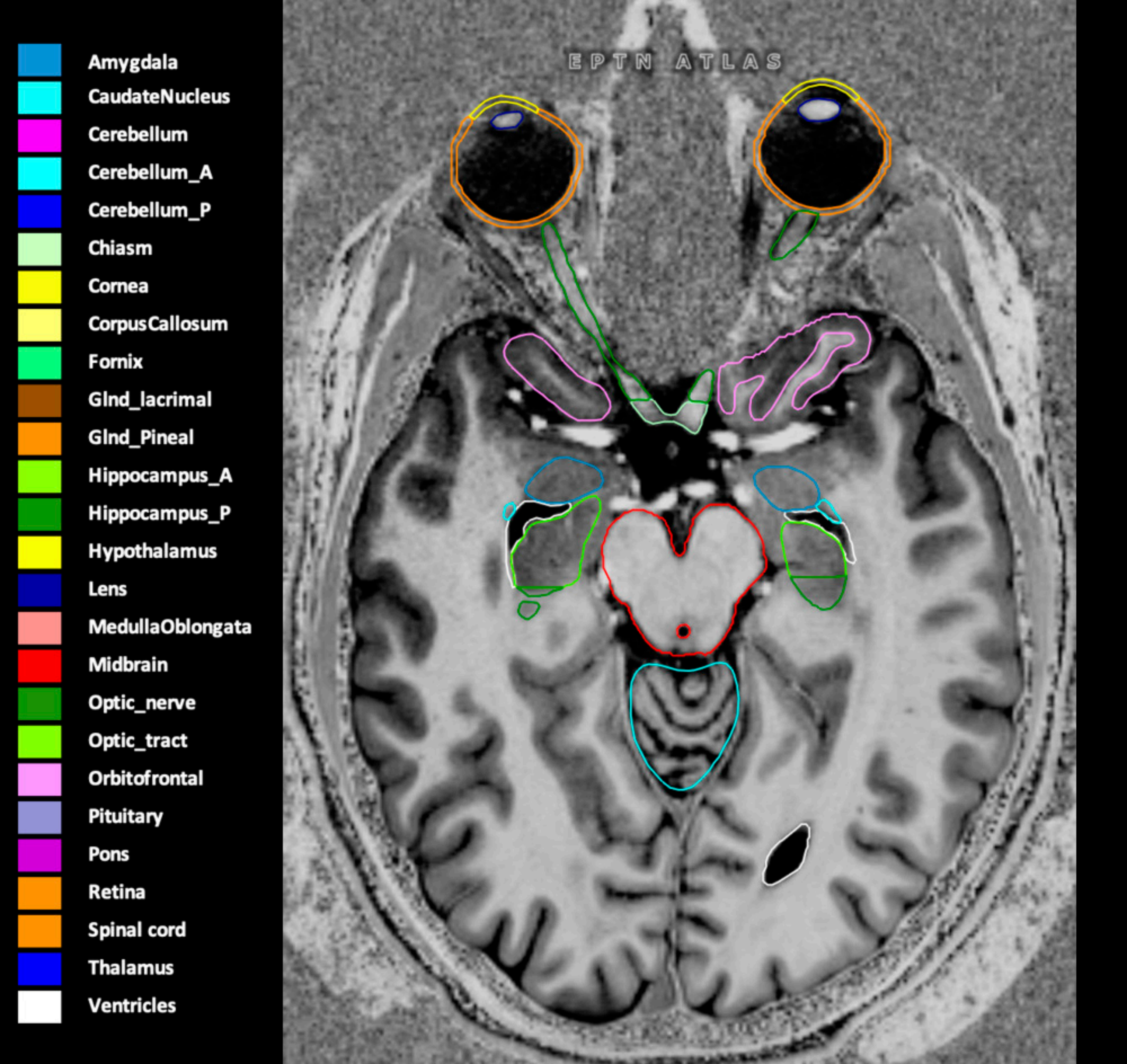

EPTN ATLAS
Amygdala
CaudateNucleus
Cerebellum
Cerebellum_A
Cerebellum_P
Chiasm
Cornea
CorpusCallosum
Fornix
Glnd_lacrimal
Glnd_Pineal
Hippocampus_A
Hippocampus_P
Hypothalamus
Lens
MedullaOblongata
Midbrain
Optic_nerve
Optic_tract
Orbitofrontal
Pituitary
Pons
Retina
Spinal cord
Thalamus
Ventricles

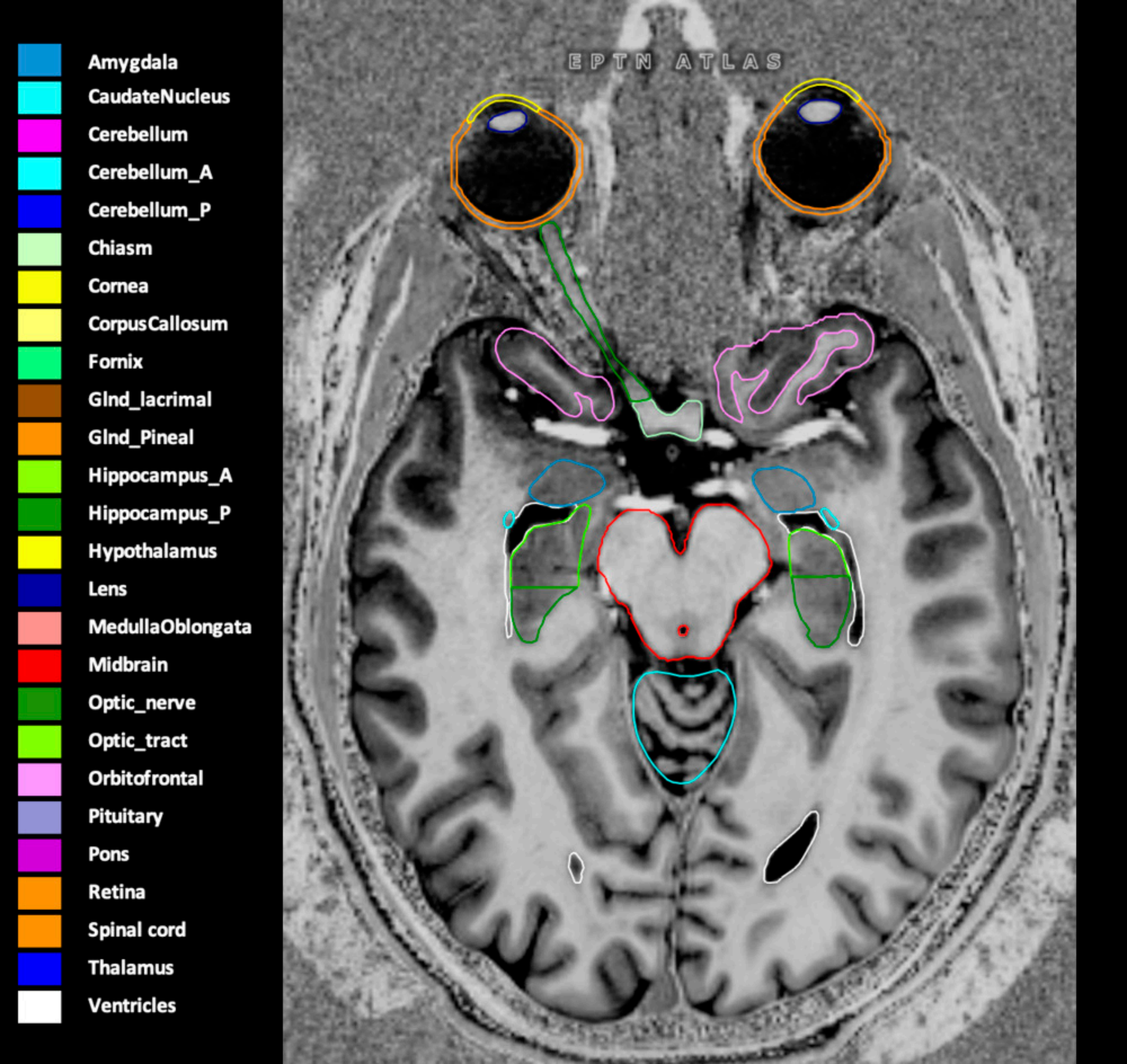

EPTN ATLAS
Amygdala
CaudateNucleus
Cerebellum
Cerebellum_A
Cerebellum_P
Chiasm
Cornea
CorpusCallosum
Fornix
Glnd_lacrimal
Glnd_Pineal
Hippocampus_A
Hippocampus_P
Hypothalamus
Lens
MedullaOblongata
Midbrain
Optic_nerve
Optic_tract
Orbitofrontal
Pituitary
Pons
Retina
Spinal cord
Thalamus
Ventricles

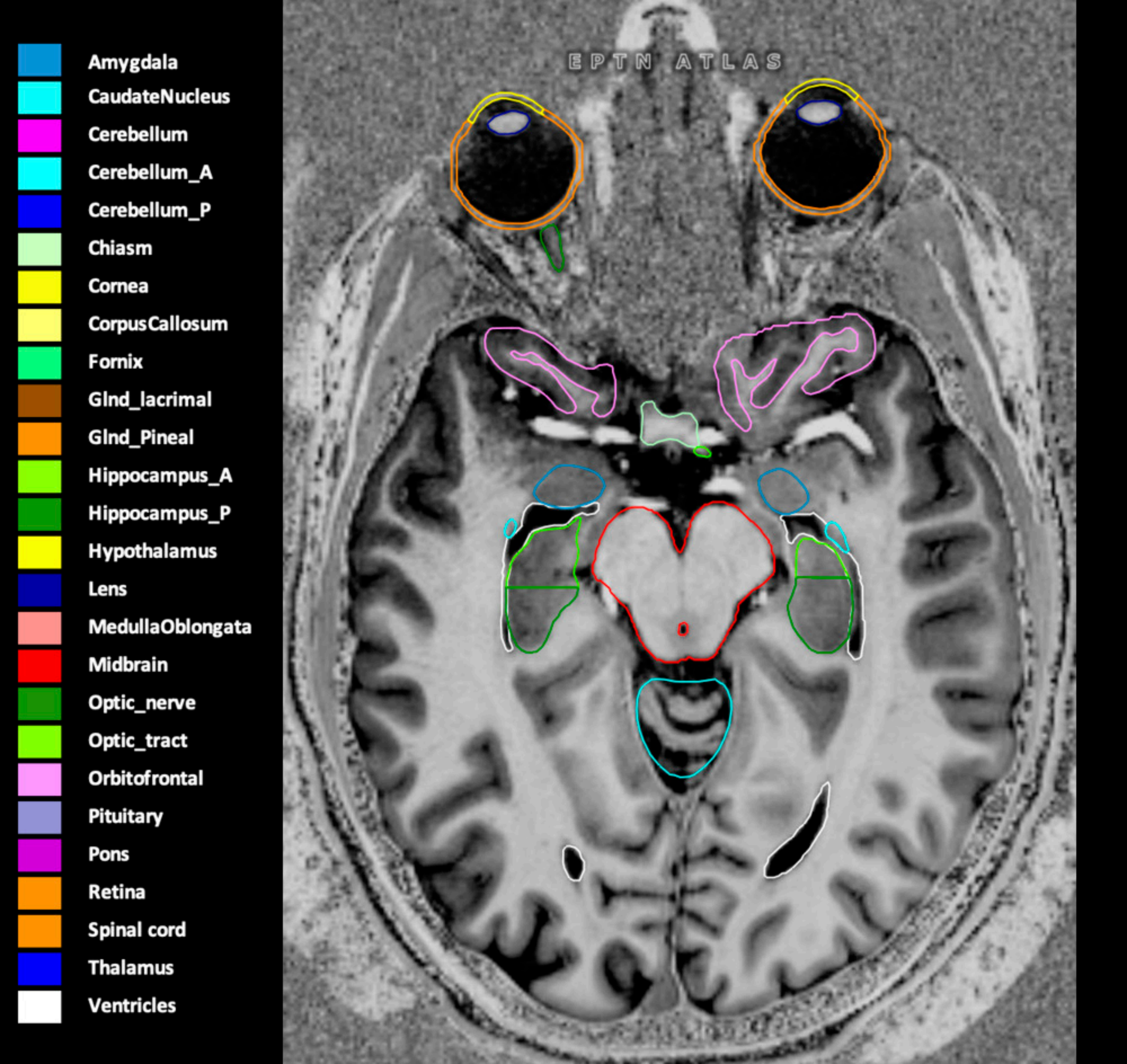

EPTN ATLAS
Amygdala
CaudateNucleus
Cerebellum
Cerebellum_A
Cerebellum_P
Chiasm
Cornea
CorpusCallosum
Fornix
Glnd_lacrimal
Glnd_Pineal
Hippocampus_A
Hippocampus_P
Hypothalamus
Lens
MedullaOblongata
Midbrain
Optic_nerve
Optic_tract
Orbitofrontal
Pituitary
Pons
Retina
Spinal cord
Thalamus
Ventricles

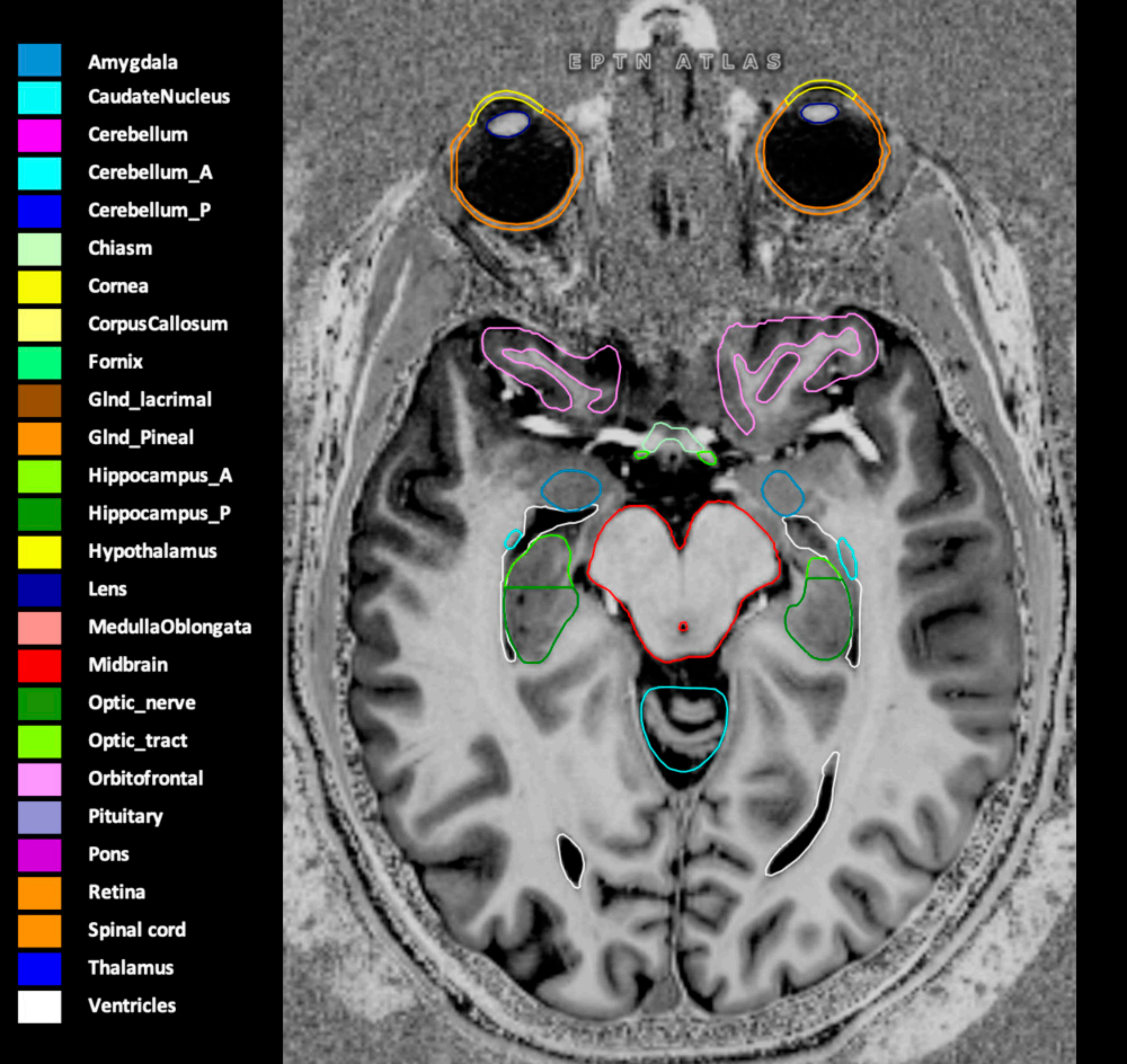

EPTN ATLAS
Amygdala
CaudateNucleus
Cerebellum
Cerebellum_A
Cerebellum_P
Chiasm
Cornea
CorpusCallosum
Fornix
Glnd_lacrimal
Glnd_Pineal
Hippocampus_A
Hippocampus_P
Hypothalamus
Lens
MedullaOblongata
Midbrain
Optic_nerve
Optic_tract
Orbitofrontal
Pituitary
Pons
Retina
Spinal cord
Thalamus
Ventricles

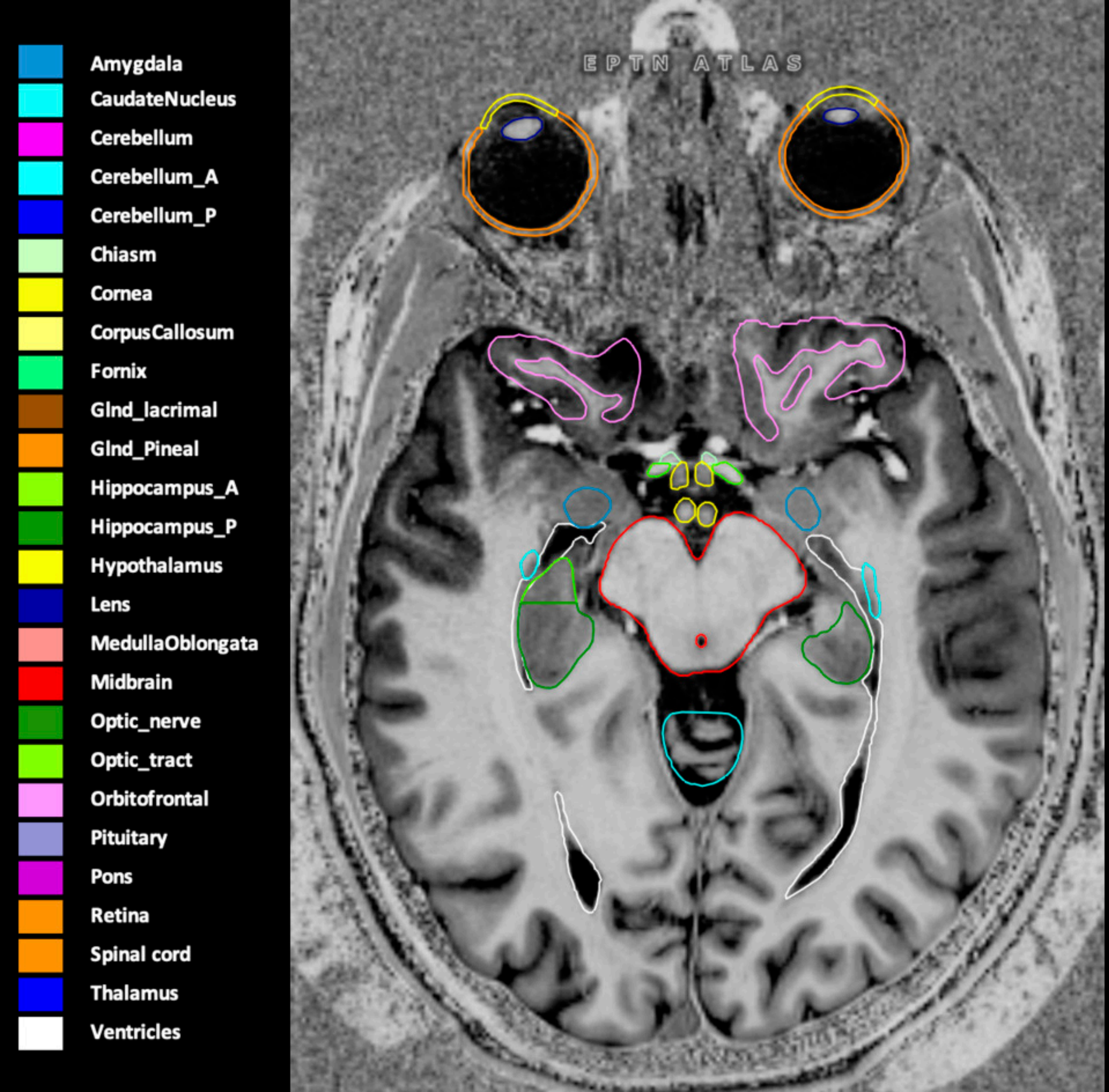

EPTN ATLAS
Amygdala
CaudateNucleus
Cerebellum
Cerebellum_A
Cerebellum_P
Chiasm
Cornea
CorpusCallosum
Fornix
Glnd_lacrimal
Glnd_Pineal
Hippocampus_A
Hippocampus_P
Hypothalamus
Lens
MedullaOblongata
Midbrain
Optic_nerve
Optic_tract
Orbitofrontal
Pituitary
Pons
Retina
Spinal cord
Thalamus
Ventricles

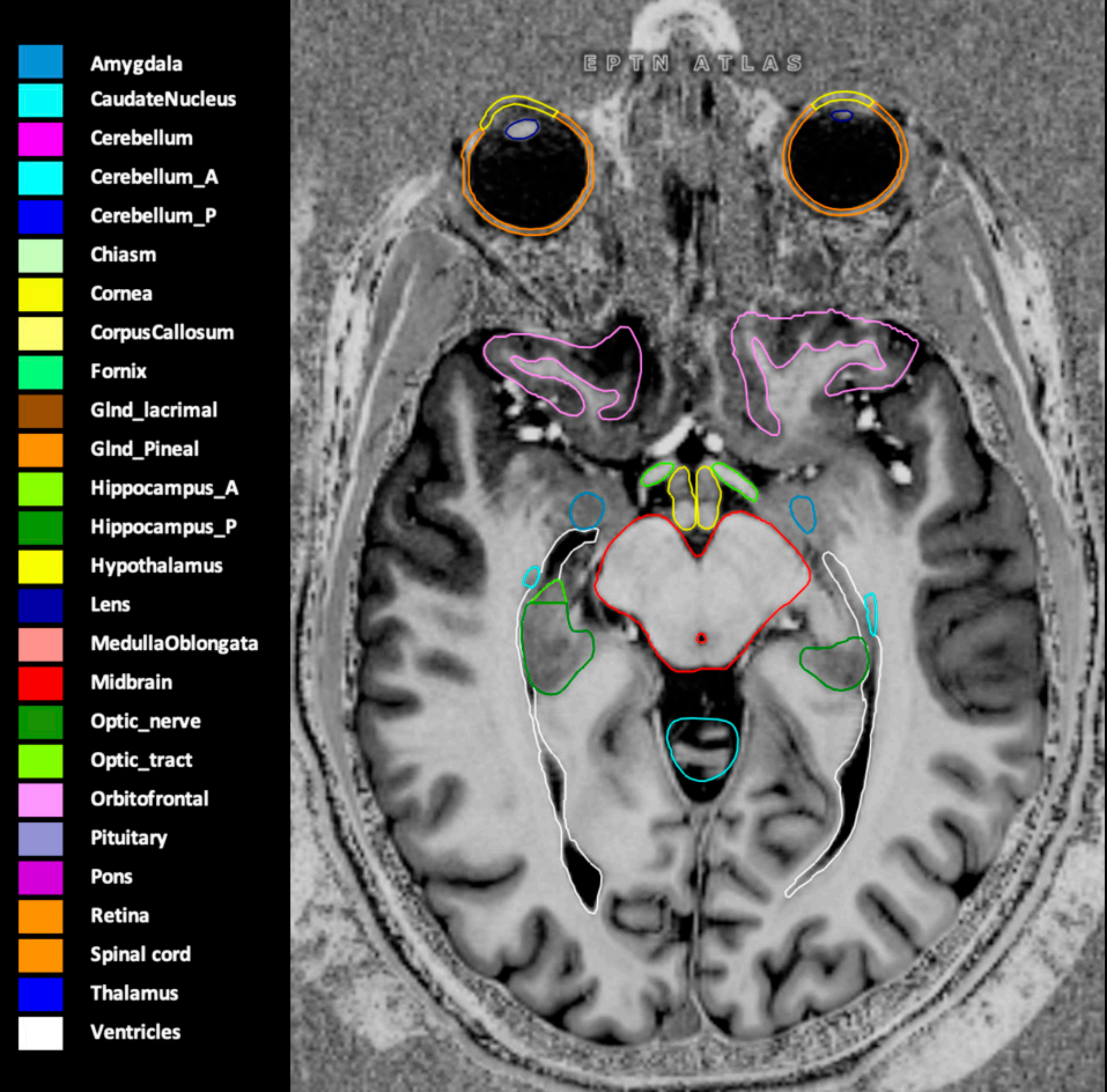

EPTN ATLAS
Amygdala
CaudateNucleus
Cerebellum
Cerebellum_A
Cerebellum_P
Chiasm
Cornea
CorpusCallosum
Fornix
Glnd_lacrimal
Glnd_Pineal
Hippocampus_A
Hippocampus_P
Hypothalamus
Lens
MedullaOblongata
Midbrain
Optic_nerve
Optic_tract
Orbitofrontal
Pituitary
Pons
Retina
Spinal cord
Thalamus
Ventricles

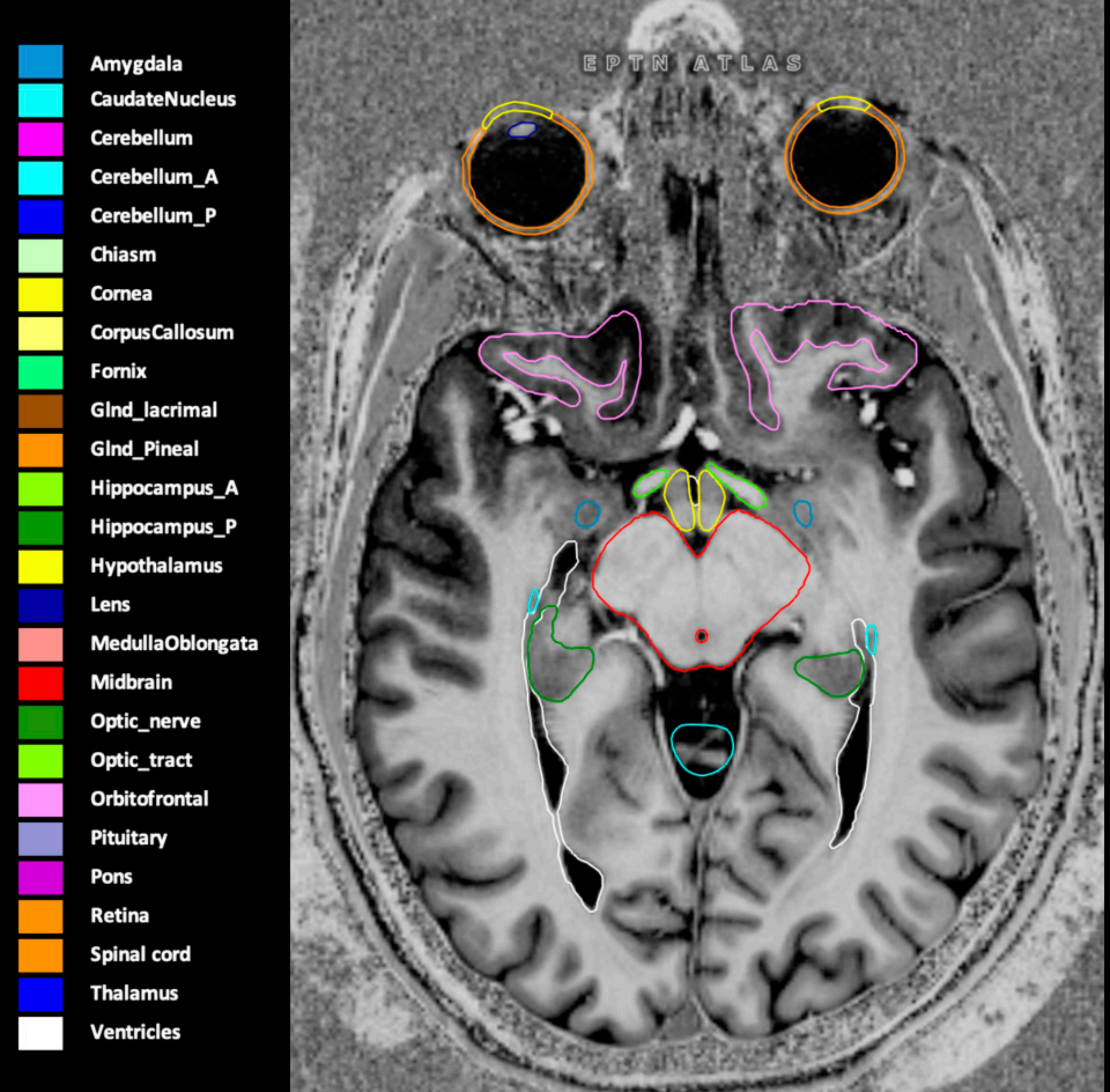

EPTN ATLAS
Amygdala
CaudateNucleus
Cerebellum
Cerebellum_A
Cerebellum_P
Chiasm
Cornea
CorpusCallosum
Fornix
Glnd_lacrimal
Glnd_Pineal
Hippocampus_A
Hippocampus_P
Hypothalamus
Lens
MedullaOblongata
Midbrain
Optic_nerve
Optic_tract
Orbitofrontal
Pituitary
Pons
Retina
Spinal cord
Thalamus
Ventricles

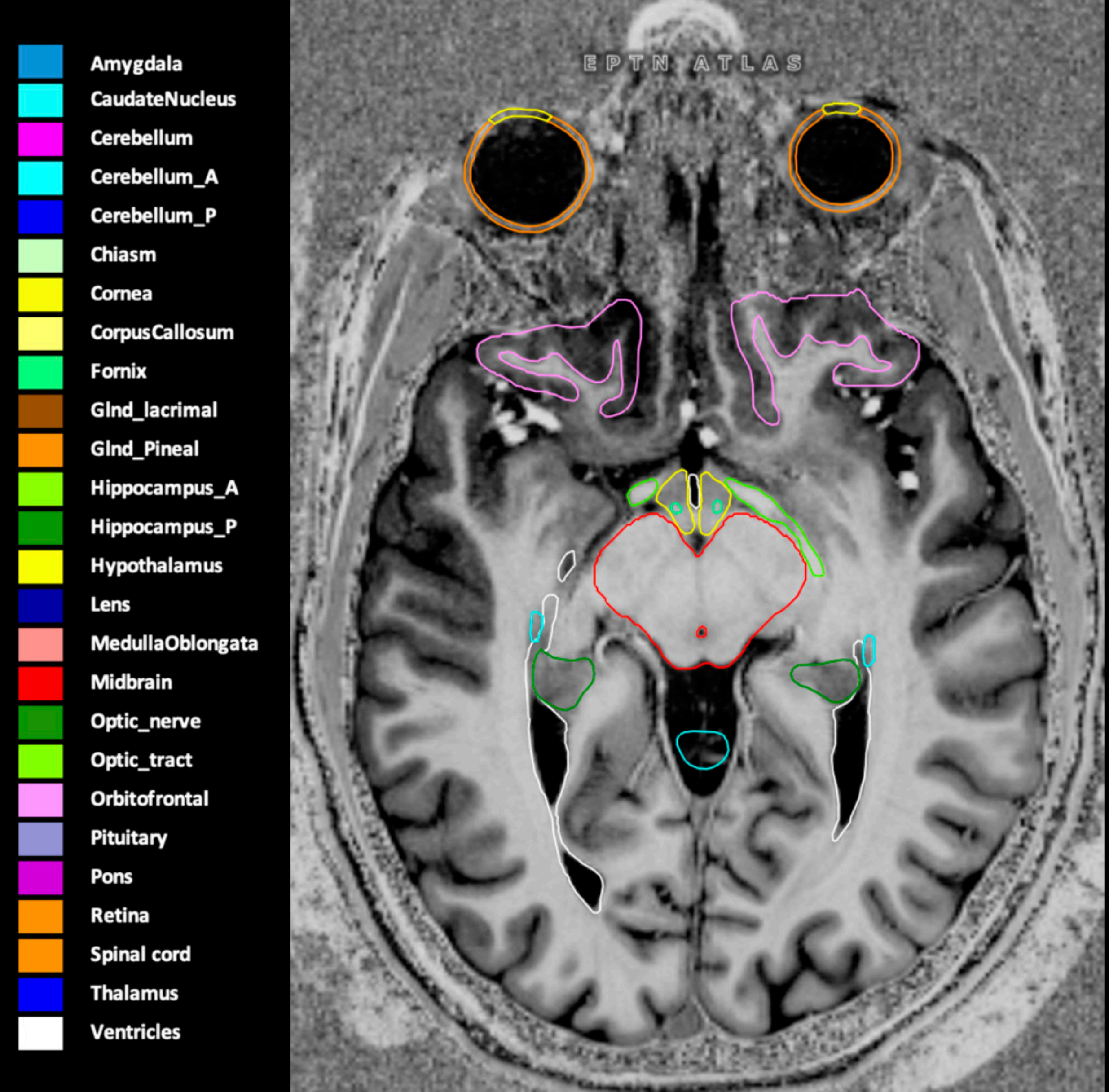

EPTN ATLAS
Amygdala
CaudateNucleus
Cerebellum
Cerebellum_A
Cerebellum_P
Chiasm
Cornea
CorpusCallosum
Fornix
Glnd_lacrimal
Glnd_Pineal
Hippocampus_A
Hippocampus_P
Hypothalamus
Lens
MedullaOblongata
Midbrain
Optic_nerve
Optic_tract
Orbitofrontal
Pituitary
Pons
Retina
Spinal cord
Thalamus
Ventricles

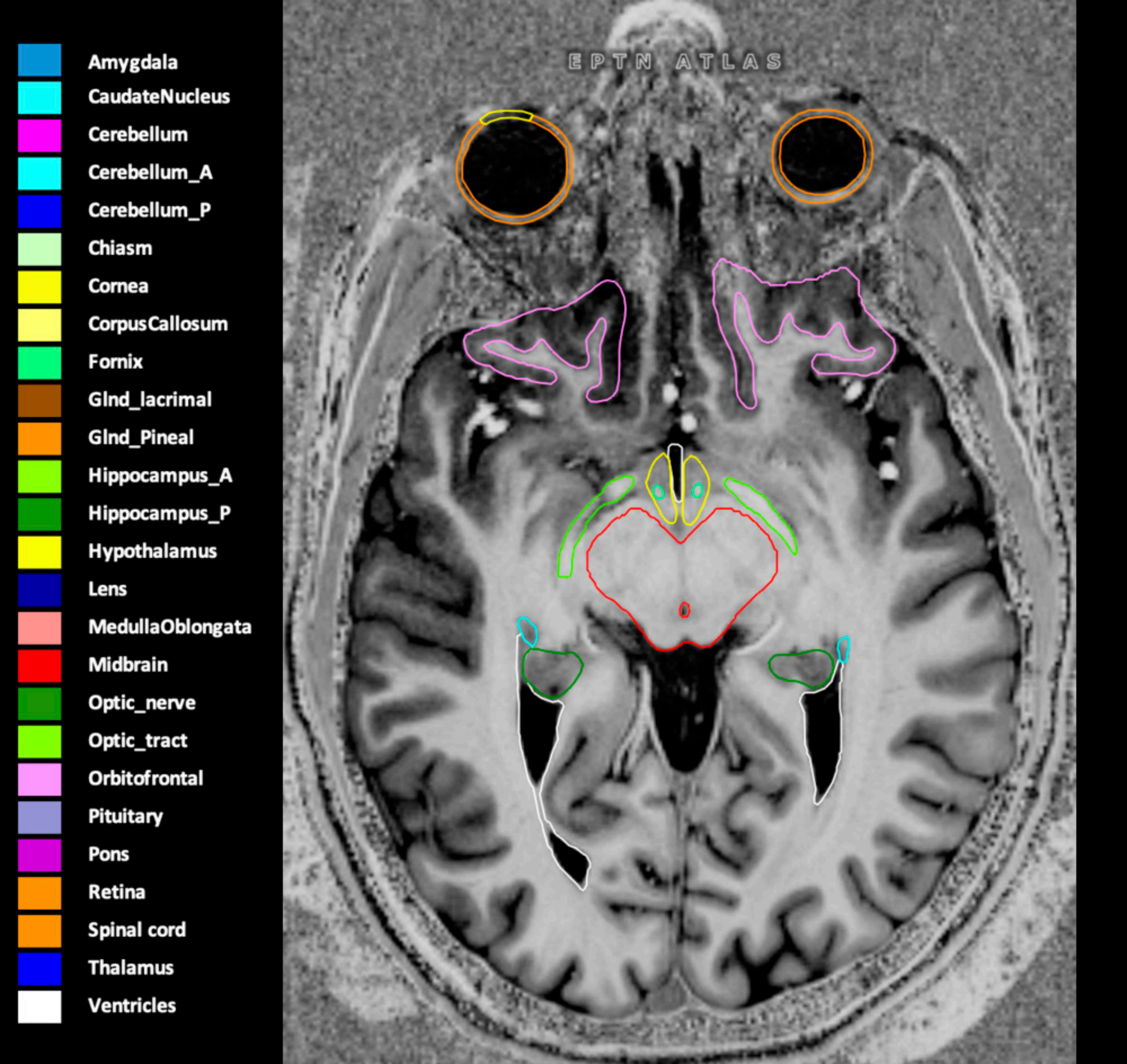

EPTN ATLAS
Amygdala
CaudateNucleus
Cerebellum
Cerebellum_A
Cerebellum_P
Chiasm
Cornea
CorpusCallosum
Fornix
Glnd_lacrimal
Glnd_Pineal
Hippocampus_A
Hippocampus_P
Hypothalamus
Lens
MedullaOblongata
Midbrain
Optic_nerve
Optic_tract
Orbitofrontal
Pituitary
Pons
Retina
Spinal cord
Thalamus
Ventricles

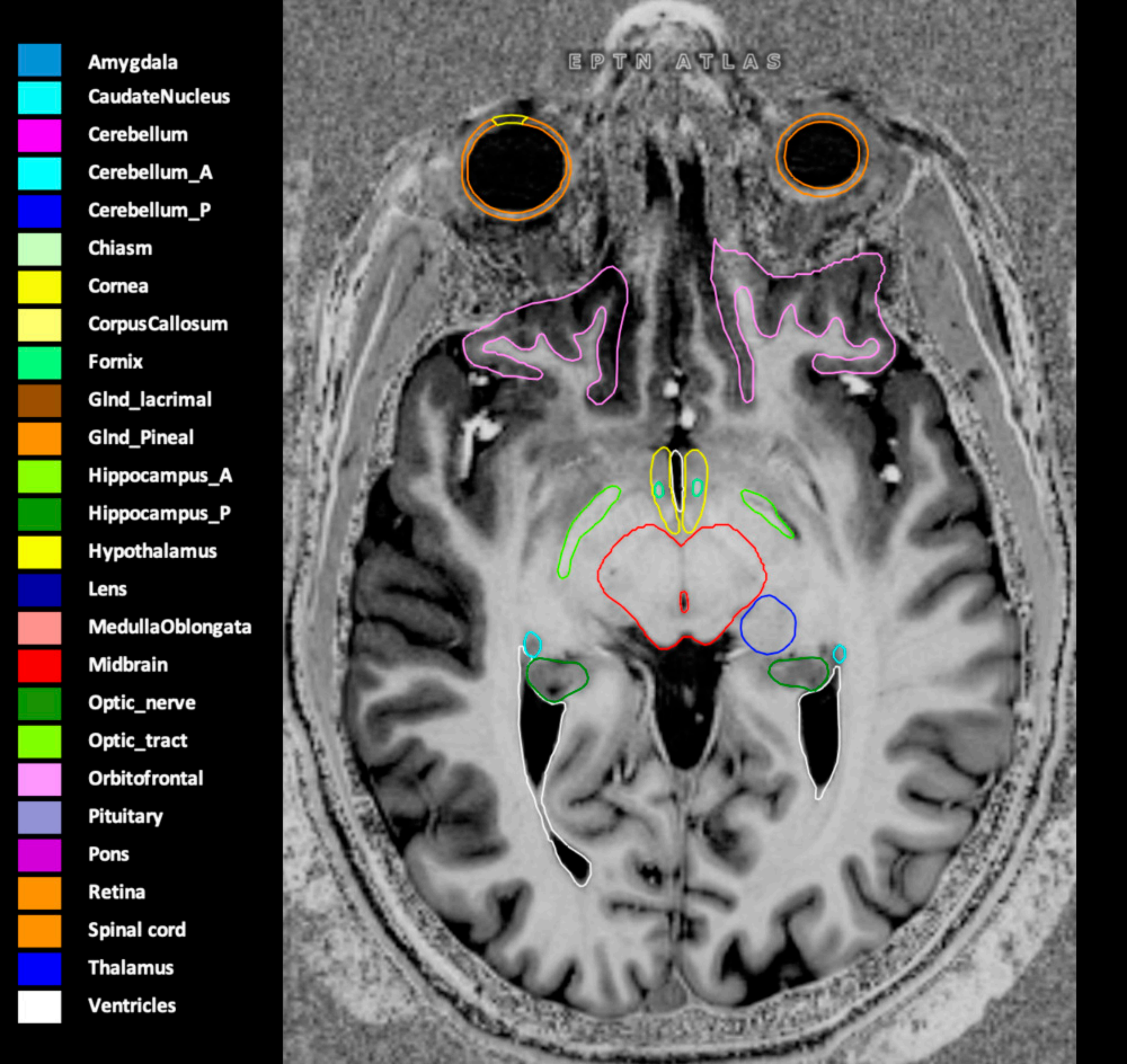

EPTN ATLAS
Amygdala
CaudateNucleus
Cerebellum
Cerebellum_A
Cerebellum_P
Chiasm
Cornea
CorpusCallosum
Fornix
Glnd_lacrimal
Glnd_Pineal
Hippocampus_A
Hippocampus_P
Hypothalamus
Lens
MedullaOblongata
Midbrain
Optic_nerve
Optic_tract
Orbitofrontal
Pituitary
Pons
Retina
Spinal cord
Thalamus
Ventricles

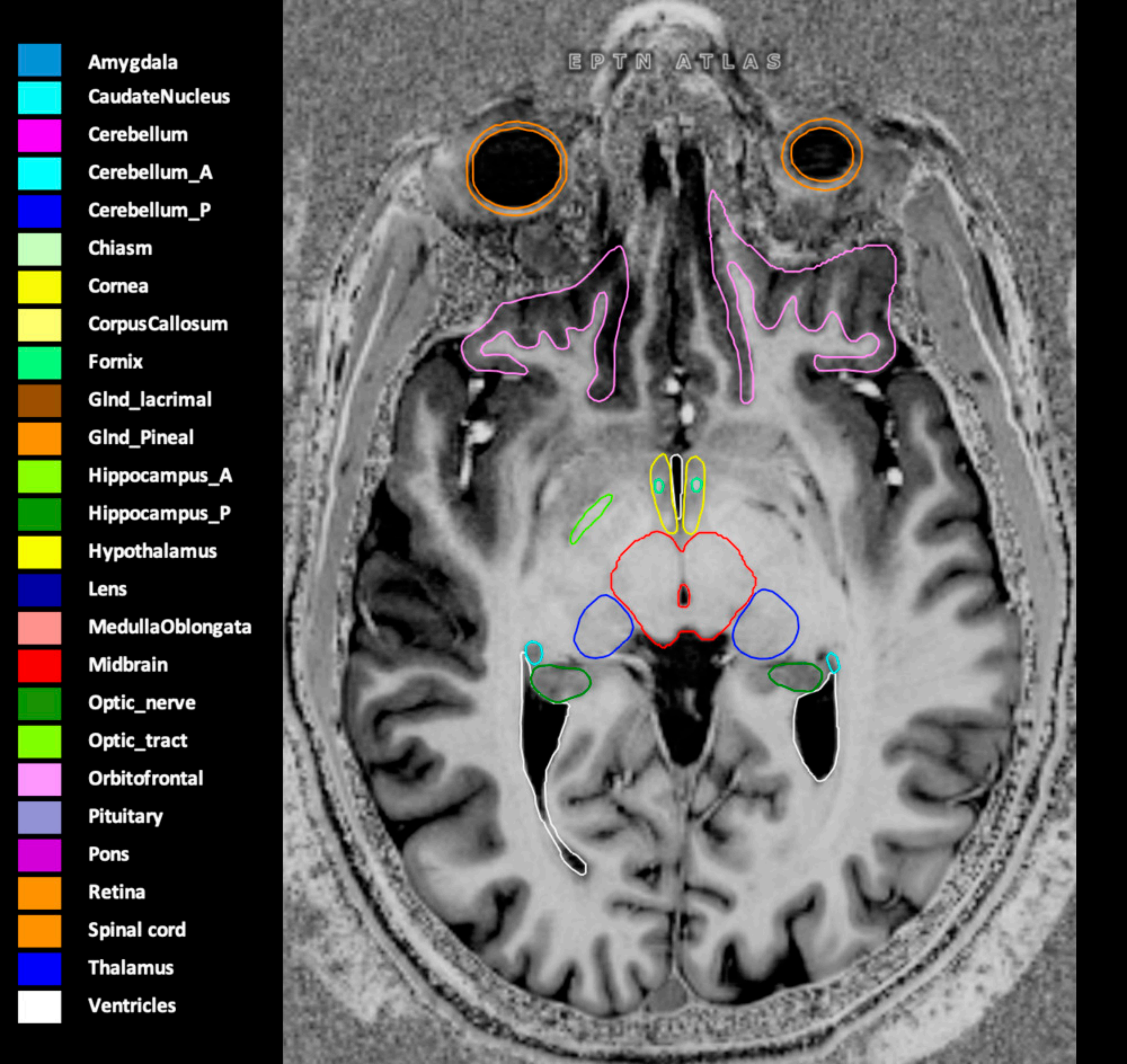

EPTN ATLAS
Amygdala
CaudateNucleus
Cerebellum
Cerebellum_A
Cerebellum_P
Chiasm
Cornea
CorpusCallosum
Fornix
Glnd_lacrimal
Glnd_Pineal
Hippocampus_A
Hippocampus_P
Hypothalamus
Lens
MedullaOblongata
Midbrain
Optic_nerve
Optic_tract
Orbitofrontal
Pituitary
Pons
Retina
Spinal cord
Thalamus
Ventricles

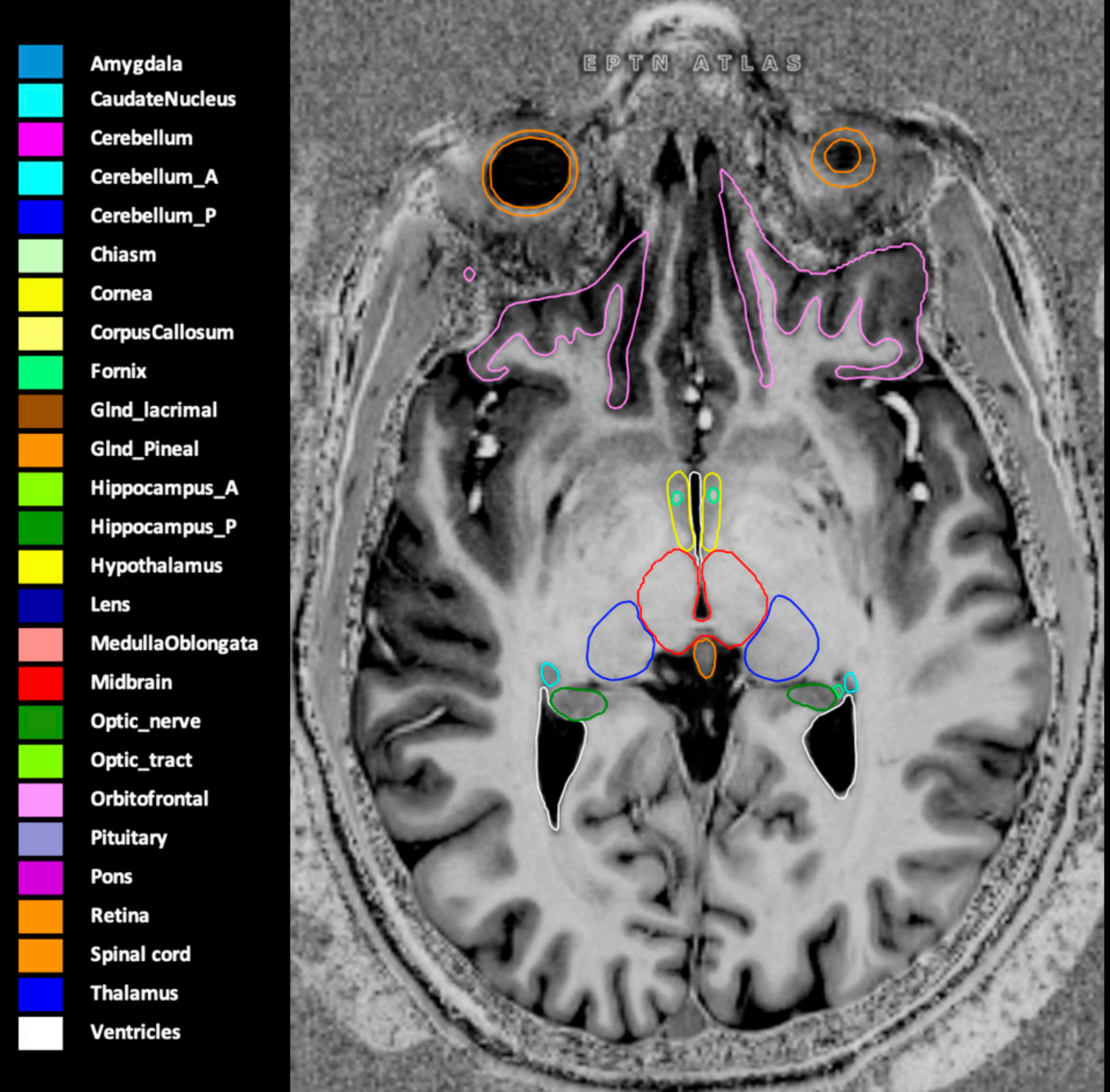

EPTN ATLAS
Amygdala
CaudateNucleus
Cerebellum
Cerebellum_A
Cerebellum_P
Chiasm
Cornea
CorpusCallosum
Fornix
Glnd_lacrimal
Glnd_Pineal
Hippocampus_A
Hippocampus_P
Hypothalamus
Lens
MedullaOblongata
Midbrain
Optic_nerve
Optic_tract
Orbitofrontal
Pituitary
Pons
Retina
Spinal cord
Thalamus
Ventricles

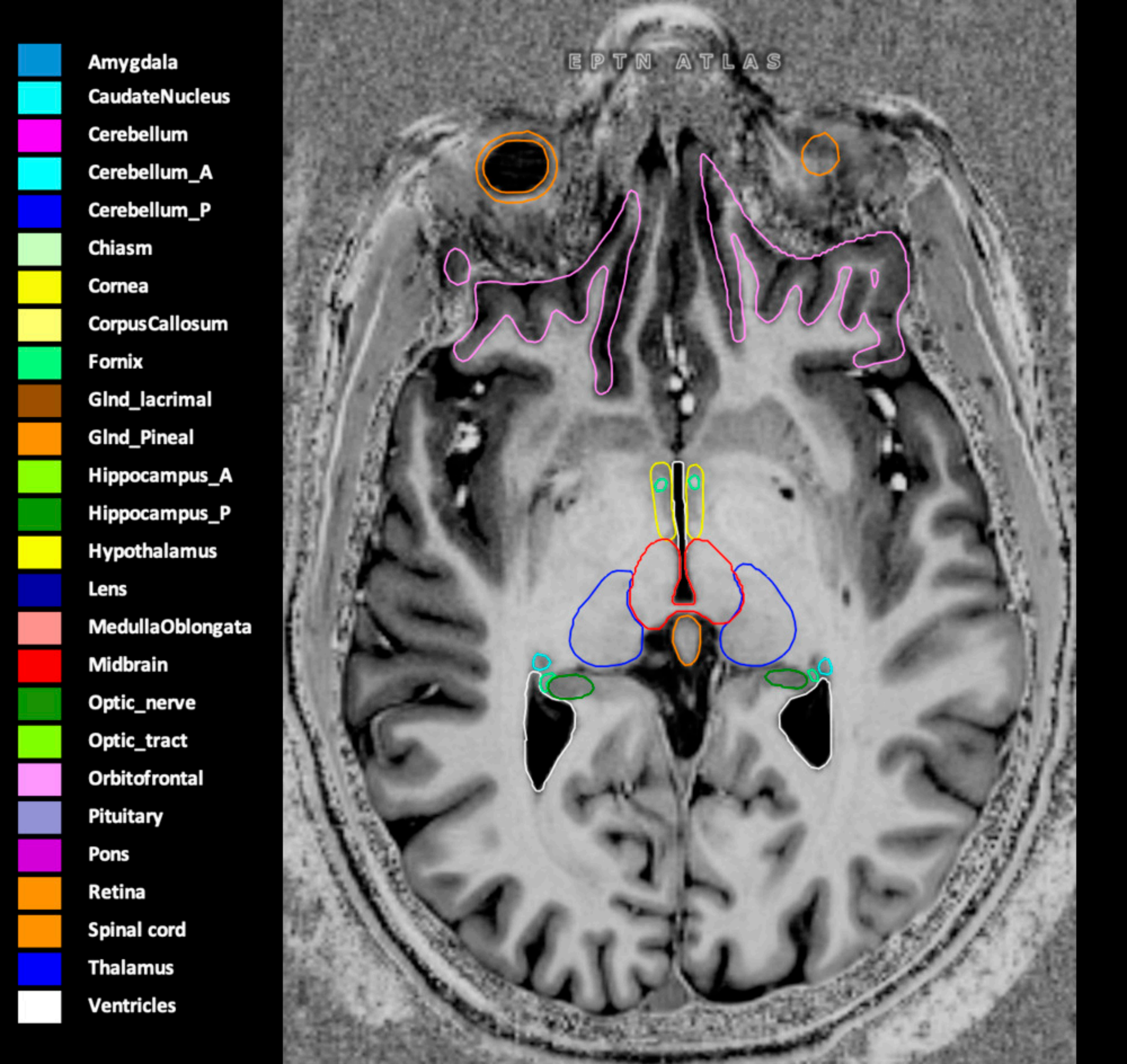

EPTN ATLAS
Amygdala
CaudateNucleus
Cerebellum
Cerebellum_A
Cerebellum_P
Chiasm
Cornea
CorpusCallosum
Fornix
Glnd_lacrimal
Glnd_Pineal
Hippocampus_A
Hippocampus_P
Hypothalamus
Lens
MedullaOblongata
Midbrain
Optic_nerve
Optic_tract
Orbitofrontal
Pituitary
Pons
Retina
Spinal cord
Thalamus
Ventricles

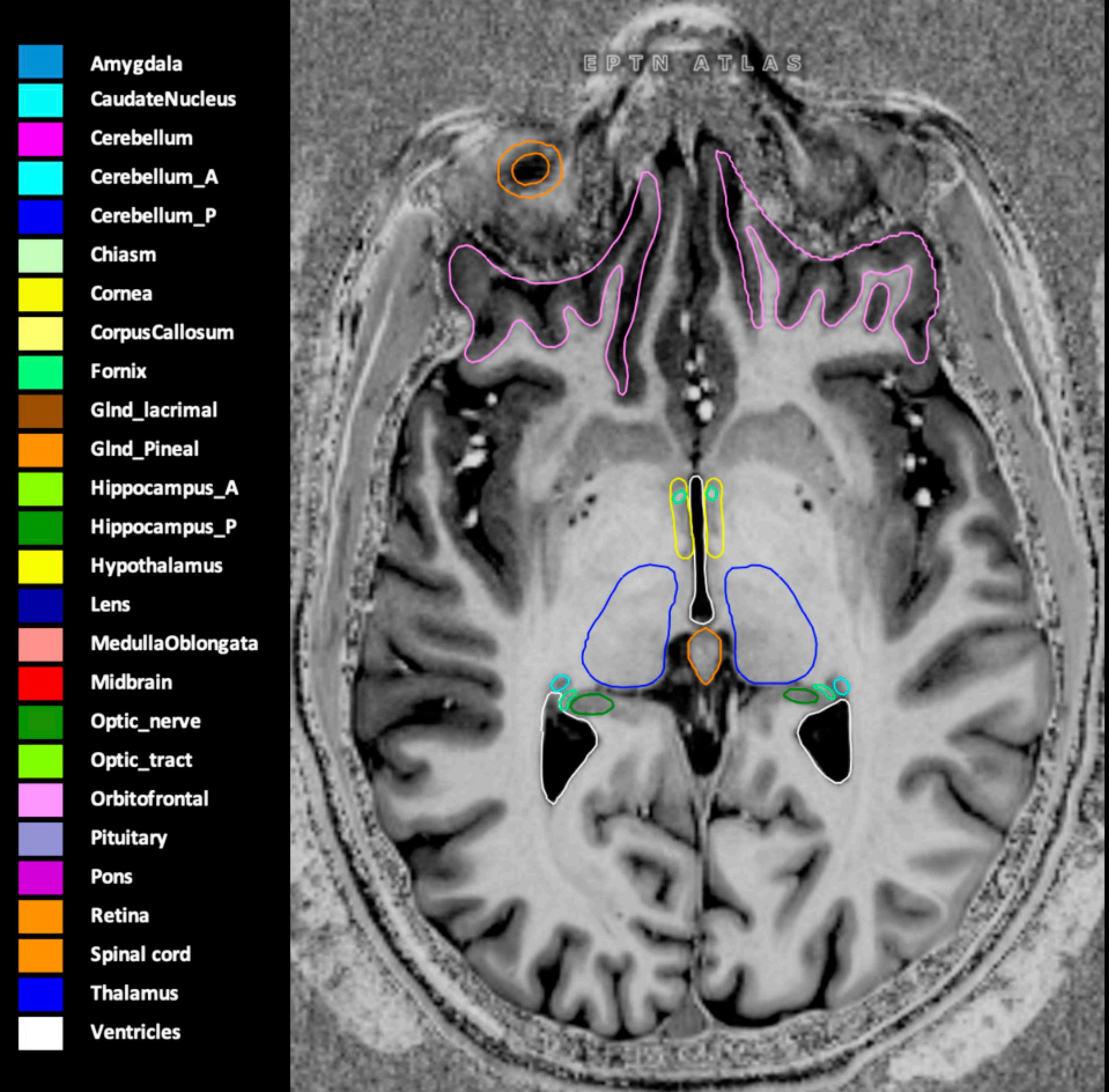

EPTN ATLAS
Amygdala
CaudateNucleus
Cerebellum
Cerebellum_A
Cerebellum_P
Chiasm
Cornea
CorpusCallosum
Fornix
Glnd_lacrimal
Glnd_Pineal
Hippocampus_A
Hippocampus_P
Hypothalamus
Lens
MedullaOblongata
Midbrain
Optic_nerve
Optic_tract
Orbitofrontal
Pituitary
Pons
Retina
Spinal cord
Thalamus
Ventricles

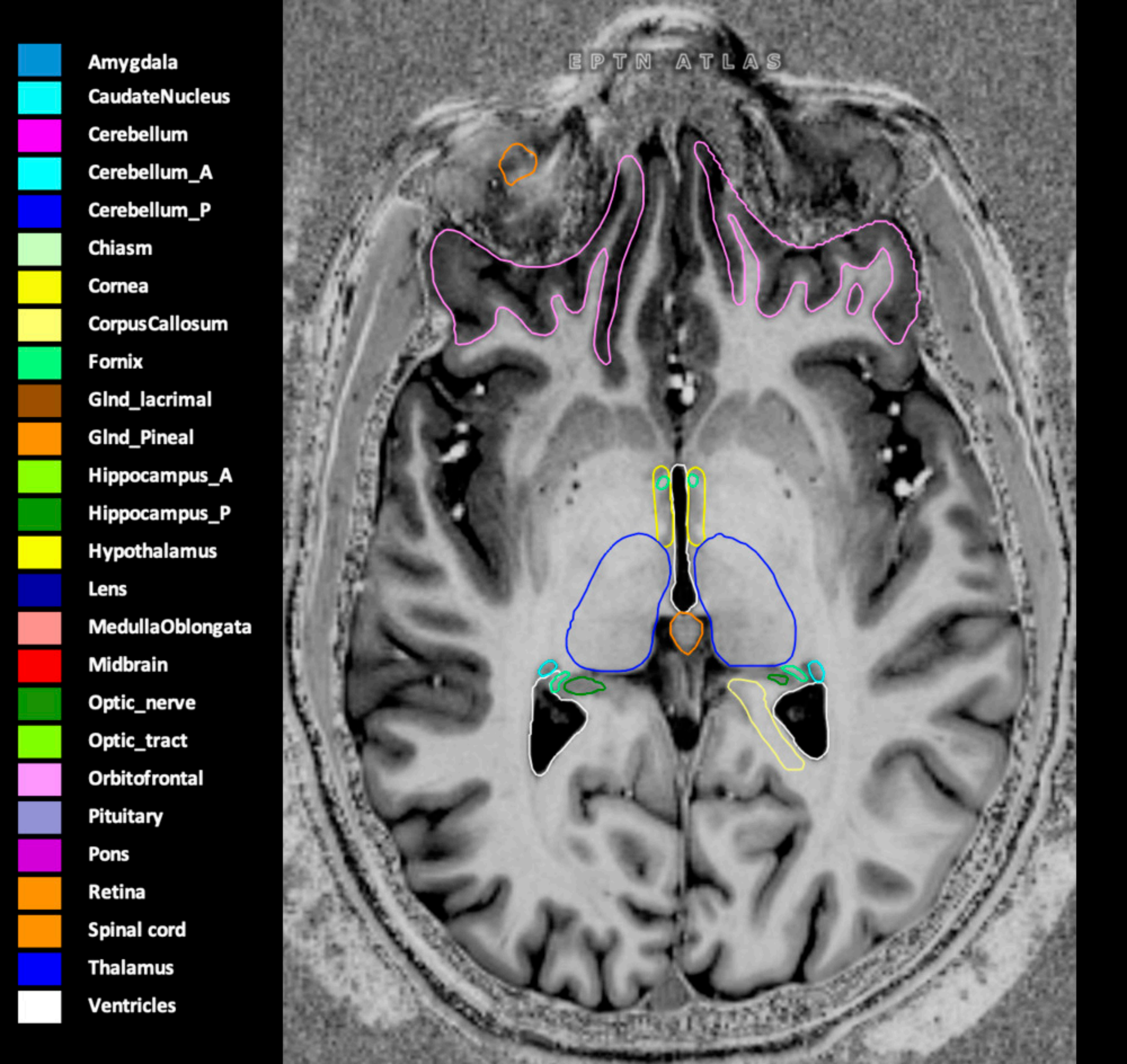

EPTN ATLAS
Amygdala
CaudateNucleus
Cerebellum
Cerebellum_A
Cerebellum_P
Chiasm
Cornea
CorpusCallosum
Fornix
Glnd_lacrimal
Glnd_Pineal
Hippocampus_A
Hippocampus_P
Hypothalamus
Lens
MedullaOblongata
Midbrain
Optic_nerve
Optic_tract
Orbitofrontal
Pituitary
Pons
Retina
Spinal cord
Thalamus
Ventricles

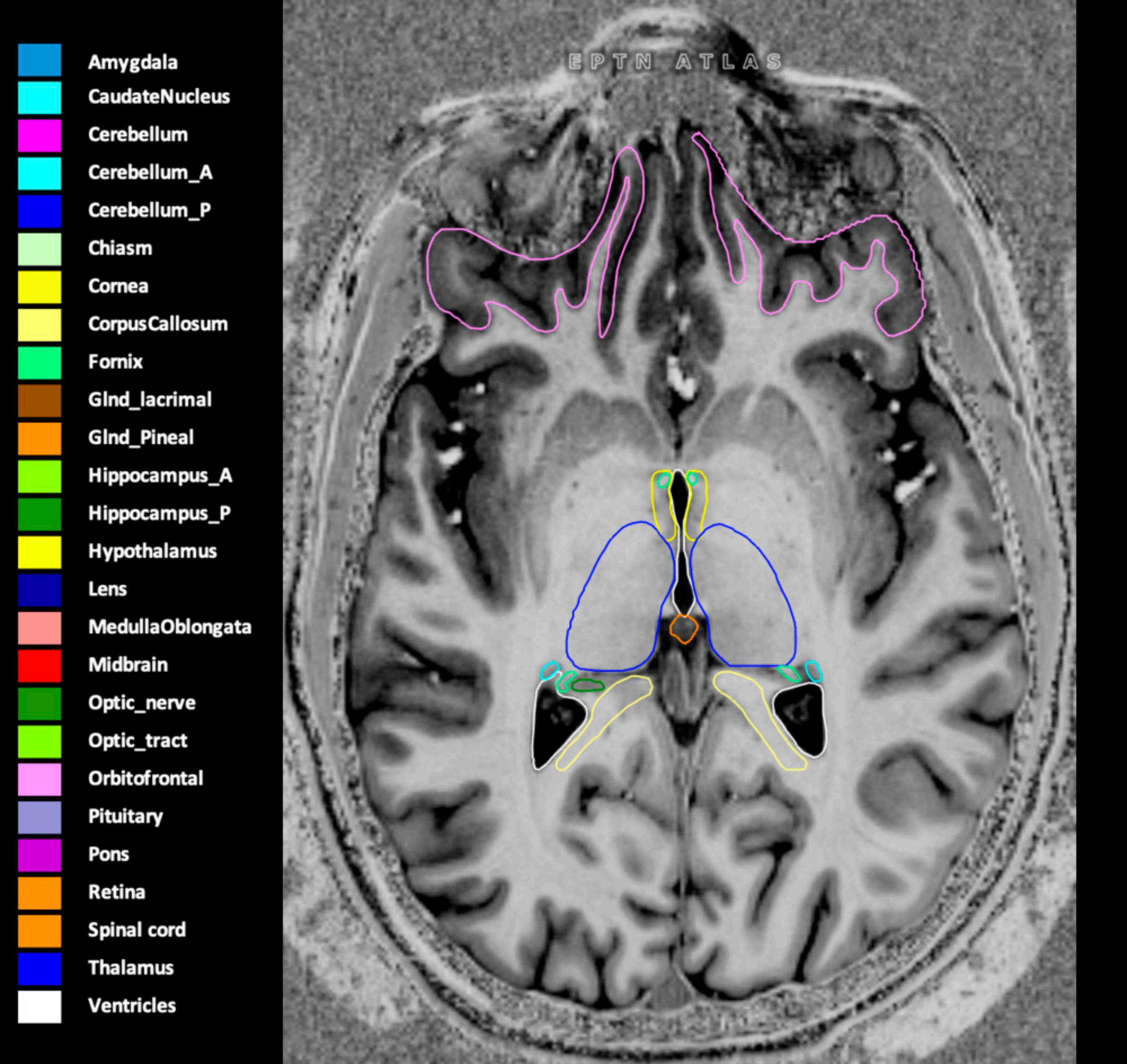

EPTN ATLAS
Amygdala
CaudateNucleus
Cerebellum
Cerebellum_A
Cerebellum_P
Chiasm
Cornea
CorpusCallosum
Fornix
Glnd_lacrimal
Glnd_Pineal
Hippocampus_A
Hippocampus_P
Hypothalamus
Lens
MedullaOblongata
Midbrain
Optic_nerve
Optic_tract
Orbitofrontal
Pituitary
Pons
Retina
Spinal cord
Thalamus
Ventricles

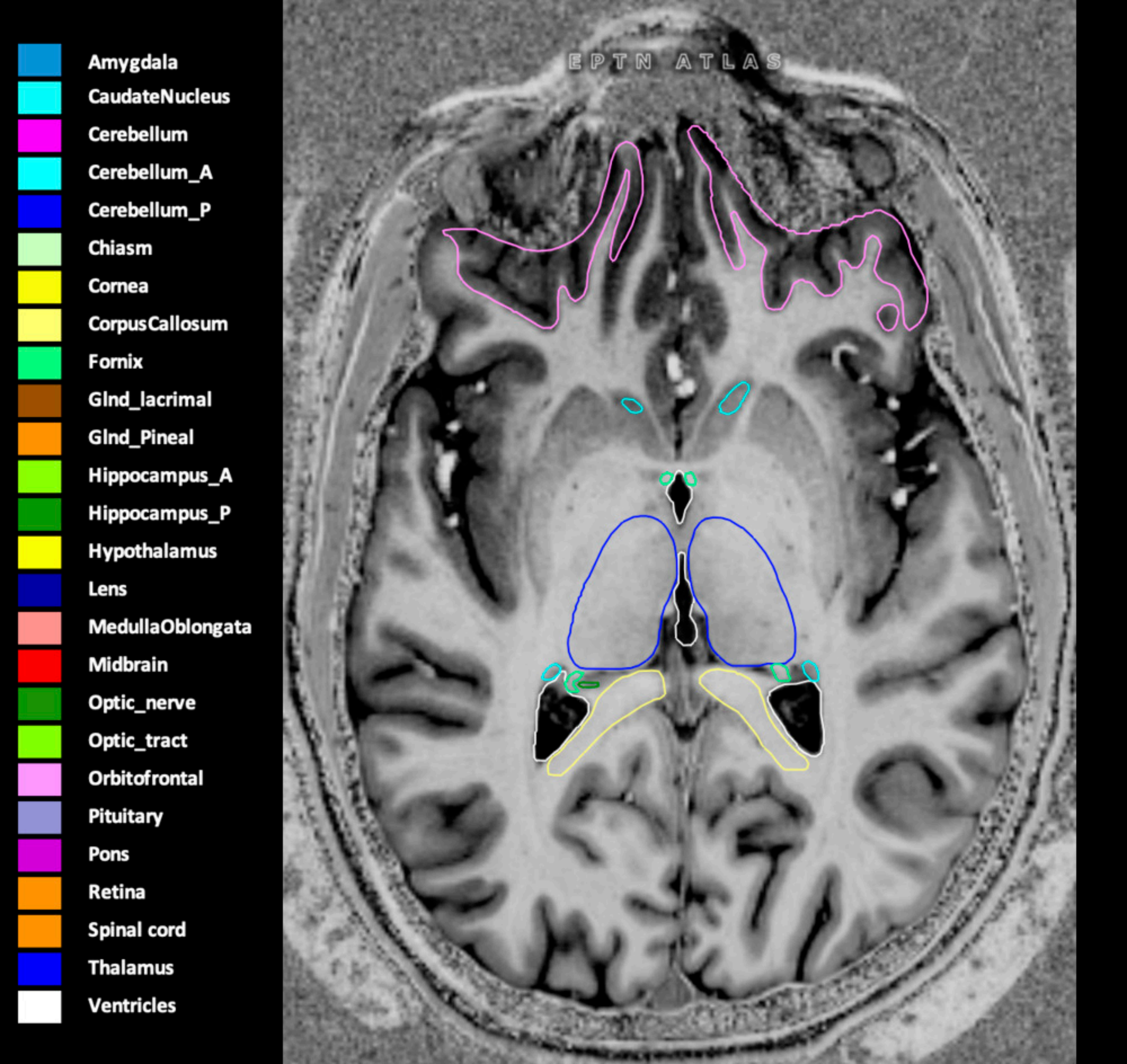

EPTN ATLAS
Amygdala
CaudateNucleus
Cerebellum
Cerebellum_A
Cerebellum_P
Chiasm
Cornea
CorpusCallosum
Fornix
Glnd_lacrimal
Glnd_Pineal
Hippocampus_A
Hippocampus_P
Hypothalamus
Lens
MedullaOblongata
Midbrain
Optic_nerve
Optic_tract
Orbitofrontal
Pituitary
Pons
Retina
Spinal cord
Thalamus
Ventricles

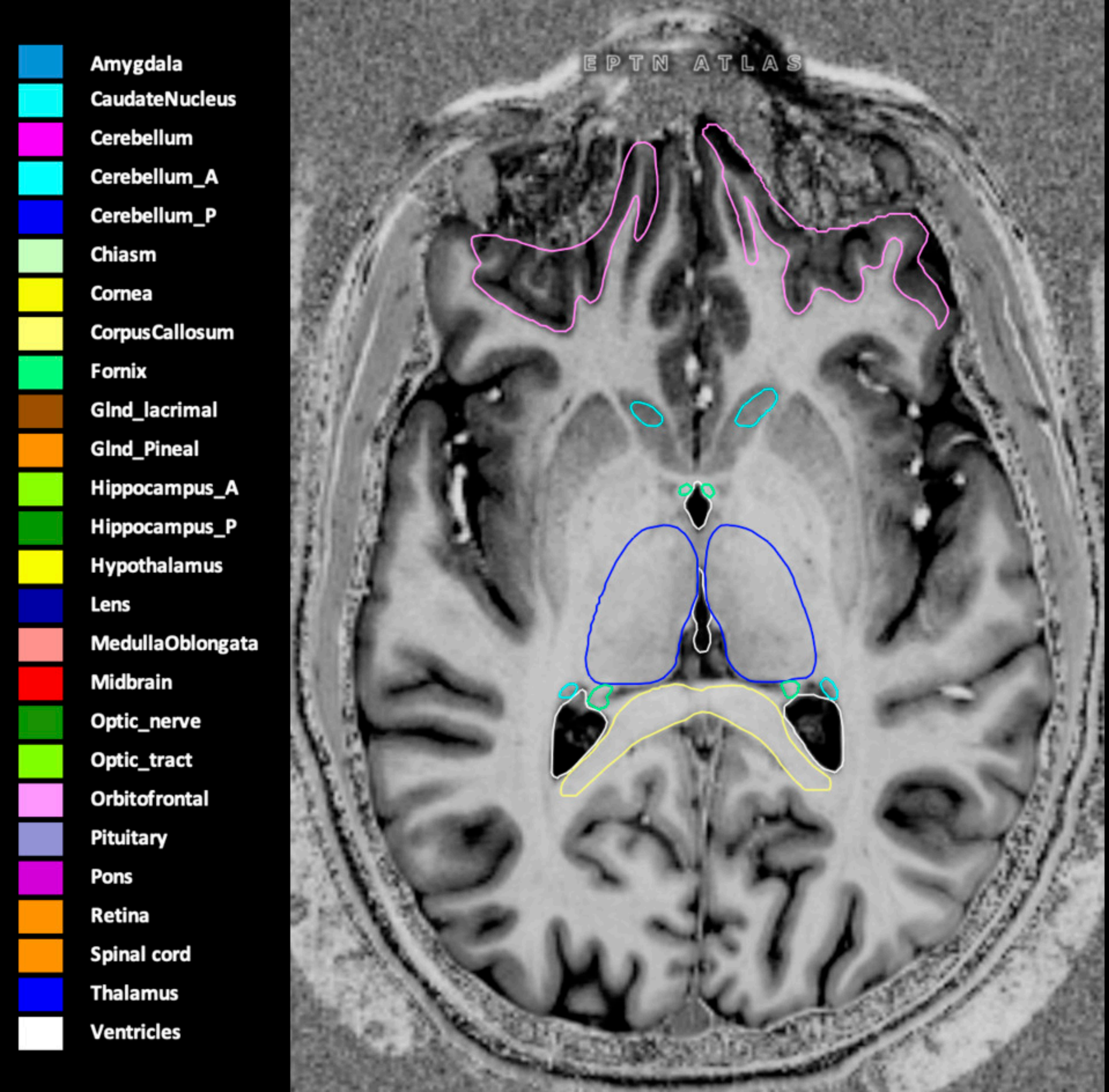

EPTN ATLAS
Amygdala
CaudateNucleus
Cerebellum
Cerebellum_A
Cerebellum_P
Chiasm
Cornea
CorpusCallosum
Fornix
Glnd_lacrimal
Glnd_Pineal
Hippocampus_A
Hippocampus_P
Hypothalamus
Lens
MedullaOblongata
Midbrain
Optic_nerve
Optic_tract
Orbitofrontal
Pituitary
Pons
Retina
Spinal cord
Thalamus
Ventricles

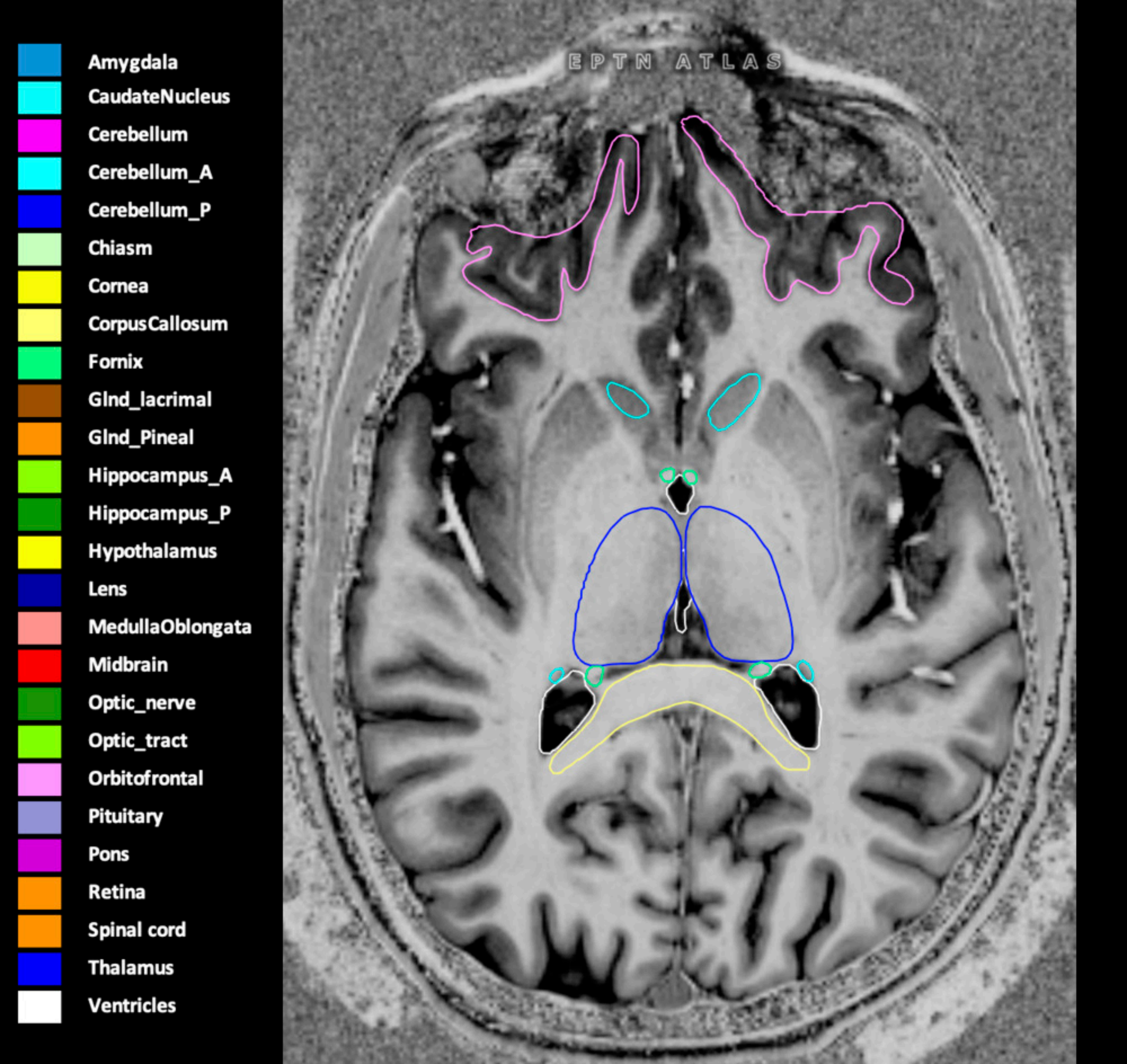

EPTN ATLAS
Amygdala
CaudateNucleus
Cerebellum
Cerebellum_A
Cerebellum_P
Chiasm
Cornea
CorpusCallosum
Fornix
Glnd_lacrimal
Glnd_Pineal
Hippocampus_A
Hippocampus_P
Hypothalamus
Lens
MedullaOblongata
Midbrain
Optic_nerve
Optic_tract
Orbitofrontal
Pituitary
Pons
Retina
Spinal cord
Thalamus
Ventricles

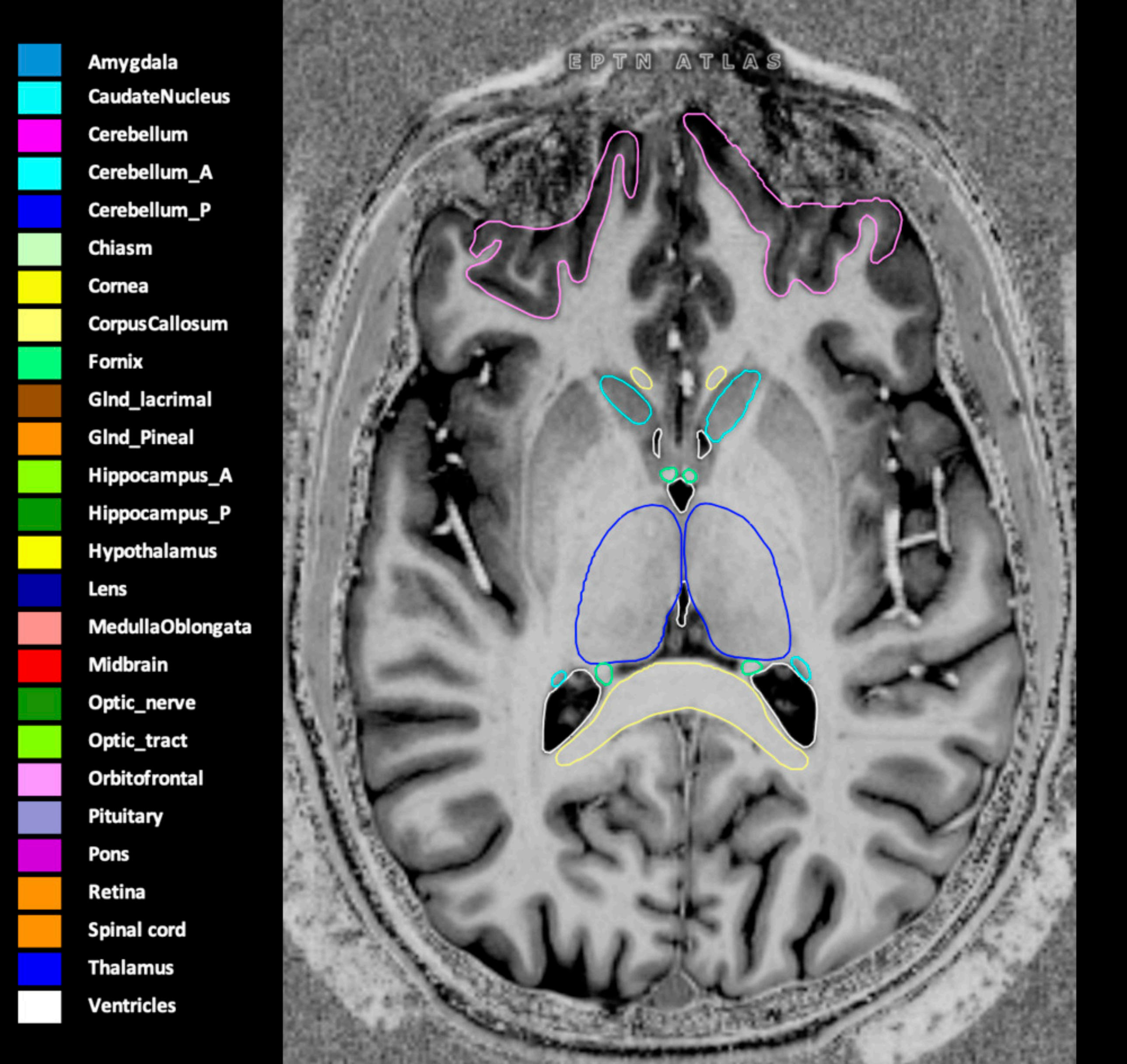

EPTN ATLAS
Amygdala
CaudateNucleus
Cerebellum
Cerebellum_A
Cerebellum_P
Chiasm
Cornea
CorpusCallosum
Fornix
Glnd_lacrimal
Glnd_Pineal
Hippocampus_A
Hippocampus_P
Hypothalamus
Lens
MedullaOblongata
Midbrain
Optic_nerve
Optic_tract
Orbitofrontal
Pituitary
Pons
Retina
Spinal cord
Thalamus
Ventricles

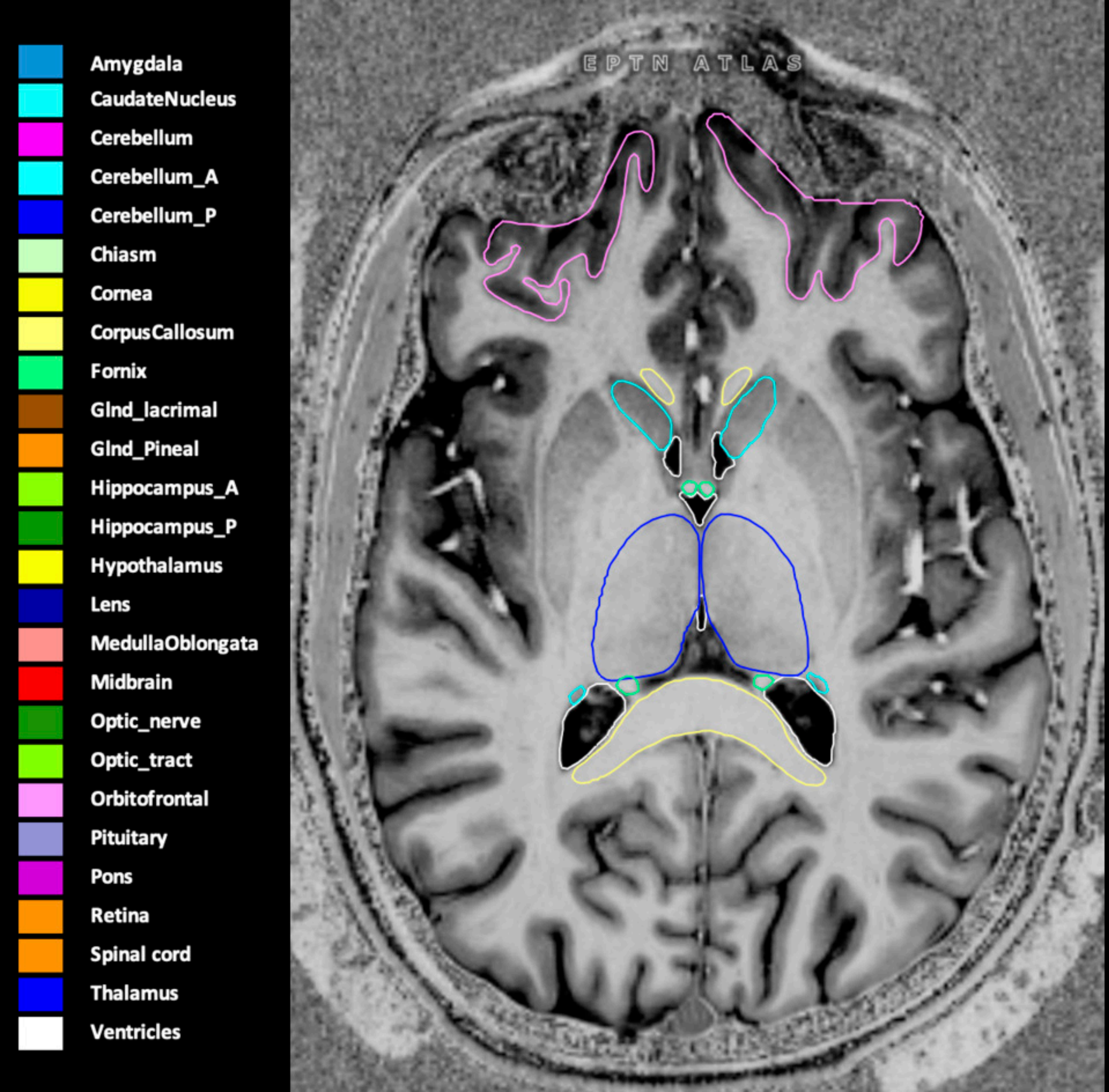

EPTN ATLAS
Amygdala
CaudateNucleus
Cerebellum
Cerebellum_A
Cerebellum_P
Chiasm
Cornea
CorpusCallosum
Fornix
Glnd_lacrimal
Glnd_Pineal
Hippocampus_A
Hippocampus_P
Hypothalamus
Lens
MedullaOblongata
Midbrain
Optic_nerve
Optic_tract
Orbitofrontal
Pituitary
Pons
Retina
Spinal cord
Thalamus
Ventricles

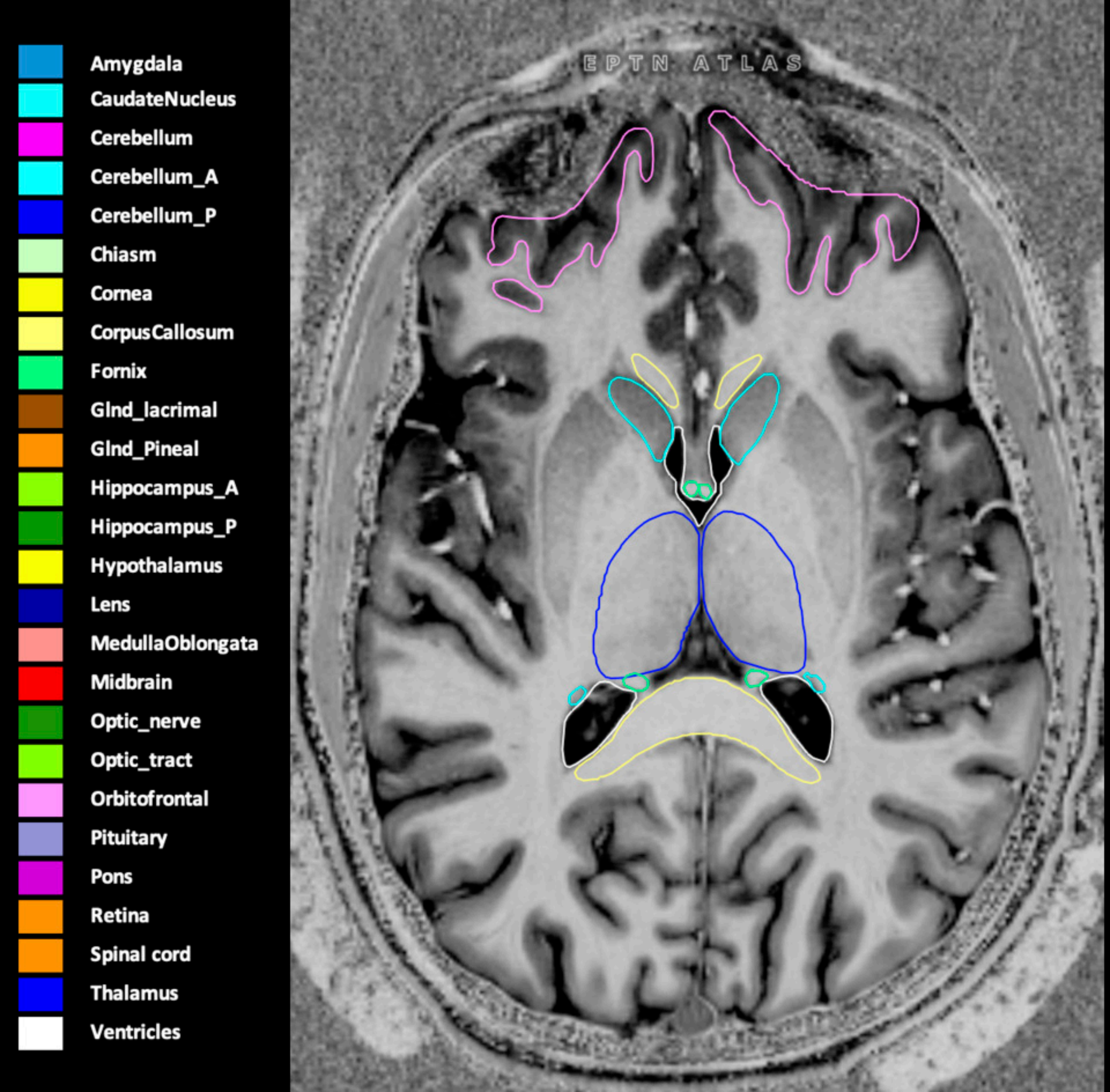

EPTN ATLAS
Amygdala
CaudateNucleus
Cerebellum
Cerebellum_A
Cerebellum_P
Chiasm
Cornea
CorpusCallosum
Fornix
Glnd_lacrimal
Glnd_Pineal
Hippocampus_A
Hippocampus_P
Hypothalamus
Lens
MedullaOblongata
Midbrain
Optic_nerve
Optic_tract
Orbitofrontal
Pituitary
Pons
Retina
Spinal cord
Thalamus
Ventricles

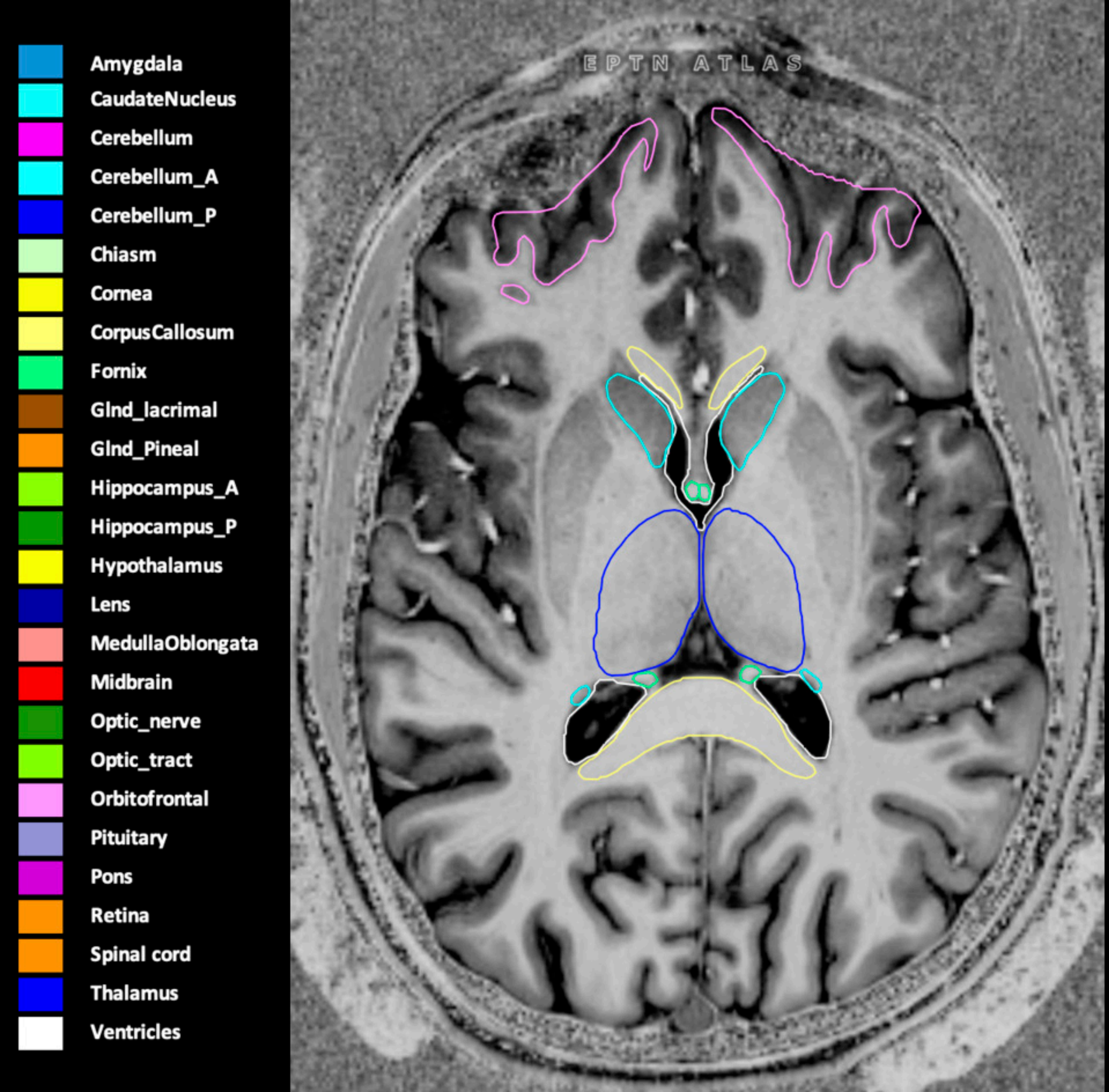

EPTN ATLAS
Amygdala
CaudateNucleus
Cerebellum
Cerebellum_A
Cerebellum_P
Chiasm
Cornea
CorpusCallosum
Fornix
Glnd_lacrimal
Glnd_Pineal
Hippocampus_A
Hippocampus_P
Hypothalamus
Lens
MedullaOblongata
Midbrain
Optic_nerve
Optic_tract
Orbitofrontal
Pituitary
Pons
Retina
Spinal cord
Thalamus
Ventricles

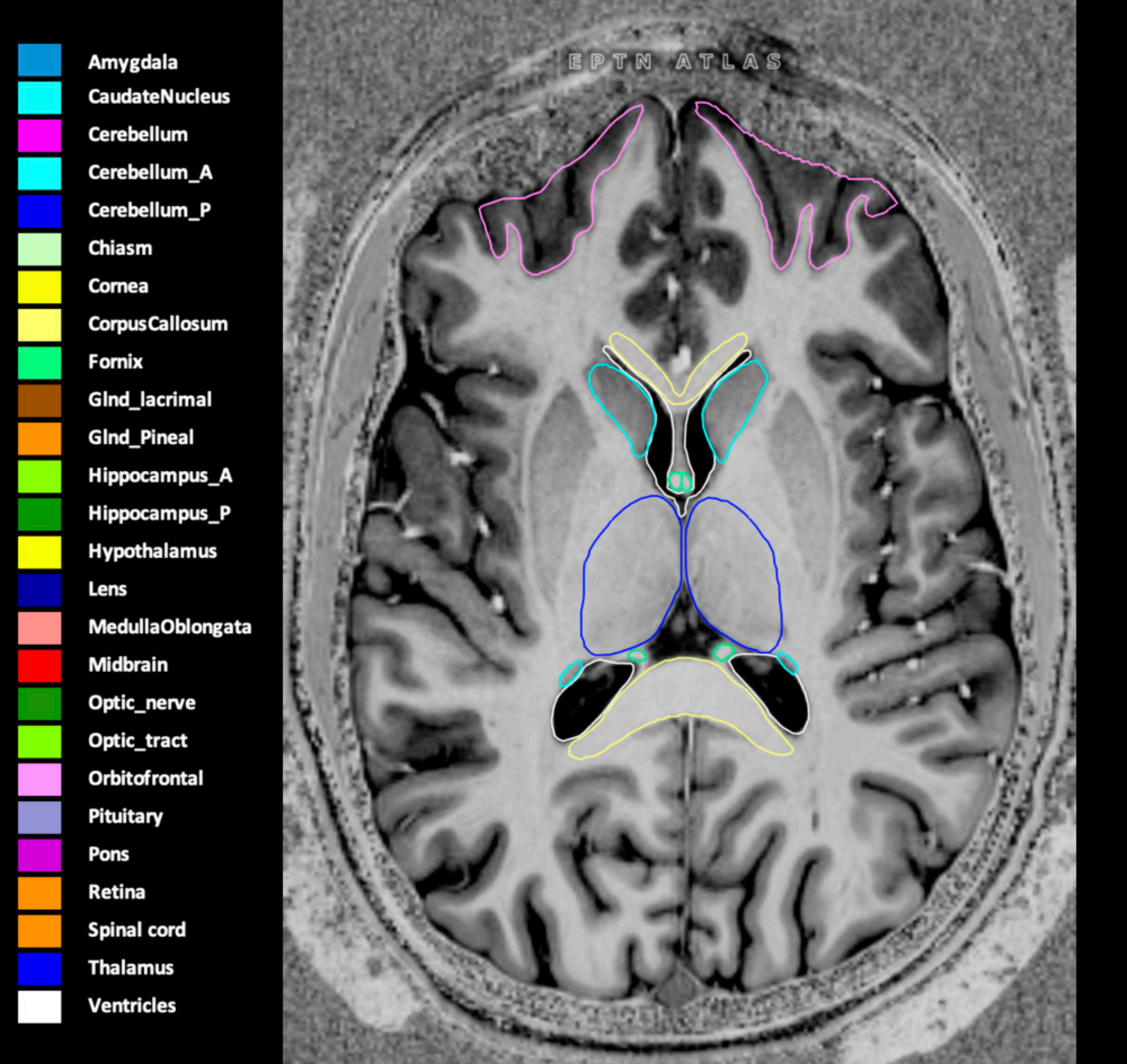

EPTN ATLAS
Amygdala
CaudateNucleus
Cerebellum
Cerebellum_A
Cerebellum_P
Chiasm
Cornea
CorpusCallosum
Fornix
Glnd_lacrimal
Glnd_Pineal
Hippocampus_A
Hippocampus_P
Hypothalamus
Lens
MedullaOblongata
Midbrain
Optic_nerve
Optic_tract
Orbitofrontal
Pituitary
Pons
Retina
Spinal cord
Thalamus
Ventricles

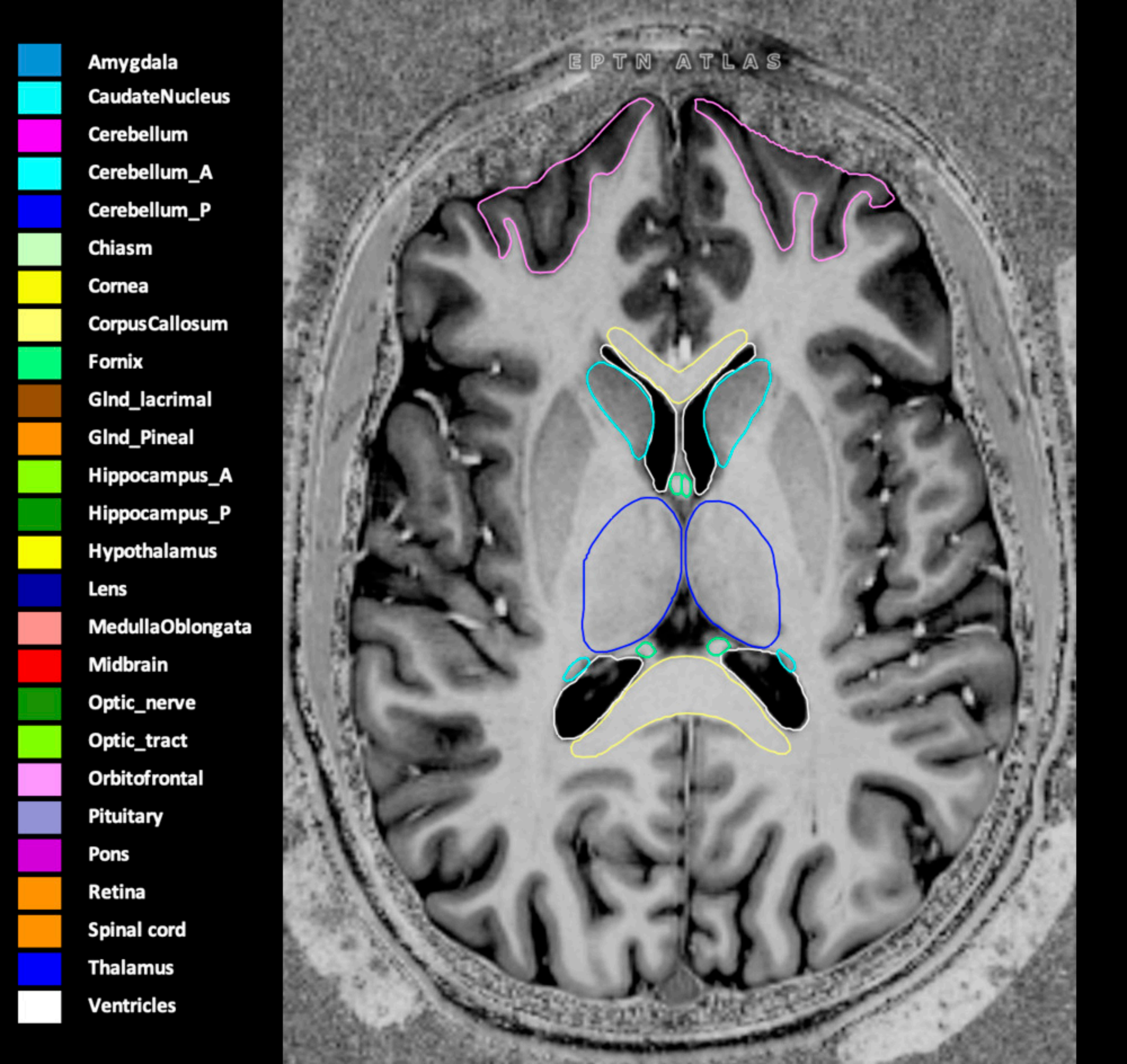

EPTN ATLAS
Amygdala
CaudateNucleus
Cerebellum
Cerebellum_A
Cerebellum_P
Chiasm
Cornea
CorpusCallosum
Fornix
Glnd_lacrimal
Glnd_Pineal
Hippocampus_A
Hippocampus_P
Hypothalamus
Lens
MedullaOblongata
Midbrain
Optic_nerve
Optic_tract
Orbitofrontal
Pituitary
Pons
Retina
Spinal cord
Thalamus
Ventricles

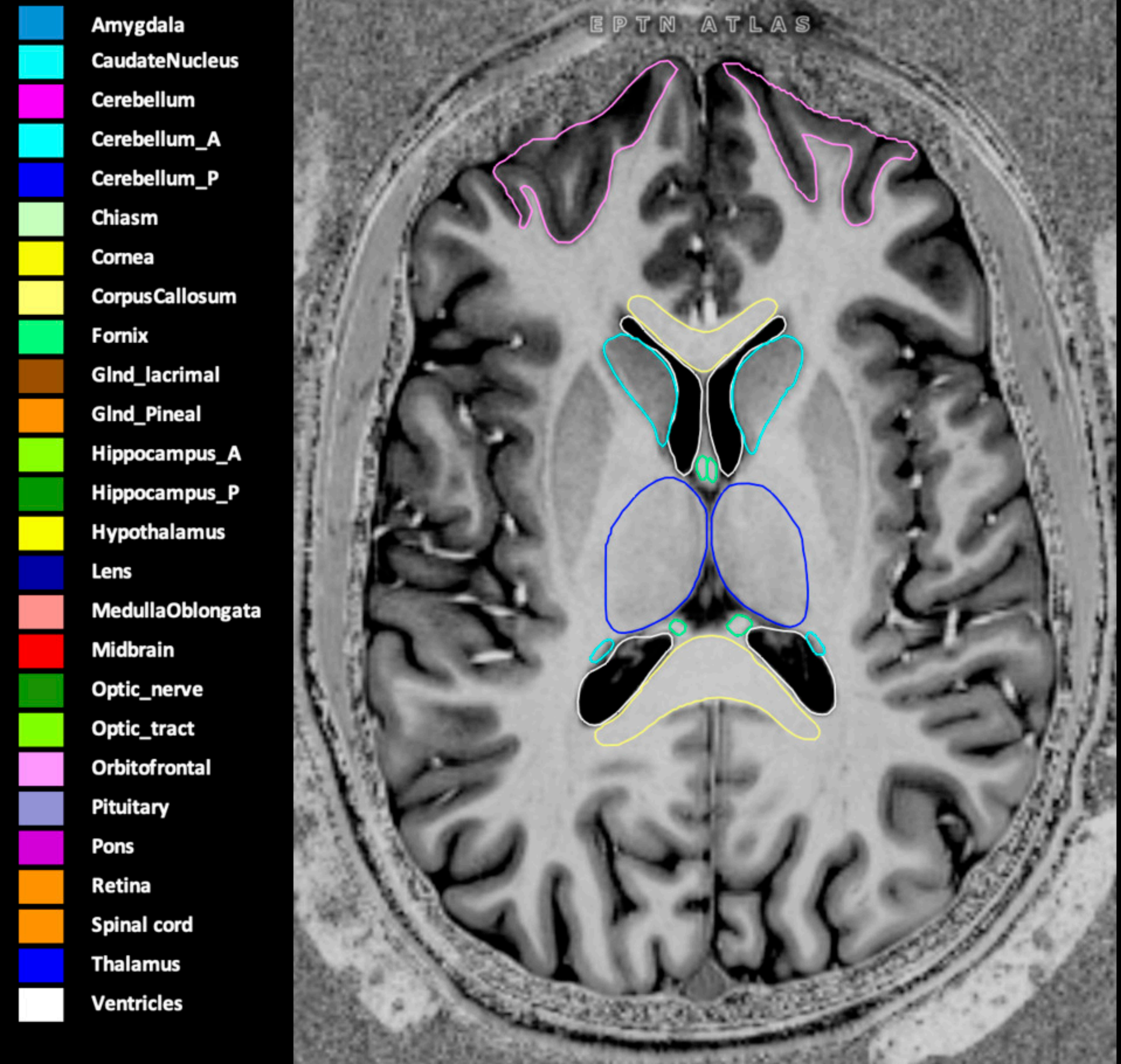

EPTN ATLAS
Amygdala
CaudateNucleus
Cerebellum
Cerebellum_A
Cerebellum_P
Chiasm
Cornea
CorpusCallosum
Fornix
Glnd_lacrimal
Glnd_Pineal
Hippocampus_A
Hippocampus_P
Hypothalamus
Lens
MedullaOblongata
Midbrain
Optic_nerve
Optic_tract
Orbitofrontal
Pituitary
Pons
Retina
Spinal cord
Thalamus
Ventricles

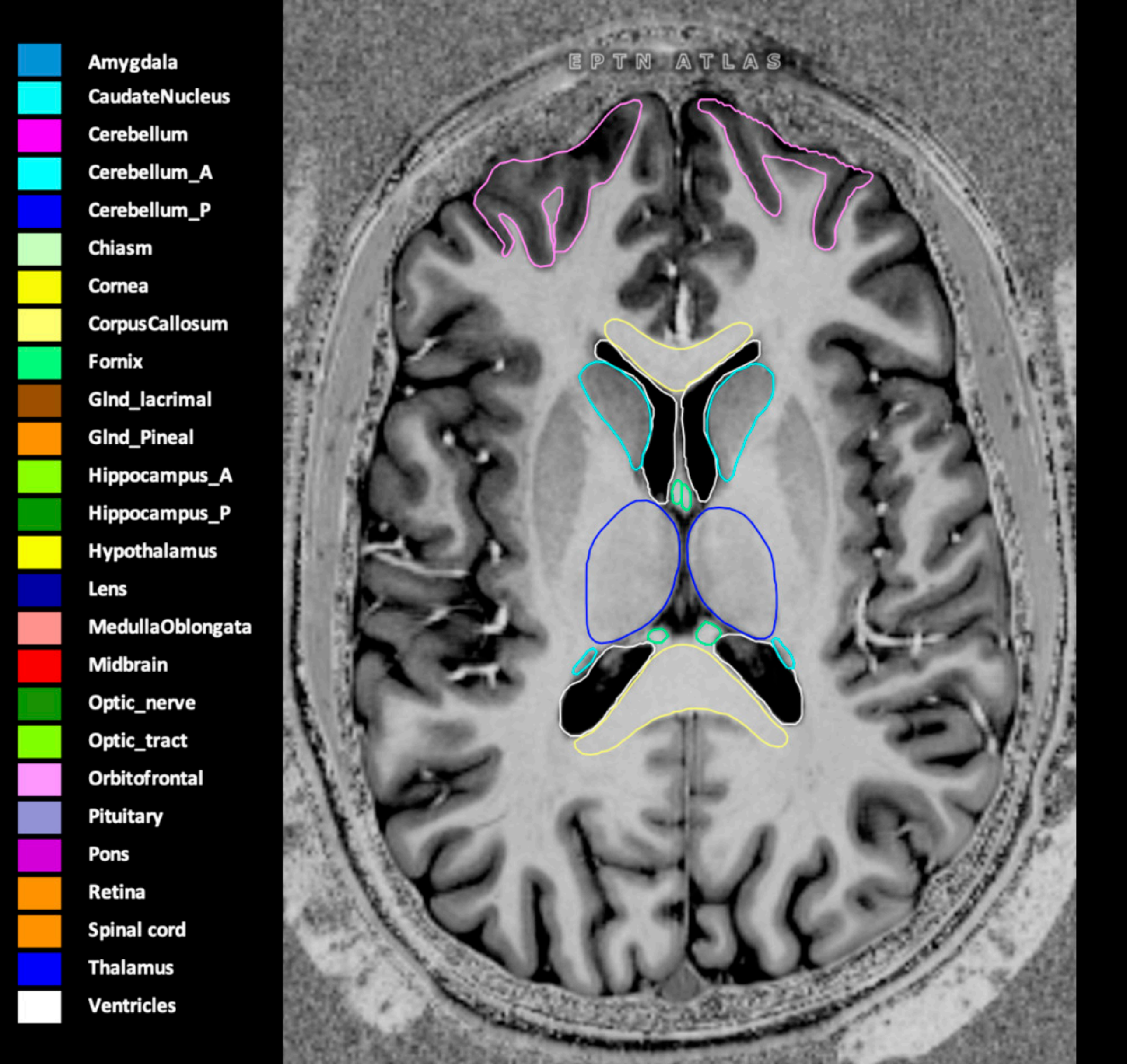

EPTN ATLAS
Amygdala
CaudateNucleus
Cerebellum
Cerebellum_A
Cerebellum_P
Chiasm
Cornea
CorpusCallosum
Fornix
Glnd_lacrimal
Glnd_Pineal
Hippocampus_A
Hippocampus_P
Hypothalamus
Lens
MedullaOblongata
Midbrain
Optic_nerve
Optic_tract
Orbitofrontal
Pituitary
Pons
Retina
Spinal cord
Thalamus
Ventricles

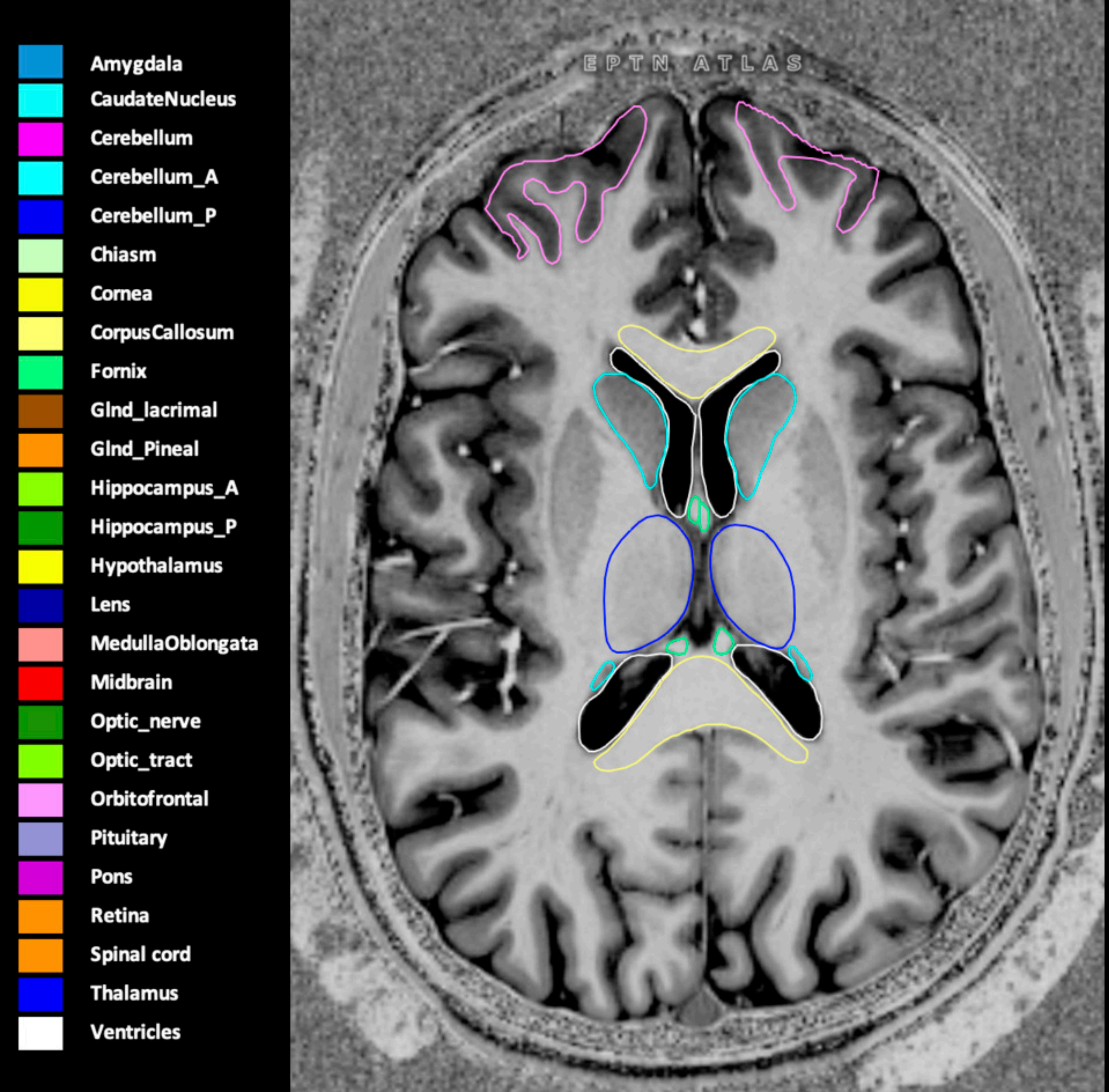

EPTN ATLAS
Amygdala
CaudateNucleus
Cerebellum
Cerebellum_A
Cerebellum_P
Chiasm
Cornea
CorpusCallosum
Fornix
Glnd_lacrimal
Glnd_Pineal
Hippocampus_A
Hippocampus_P
Hypothalamus
Lens
MedullaOblongata
Midbrain
Optic_nerve
Optic_tract
Orbitofrontal
Pituitary
Pons
Retina
Spinal cord
Thalamus
Ventricles

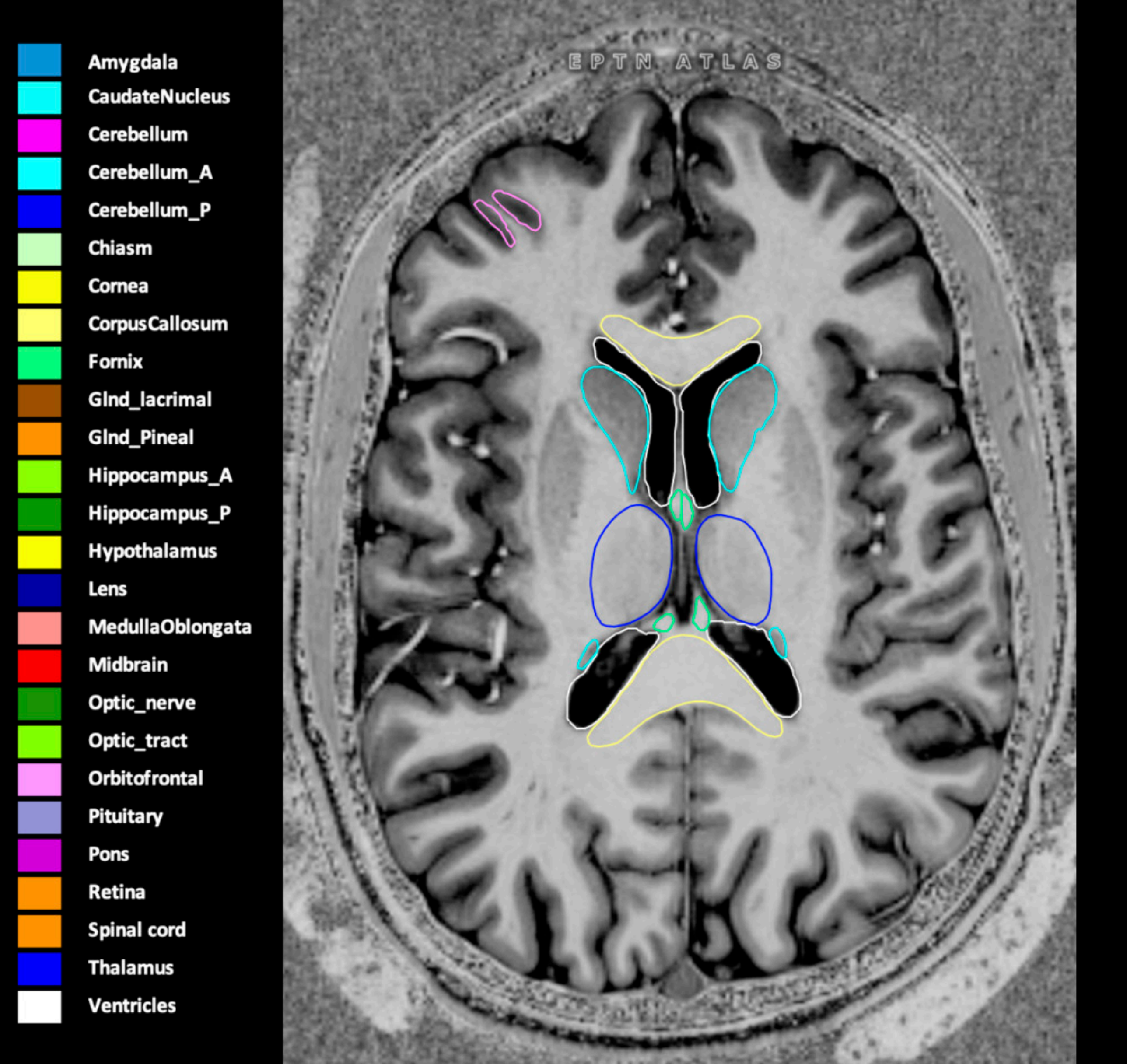

EPTN ATLAS
Amygdala
CaudateNucleus
Cerebellum
Cerebellum_A
Cerebellum_P
Chiasm
Cornea
CorpusCallosum
Fornix
Glnd_lacrimal
Glnd_Pineal
Hippocampus_A
Hippocampus_P
Hypothalamus
Lens
MedullaOblongata
Midbrain
Optic_nerve
Optic_tract
Orbitofrontal
Pituitary
Pons
Retina
Spinal cord
Thalamus
Ventricles

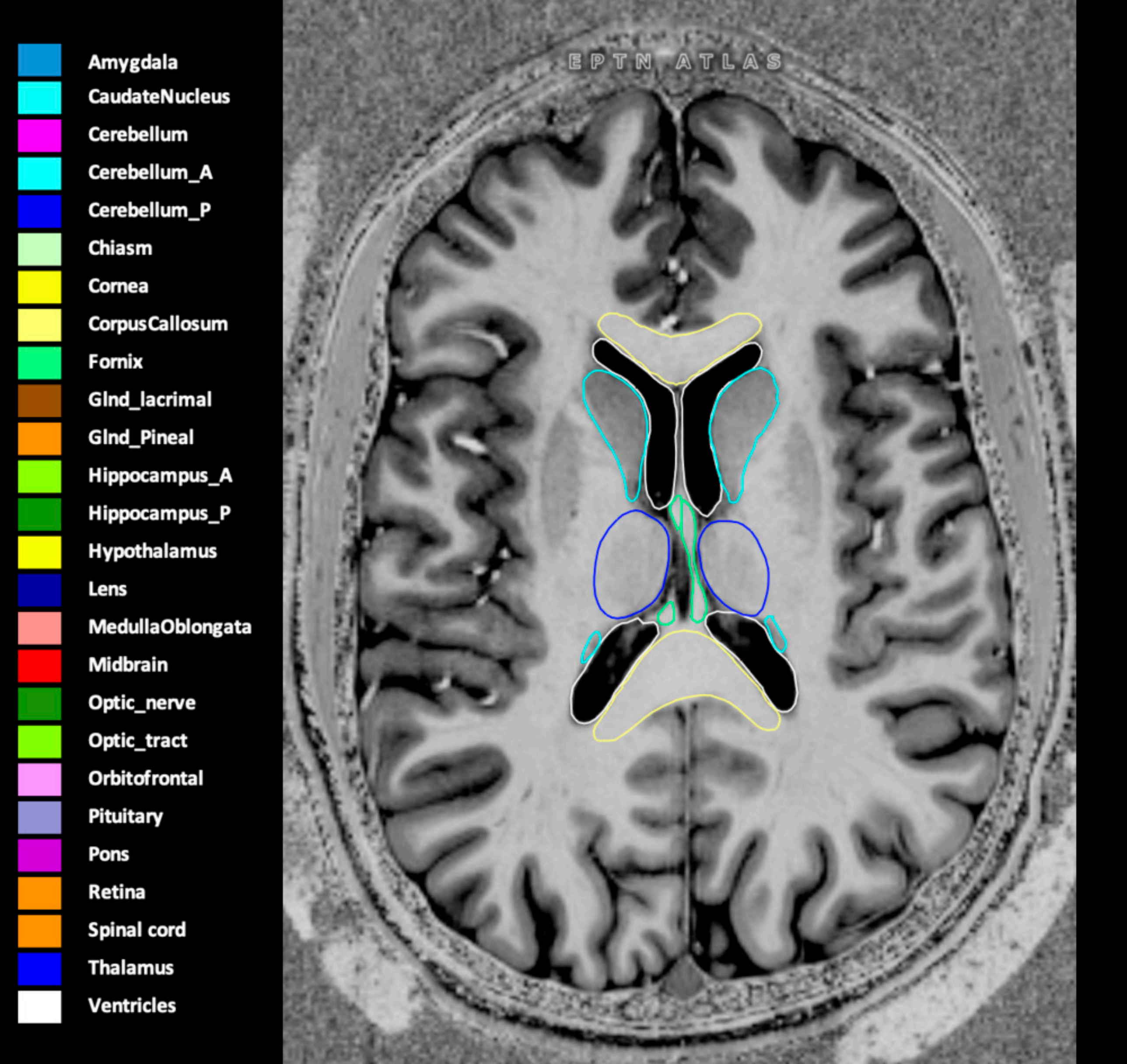

EPTN ATLAS
Amygdala
CaudateNucleus
Cerebellum
Cerebellum_A
Cerebellum_P
Chiasm
Cornea
CorpusCallosum
Fornix
Glnd_lacrimal
Glnd_Pineal
Hippocampus_A
Hippocampus_P
Hypothalamus
Lens
MedullaOblongata
Midbrain
Optic_nerve
Optic_tract
Orbitofrontal
Pituitary
Pons
Retina
Spinal cord
Thalamus
Ventricles

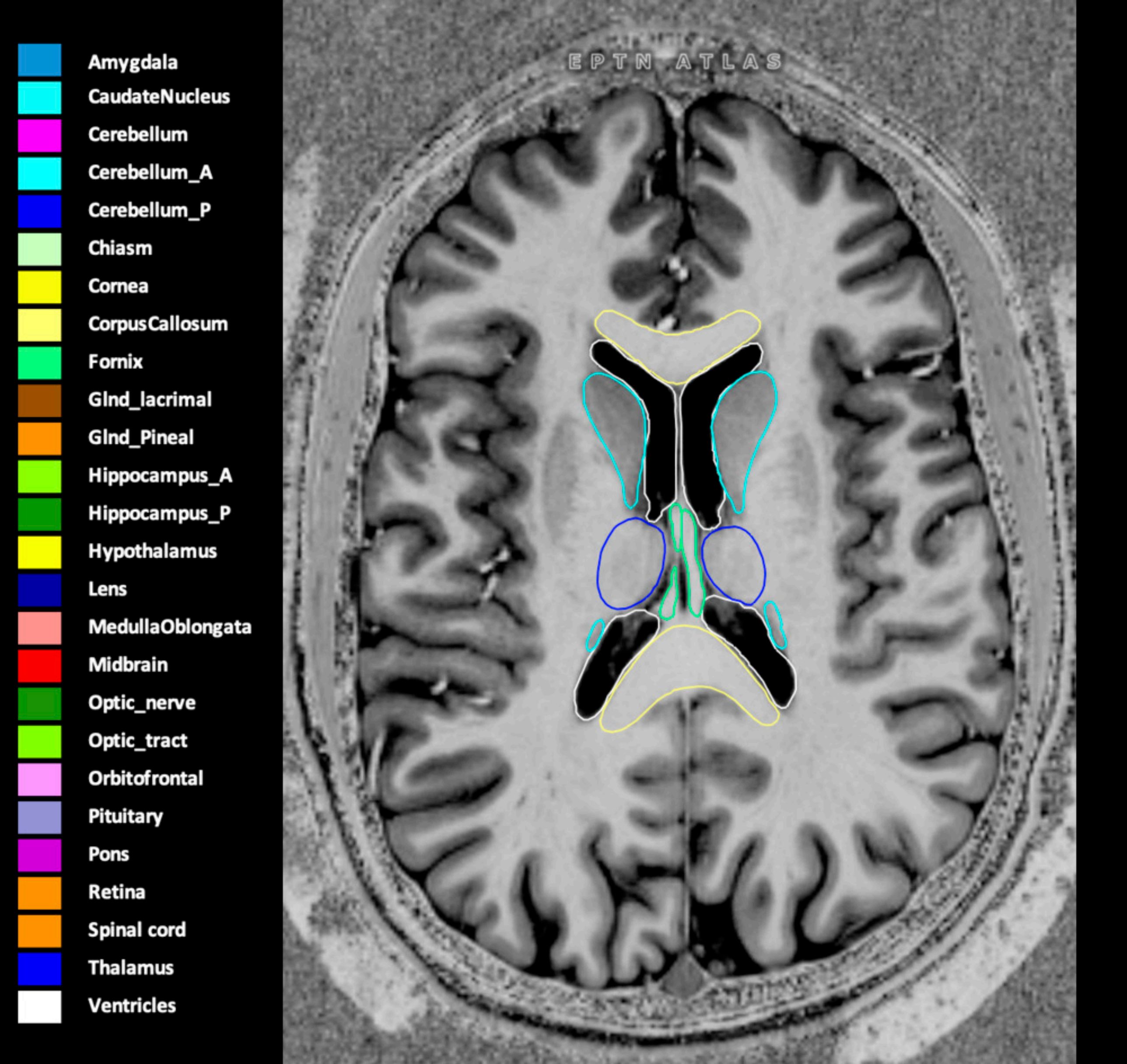

EPTN ATLAS
Amygdala
CaudateNucleus
Cerebellum
Cerebellum_A
Cerebellum_P
Chiasm
Cornea
CorpusCallosum
Fornix
Glnd_lacrimal
Glnd_Pineal
Hippocampus_A
Hippocampus_P
Hypothalamus
Lens
MedullaOblongata
Midbrain
Optic_nerve
Optic_tract
Orbitofrontal
Pituitary
Pons
Retina
Spinal cord
Thalamus
Ventricles

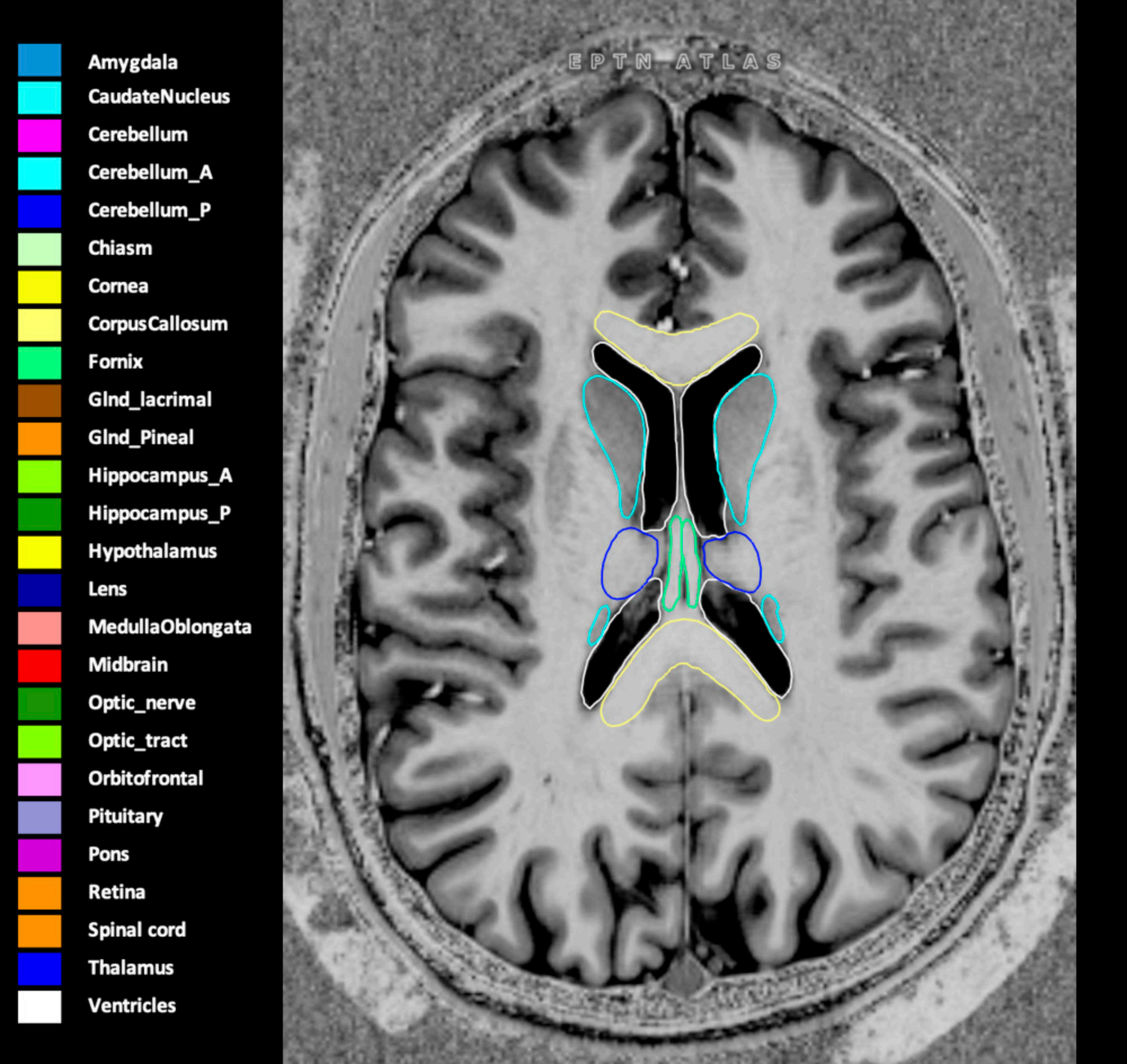

EPTN ATLAS
Amygdala
CaudateNucleus
Cerebellum
Cerebellum_A
Cerebellum_P
Chiasm
Cornea
CorpusCallosum
Fornix
Glnd_lacrimal
Glnd_Pineal
Hippocampus_A
Hippocampus_P
Hypothalamus
Lens
MedullaOblongata
Midbrain
Optic_nerve
Optic_tract
Orbitofrontal
Pituitary
Pons
Retina
Spinal cord
Thalamus
Ventricles

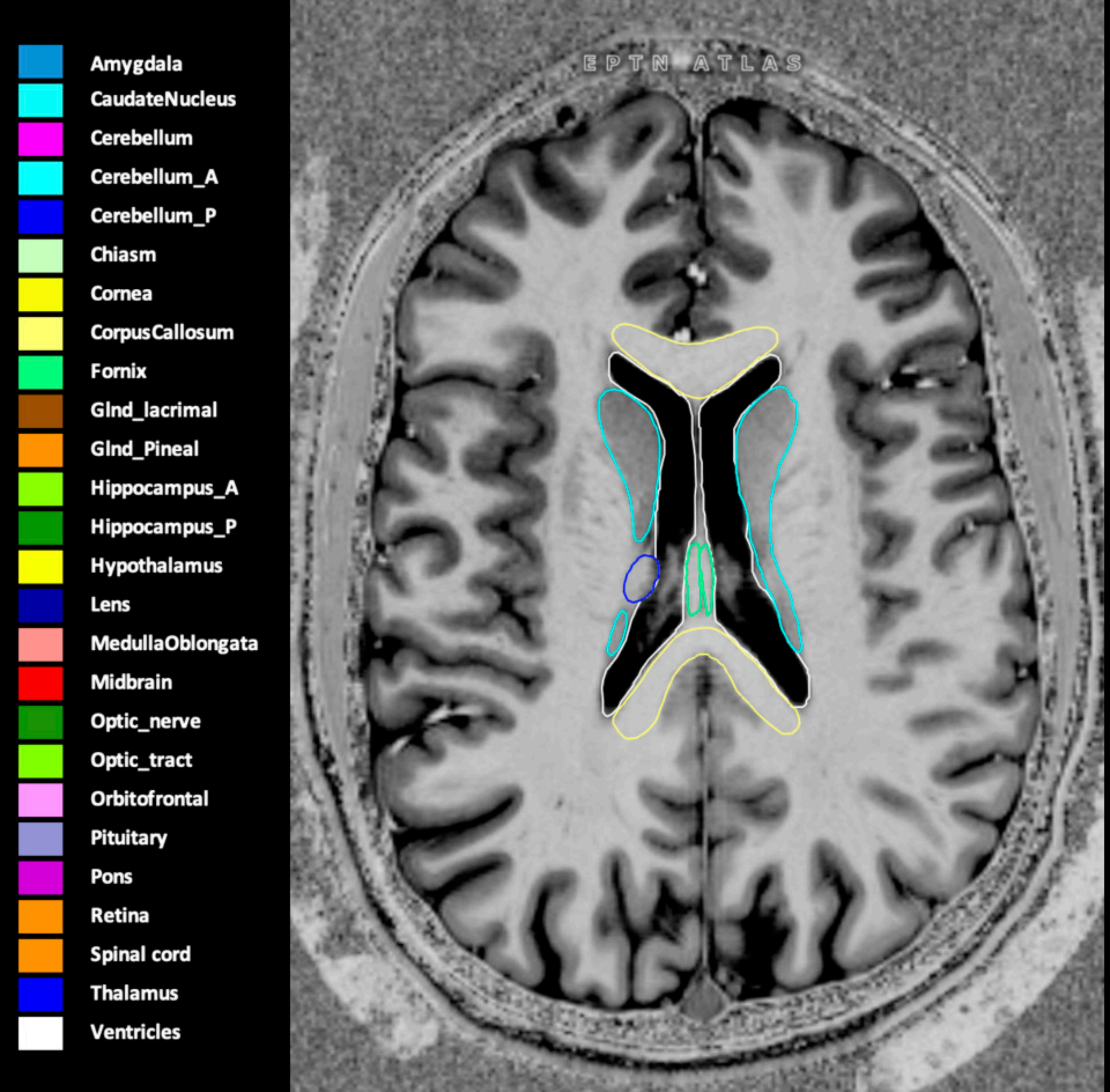

EPTN ATLAS
Amygdala
CaudateNucleus
Cerebellum
Cerebellum_A
Cerebellum_P
Chiasm
Cornea
CorpusCallosum
Fornix
Glnd_lacrimal
Glnd_Pineal
Hippocampus_A
Hippocampus_P
Hypothalamus
Lens
MedullaOblongata
Midbrain
Optic_nerve
Optic_tract
Orbitofrontal
Pituitary
Pons
Retina
Spinal cord
Thalamus
Ventricles

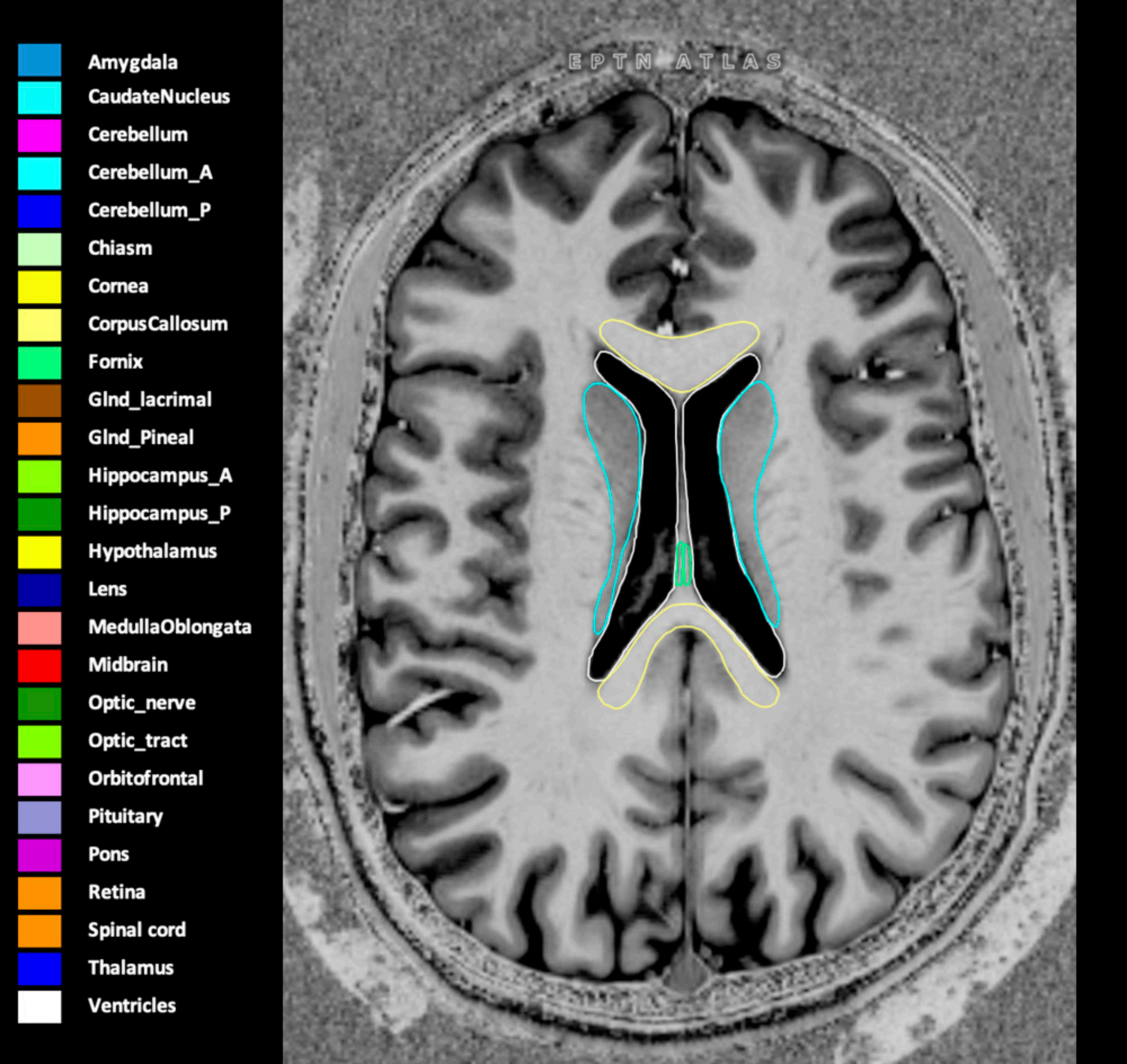

EPTN ATLAS
Amygdala
CaudateNucleus
Cerebellum
Cerebellum_A
Cerebellum_P
Chiasm
Cornea
CorpusCallosum
Fornix
Glnd_lacrimal
Glnd_Pineal
Hippocampus_A
Hippocampus_P
Hypothalamus
Lens
MedullaOblongata
Midbrain
Optic_nerve
Optic_tract
Orbitofrontal
Pituitary
Pons
Retina
Spinal cord
Thalamus
Ventricles

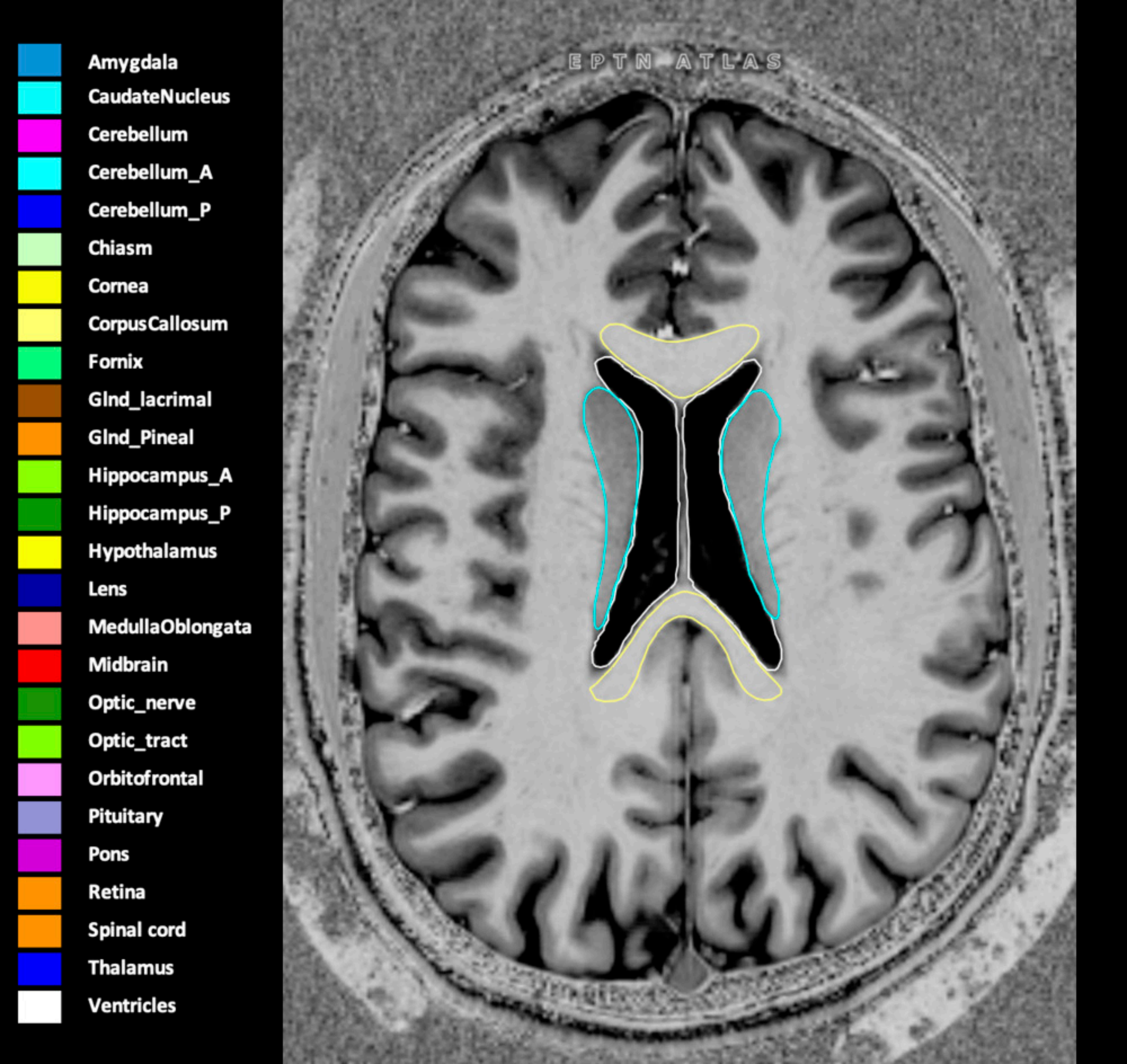

EPTN ATLAS
Amygdala
CaudateNucleus
Cerebellum
Cerebellum_A
Cerebellum_P
Chiasm
Cornea
CorpusCallosum
Fornix
Glnd_lacrimal
Glnd_Pineal
Hippocampus_A
Hippocampus_P
Hypothalamus
Lens
MedullaOblongata
Midbrain
Optic_nerve
Optic_tract
Orbitofrontal
Pituitary
Pons
Retina
Spinal cord
Thalamus
Ventricles

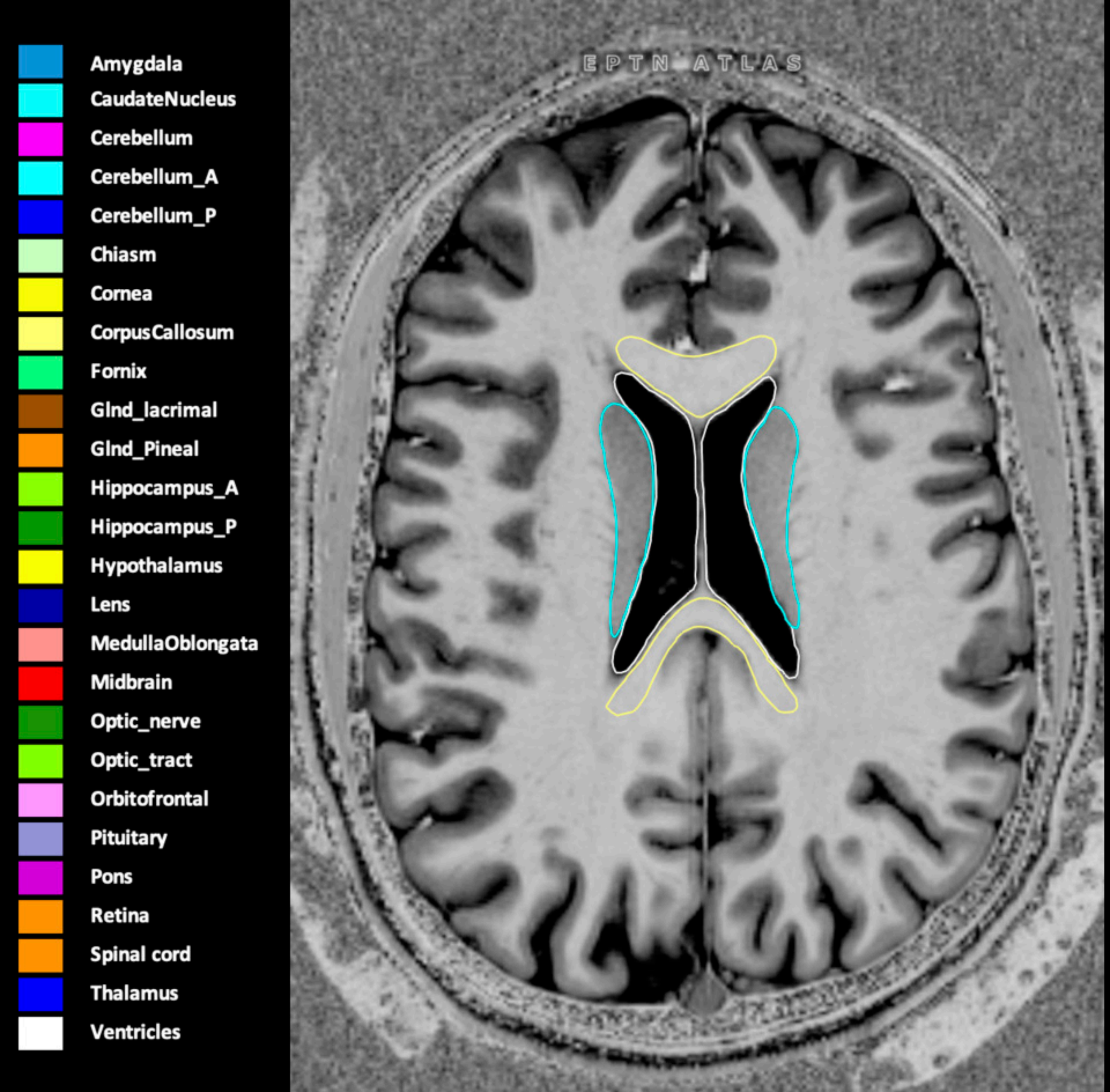

EPTN ATLAS
Amygdala
CaudateNucleus
Cerebellum
Cerebellum_A
Cerebellum_P
Chiasm
Cornea
CorpusCallosum
Fornix
Glnd_lacrimal
Glnd_Pineal
Hippocampus_A
Hippocampus_P
Hypothalamus
Lens
MedullaOblongata
Midbrain
Optic_nerve
Optic_tract
Orbitofrontal
Pituitary
Pons
Retina
Spinal cord
Thalamus
Ventricles

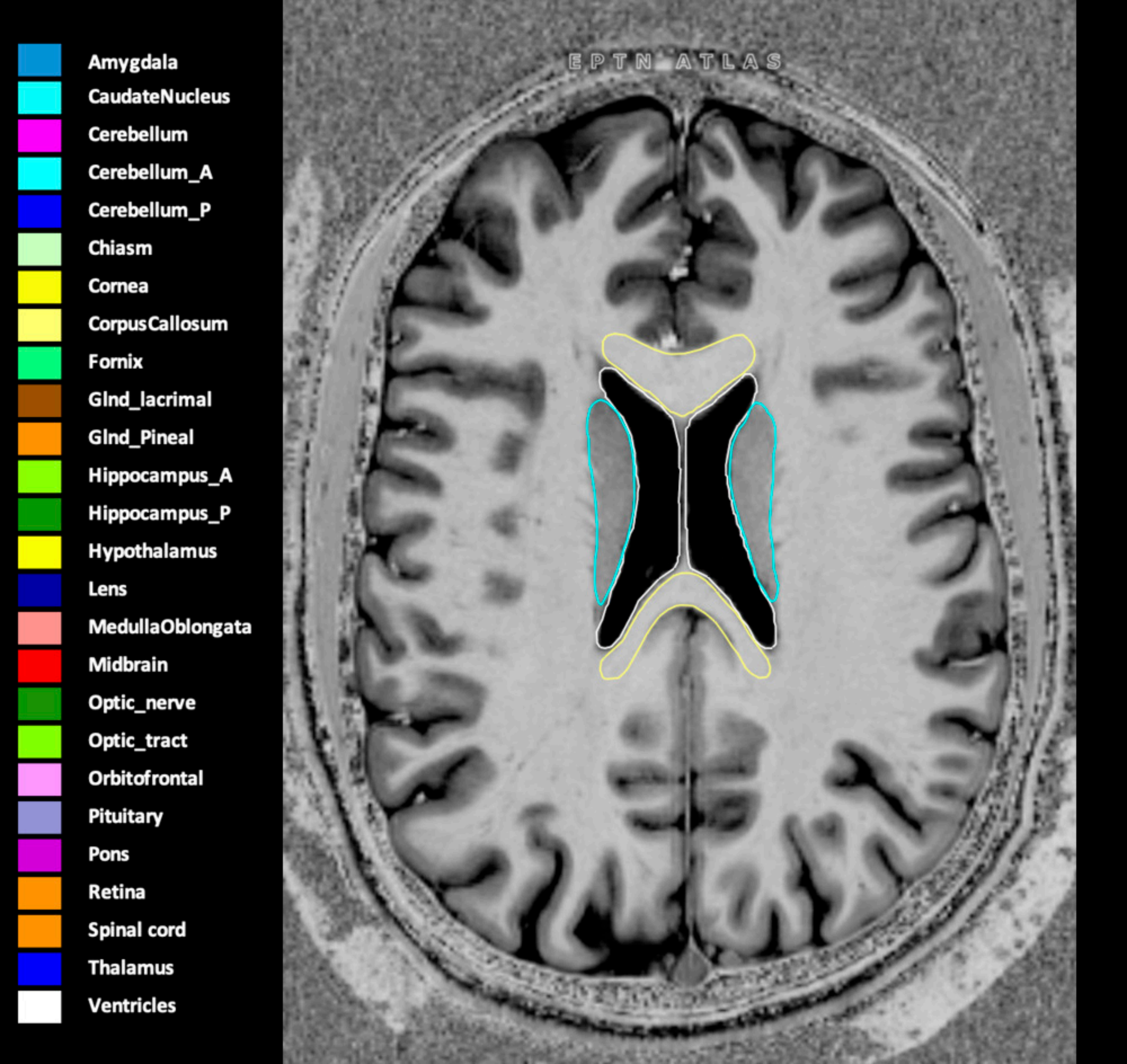

EPTN ATLAS
Amygdala
CaudateNucleus
Cerebellum
Cerebellum_A
Cerebellum_P
Chiasm
Cornea
CorpusCallosum
Fornix
Glnd_lacrimal
Glnd_Pineal
Hippocampus_A
Hippocampus_P
Hypothalamus
Lens
MedullaOblongata
Midbrain
Optic_nerve
Optic_tract
Orbitofrontal
Pituitary
Pons
Retina
Spinal cord
Thalamus
Ventricles

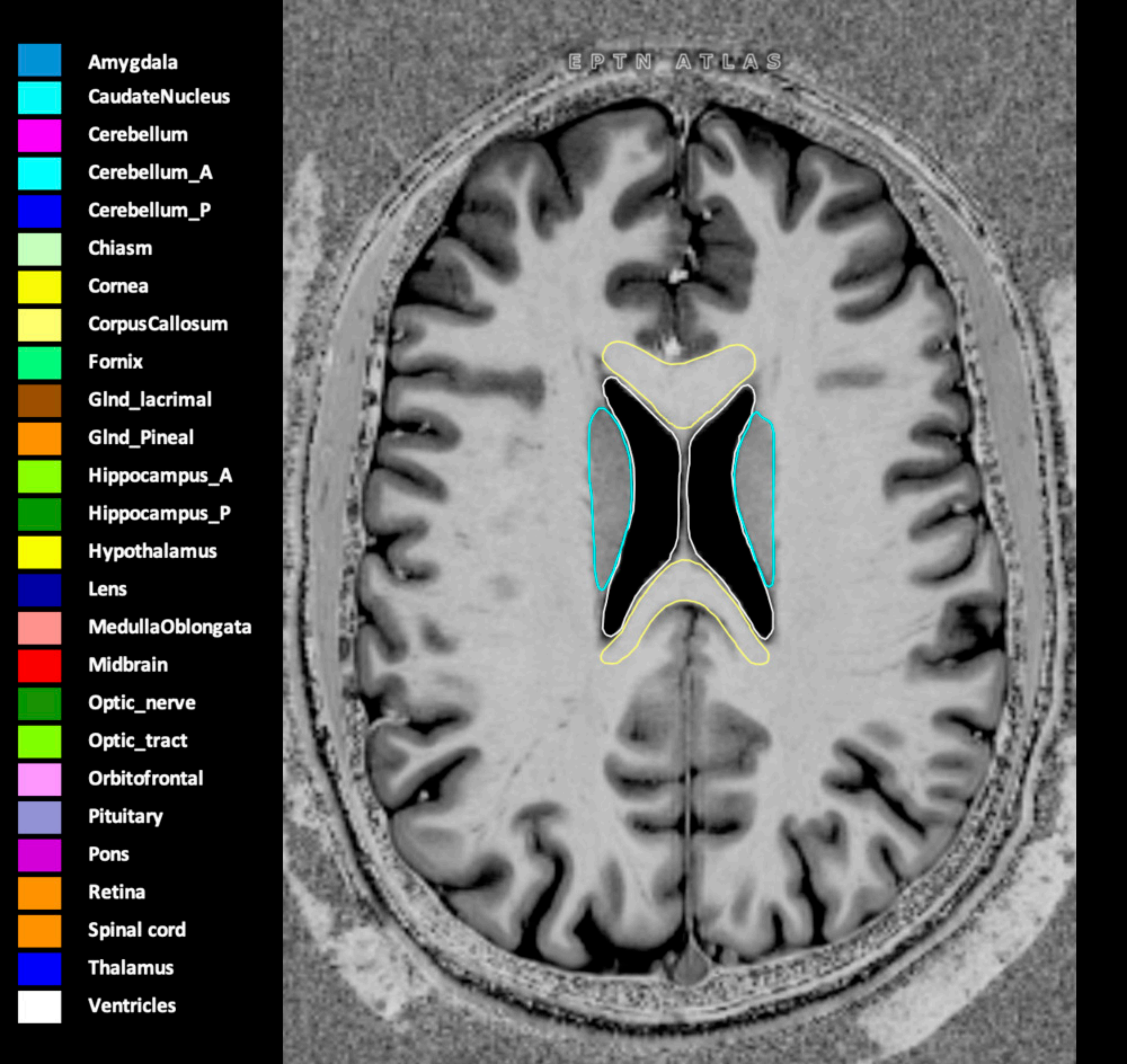

EPTN ATLAS
Amygdala
CaudateNucleus
Cerebellum
Cerebellum_A
Cerebellum_P
Chiasm
Cornea
CorpusCallosum
Fornix
Glnd_lacrimal
Glnd_Pineal
Hippocampus_A
Hippocampus_P
Hypothalamus
Lens
MedullaOblongata
Midbrain
Optic_nerve
Optic_tract
Orbitofrontal
Pituitary
Pons
Retina
Spinal cord
Thalamus
Ventricles

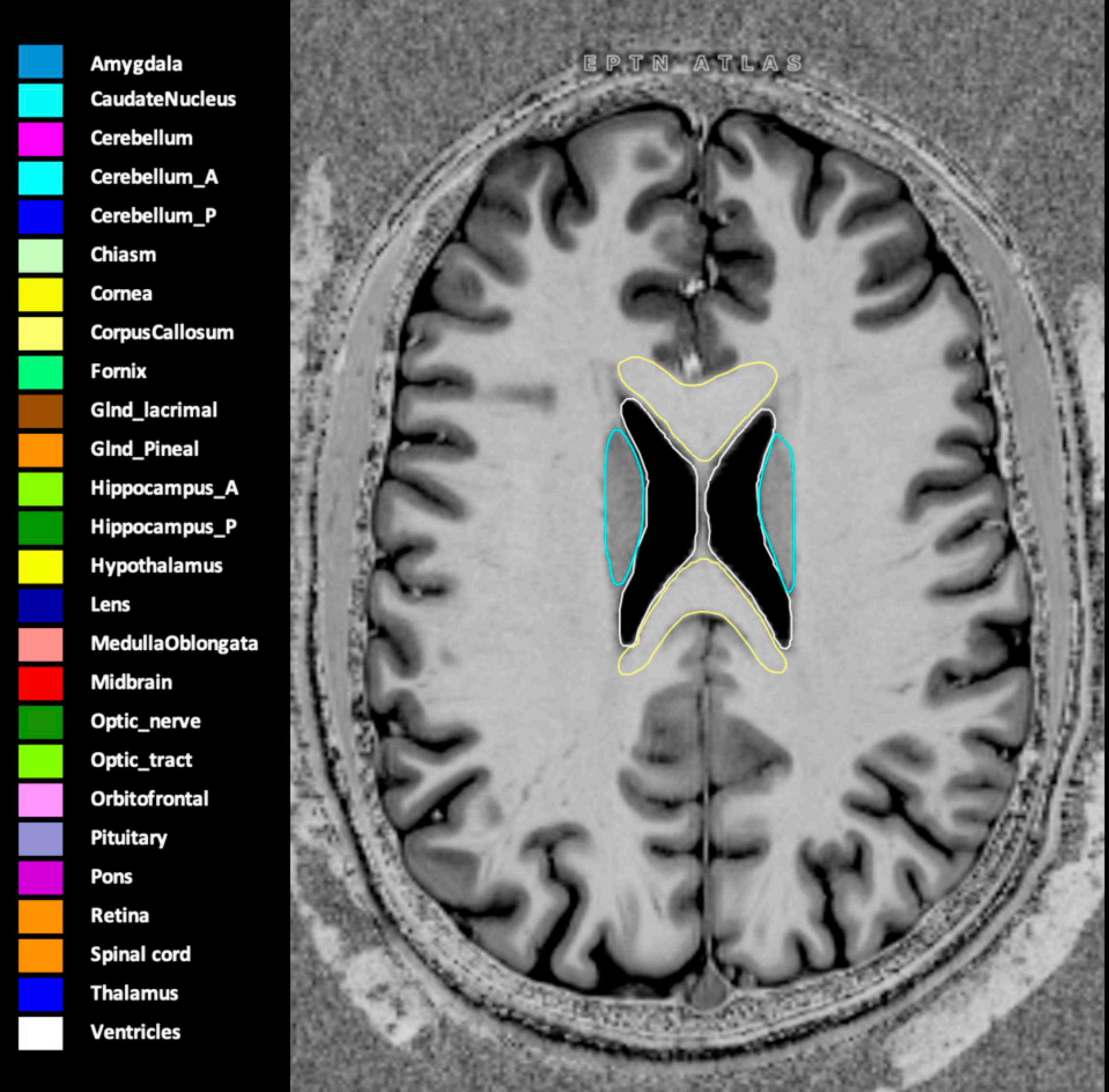

EPTN ATLAS
Amygdala
CaudateNucleus
Cerebellum
Cerebellum_A
Cerebellum_P
Chiasm
Cornea
CorpusCallosum
Fornix
Glnd_lacrimal
Glnd_Pineal
Hippocampus_A
Hippocampus_P
Hypothalamus
Lens
MedullaOblongata
Midbrain
Optic_nerve
Optic_tract
Orbitofrontal
Pituitary
Pons
Retina
Spinal cord
Thalamus
Ventricles

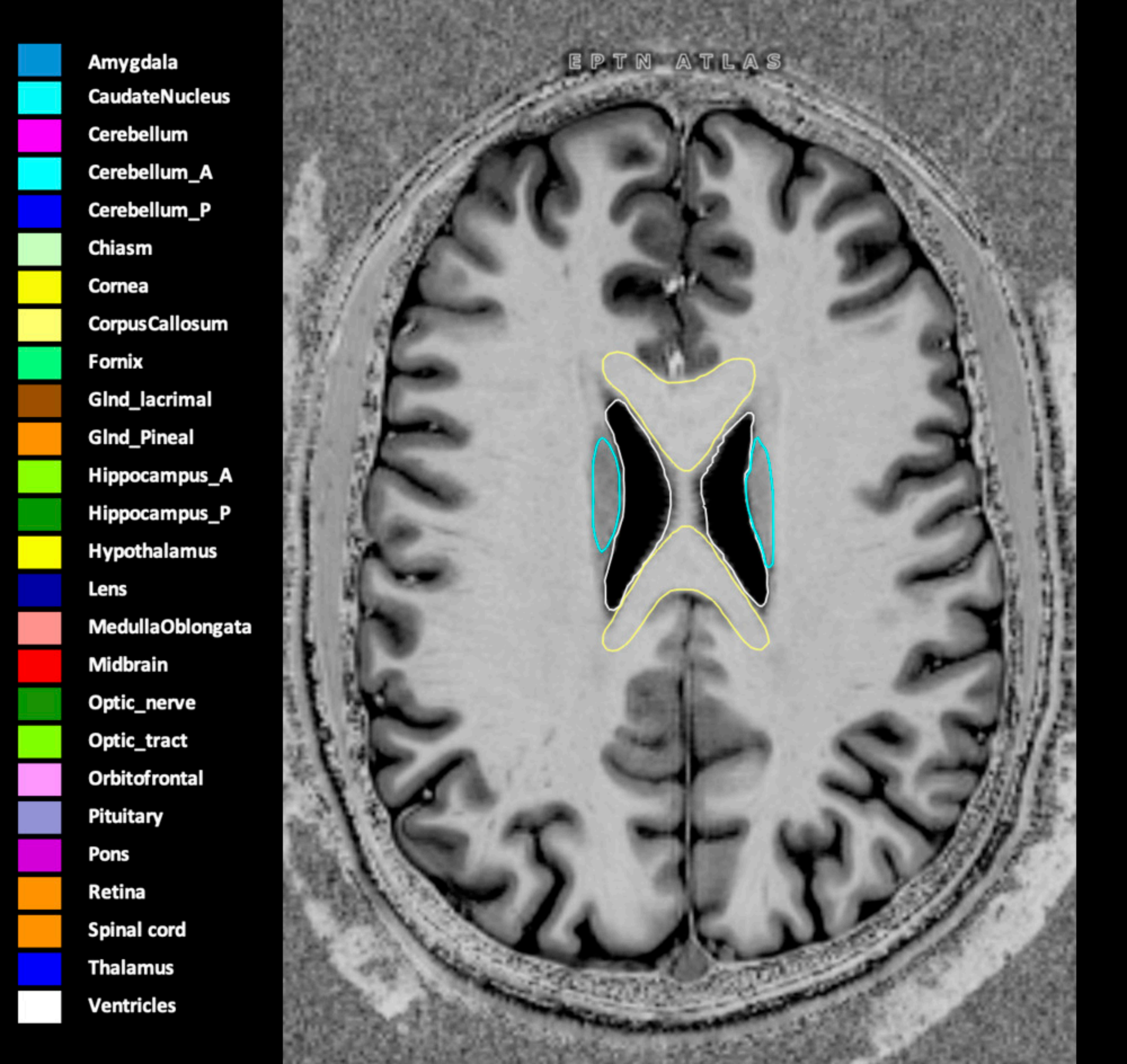

EPTN ATLAS
Amygdala
CaudateNucleus
Cerebellum
Cerebellum_A
Cerebellum_P
Chiasm
Cornea
CorpusCallosum
Fornix
Glnd_lacrimal
Glnd_Pineal
Hippocampus_A
Hippocampus_P
Hypothalamus
Lens
MedullaOblongata
Midbrain
Optic_nerve
Optic_tract
Orbitofrontal
Pituitary
Pons
Retina
Spinal cord
Thalamus
Ventricles

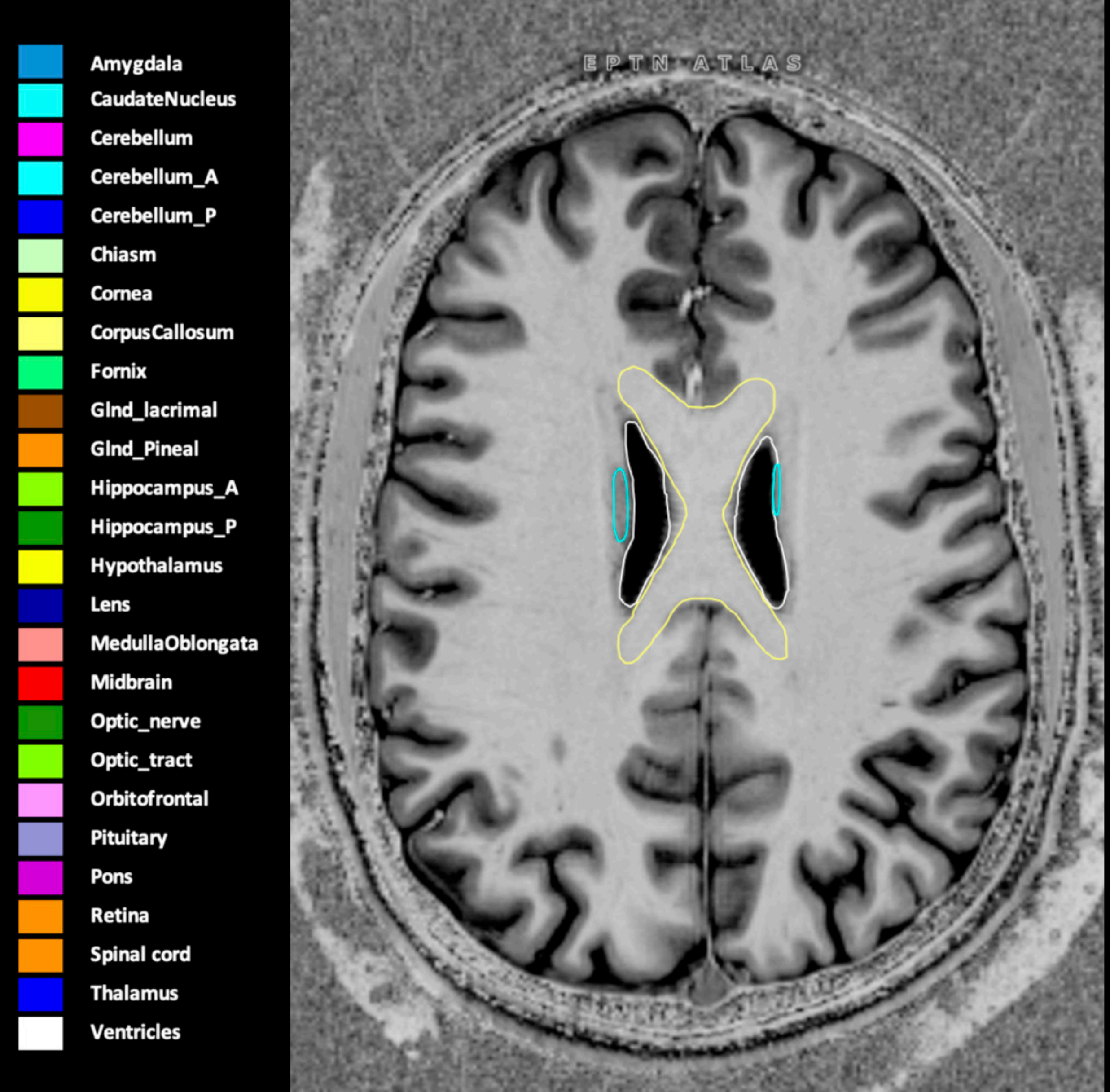

EPTN ATLAS
Amygdala
CaudateNucleus
Cerebellum
Cerebellum_A
Cerebellum_P
Chiasm
Cornea
CorpusCallosum
Fornix
Glnd_lacrimal
Glnd_Pineal
Hippocampus_A
Hippocampus_P
Hypothalamus
Lens
MedullaOblongata
Midbrain
Optic_nerve
Optic_tract
Orbitofrontal
Pituitary
Pons
Retina
Spinal cord
Thalamus
Ventricles

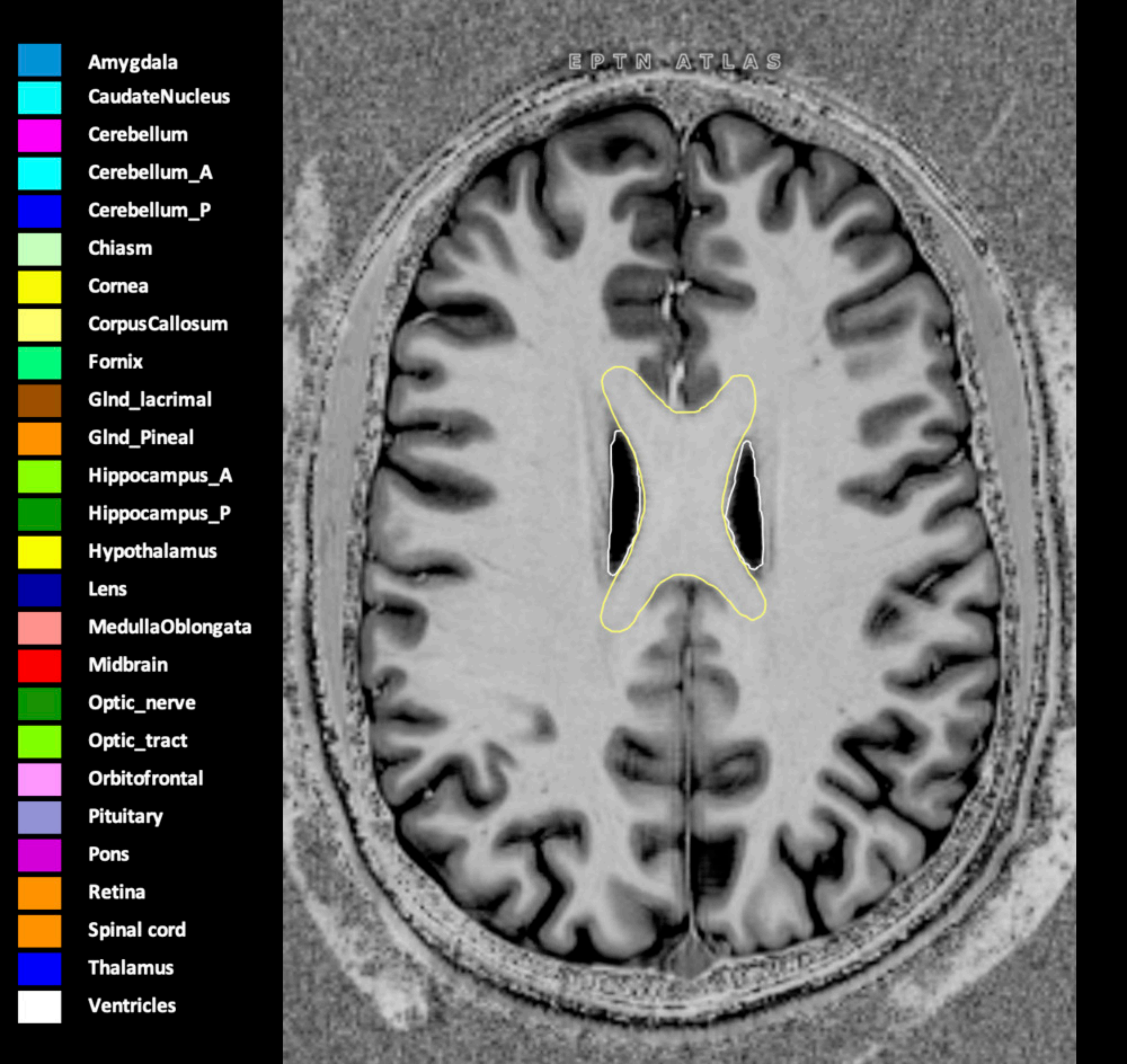

EPTN ATLAS
Amygdala
CaudateNucleus
Cerebellum
Cerebellum_A
Cerebellum_P
Chiasm
Cornea
CorpusCallosum
Fornix
Glnd_lacrimal
Glnd_Pineal
Hippocampus_A
Hippocampus_P
Hypothalamus
Lens
MedullaOblongata
Midbrain
Optic_nerve
Optic_tract
Orbitofrontal
Pituitary
Pons
Retina
Spinal cord
Thalamus
Ventricles

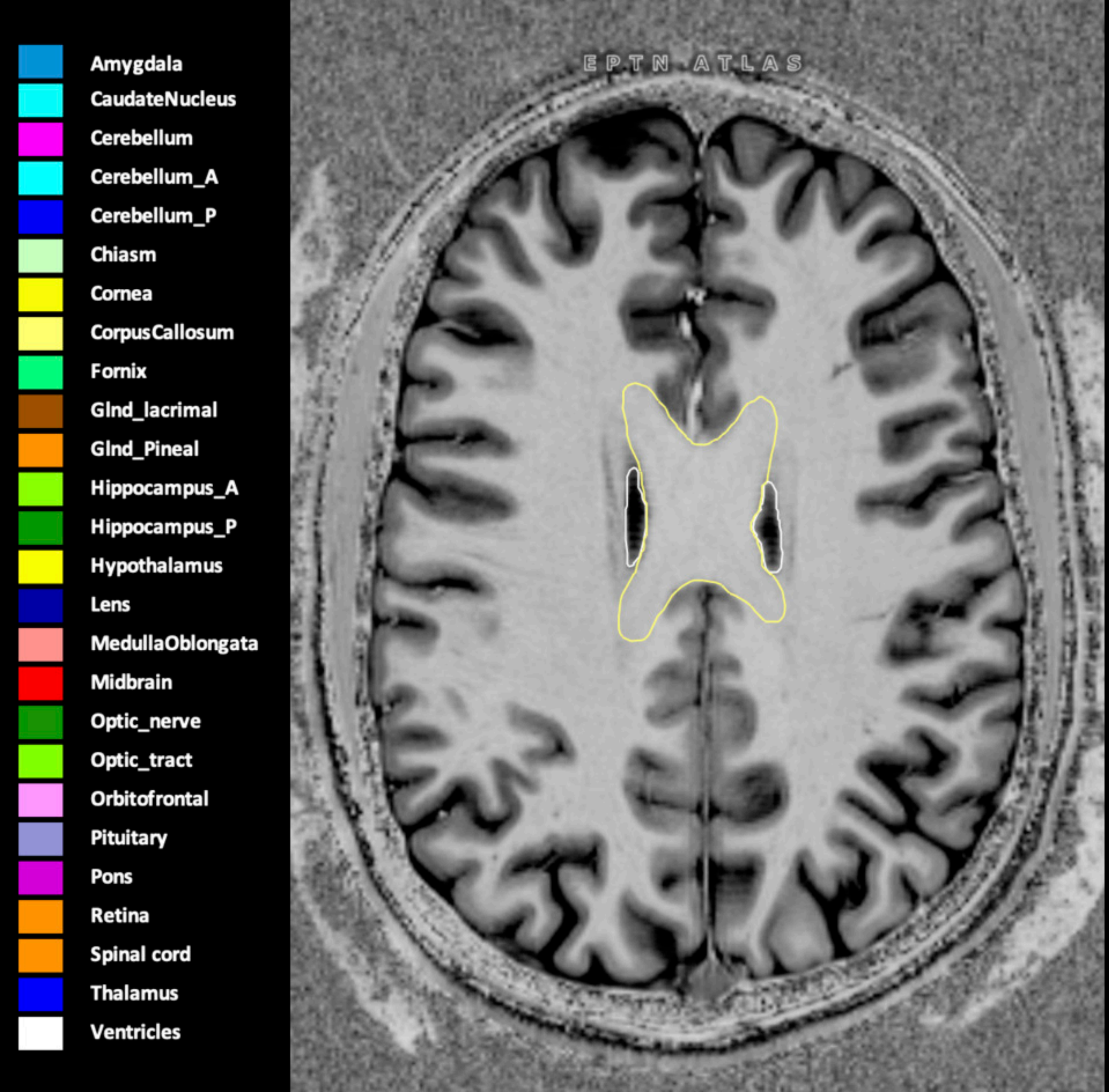

EPTN ATLAS
Amygdala
CaudateNucleus
Cerebellum
Cerebellum_A
Cerebellum_P
Chiasm
Cornea
CorpusCallosum
Fornix
Glnd_lacrimal
Glnd_Pineal
Hippocampus_A
Hippocampus_P
Hypothalamus
Lens
MedullaOblongata
Midbrain
Optic_nerve
Optic_tract
Orbitofrontal
Pituitary
Pons
Retina
Spinal cord
Thalamus
Ventricles

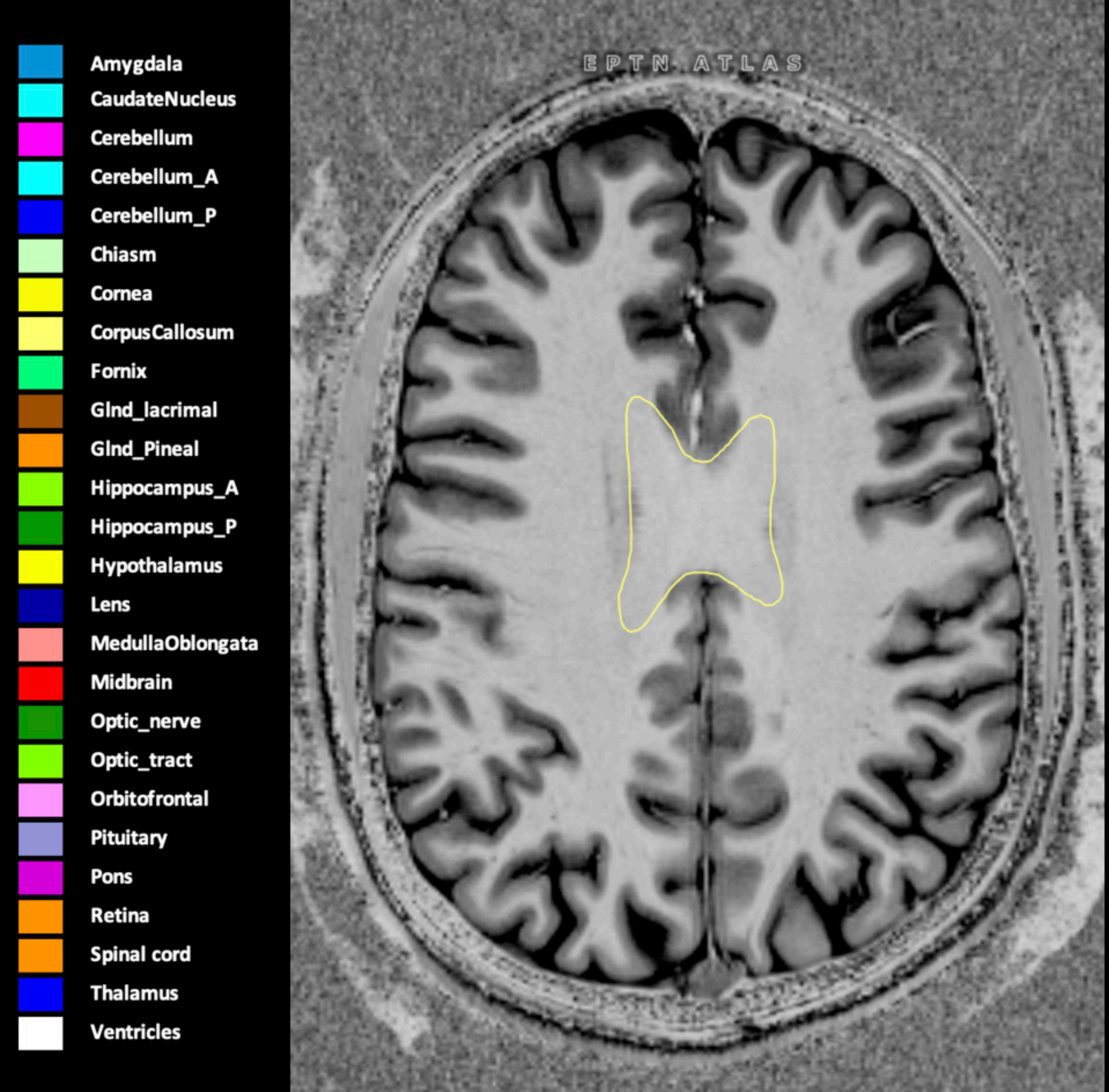

EPTN ATLAS
Amygdala
CaudateNucleus
Cerebellum
Cerebellum_A
Cerebellum_P
Chiasm
Cornea
CorpusCallosum
Fornix
Glnd_lacrimal
Glnd_Pineal
Hippocampus_A
Hippocampus_P
Hypothalamus
Lens
MedullaOblongata
Midbrain
Optic_nerve
Optic_tract
Orbitofrontal
Pituitary
Pons
Retina
Spinal cord
Thalamus
Ventricles

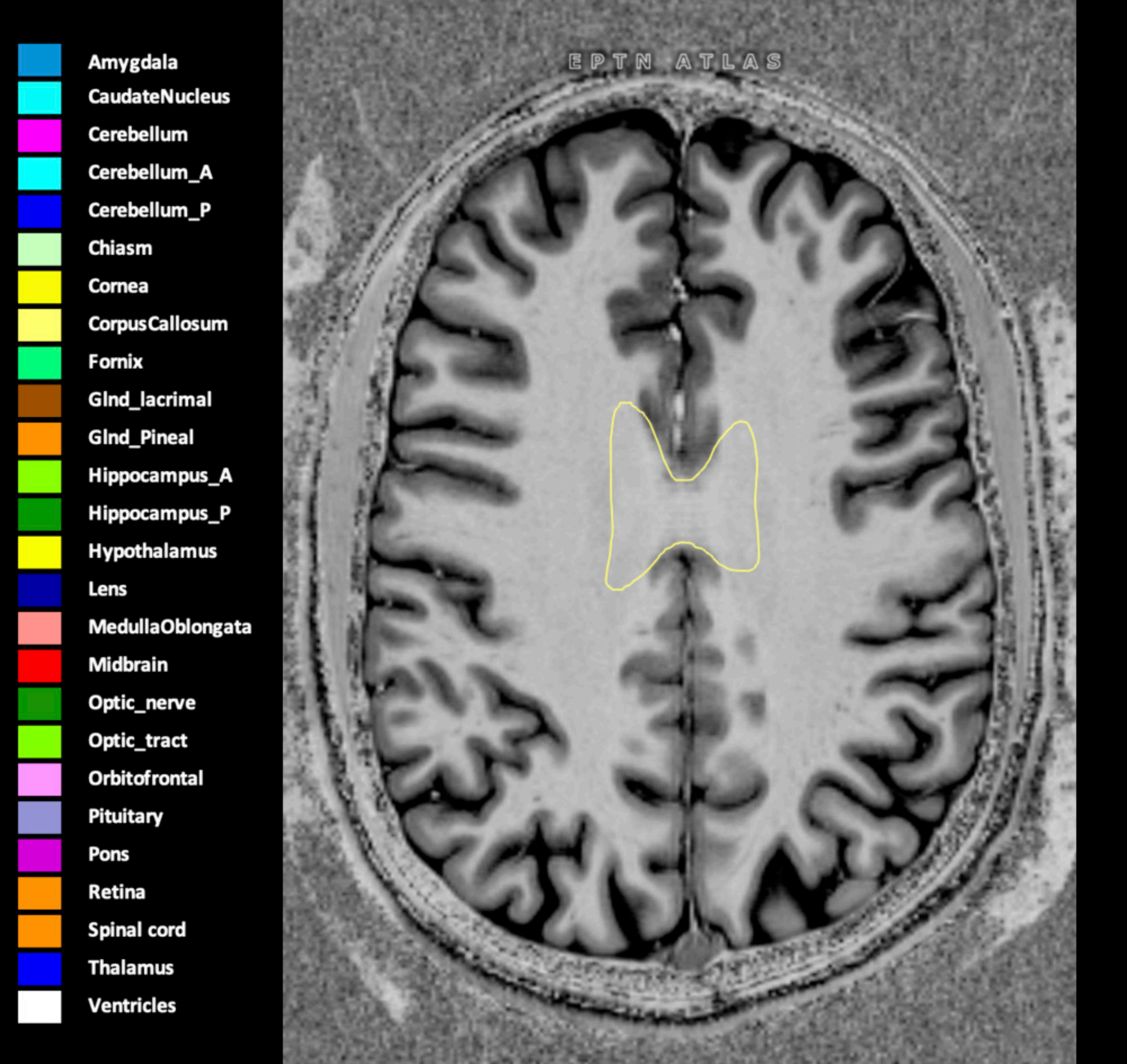

EPTN ATLAS
Amygdala
CaudateNucleus
Cerebellum
Cerebellum_A
Cerebellum_P
Chiasm
Cornea
CorpusCallosum
Fornix
Glnd_lacrimal
Glnd_Pineal
Hippocampus_A
Hippocampus_P
Hypothalamus
Lens
MedullaOblongata
Midbrain
Optic_nerve
Optic_tract
Orbitofrontal
Pituitary
Pons
Retina
Spinal cord
Thalamus
Ventricles

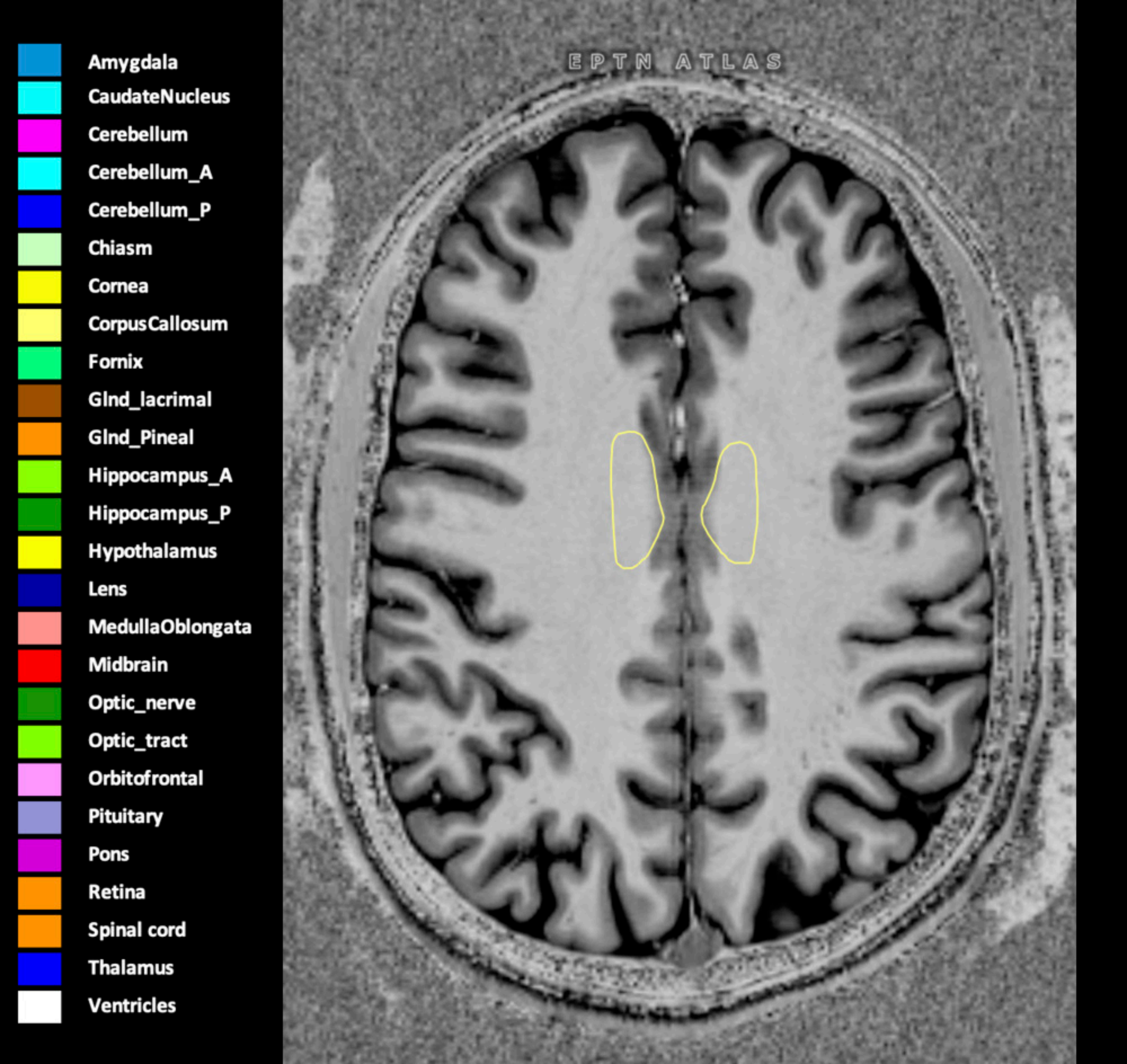

EPTN ATLAS
Amygdala
CaudateNucleus
Cerebellum
Cerebellum_A
Cerebellum_P
Chiasm
Cornea
CorpusCallosum
Fornix
Glnd_lacrimal
Glnd_Pineal
Hippocampus_A
Hippocampus_P
Hypothalamus
Lens
MedullaOblongata
Midbrain
Optic_nerve
Optic_tract
Orbitofrontal
Pituitary
Pons
Retina
Spinal cord
Thalamus
Ventricles

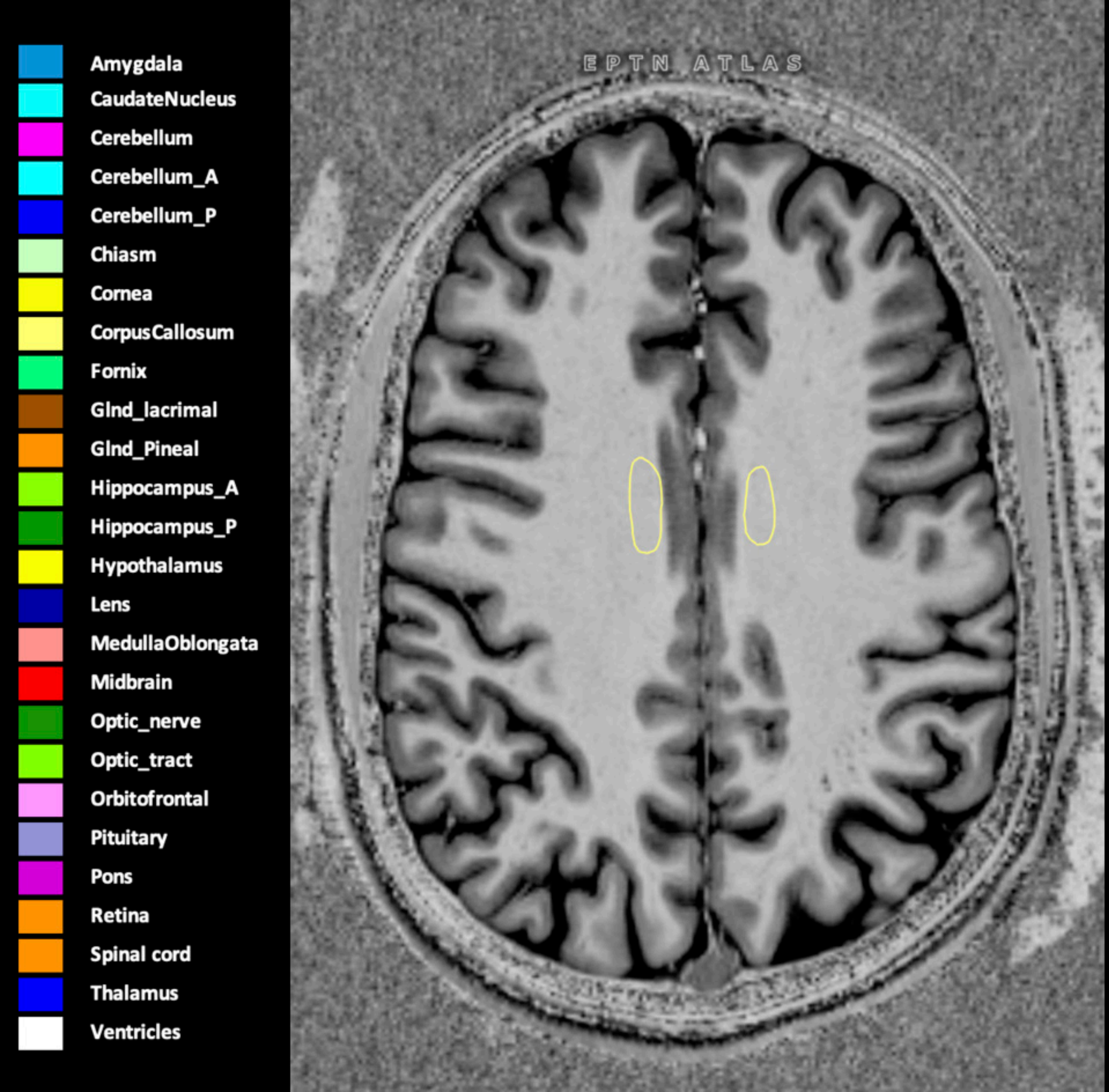

EPTN ATLAS
Amygdala
CaudateNucleus
Cerebellum
Cerebellum_A
Cerebellum_P
Chiasm
Cornea
CorpusCallosum
Fornix
Glnd_lacrimal
Glnd_Pineal
Hippocampus_A
Hippocampus_P
Hypothalamus
Lens
MedullaOblongata
Midbrain
Optic_nerve
Optic_tract
Orbitofrontal
Pituitary
Pons
Retina
Spinal cord
Thalamus
Ventricles

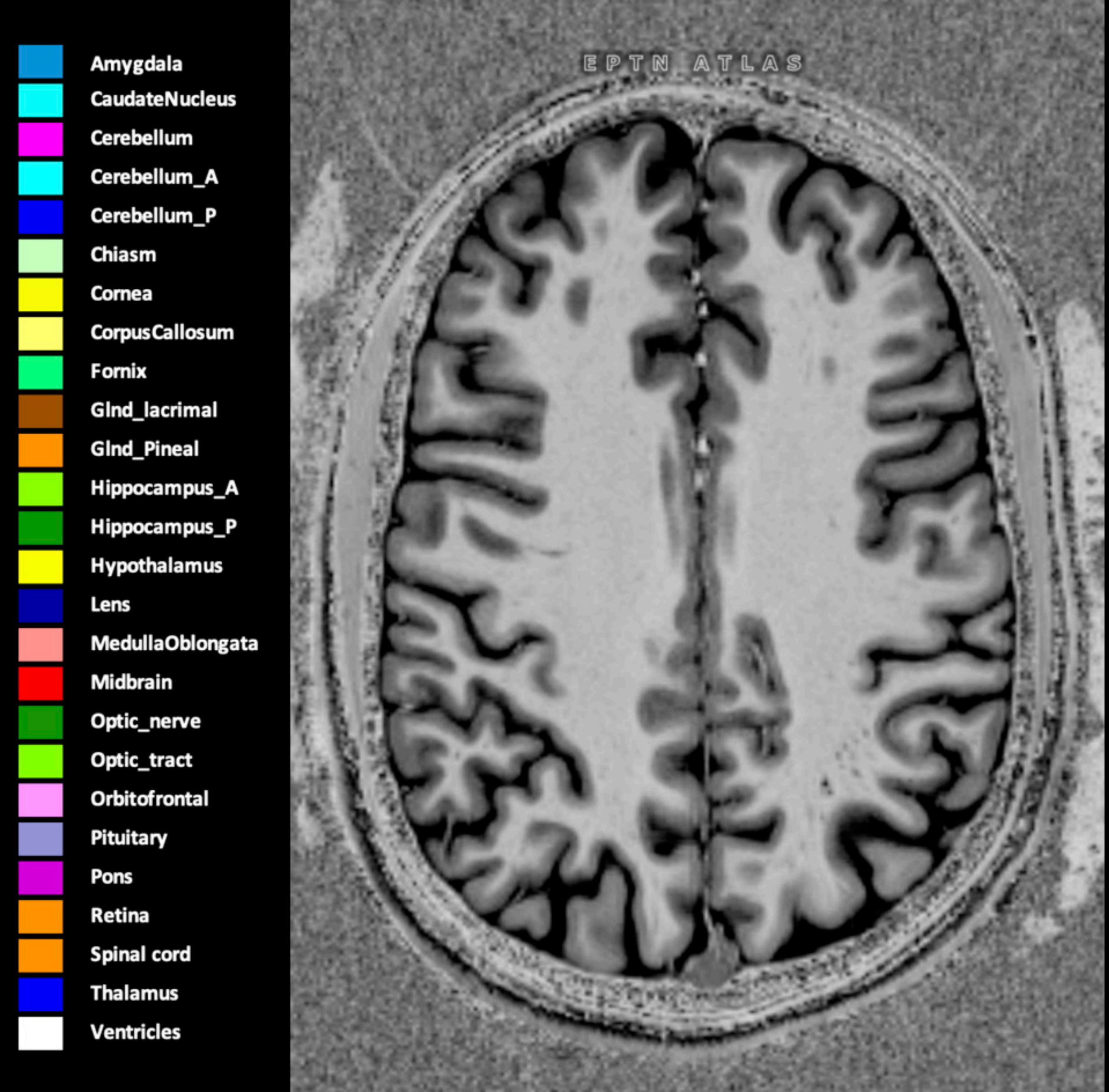

EPTN ATLAS
Amygdala
CaudateNucleus
Cerebellum
Cerebellum_A
Cerebellum_P
Chiasm
Cornea
CorpusCallosum
Fornix
Glnd_lacrimal
Glnd_Pineal
Hippocampus_A
Hippocampus_P
Hypothalamus
Lens
MedullaOblongata
Midbrain
Optic_nerve
Optic_tract
Orbitofrontal
Pituitary
Pons
Retina
Spinal cord
Thalamus
Ventricles

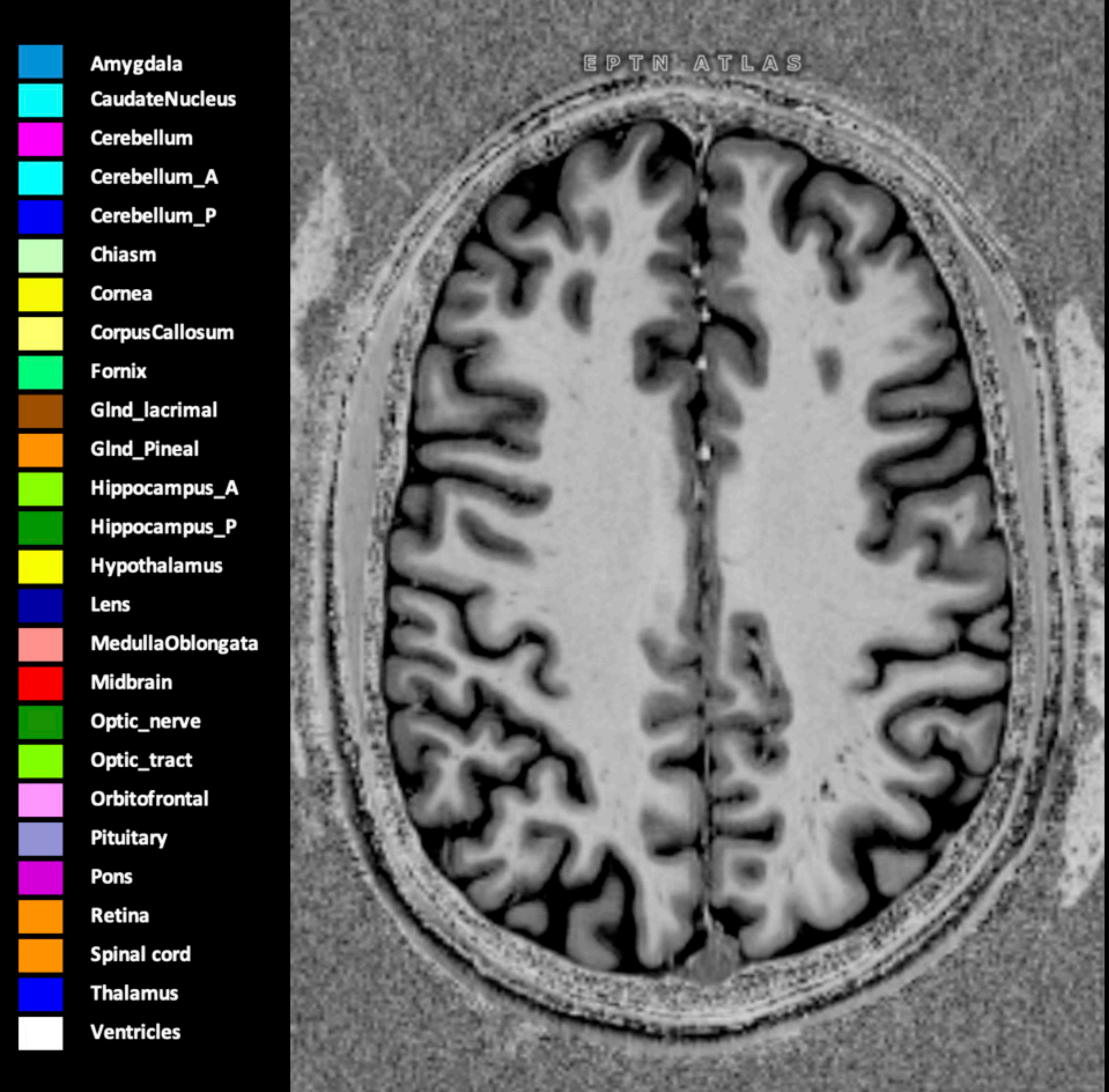

EPTN ATLAS
Amygdala
CaudateNucleus
Cerebellum
Cerebellum_A
Cerebellum_P
Chiasm
Cornea
CorpusCallosum
Fornix
Glnd_lacrimal
Glnd_Pineal
Hippocampus_A
Hippocampus_P
Hypothalamus
Lens
MedullaOblongata
Midbrain
Optic_nerve
Optic_tract
Orbitofrontal
Pituitary
Pons
Retina
Spinal cord
Thalamus
Ventricles

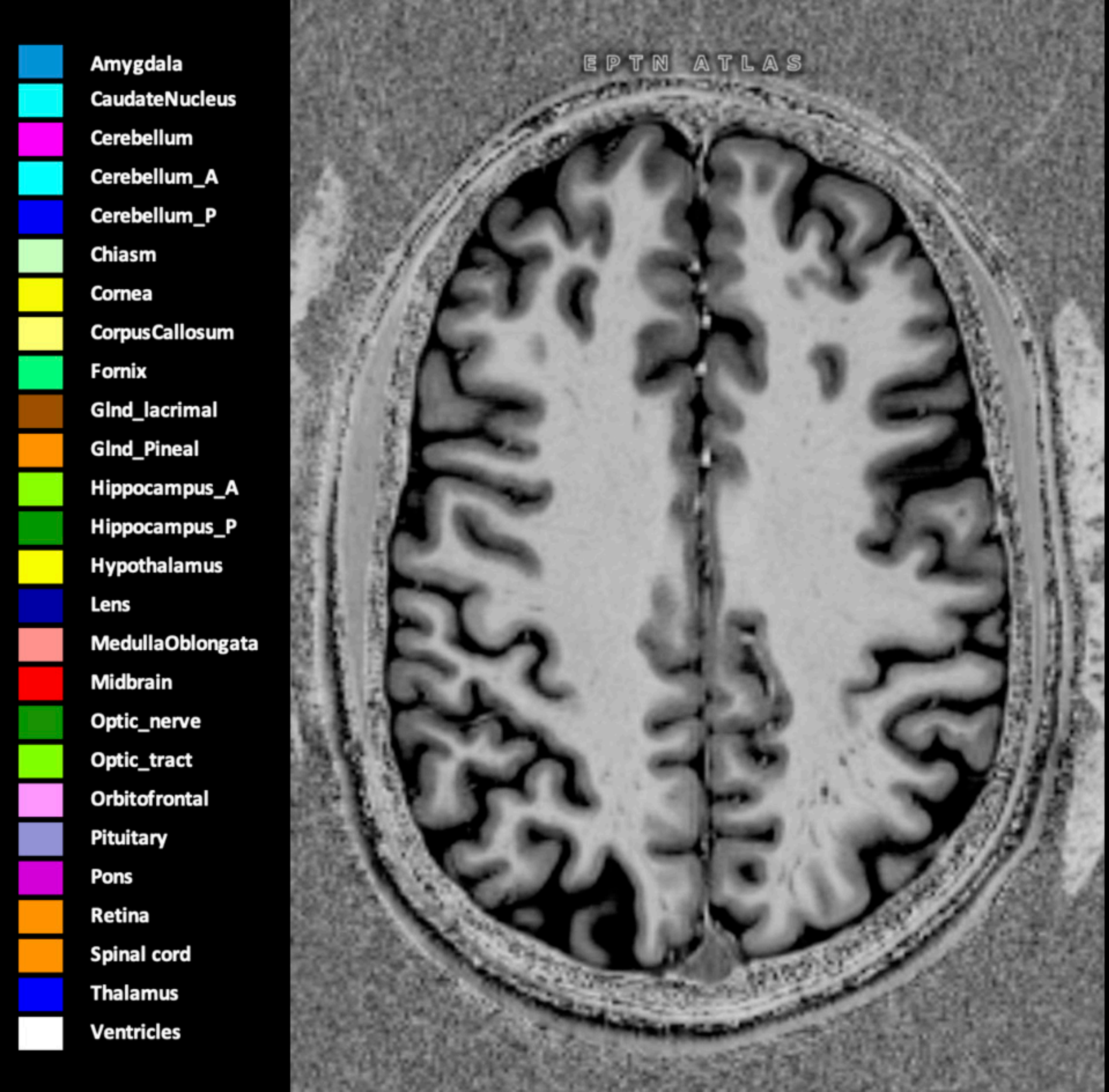

EPTN ATLAS
Amygdala
CaudateNucleus
Cerebellum
Cerebellum_A
Cerebellum_P
Chiasm
Cornea
CorpusCallosum
Fornix
Glnd_lacrimal
Glnd_Pineal
Hippocampus_A
Hippocampus_P
Hypothalamus
Lens
MedullaOblongata
Midbrain
Optic_nerve
Optic_tract
Orbitofrontal
Pituitary
Pons
Retina
Spinal cord
Thalamus
Ventricles

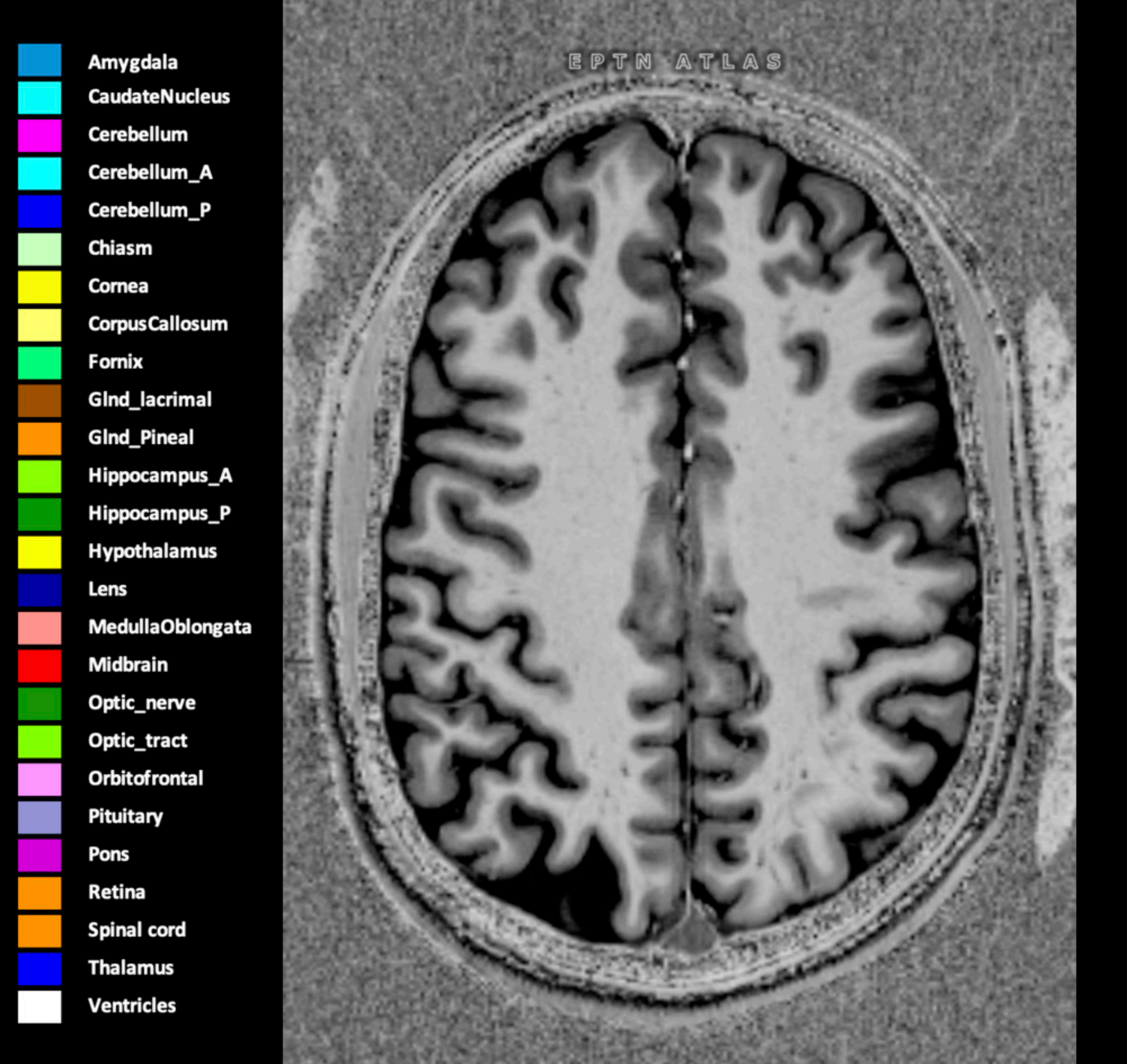

EPTN ATLAS
Amygdala
CaudateNucleus
Cerebellum
Cerebellum_A
Cerebellum_P
Chiasm
Cornea
CorpusCallosum
Fornix
Glnd_lacrimal
Glnd_Pineal
Hippocampus_A
Hippocampus_P
Hypothalamus
Lens
MedullaOblongata
Midbrain
Optic_nerve
Optic_tract
Orbitofrontal
Pituitary
Pons
Retina
Spinal cord
Thalamus
Ventricles

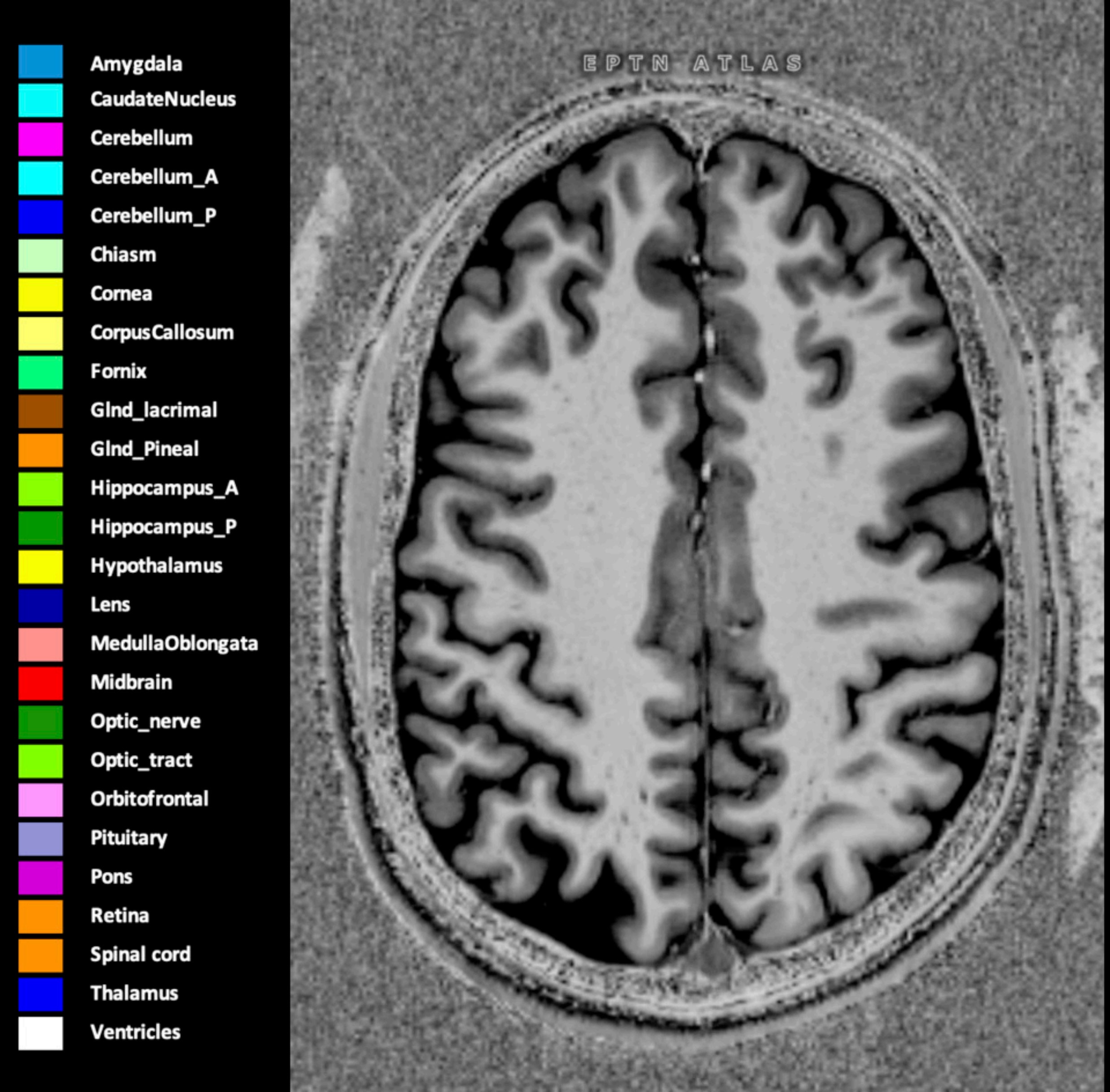

EPTN ATLAS
Amygdala
CaudateNucleus
Cerebellum
Cerebellum_A
Cerebellum_P
Chiasm
Cornea
CorpusCallosum
Fornix
Glnd_lacrimal
Glnd_Pineal
Hippocampus_A
Hippocampus_P
Hypothalamus
Lens
MedullaOblongata
Midbrain
Optic_nerve
Optic_tract
Orbitofrontal
Pituitary
Pons
Retina
Spinal cord
Thalamus
Ventricles

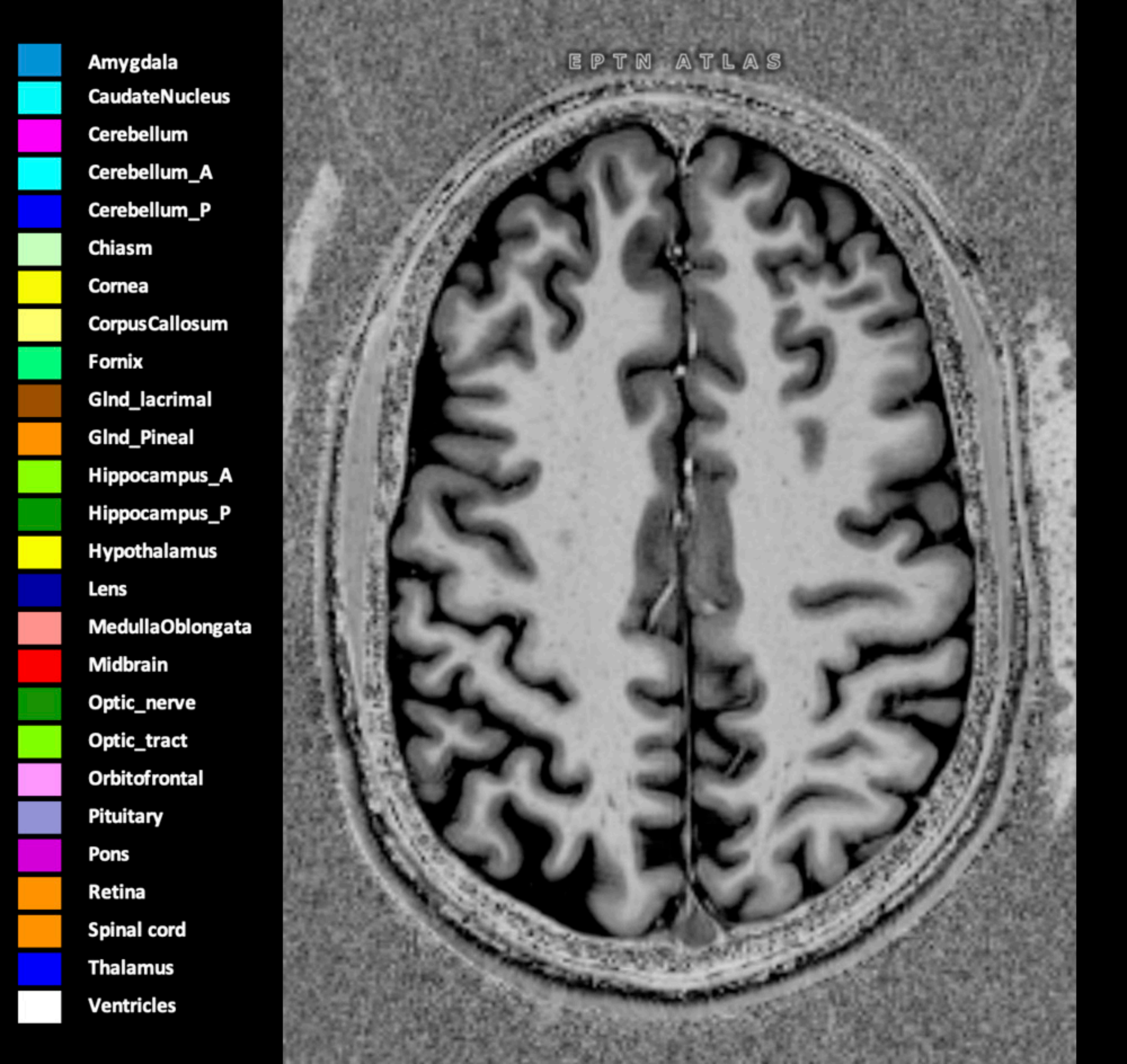

EPTN ATLAS
Amygdala
CaudateNucleus
Cerebellum
Cerebellum_A
Cerebellum_P
Chiasm
Cornea
CorpusCallosum
Fornix
Glnd_lacrimal
Glnd_Pineal
Hippocampus_A
Hippocampus_P
Hypothalamus
Lens
MedullaOblongata
Midbrain
Optic_nerve
Optic_tract
Orbitofrontal
Pituitary
Pons
Retina
Spinal cord
Thalamus
Ventricles

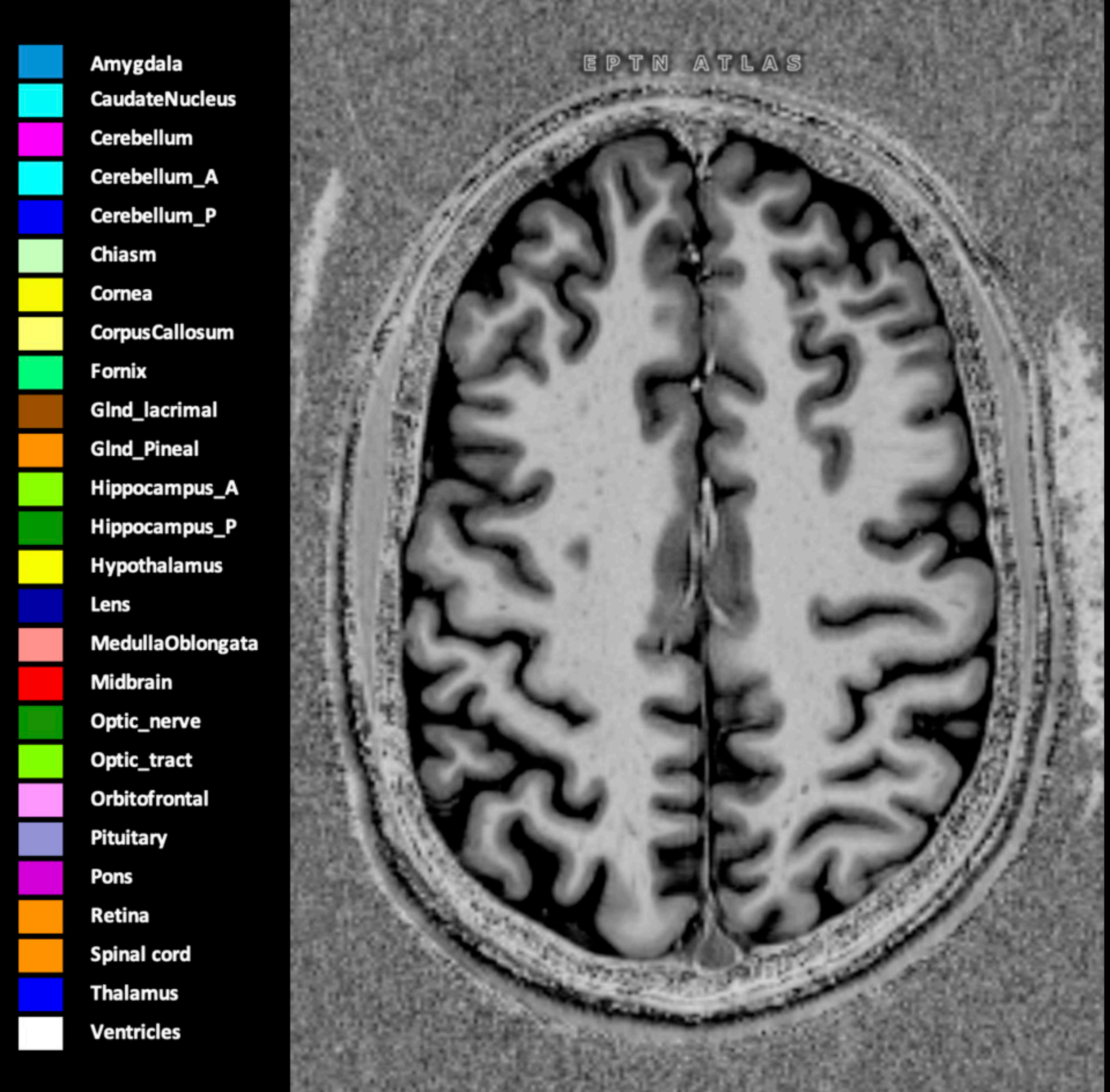

EPTN ATLAS
Amygdala
CaudateNucleus
Cerebellum
Cerebellum_A
Cerebellum_P
Chiasm
Cornea
CorpusCallosum
Fornix
Glnd_lacrimal
Glnd_Pineal
Hippocampus_A
Hippocampus_P
Hypothalamus
Lens
MedullaOblongata
Midbrain
Optic_nerve
Optic_tract
Orbitofrontal
Pituitary
Pons
Retina
Spinal cord
Thalamus
Ventricles

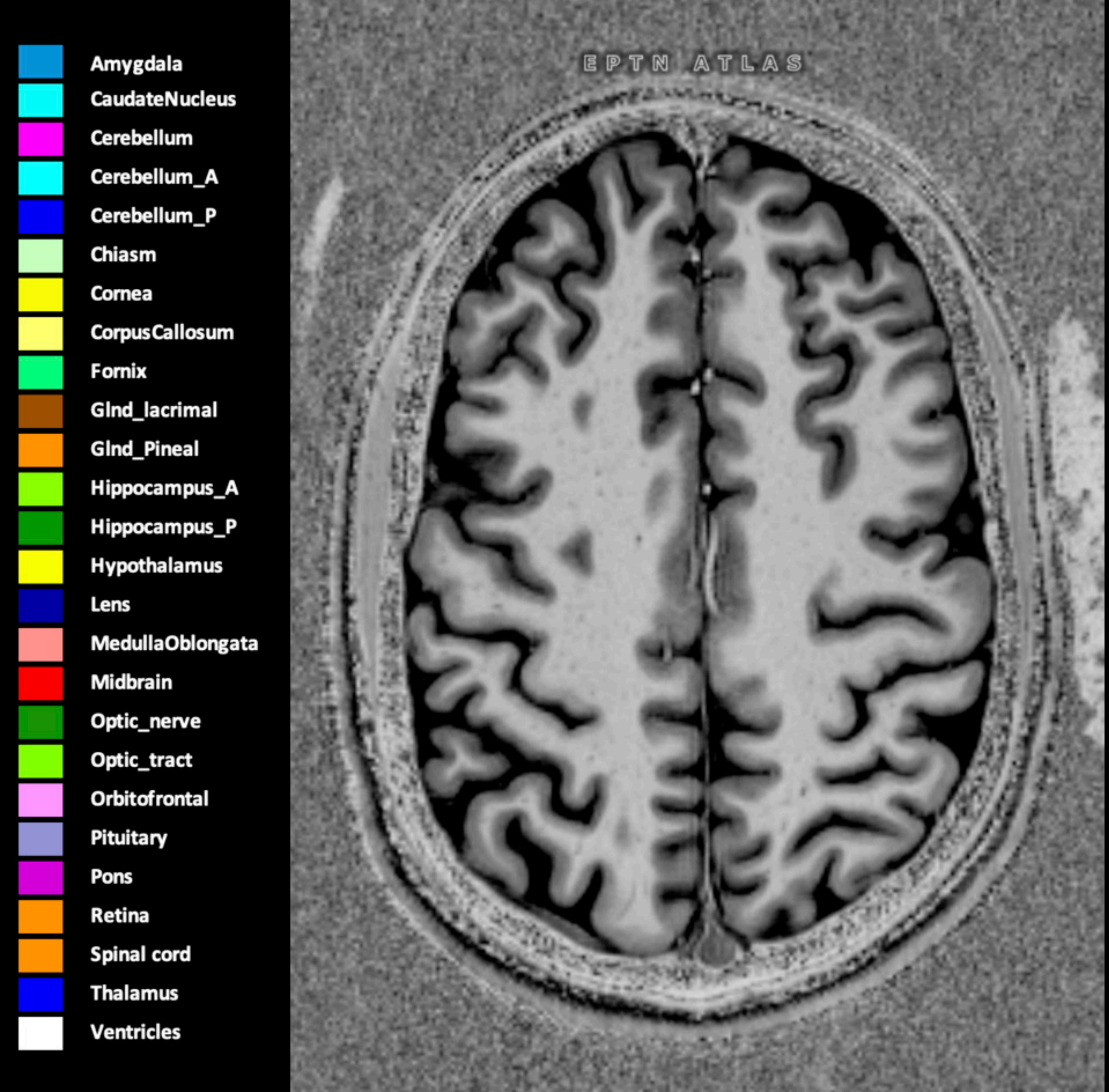

EPTN ATLAS
Amygdala
CaudateNucleus
Cerebellum
Cerebellum_A
Cerebellum_P
Chiasm
Cornea
CorpusCallosum
Fornix
Glnd_lacrimal
Glnd_Pineal
Hippocampus_A
Hippocampus_P
Hypothalamus
Lens
MedullaOblongata
Midbrain
Optic_nerve
Optic_tract
Orbitofrontal
Pituitary
Pons
Retina
Spinal cord
Thalamus
Ventricles

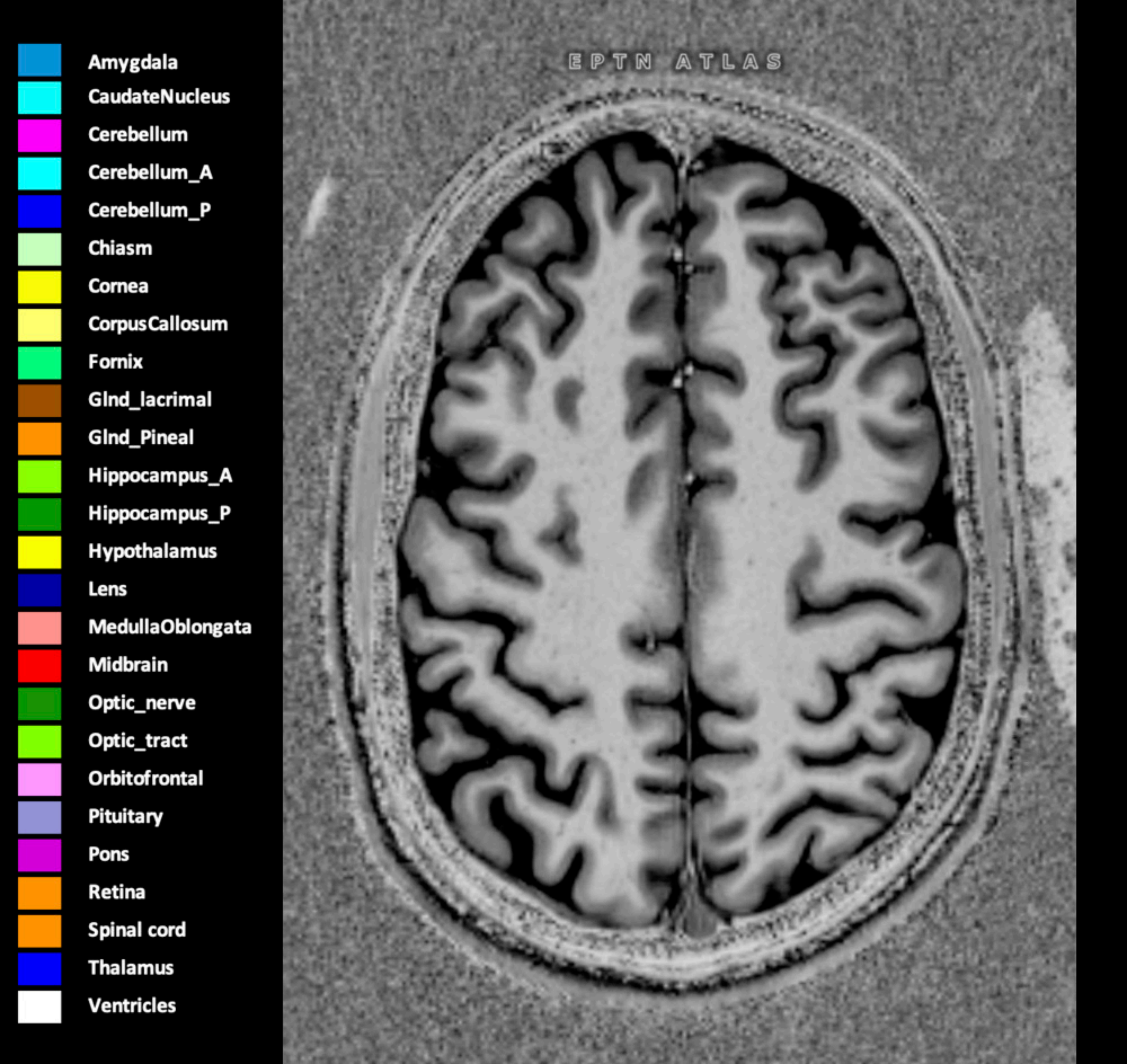

EPTN ATLAS
Amygdala
CaudateNucleus
Cerebellum
Cerebellum_A
Cerebellum_P
Chiasm
Cornea
CorpusCallosum
Fornix
Glnd_lacrimal
Glnd_Pineal
Hippocampus_A
Hippocampus_P
Hypothalamus
Lens
MedullaOblongata
Midbrain
Optic_nerve
Optic_tract
Orbitofrontal
Pituitary
Pons
Retina
Spinal cord
Thalamus
Ventricles

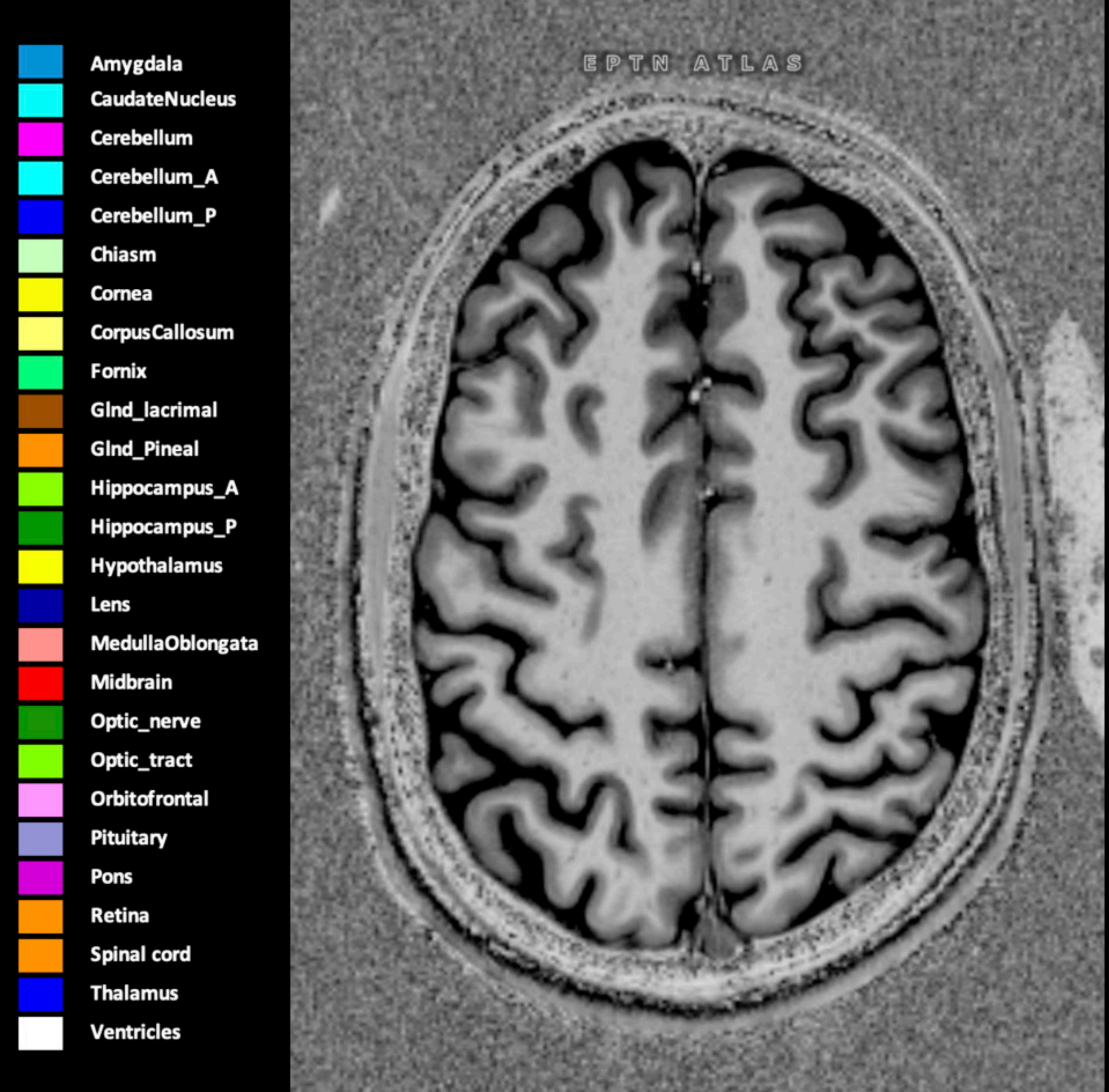

EPTN ATLAS
Amygdala
CaudateNucleus
Cerebellum
Cerebellum_A
Cerebellum_P
Chiasm
Cornea
CorpusCallosum
Fornix
Glnd_lacrimal
Glnd_Pineal
Hippocampus_A
Hippocampus_P
Hypothalamus
Lens
MedullaOblongata
Midbrain
Optic_nerve
Optic_tract
Orbitofrontal
Pituitary
Pons
Retina
Spinal cord
Thalamus
Ventricles

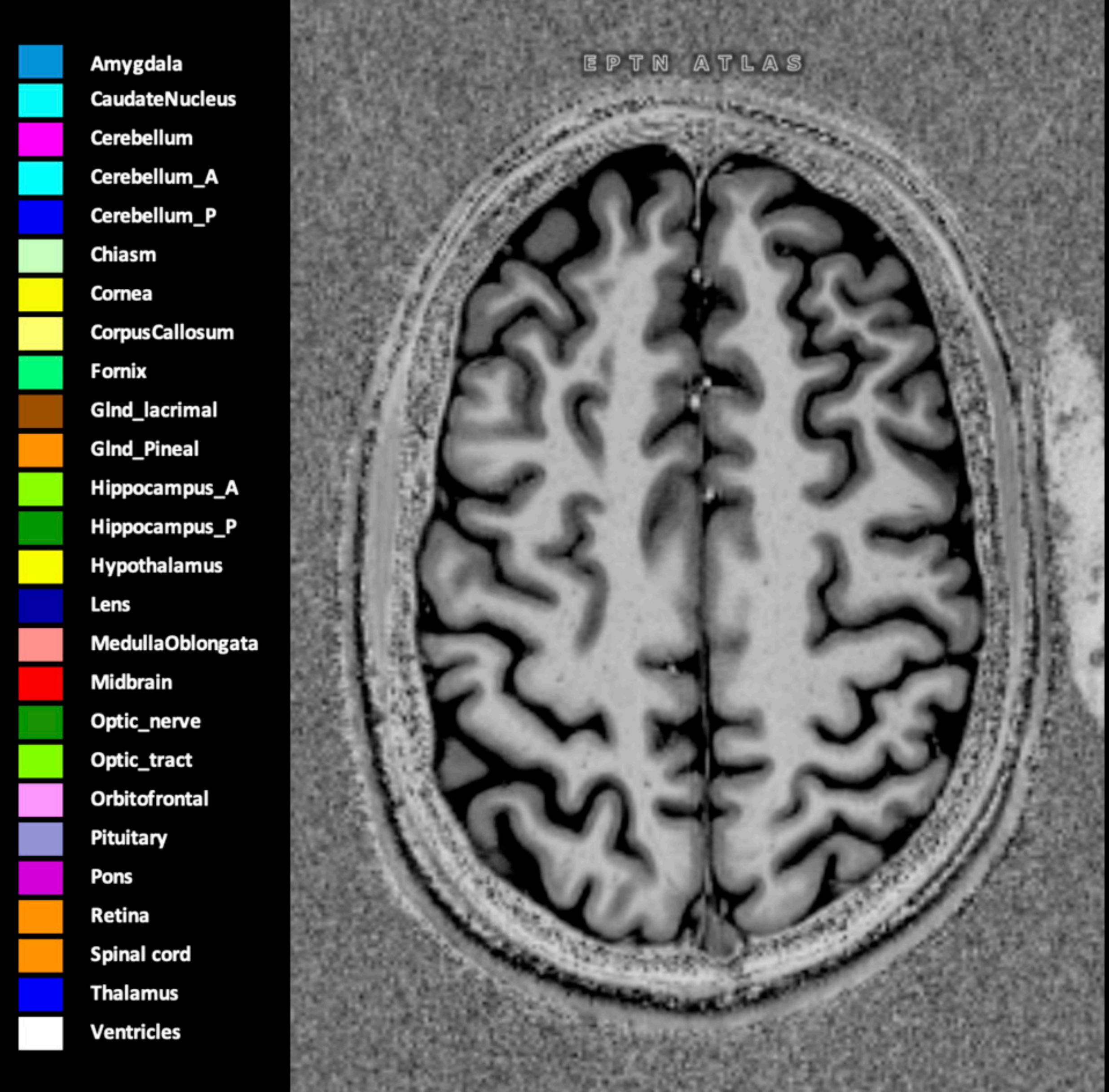

EPTN ATLAS
Amygdala
CaudateNucleus
Cerebellum
Cerebellum_A
Cerebellum_P
Chiasm
Cornea
CorpusCallosum
Fornix
Glnd_lacrimal
Glnd_Pineal
Hippocampus_A
Hippocampus_P
Hypothalamus
Lens
MedullaOblongata
Midbrain
Optic_nerve
Optic_tract
Orbitofrontal
Pituitary
Pons
Retina
Spinal cord
Thalamus
Ventricles

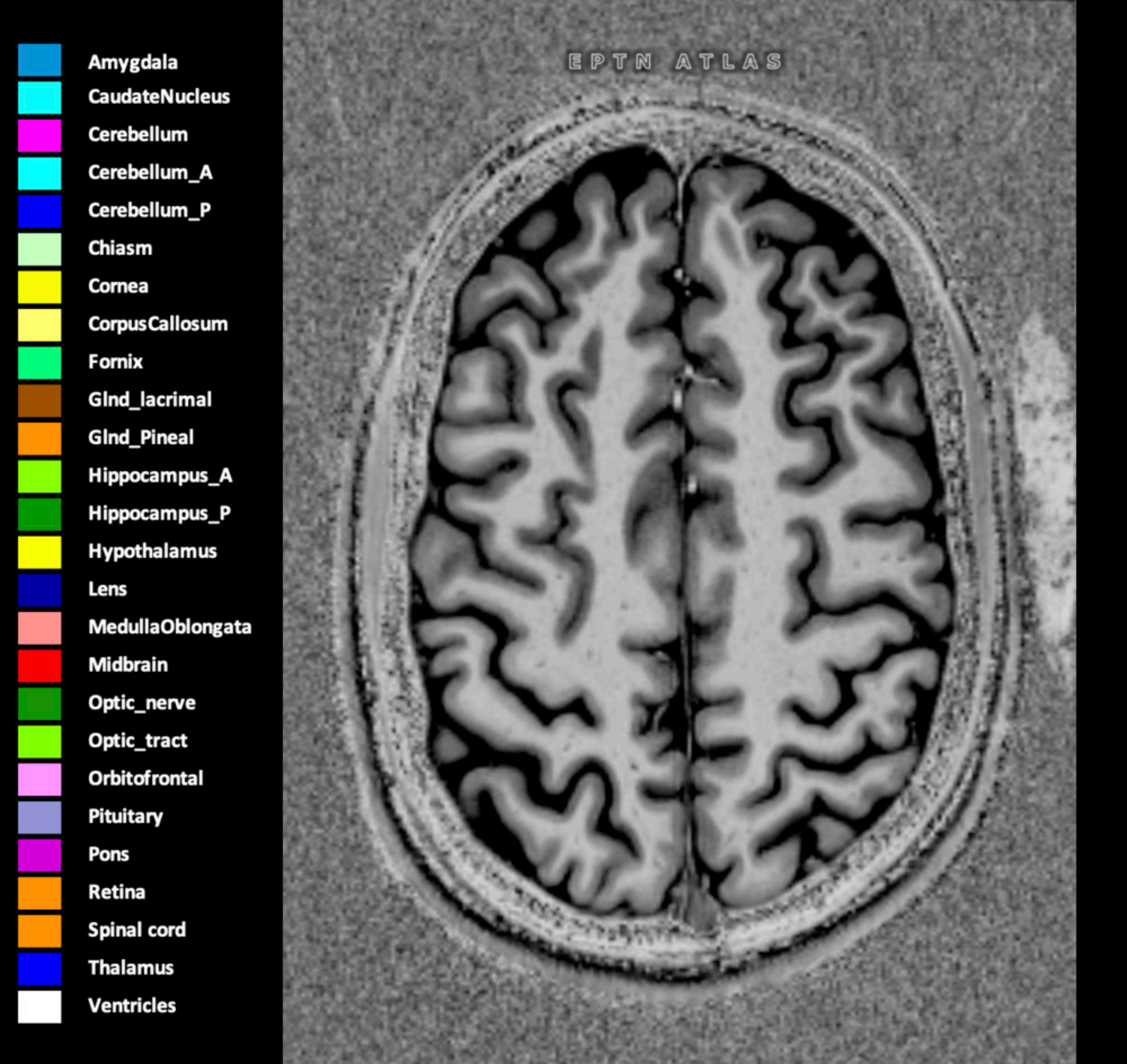

EPTN ATLAS
Amygdala
CaudateNucleus
Cerebellum
Cerebellum_A
Cerebellum_P
Chiasm
Cornea
CorpusCallosum
Fornix
Glnd_lacrimal
Glnd_Pineal
Hippocampus_A
Hippocampus_P
Hypothalamus
Lens
MedullaOblongata
Midbrain
Optic_nerve
Optic_tract
Orbitofrontal
Pituitary
Pons
Retina
Spinal cord
Thalamus
Ventricles

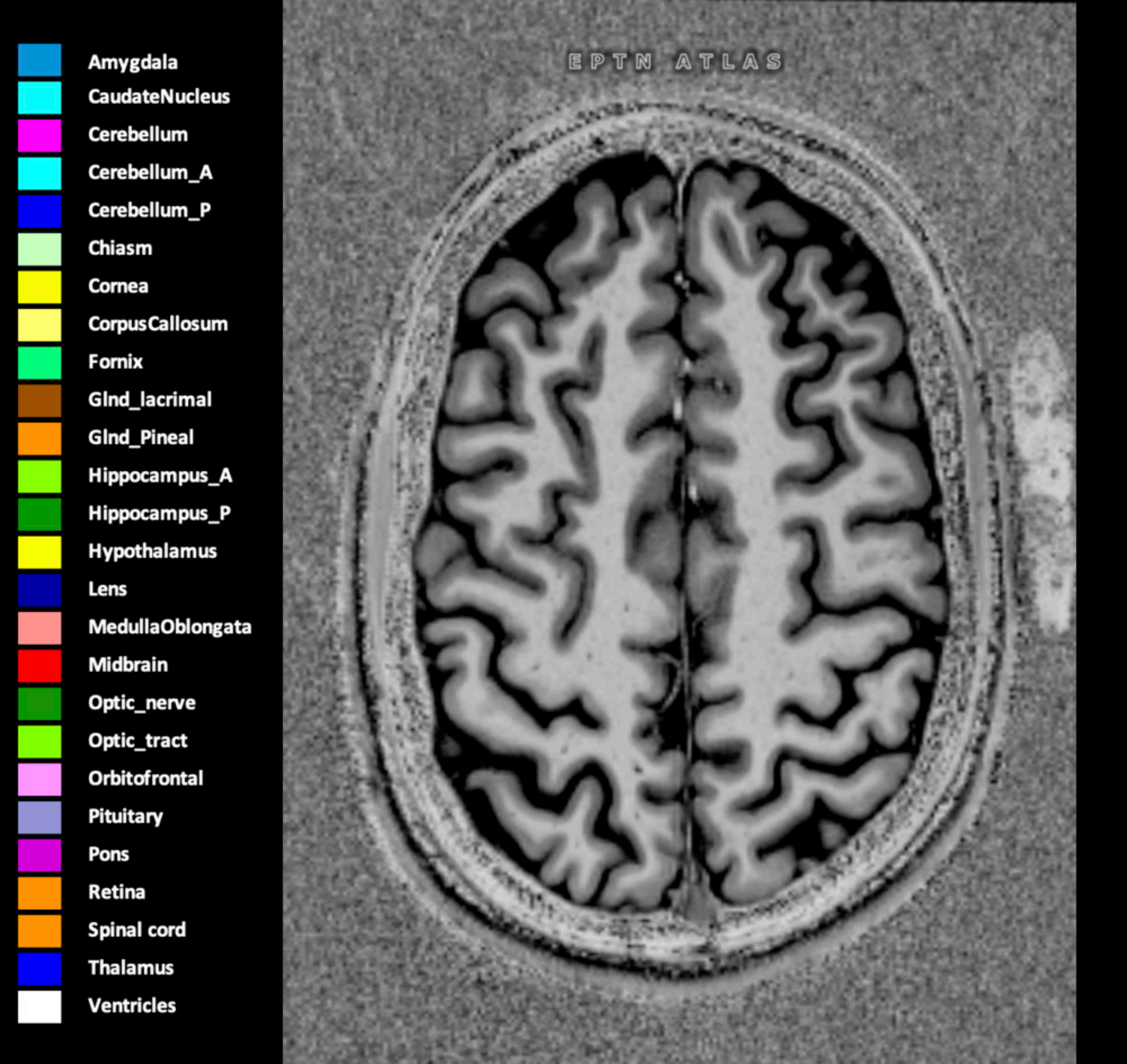

EPTN ATLAS
Amygdala
CaudateNucleus
Cerebellum
Cerebellum_A
Cerebellum_P
Chiasm
Cornea
CorpusCallosum
Fornix
Glnd_lacrimal
Glnd_Pineal
Hippocampus_A
Hippocampus_P
Hypothalamus
Lens
MedullaOblongata
Midbrain
Optic_nerve
Optic_tract
Orbitofrontal
Pituitary
Pons
Retina
Spinal cord
Thalamus
Ventricles

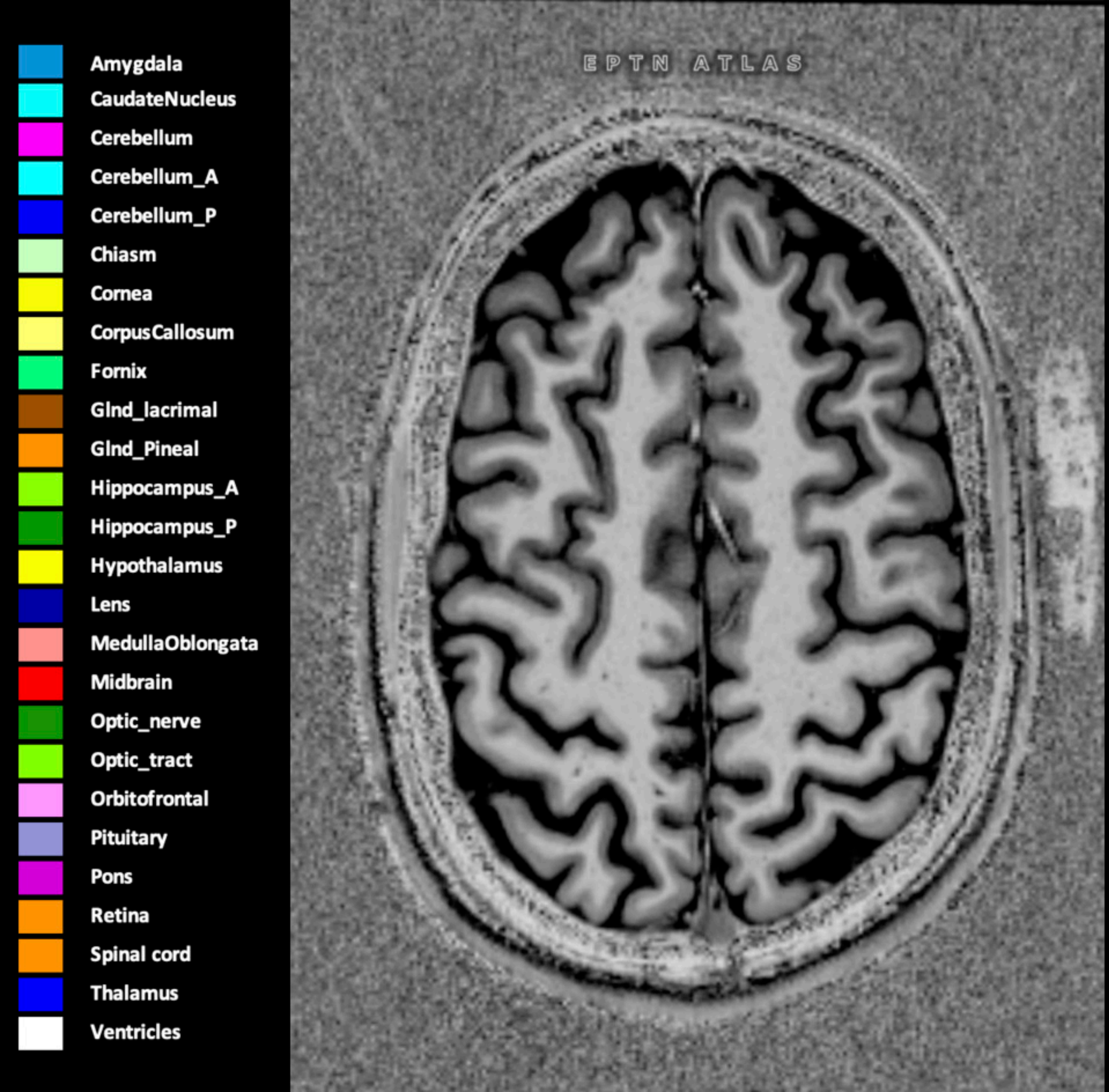

EPTN ATLAS
Amygdala
CaudateNucleus
Cerebellum
Cerebellum_A
Cerebellum_P
Chiasm
Cornea
CorpusCallosum
Fornix
Glnd_lacrimal
Glnd_Pineal
Hippocampus_A
Hippocampus_P
Hypothalamus
Lens
MedullaOblongata
Midbrain
Optic_nerve
Optic_tract
Orbitofrontal
Pituitary
Pons
Retina
Spinal cord
Thalamus
Ventricles

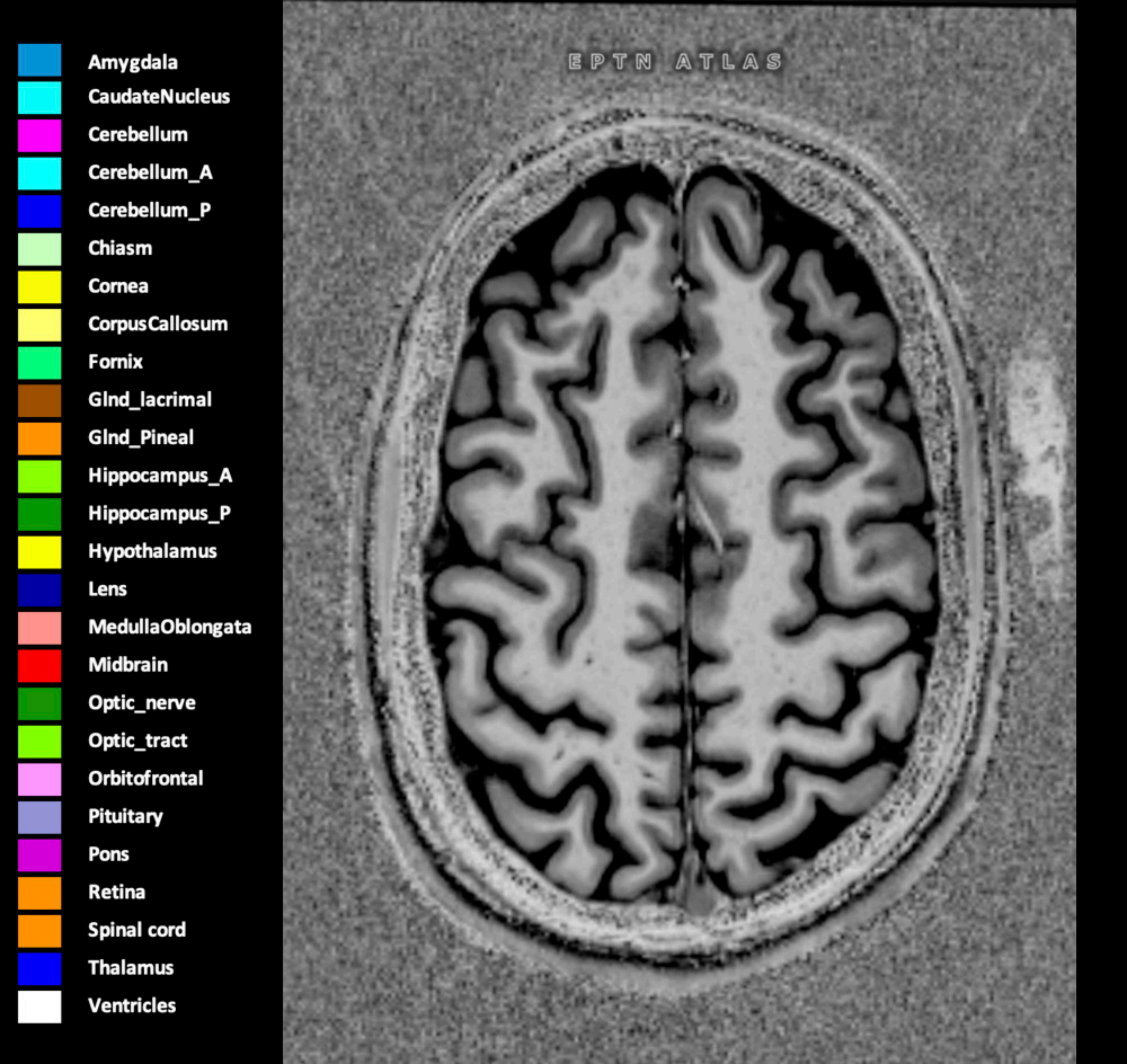

EPTN ATLAS
Amygdala
CaudateNucleus
Cerebellum
Cerebellum_A
Cerebellum_P
Chiasm
Cornea
CorpusCallosum
Fornix
Glnd_lacrimal
Glnd_Pineal
Hippocampus_A
Hippocampus_P
Hypothalamus
Lens
MedullaOblongata
Midbrain
Optic_nerve
Optic_tract
Orbitofrontal
Pituitary
Pons
Retina
Spinal cord
Thalamus
Ventricles

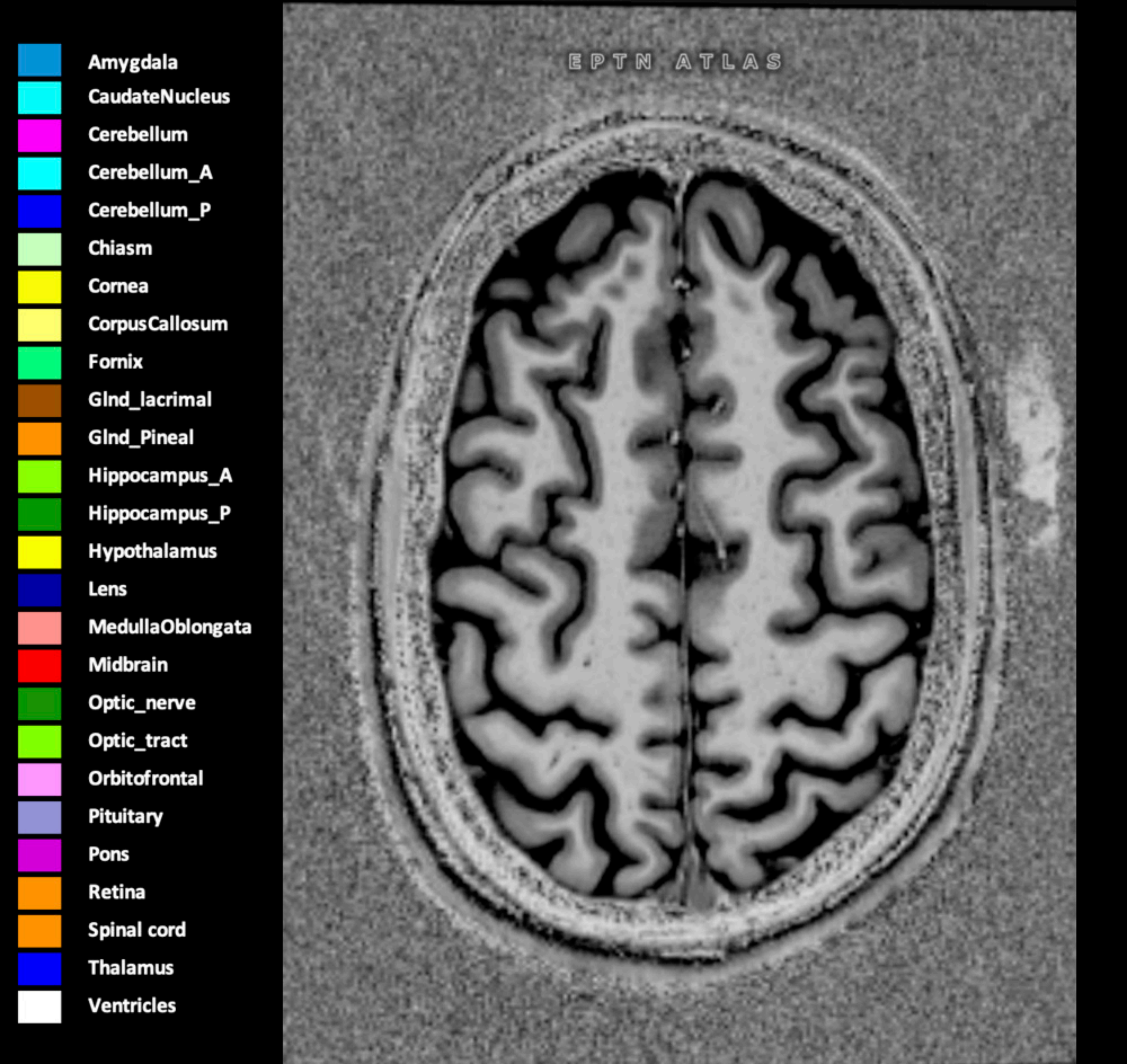

EPTN ATLAS
Amygdala
CaudateNucleus
Cerebellum
Cerebellum_A
Cerebellum_P
Chiasm
Cornea
CorpusCallosum
Fornix
Glnd_lacrimal
Glnd_Pineal
Hippocampus_A
Hippocampus_P
Hypothalamus
Lens
MedullaOblongata
Midbrain
Optic_nerve
Optic_tract
Orbitofrontal
Pituitary
Pons
Retina
Spinal cord
Thalamus
Ventricles

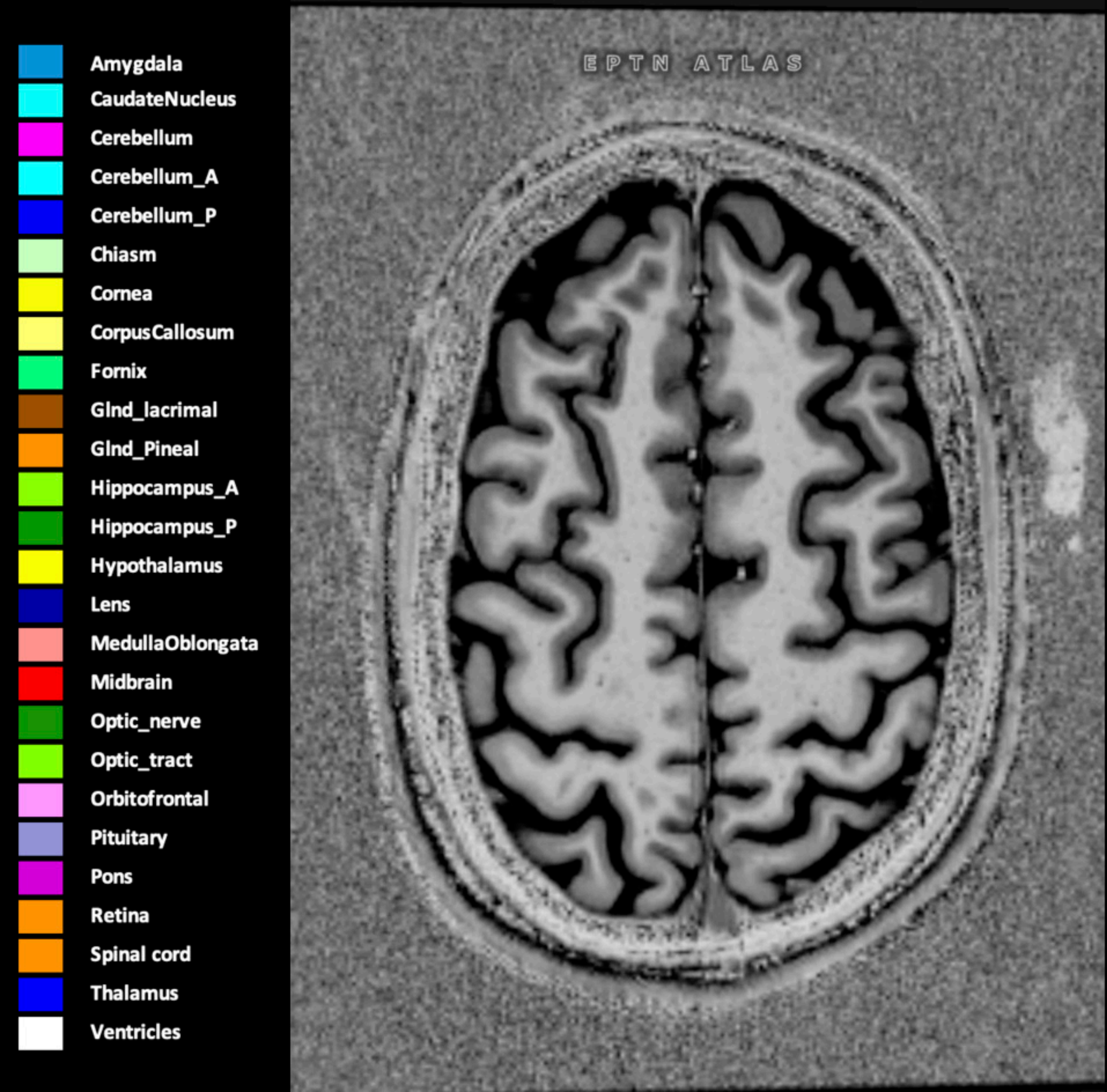

EPTN ATLAS
Amygdala
CaudateNucleus
Cerebellum
Cerebellum_A
Cerebellum_P
Chiasm
Cornea
CorpusCallosum
Fornix
Glnd_lacrimal
Glnd_Pineal
Hippocampus_A
Hippocampus_P
Hypothalamus
Lens
MedullaOblongata
Midbrain
Optic_nerve
Optic_tract
Orbitofrontal
Pituitary
Pons
Retina
Spinal cord
Thalamus
Ventricles


EPTN ATLAS
Amygdala
CaudateNucleus
Cerebellum
Cerebellum_A
Cerebellum_P
Chiasm
Cornea
CorpusCallosum
Fornix
Glnd_lacrimal
Glnd_Pineal
Hippocampus_A
Hippocampus_P
Hypothalamus
Lens
MedullaOblongata
Midbrain
Optic_nerve
Optic_tract
Orbitofrontal
Pituitary
Pons
Retina
Spinal cord
Thalamus
Ventricles

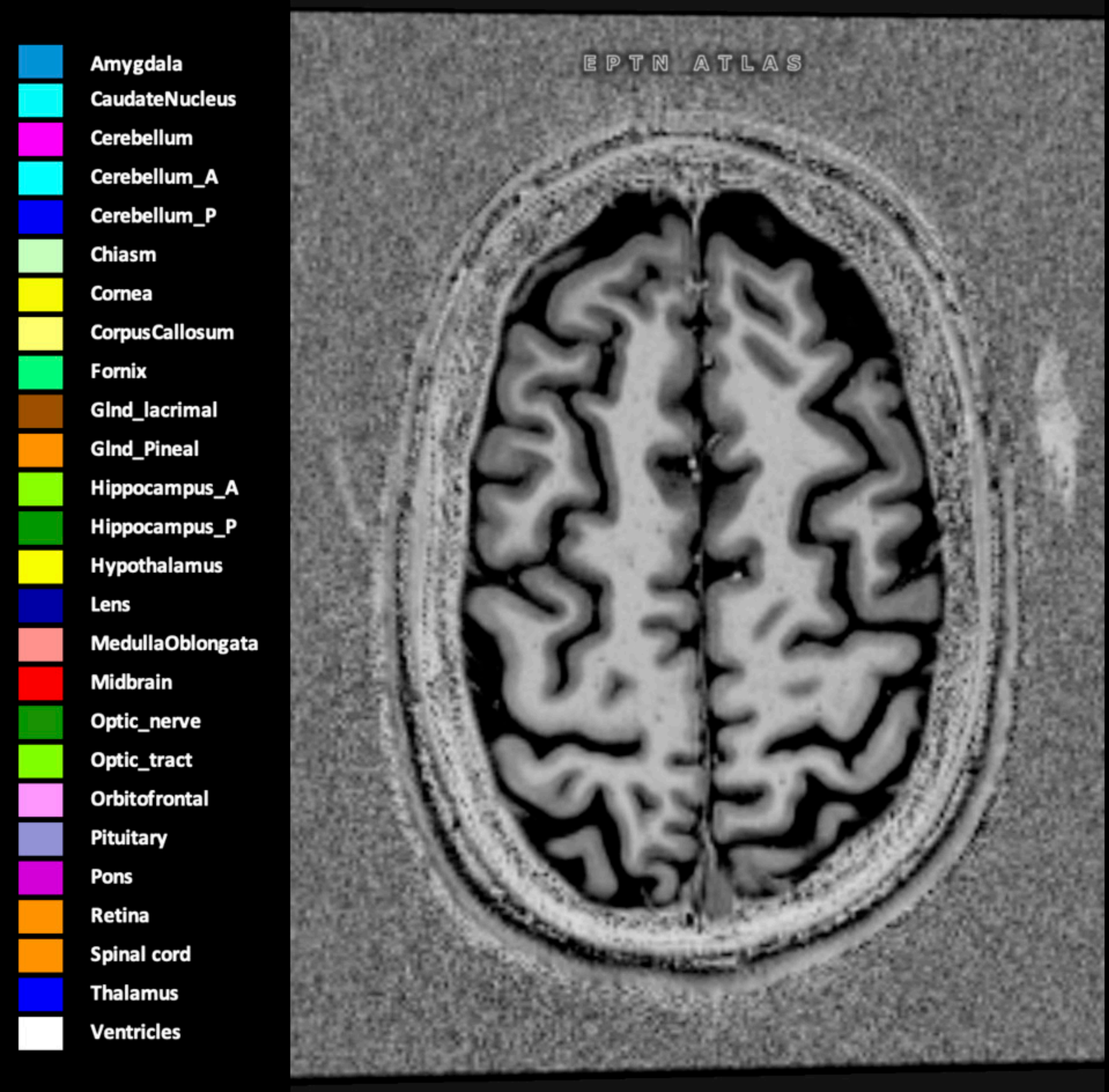

EPTN ATLAS
Amygdala
CaudateNucleus
Cerebellum
Cerebellum_A
Cerebellum_P
Chiasm
Cornea
CorpusCallosum
Fornix
Glnd_lacrimal
Glnd_Pineal
Hippocampus_A
Hippocampus_P
Hypothalamus
Lens
MedullaOblongata
Midbrain
Optic_nerve
Optic_tract
Orbitofrontal
Pituitary
Pons
Retina
Spinal cord
Thalamus
Ventricles

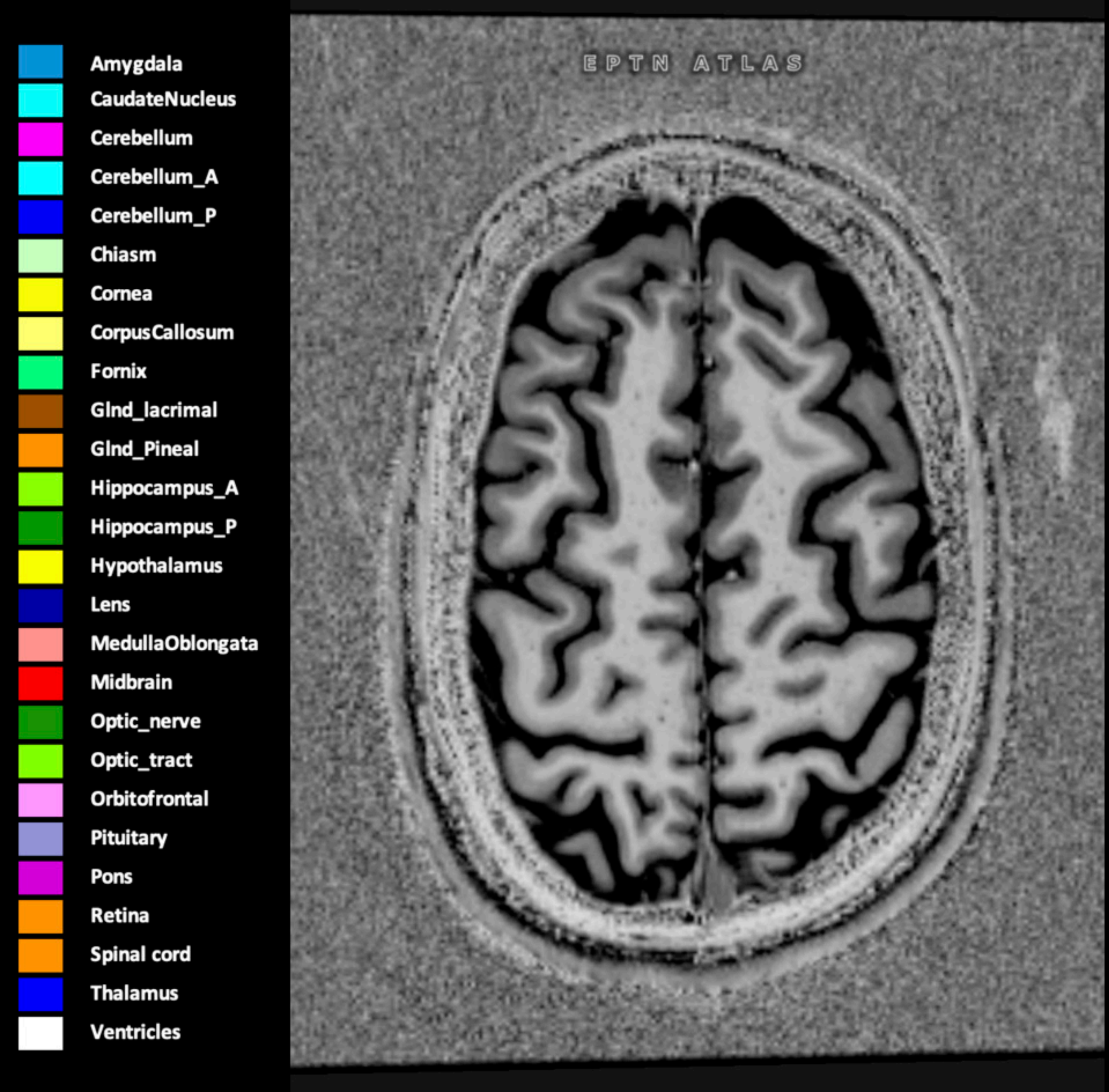

EPTN ATLAS
Amygdala
CaudateNucleus
Cerebellum
Cerebellum_A
Cerebellum_P
Chiasm
Cornea
CorpusCallosum
Fornix
Glnd_lacrimal
Glnd_Pineal
Hippocampus_A
Hippocampus_P
Hypothalamus
Lens
MedullaOblongata
Midbrain
Optic_nerve
Optic_tract
Orbitofrontal
Pituitary
Pons
Retina
Spinal cord
Thalamus
Ventricles

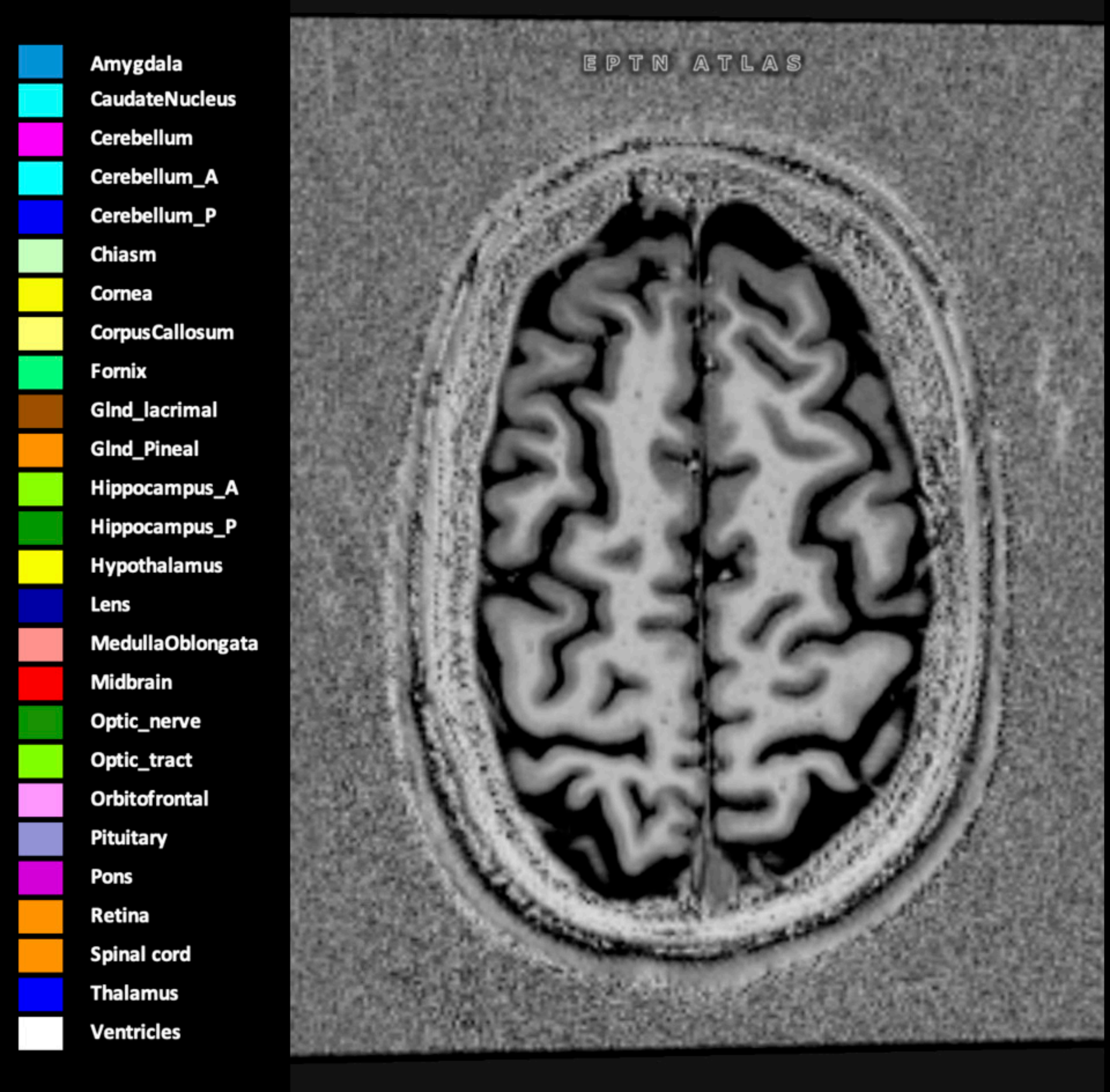

EPTN ATLAS
Amygdala
CaudateNucleus
Cerebellum
Cerebellum_A
Cerebellum_P
Chiasm
Cornea
CorpusCallosum
Fornix
Glnd_lacrimal
Glnd_Pineal
Hippocampus_A
Hippocampus_P
Hypothalamus
Lens
MedullaOblongata
Midbrain
Optic_nerve
Optic_tract
Orbitofrontal
Pituitary
Pons
Retina
Spinal cord
Thalamus
Ventricles

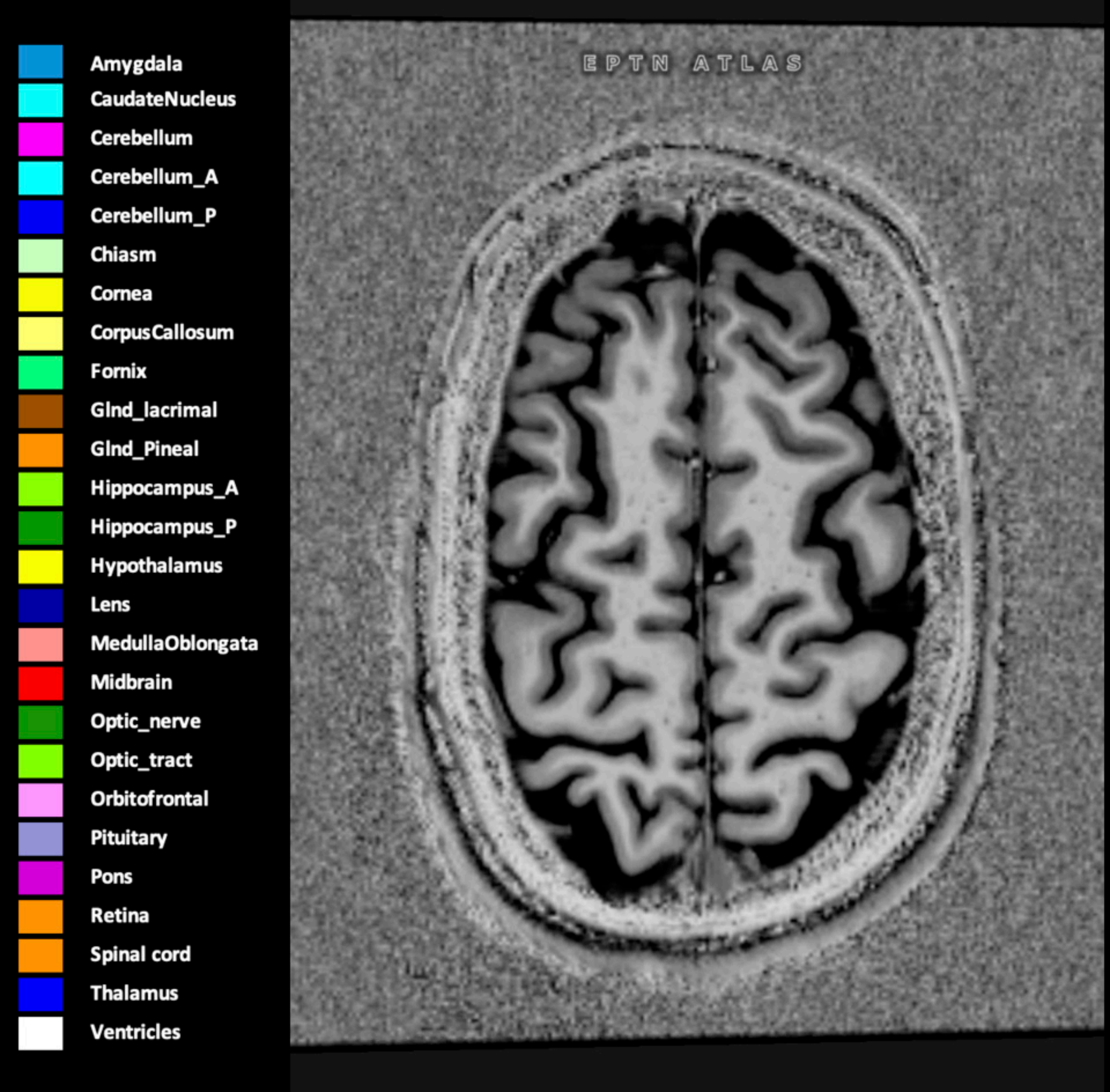

EPTN ATLAS
Amygdala
CaudateNucleus
Cerebellum
Cerebellum_A
Cerebellum_P
Chiasm
Cornea
CorpusCallosum
Fornix
Glnd_lacrimal
Glnd_Pineal
Hippocampus_A
Hippocampus_P
Hypothalamus
Lens
MedullaOblongata
Midbrain
Optic_nerve
Optic_tract
Orbitofrontal
Pituitary
Pons
Retina
Spinal cord
Thalamus
Ventricles

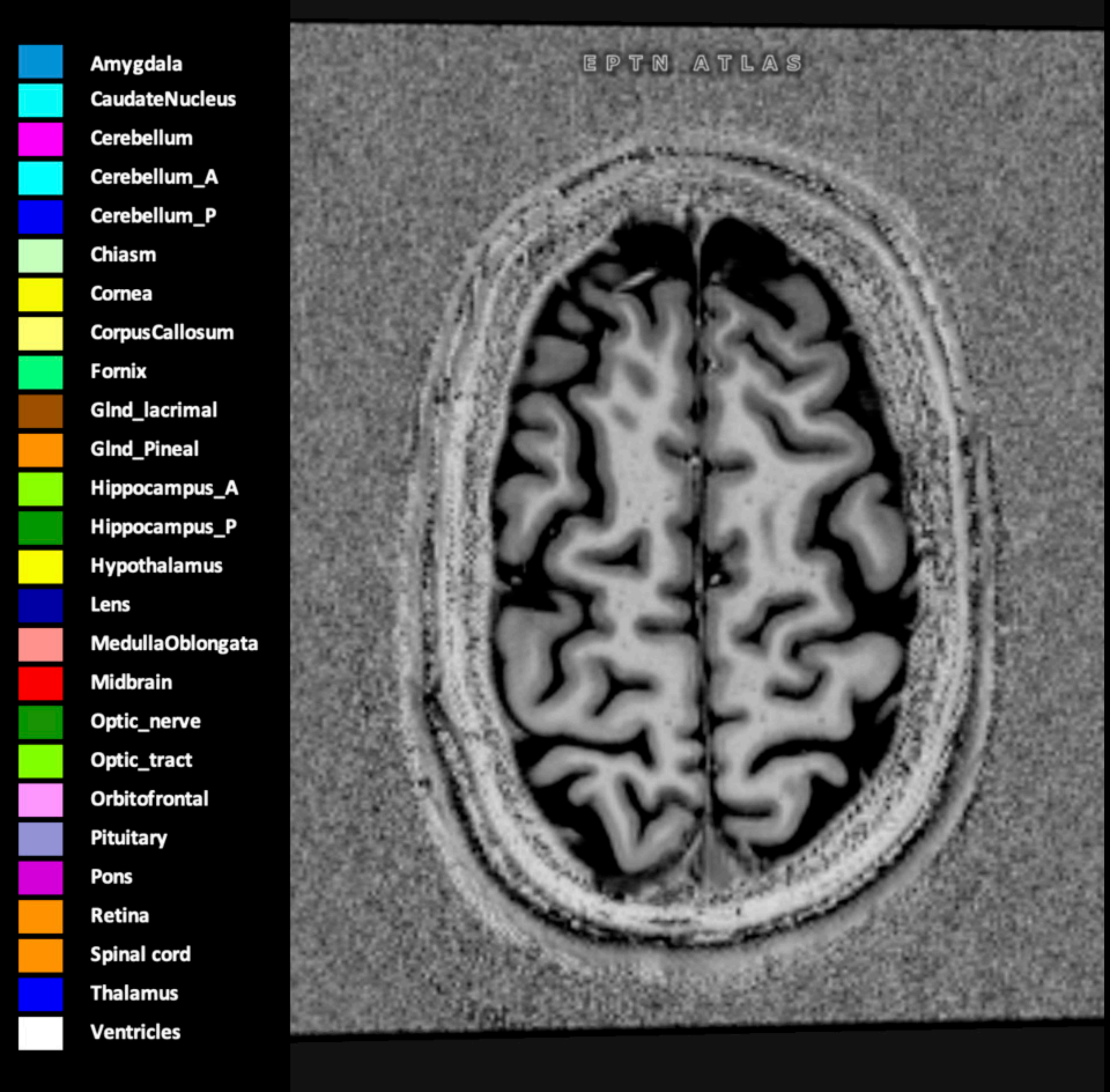

EPTN ATLAS
Amygdala
CaudateNucleus
Cerebellum
Cerebellum_A
Cerebellum_P
Chiasm
Cornea
CorpusCallosum
Fornix
Glnd_lacrimal
Glnd_Pineal
Hippocampus_A
Hippocampus_P
Hypothalamus
Lens
MedullaOblongata
Midbrain
Optic_nerve
Optic_tract
Orbitofrontal
Pituitary
Pons
Retina
Spinal cord
Thalamus
Ventricles

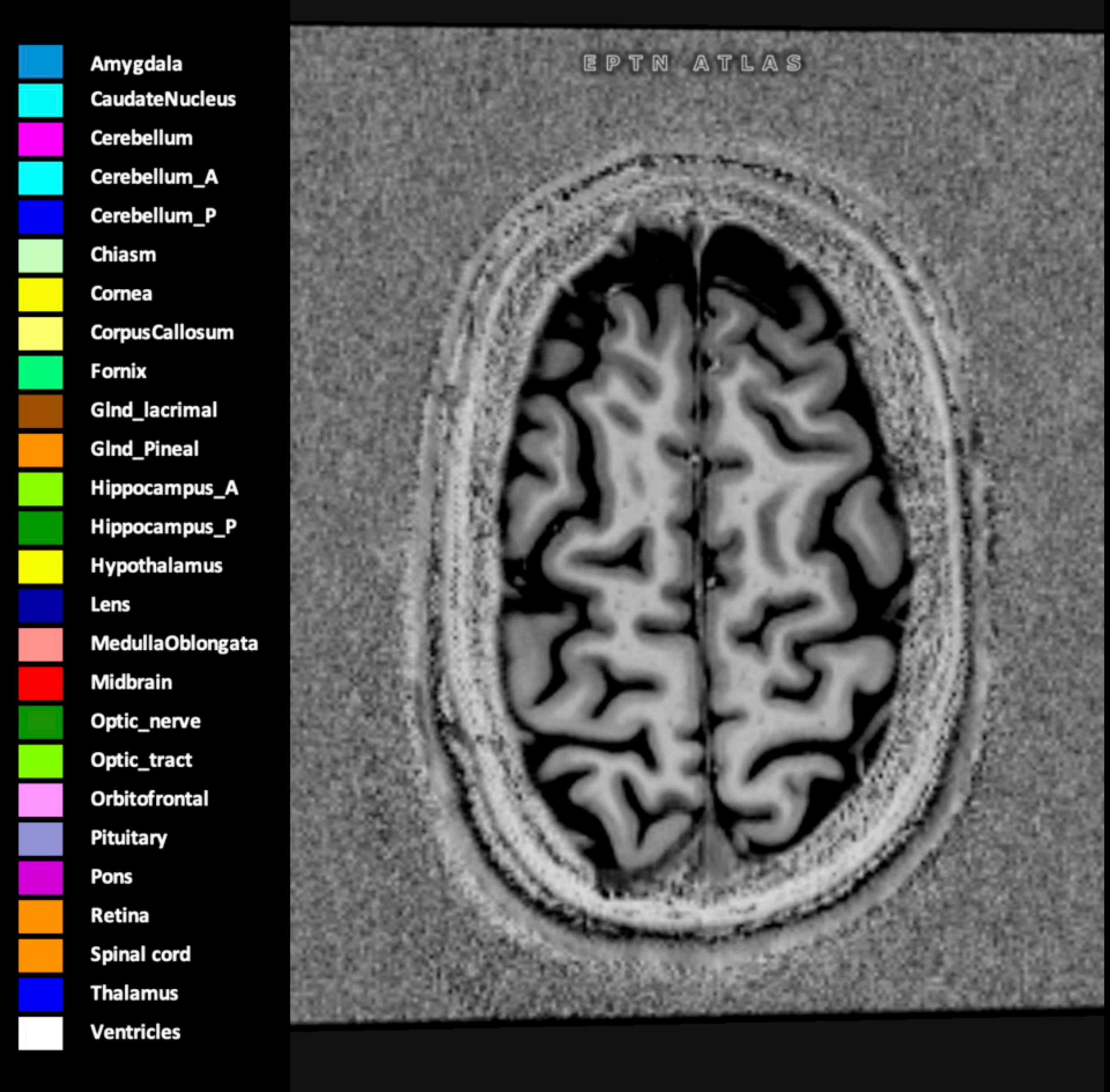

EPTN ATLAS
Amygdala
CaudateNucleus
Cerebellum
Cerebellum_A
Cerebellum_P
Chiasm
Cornea
CorpusCallosum
Fornix
Glnd_lacrimal
Glnd_Pineal
Hippocampus_A
Hippocampus_P
Hypothalamus
Lens
MedullaOblongata
Midbrain
Optic_nerve
Optic_tract
Orbitofrontal
Pituitary
Pons
Retina
Spinal cord
Thalamus
Ventricles

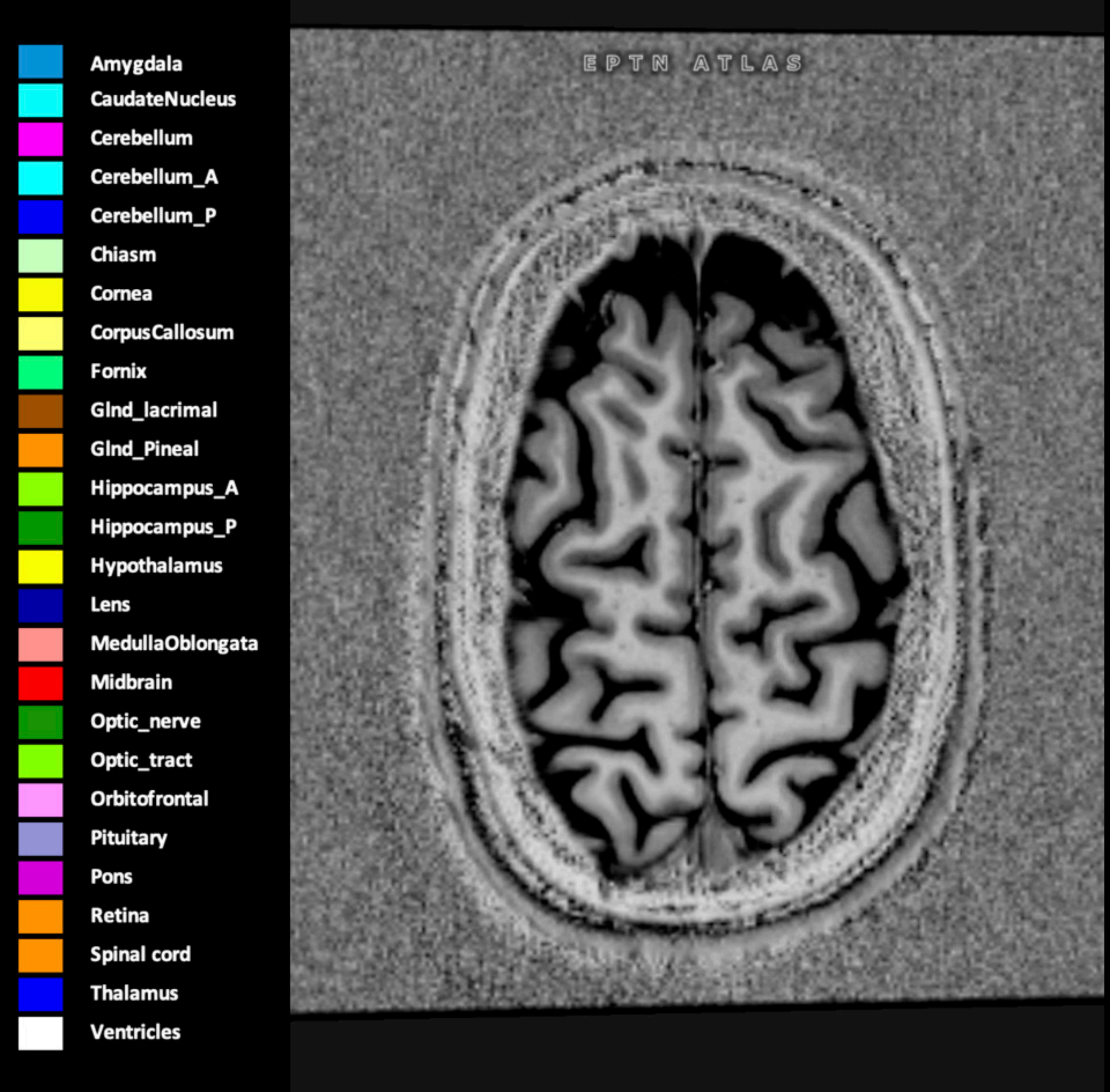

EPTN ATLAS
Amygdala
CaudateNucleus
Cerebellum
Cerebellum_A
Cerebellum_P
Chiasm
Cornea
CorpusCallosum
Fornix
Glnd_lacrimal
Glnd_Pineal
Hippocampus_A
Hippocampus_P
Hypothalamus
Lens
MedullaOblongata
Midbrain
Optic_nerve
Optic_tract
Orbitofrontal
Pituitary
Pons
Retina
Spinal cord
Thalamus
Ventricles

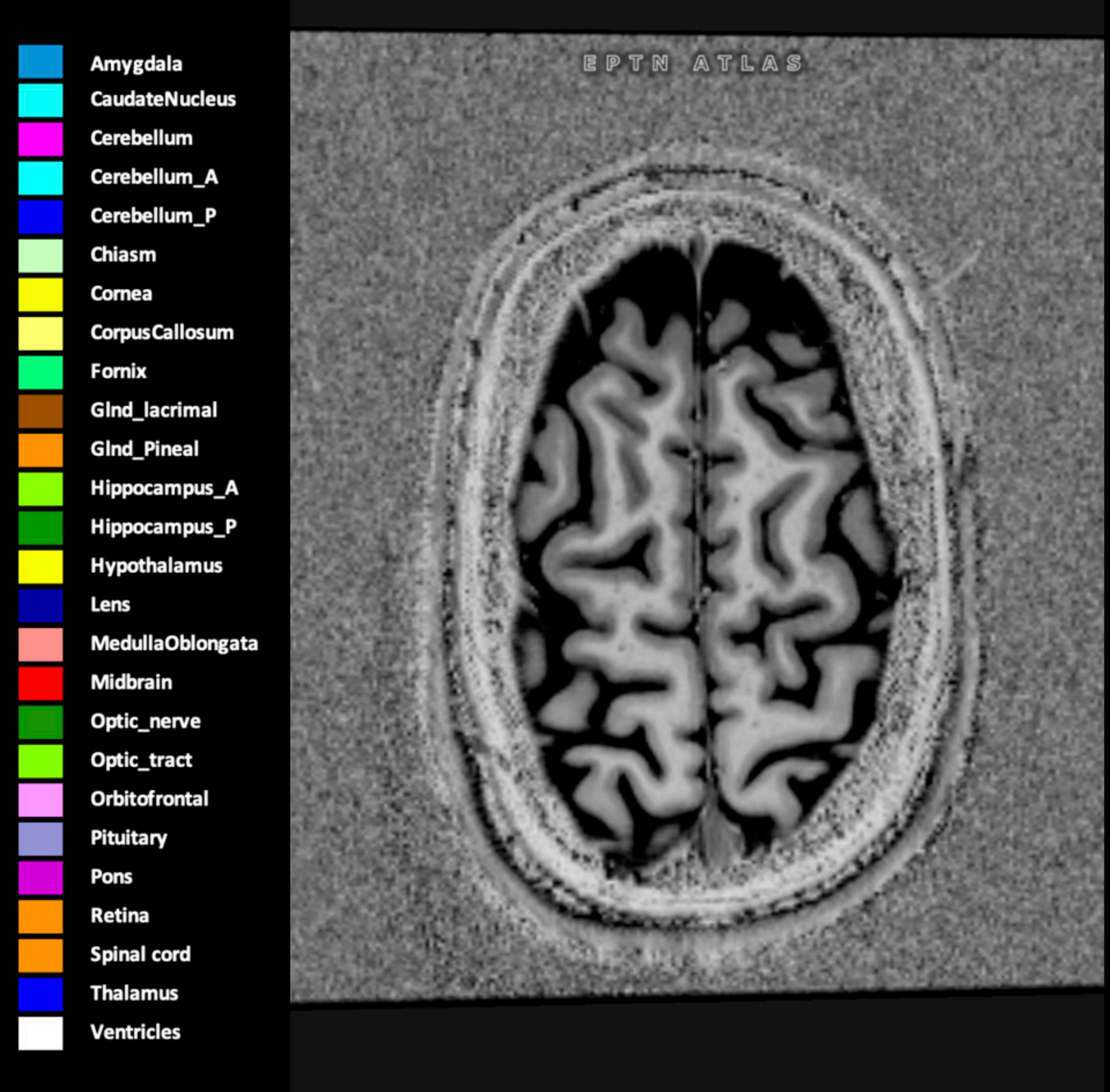

EPTN ATLAS
Amygdala
CaudateNucleus
Cerebellum
Cerebellum_A
Cerebellum_P
Chiasm
Cornea
CorpusCallosum
Fornix
Glnd_lacrimal
Glnd_Pineal
Hippocampus_A
Hippocampus_P
Hypothalamus
Lens
MedullaOblongata
Midbrain
Optic_nerve
Optic_tract
Orbitofrontal
Pituitary
Pons
Retina
Spinal cord
Thalamus
Ventricles

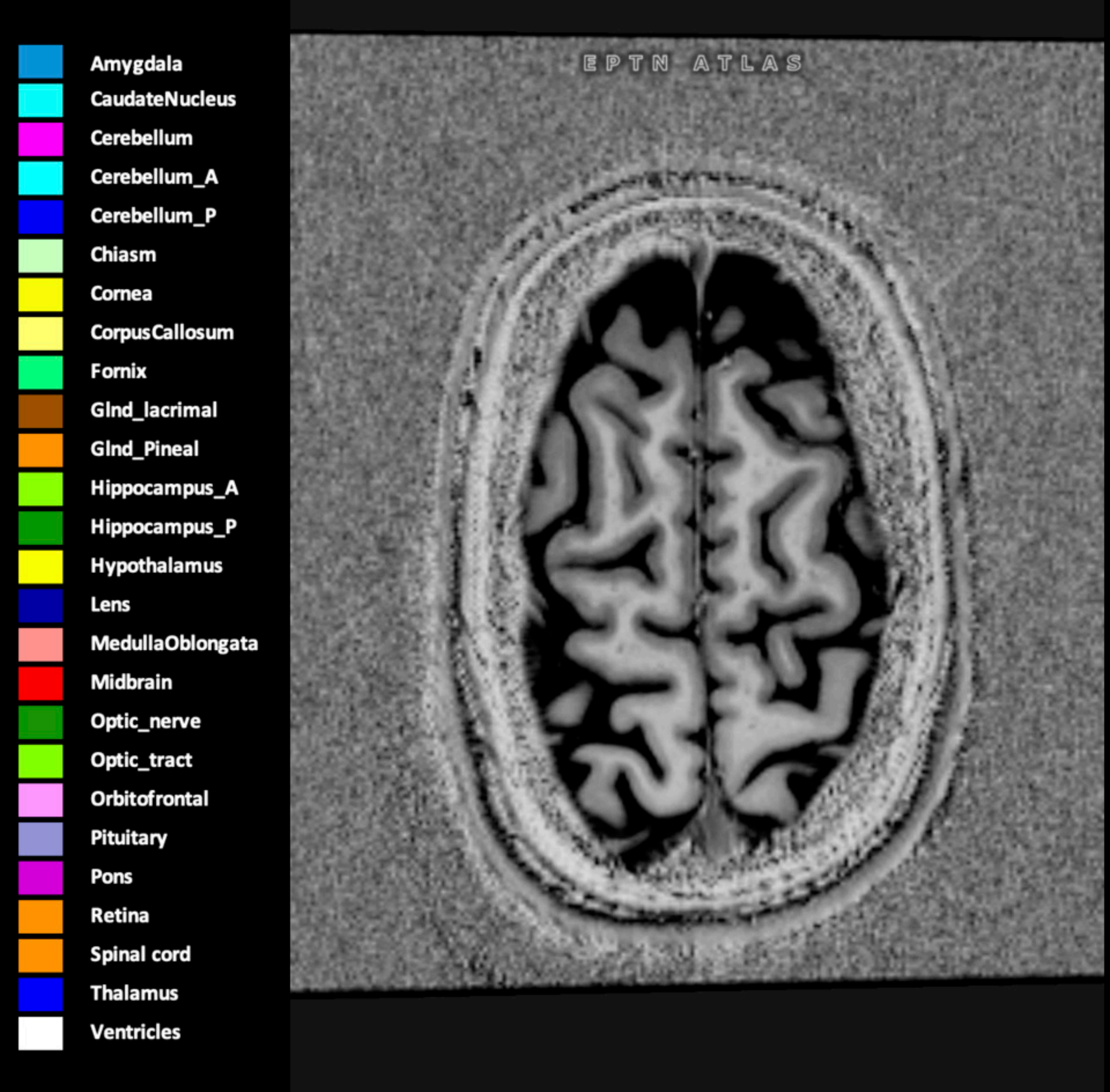

EPTN ATLAS
Amygdala
CaudateNucleus
Cerebellum
Cerebellum_A
Cerebellum_P
Chiasm
Cornea
CorpusCallosum
Fornix
Glnd_lacrimal
Glnd_Pineal
Hippocampus_A
Hippocampus_P
Hypothalamus
Lens
MedullaOblongata
Midbrain
Optic_nerve
Optic_tract
Orbitofrontal
Pituitary
Pons
Retina
Spinal cord
Thalamus
Ventricles

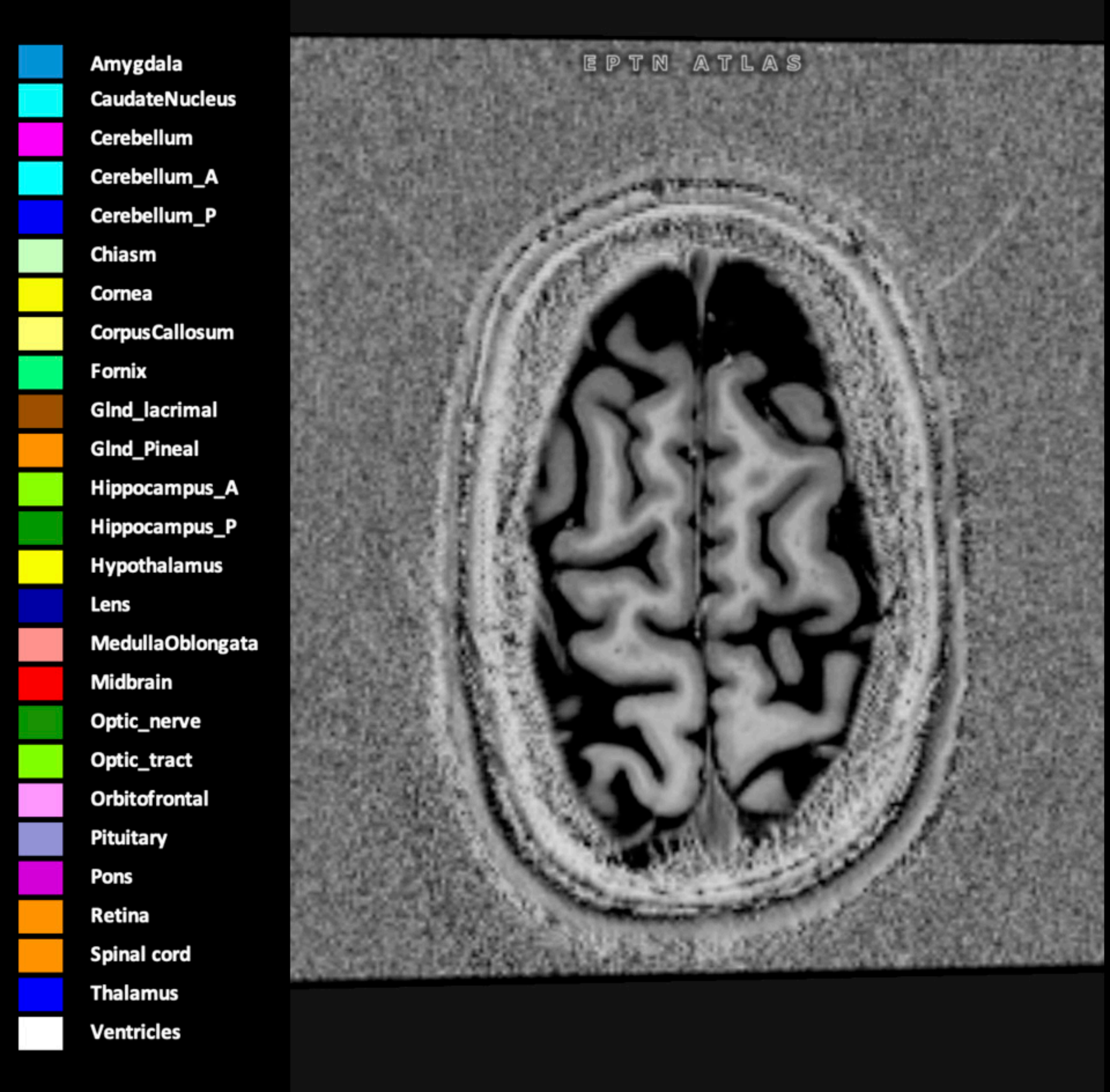

EPTN ATLAS
Amygdala
CaudateNucleus
Cerebellum
Cerebellum_A
Cerebellum_P
Chiasm
Cornea
CorpusCallosum
Fornix
Glnd_lacrimal
Glnd_Pineal
Hippocampus_A
Hippocampus_P
Hypothalamus
Lens
MedullaOblongata
Midbrain
Optic_nerve
Optic_tract
Orbitofrontal
Pituitary
Pons
Retina
Spinal cord
Thalamus
Ventricles

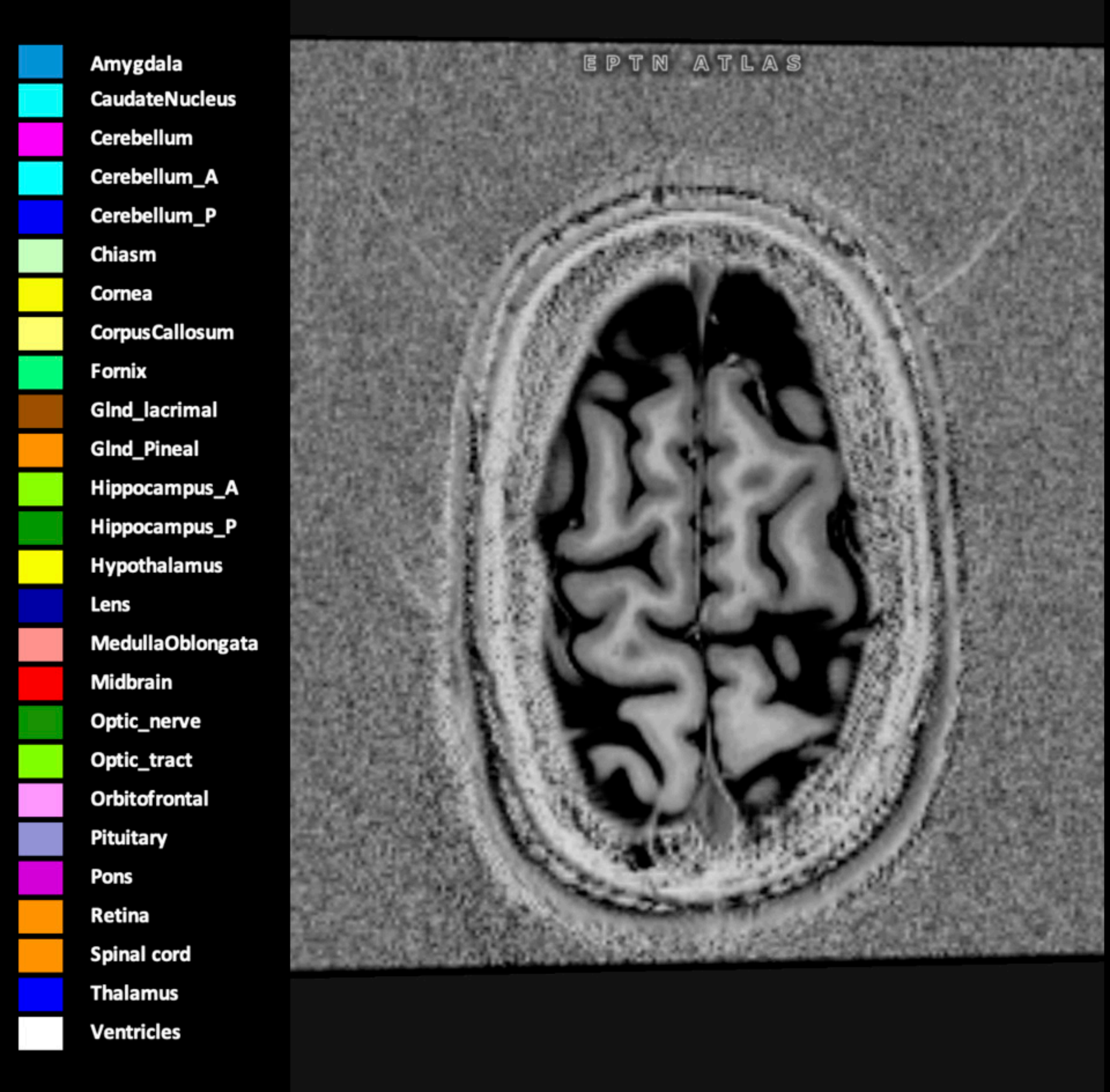

EPTN ATLAS
Amygdala
CaudateNucleus
Cerebellum
Cerebellum_A
Cerebellum_P
Chiasm
Cornea
CorpusCallosum
Fornix
Glnd_lacrimal
Glnd_Pineal
Hippocampus_A
Hippocampus_P
Hypothalamus
Lens
MedullaOblongata
Midbrain
Optic_nerve
Optic_tract
Orbitofrontal
Pituitary
Pons
Retina
Spinal cord
Thalamus
Ventricles

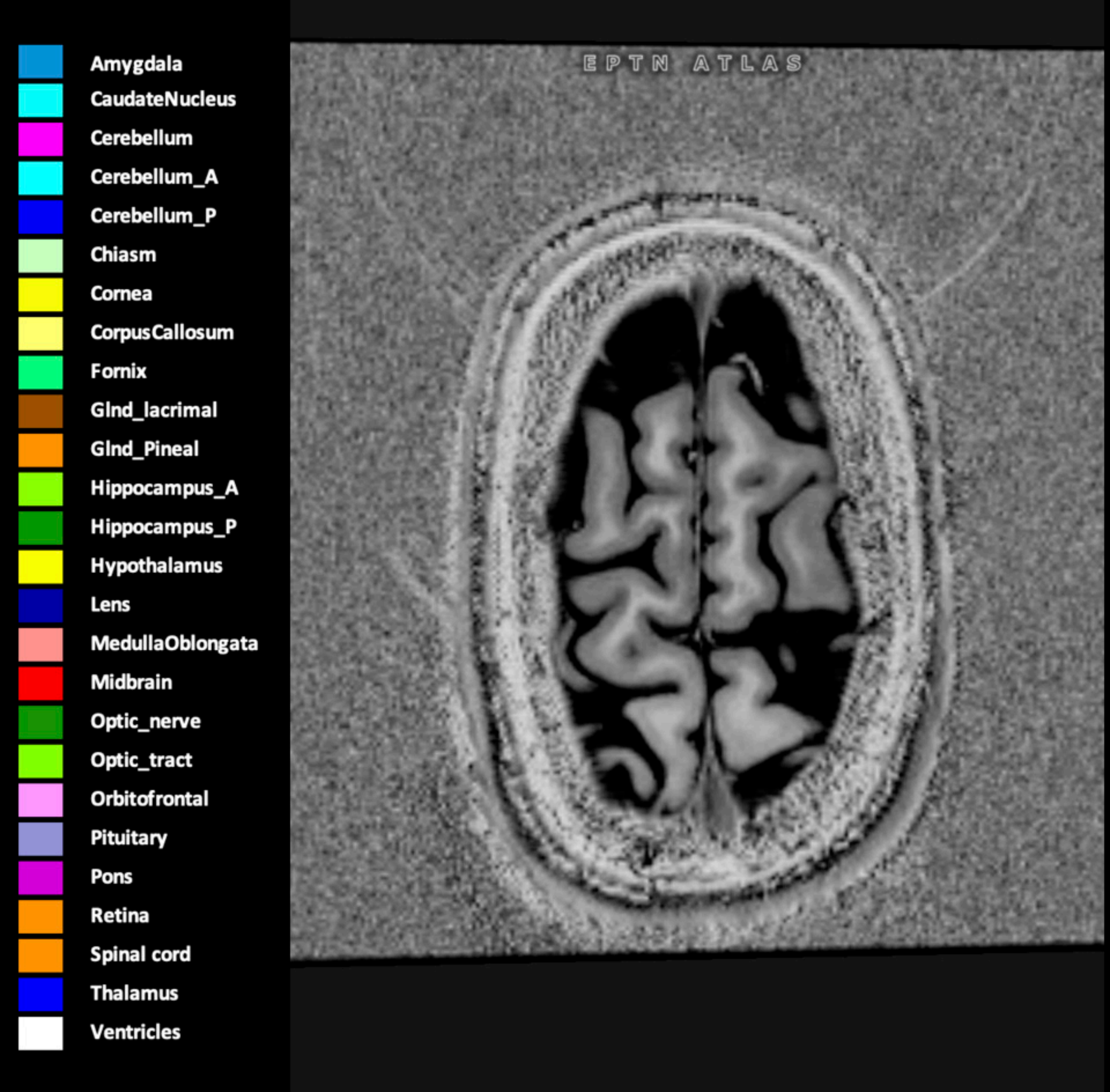

EPTN ATLAS
Amygdala
CaudateNucleus
Cerebellum
Cerebellum_A
Cerebellum_P
Chiasm
Cornea
CorpusCallosum
Fornix
Glnd_lacrimal
Glnd_Pineal
Hippocampus_A
Hippocampus_P
Hypothalamus
Lens
MedullaOblongata
Midbrain
Optic_nerve
Optic_tract
Orbitofrontal
Pituitary
Pons
Retina
Spinal cord
Thalamus
Ventricles


EPTN ATLAS
Amygdala
CaudateNucleus
Cerebellum
Cerebellum_A
Cerebellum_P
Chiasm
Cornea
CorpusCallosum
Fornix
Glnd_lacrimal
Glnd_Pineal
Hippocampus_A
Hippocampus_P
Hypothalamus
Lens
MedullaOblongata
Midbrain
Optic_nerve
Optic_tract
Orbitofrontal
Pituitary
Pons
Retina
Spinal cord
Thalamus
Ventricles


EPTN ATLAS
Amygdala
CaudateNucleus
Cerebellum
Cerebellum_A
Cerebellum_P
Chiasm
Cornea
CorpusCallosum
Fornix
Glnd_lacrimal
Glnd_Pineal
Hippocampus_A
Hippocampus_P
Hypothalamus
Lens
MedullaOblongata
Midbrain
Optic_nerve
Optic_tract
Orbitofrontal
Pituitary
Pons
Retina
Spinal cord
Thalamus
Ventricles

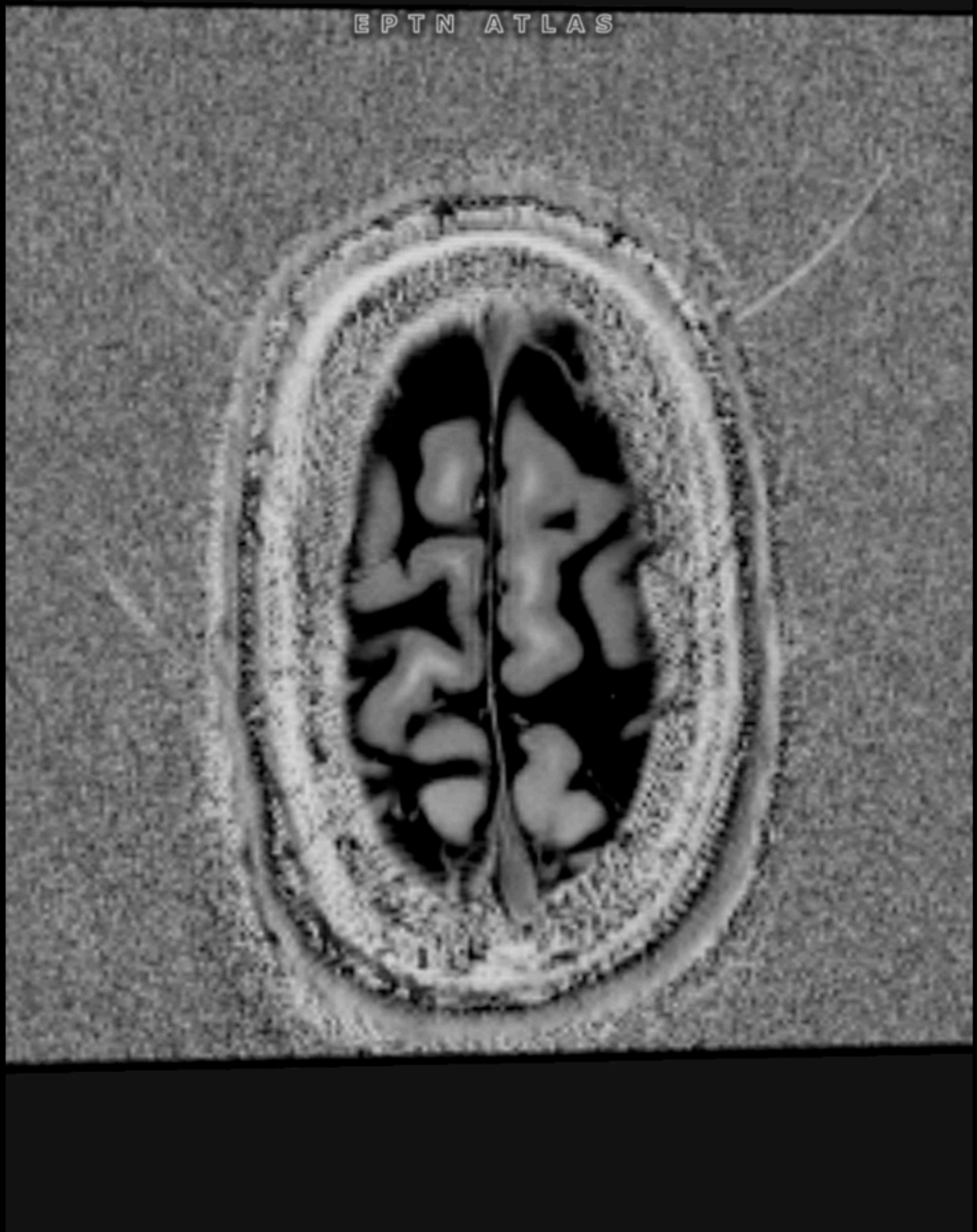

EPTN ATLAS
Amygdala
CaudateNucleus
Cerebellum
Cerebellum_A
Cerebellum_P
Chiasm
Cornea
CorpusCallosum
Fornix
Glnd_lacrimal
Glnd_Pineal
Hippocampus_A
Hippocampus_P
Hypothalamus
Lens
MedullaOblongata
Midbrain
Optic_nerve
Optic_tract
Orbitofrontal
Pituitary
Pons
Retina
Spinal cord
Thalamus
Ventricles

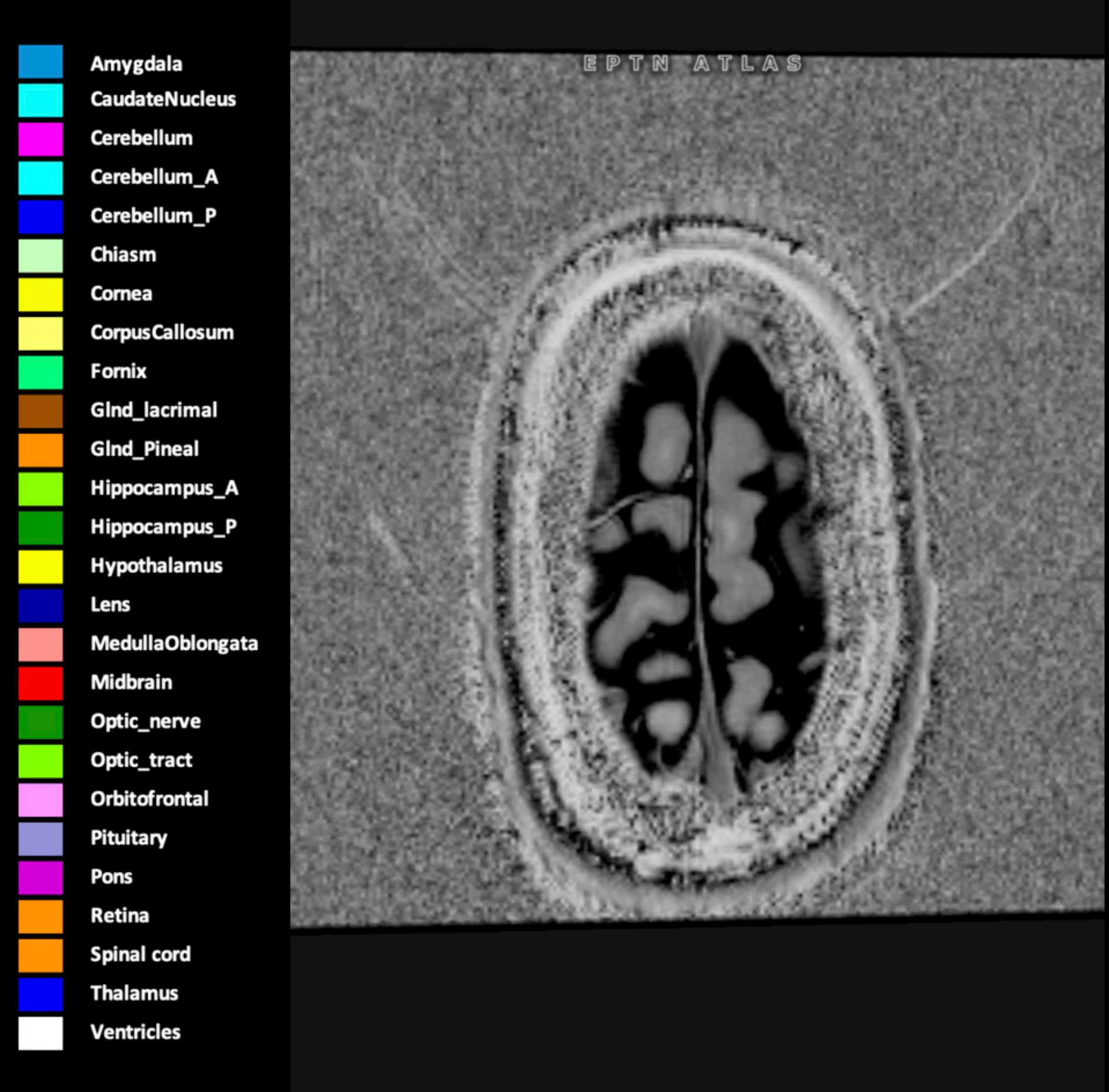

EPTN ATLAS
Amygdala
CaudateNucleus
Cerebellum
Cerebellum_A
Cerebellum_P
Chiasm
Cornea
CorpusCallosum
Fornix
Glnd_lacrimal
Glnd_Pineal
Hippocampus_A
Hippocampus_P
Hypothalamus
Lens
MedullaOblongata
Midbrain
Optic_nerve
Optic_tract
Orbitofrontal
Pituitary
Pons
Retina
Spinal cord
Thalamus
Ventricles

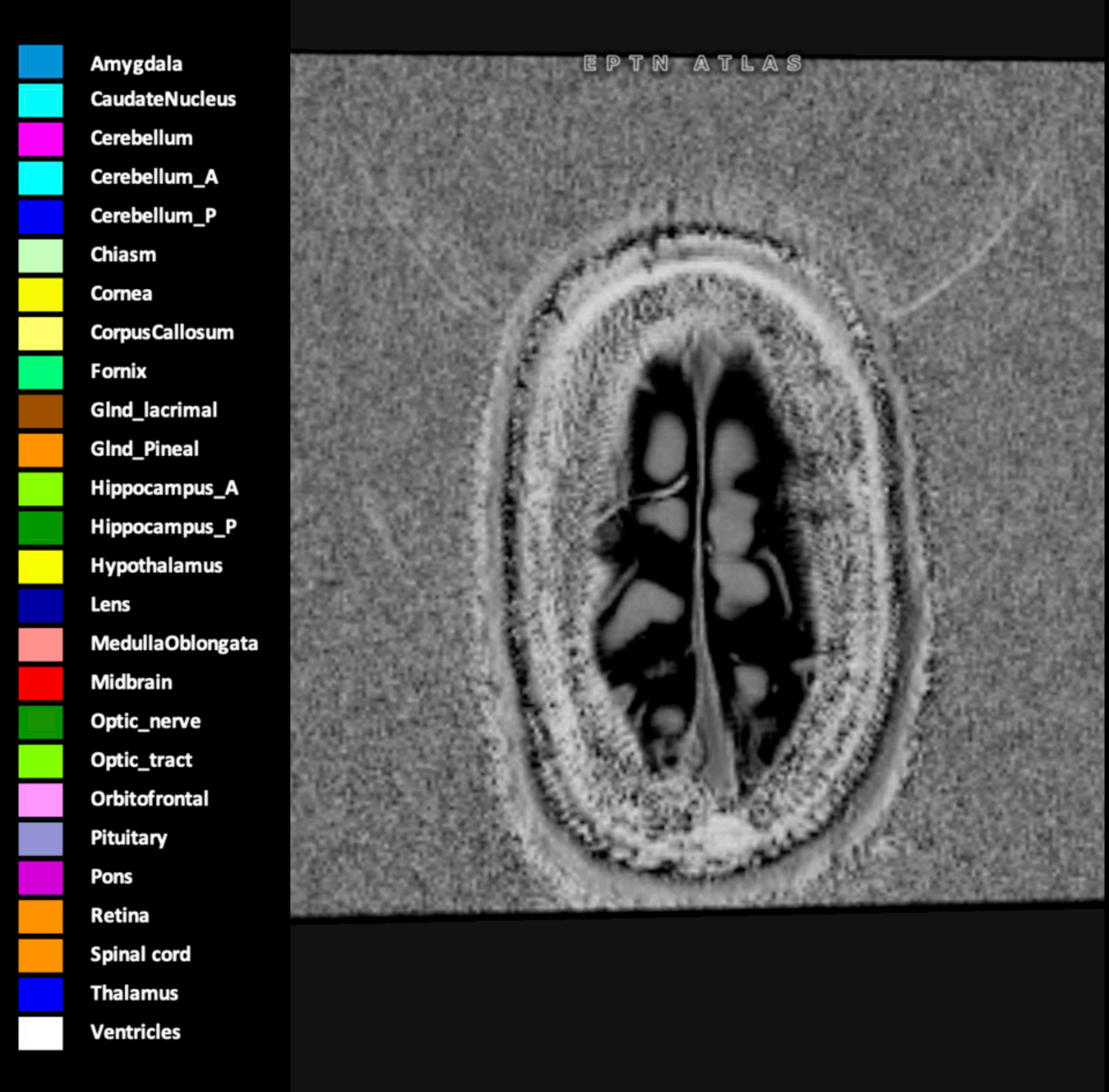

EPTN ATLAS
Amygdala
CaudateNucleus
Cerebellum
Cerebellum_A
Cerebellum_P
Chiasm
Cornea
CorpusCallosum
Fornix
Glnd_lacrimal
Glnd_Pineal
Hippocampus_A
Hippocampus_P
Hypothalamus
Lens
MedullaOblongata
Midbrain
Optic_nerve
Optic_tract
Orbitofrontal
Pituitary
Pons
Retina
Spinal cord
Thalamus
Ventricles

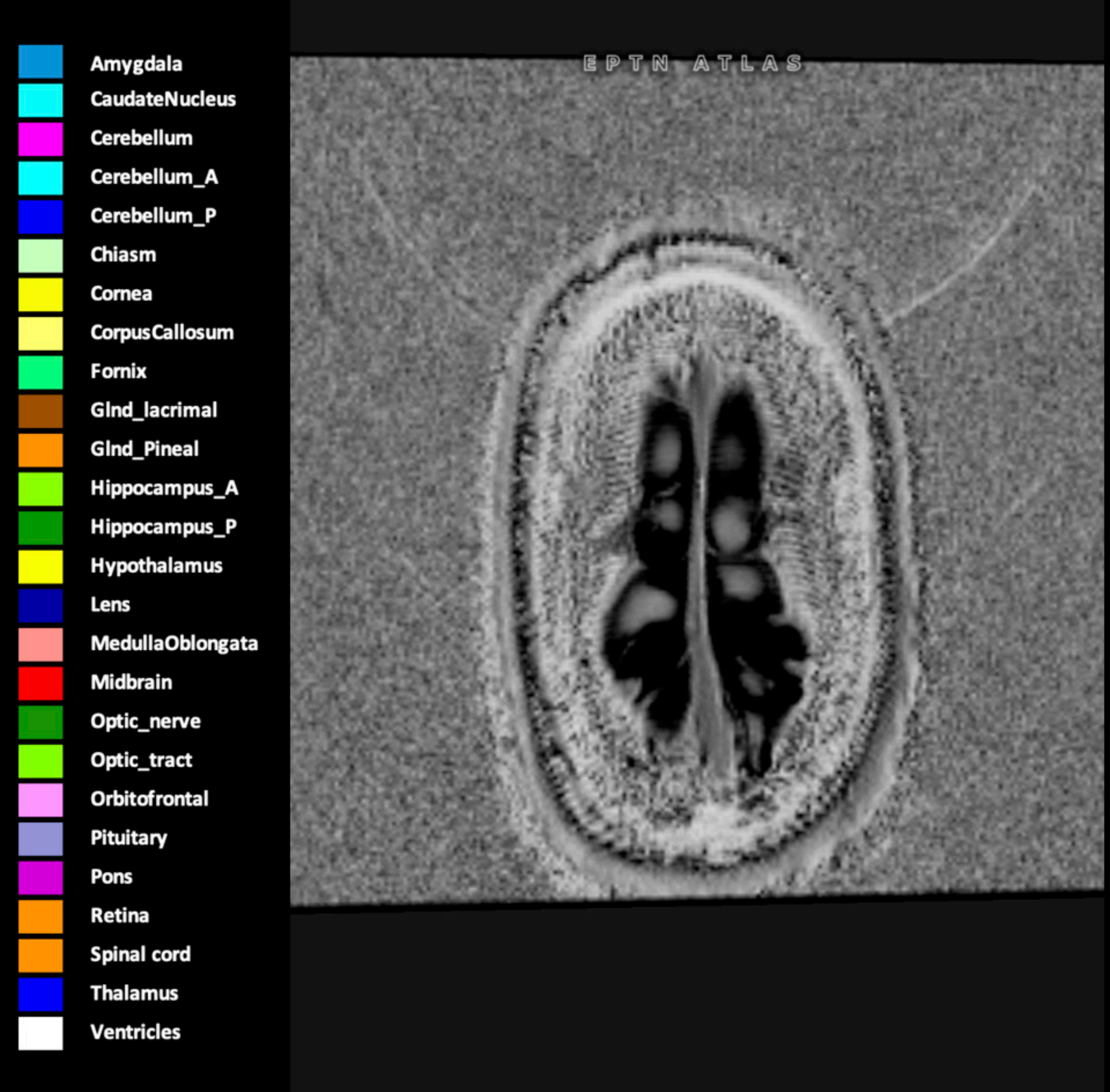

EPTN ATLAS
Amygdala
CaudateNucleus
Cerebellum
Cerebellum_A
Cerebellum_P
Chiasm
Cornea
CorpusCallosum
Fornix
Glnd_lacrimal
Glnd_Pineal
Hippocampus_A
Hippocampus_P
Hypothalamus
Lens
MedullaOblongata
Midbrain
Optic_nerve
Optic_tract
Orbitofrontal
Pituitary
Pons
Retina
Spinal cord
Thalamus
Ventricles

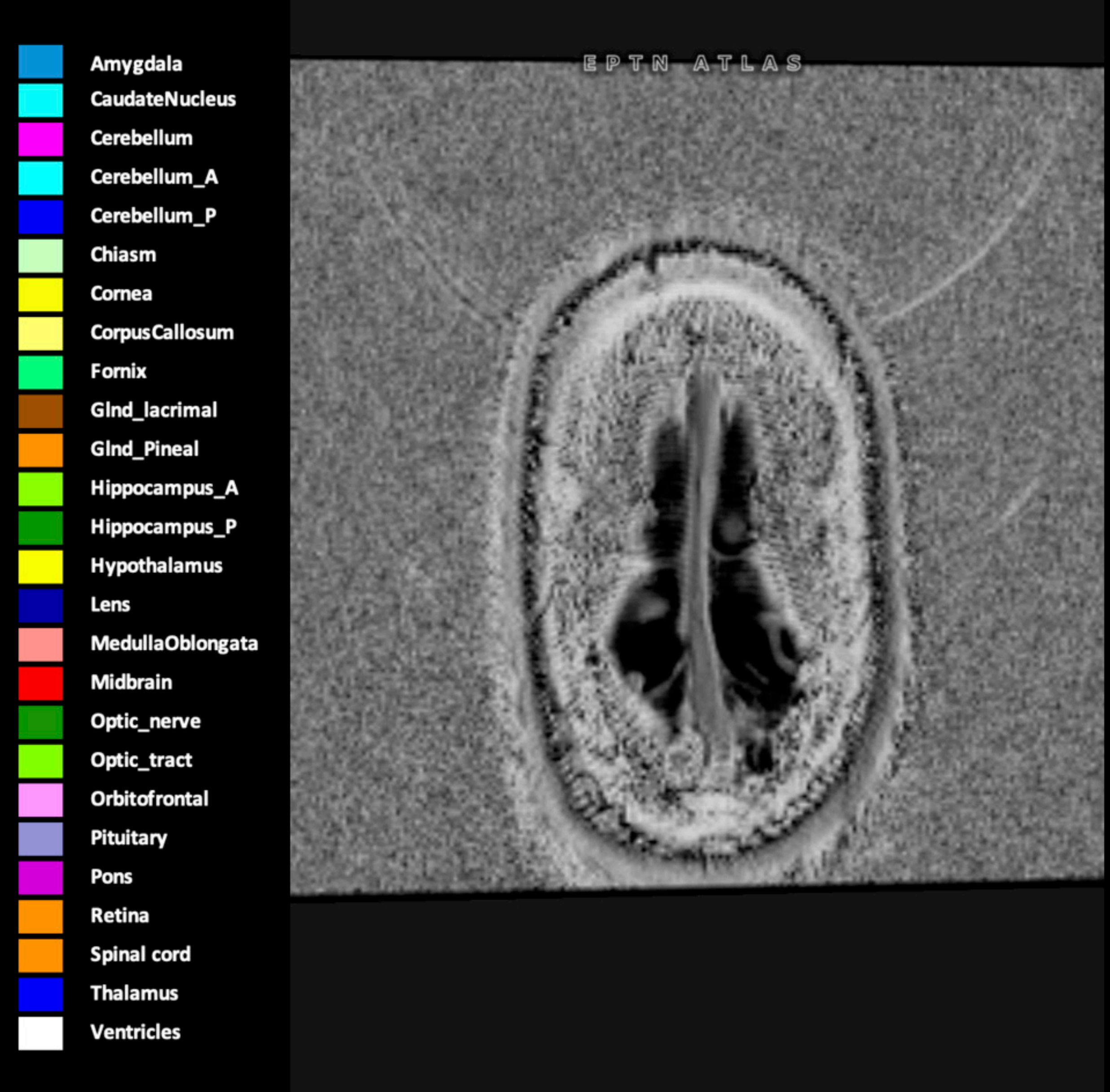
Amygdala
CaudateNucleus
Cerebellum
Cerebellum_A
Cerebellum_P
Chiasm
Cornea
CorpusCallosum
Fornix
Glnd_lacrimal
Glnd_Pineal
Hippocampus_A
Hippocampus_P
Hypothalamus
Lens
MedullaOblongata
Midbrain
Optic_nerve
Optic_tract
Orbitofrontal
Pituitary
Pons
Retina
Spinal cord
Thalamus
Ventricles

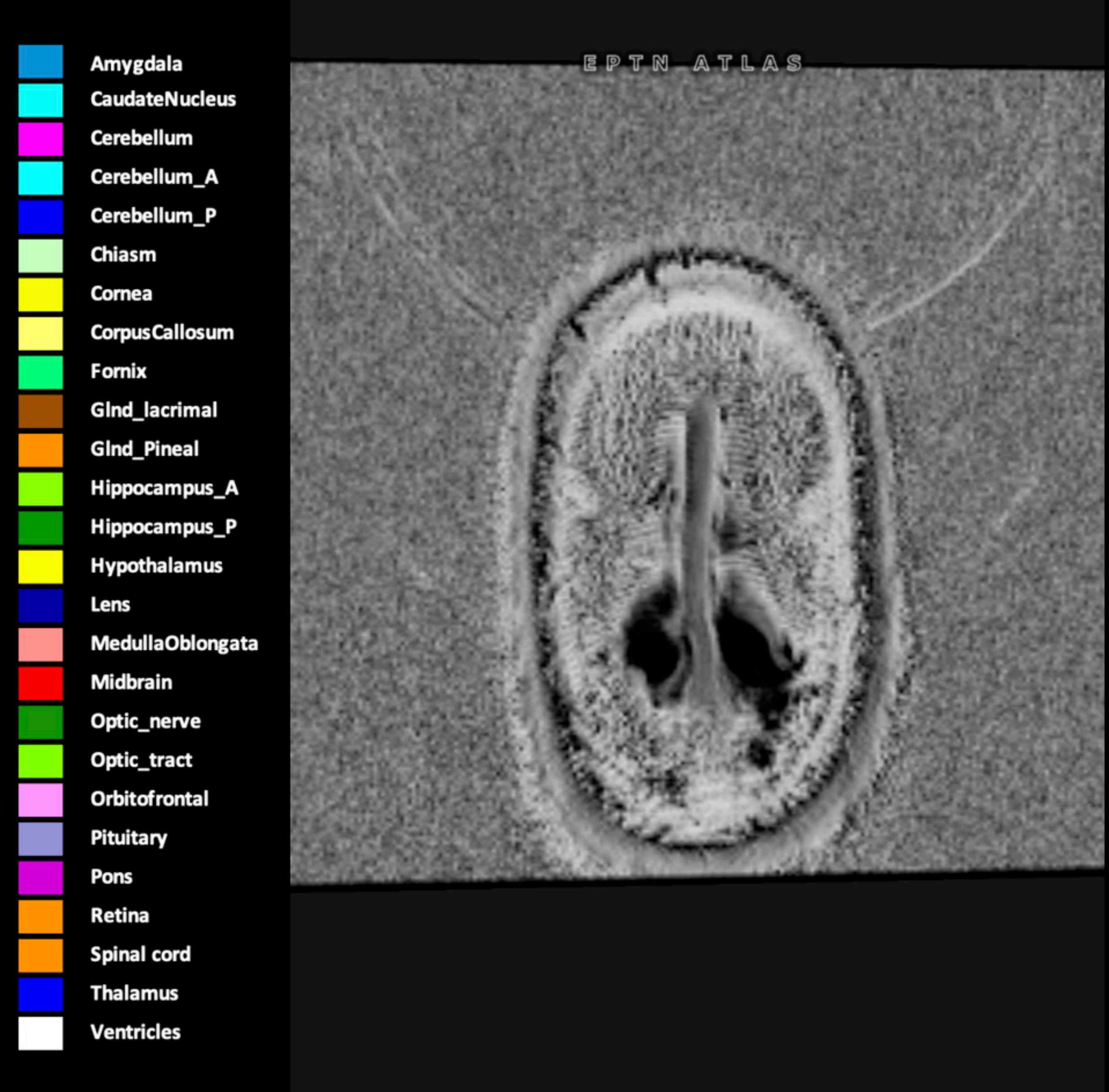



EPTN ATLAS
Amygdala
CaudateNucleus
Cerebellum
Cerebellum_A
Cerebellum_P
Chiasm
Cornea
CorpusCallosum
Fornix
Glnd_lacrimal
Glnd_Pineal
Hippocampus_A
Hippocampus_P
Hypothalamus
Lens
MedullaOblongata
Midbrain
Optic_nerve
Optic_tract
Orbitofrontal
Pituitary
Pons
Retina
Spinal cord
Thalamus
Ventricles


EPTN ATLAS
Amygdala
CaudateNucleus
Cerebellum
Cerebellum_A
Cerebellum_P
Chiasm
Cornea
CorpusCallosum
Fornix
Glnd_lacrimal
Glnd_Pineal
Hippocampus_A
Hippocampus_P
Hypothalamus
Lens
MedullaOblongata
Midbrain
Optic_nerve
Optic_tract
Orbitofrontal
Pituitary
Pons
Retina
Spinal cord
Thalamus
Ventricles


EPTN ATLAS
Amygdala
CaudateNucleus
Cerebellum
Cerebellum_A
Cerebellum_P
Chiasm
Cornea
CorpusCallosum
Fornix
Glnd_lacrimal
Glnd_Pineal
Hippocampus_A
Hippocampus_P
Hypothalamus
Lens
MedullaOblongata
Midbrain
Optic_nerve
Optic_tract
Orbitofrontal
Pituitary
Pons
Retina
Spinal cord
Thalamus
Ventricles


EPTN ATLAS
Amygdala
CaudateNucleus
Cerebellum
Cerebellum_A
Cerebellum_P
Chiasm
Cornea
CorpusCallosum
Fornix
Glnd_lacrimal
Glnd_Pineal
Hippocampus_A
Hippocampus_P
Hypothalamus
Lens
MedullaOblongata
Midbrain
Optic_nerve
Optic_tract
Orbitofrontal
Pituitary
Pons
Retina
Spinal cord
Thalamus
Ventricles


EPTN ATLAS
Amygdala
CaudateNucleus
Cerebellum
Cerebellum_A
Cerebellum_P
Chiasm
Cornea
CorpusCallosum
Fornix
Glnd_lacrimal
Glnd_Pineal
Hippocampus_A
Hippocampus_P
Hypothalamus
Lens
MedullaOblongata
Midbrain
Optic_nerve
Optic_tract
Orbitofrontal
Pituitary
Pons
Retina
Spinal cord
Thalamus
Ventricles